(a) Seg. neutrophil
multi-lobed nucleus



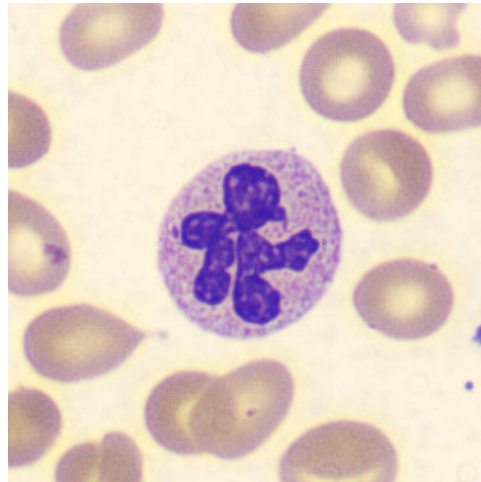

(b) Lymphocyte
round dark nucleus



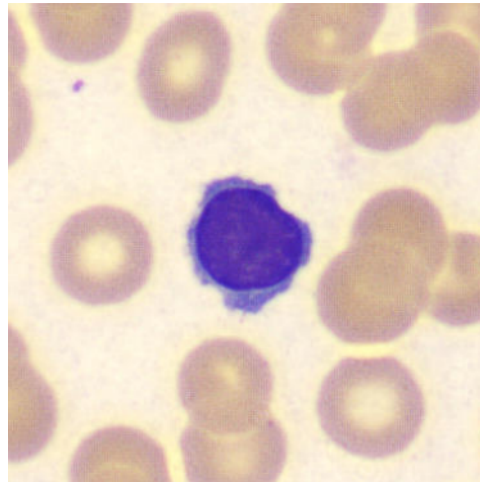

(c) Monocyte
kidney-shaped nucleus



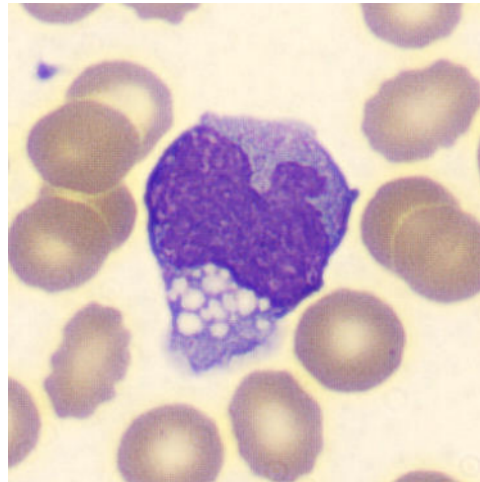

(d) Eosinophil
bilobed nucleus



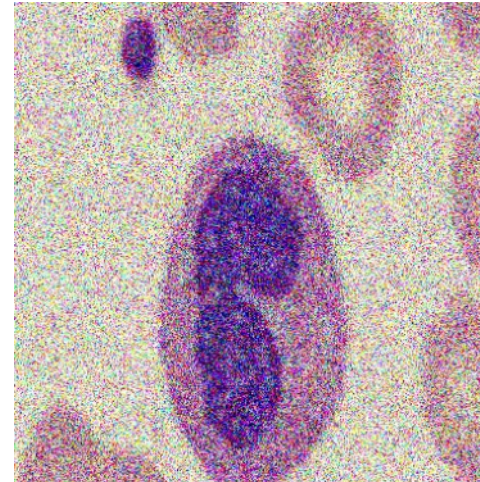

(e) Myelocyte
round nucleus



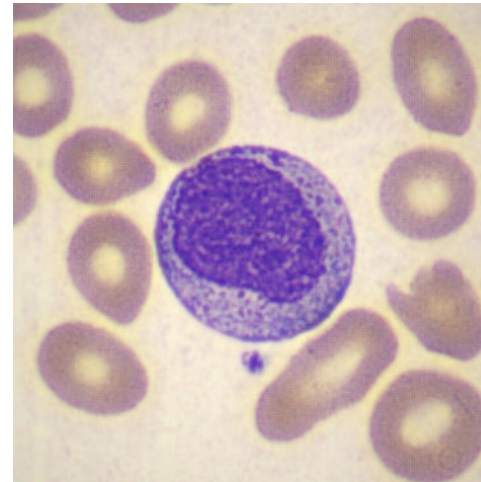

(f) Metamyelocyte
indented nucleus

