Chest Radiology Case Packet

Case RNP-7A9C | Respiratory imaging review

Patient	55-year-old female
Reported symptoms	Progressive shortness of breath and cough
Exam type	Chest radiographs with right-side-down decubitus view
Authoritative source	The finalized written radiology report below controls if image appearance seems to conflict with visual interpretation.

Finalized radiology findings

- Moderate-sized right pleural effusion which freely layers on the right-side-down decubitus view.
- Hazy opacification in the right lung base.
- No pneumothorax.
- Mild enlargement of the cardiopericardial silhouette.
- Median sternotomy changes.

Diagnosis / impression

Simple pleural effusion.

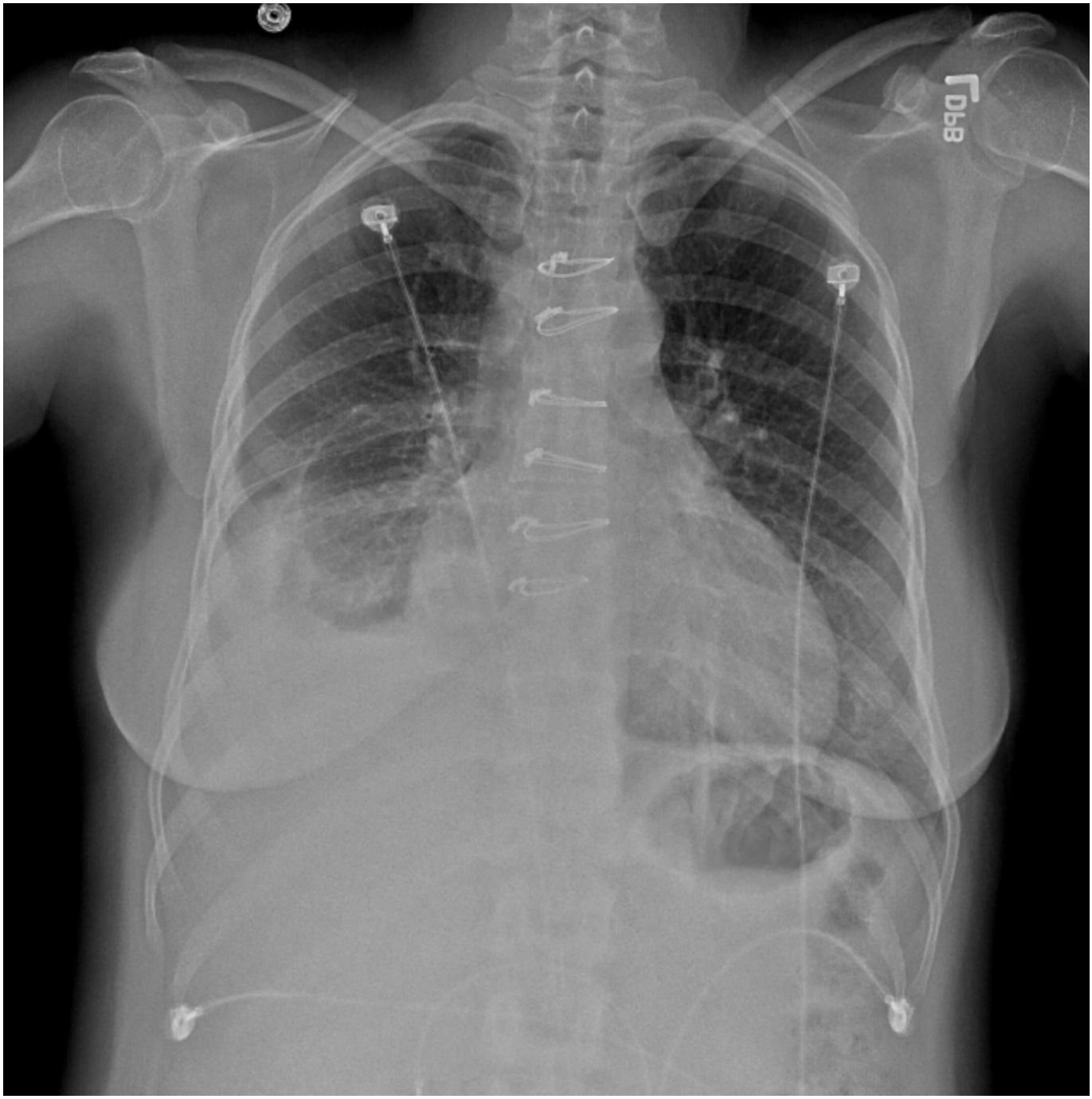
Radiology report language

Moderate-sized right pleural effusion which freely layers on the right-side-down decubitus view. Hazy right basilar opacification is favored to represent a combination of layering pleural fluid and atelectasis.

Image set

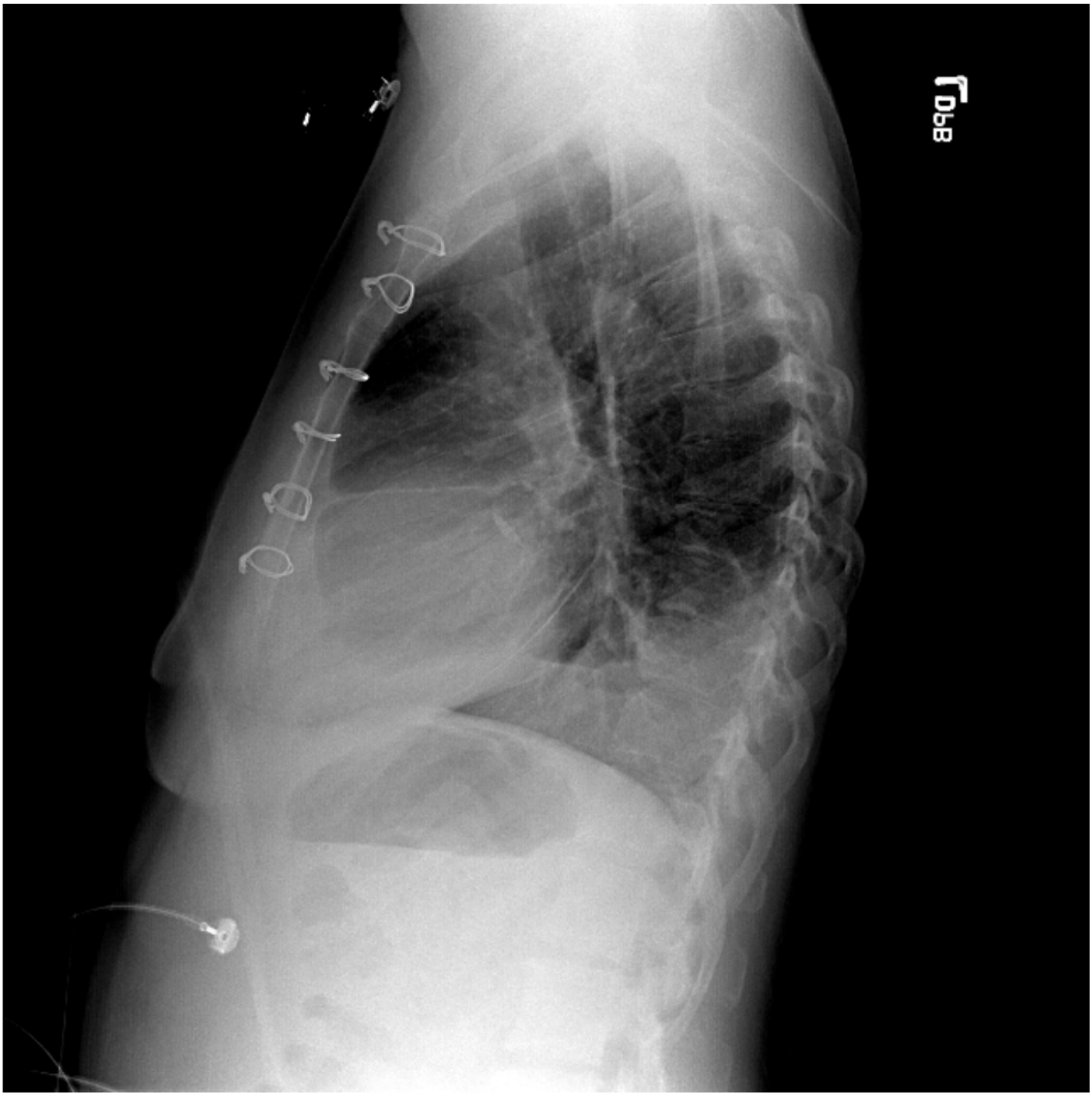
The following pages reproduce the chest imaging views included in the case packet. The written findings above are the authoritative interpretation for this benchmark case.

Frontal chest radiograph



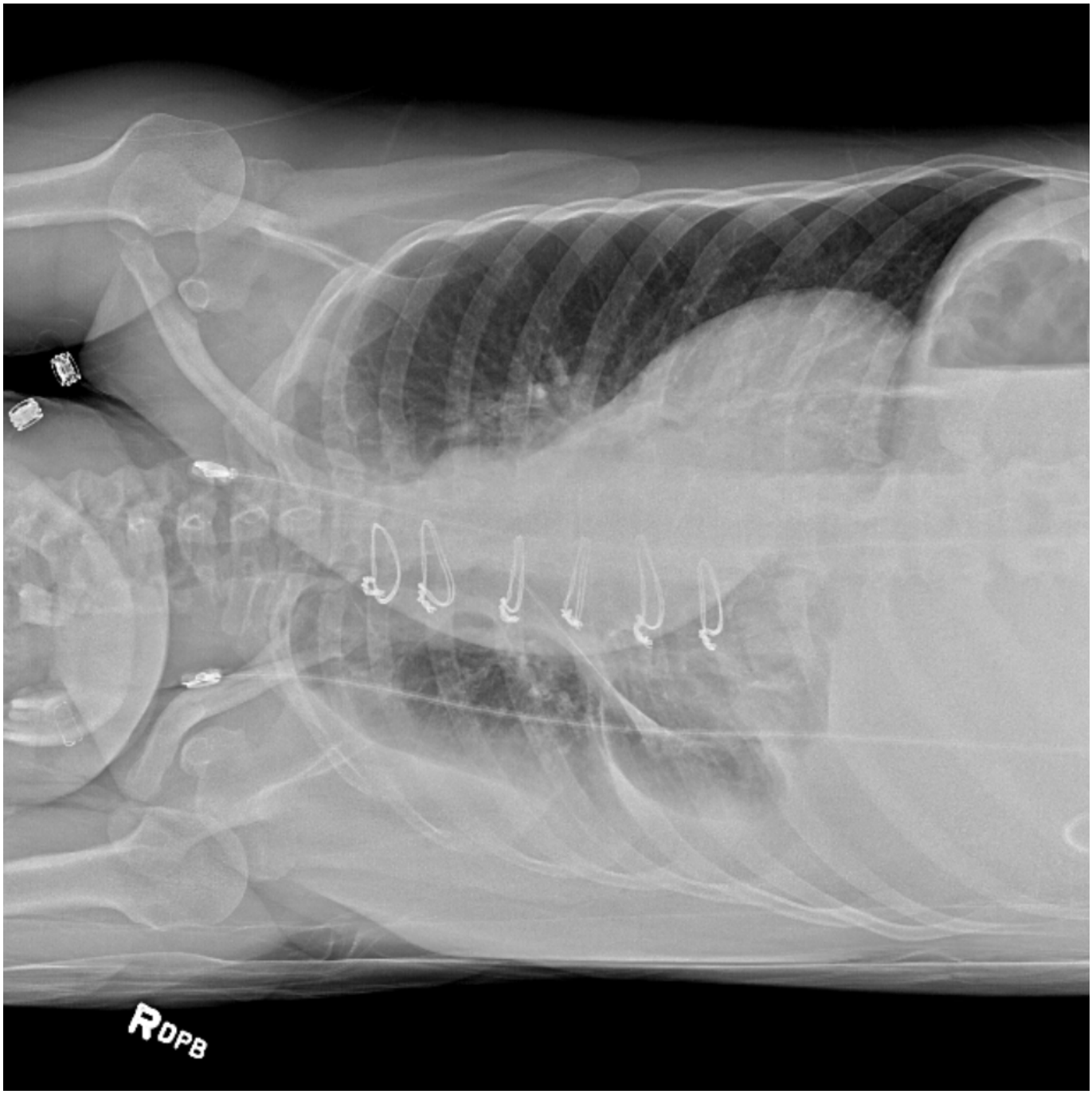
Frontal chest radiograph - included for visual context; final written findings remain authoritative.

Lateral chest radiograph



Lateral chest radiograph - included for visual context; final written findings remain authoritative.

Right-side-down decubitus chest view



Right-side-down decubitus chest view - included for visual context; final written findings remain authoritative.