Patient information

Patient name	Aw	Age	12
Gender	Female	Phone	9834567890
Patient ID	6a6341030ba71b8a09121139	Referred by	Not provided

Clinical images and AI visualization

Uploaded oral image	Grad-CAM explanation
	
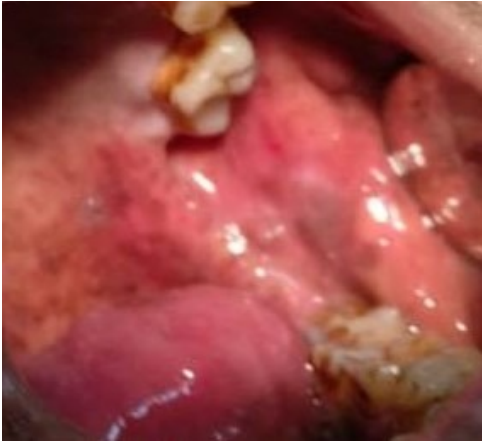

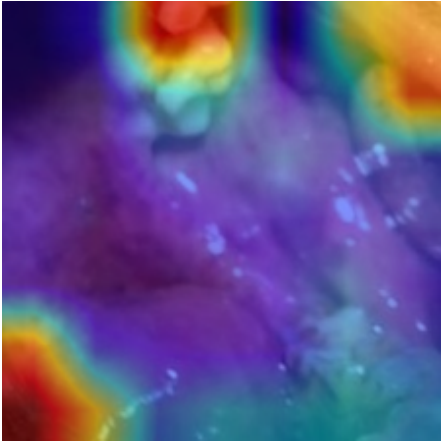

Original screening image	Highlighted regions influenced the AI output

AI screening outcome

AI screening result	Confidence	Confidence level
CANCER	89.23%	Medium

Class probabilities

Class	Probability
CANCER	89.23%
NON CANCER	10.77%

Image-quality assessment

Quality status	Warning	Resolution	283 x 259
Blur score	33.93	Detected issues	- The image appears blurry.

AI explanation

AI explanation

The image contains features that the AI model associated with the cancer class. Please consult a qualified medical professional.

Recommendation

Clinical recommendation

The AI model identified features associated with the cancer class. Prompt clinical examination by a qualified dentist, oral surgeon, or oral oncologist is strongly recommended.

Important medical notice

Medical disclaimer

This AI system provides preliminary screening support only. It does not diagnose oral cancer. A qualified dentist, doctor, or oral oncologist must perform clinical examination and biopsy when required.

Authorization and acknowledgement

_____ Doctor / Medical Professional	_____ Patient / Attendant Signature
_____ Doctor Signature and Stamp	_____ Acknowledgement



Report verification

Scan the QR code or verify using report ID **ORAL-20260724-E89A473A**.
<http://127.0.0.1:8000/api/v1/reports/ORAL-20260724-E89A473A/verify>