

ORALSCAN AI

AI-Assisted Preliminary Oral Cancer Screening Report

Healthcare facility: OralVision

Report ID:
ORAL-20260725-FD64532F

Generated:
25 July 2026, 04:53 PM



Patient information

Patient name	Naveen Singh Rawat	Age	20
Gender	Male	Phone	7464891475
Patient ID	6a649cb4bcb5d8179c1ae78d	Referred by	Not provided

Clinical images and AI visualization

Uploaded oral image	Grad-CAM explanation
	
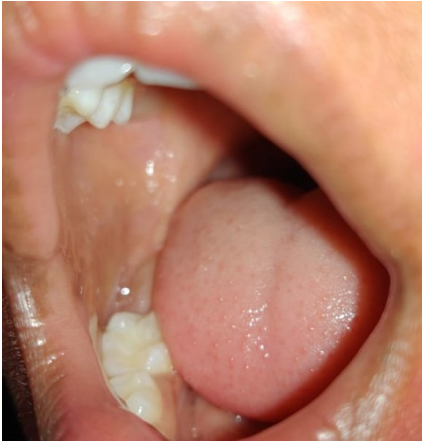

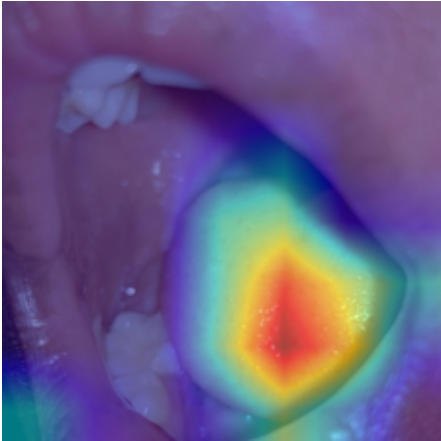

Original screening image	Highlighted regions influenced the AI output

AI screening outcome

AI screening result	Confidence	Confidence level
NON CANCER	69.02%	Low

Class probabilities

Class	Probability
CANCER	30.98%
NON CANCER	69.02%

Image-quality assessment

Quality status	Warning	Resolution	575 x 601
Blur score	26.94	Detected issues	- The image appears blurry.

AI explanation

AI explanation

The image was classified as non-cancer by the AI model. This result does not rule out disease. Seek medical evaluation for persistent or suspicious symptoms.

Recommendation

Clinical recommendation

The AI model classified the image as non-cancer. This does not rule out disease. Persistent ulcers, lesions, pain, bleeding, or other suspicious symptoms still require professional medical evaluation.

Important medical notice

Medical disclaimer

This AI system provides preliminary screening support only. It does not diagnose oral cancer. A qualified dentist, doctor, or oral oncologist must perform clinical examination and biopsy when required.

Authorization and acknowledgement

_____ Doctor / Medical Professional	_____ Patient / Attendant Signature
_____ Doctor Signature and Stamp	_____ Acknowledgement



Report verification

Scan the QR code or verify using report ID **ORAL-20260725-FD64532F**.
<http://127.0.0.1:8000/api/v1/reports/ORAL-20260725-FD64532F/verify>