

Summary Report

Patient ID: 12307222
Age: 54 Gender: M
Symptoms: presenting with hearing loss (SRS done in 2010)
Time Point 1 t₁ Date: 2011-11-08

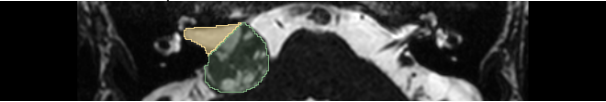

Maximum Extrameatal Diameter: 22.9 mm
Whole Tumor Volume: 5122.4 mm³
Extrameatal Volume: 4666.0 mm³

Time Point 2 t₂ Date: 2014-07-06

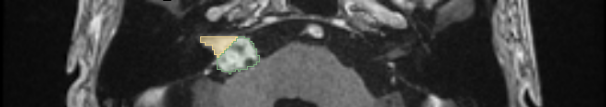

Maximum Extrameatal Diameter: 14.8 mm
Whole Tumor Volume: 1650.3 mm³
Extrameatal Volume: 1375.7 mm³

Time Point 3 t₃ Date: 2017-07-23

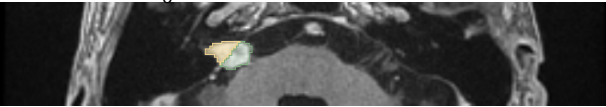

Maximum Extrameatal Diameter: 12.5 mm
Whole Tumor Volume: 817.6 mm³
Extrameatal Volume: 545.0 mm³

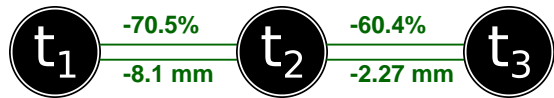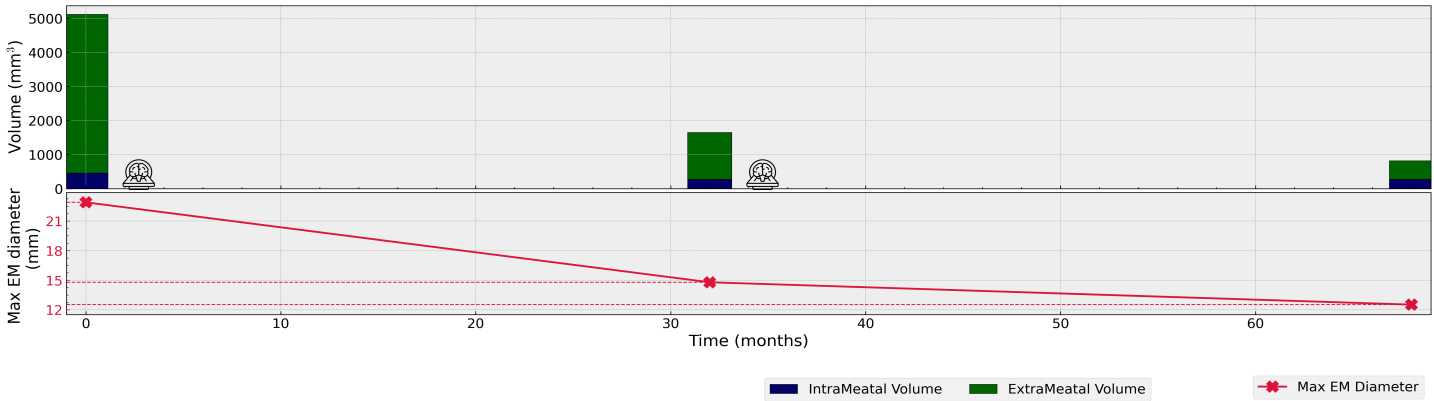

Comments

Decision

Guide

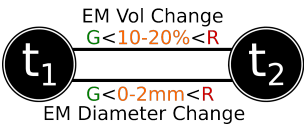

- Surveillance
- Radiosurgery
- Surgery

N/A - Not Available (Tumour only visible on a single slice)
If both intra and extra regions are present, intrameatal region is always shown in **yellow**, Otherwise the **whole tumour is shown in green**.