DCM ROIs overlaid on sub-03 T1 anatomy - whole-brain view

M1 Coronal



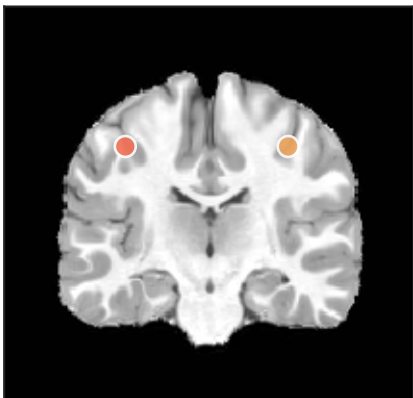

V1 Coronal



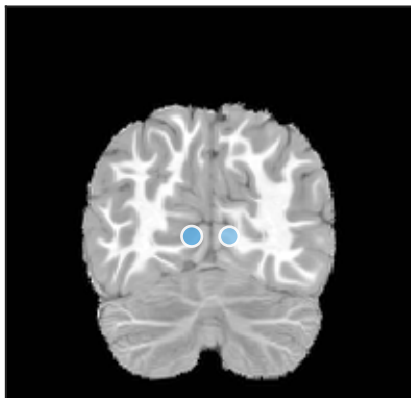

A1 Coronal



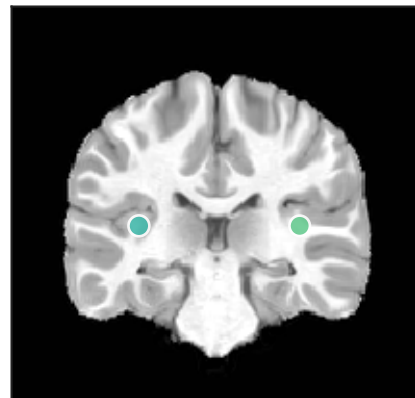

M1 Axial



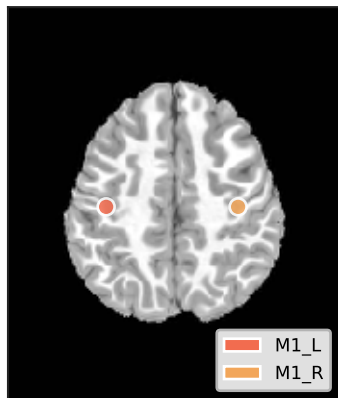

V1 Axial



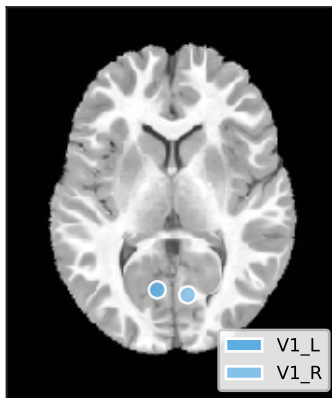

A1 Axial

