

FIGURES



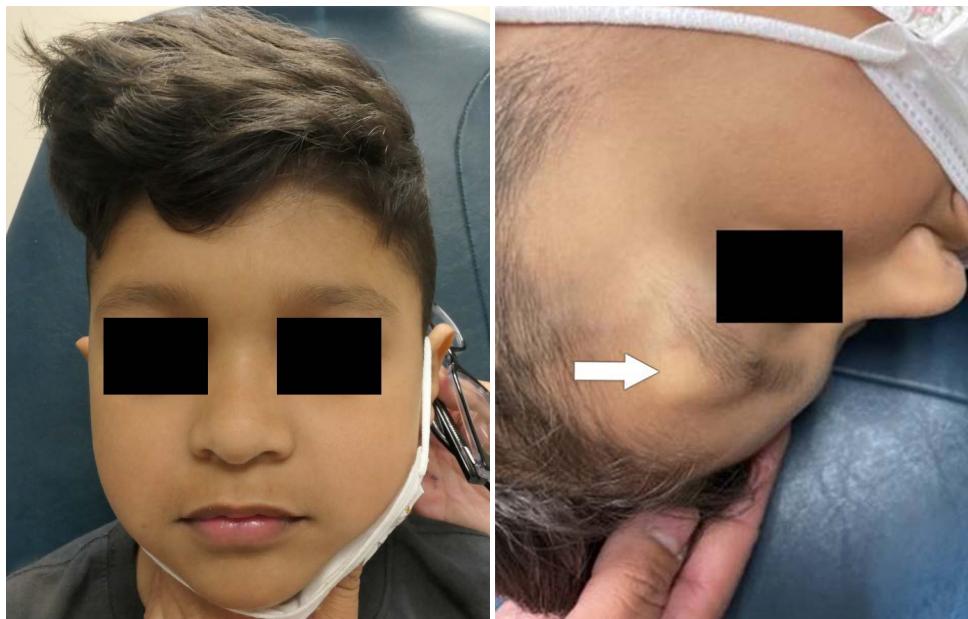

Figure 1: Photographs of the, a 5-year-old male, in the upright and right lateral decubitus positions show an enlarging left forehead mass when placed on his right side (arrow).

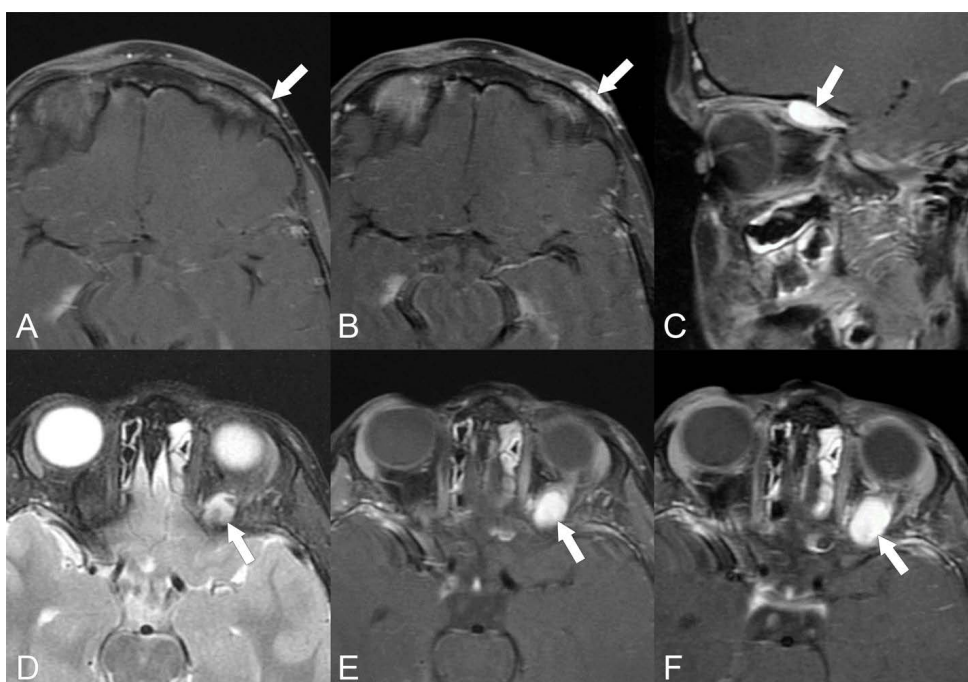

Figure 2: MRI of the 5-year-old male shows dilation of the left forehead lesion and an incidental left extraconal mass between the supine (A, C-E) and right lateral decubitus positions (B and F). (A), Axial T1 post-contrast MRI, supine position shows the enhancing left forehead subcutaneous soft tissue mass (arrow). (B), T1 post-contrast MRI, right lateral decubitus position shows homogeneous enhancement and enlargement of the left brow mass consistent with a varix (arrow). (C), Sagittal T1 post-contrast MRI, supine position shows an incidental homogeneously enhancing extraconal mass (arrow). (D), Axial T2 MRI, supine position, shows a hyperintense appearance of the incidental extraconal mass. (E), Axial T1 post-contrast MRI, supine position shows homogeneous enhancement of the mass (arrow). (F), T1 post-contrast MRI, right lateral decubitus position shows enlargement of the homogeneously enhancing extraconal mass consistent with a varix (arrow).