

FIGURES

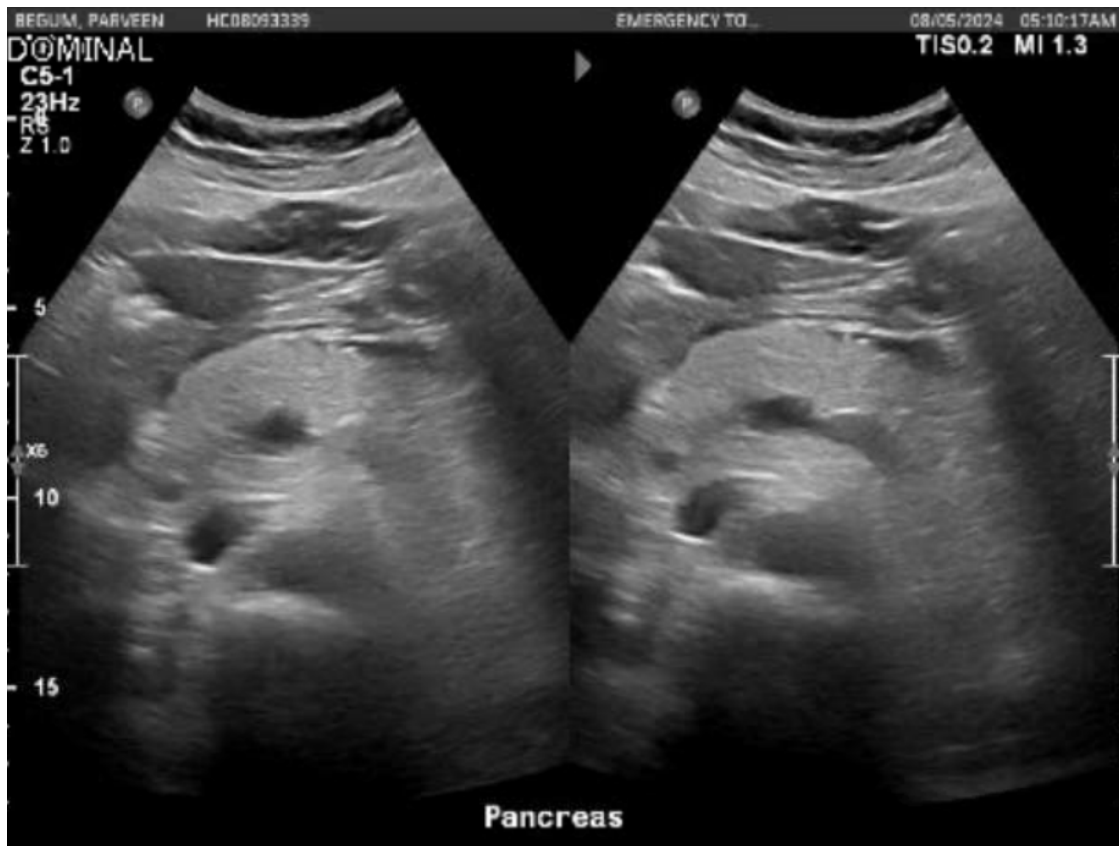

Figure 1: Abdominal ultrasound of 42 year old female. Acute Pancreatitis- Enlarged pancreas surrounded a rim of peri-pancreatic fluid.

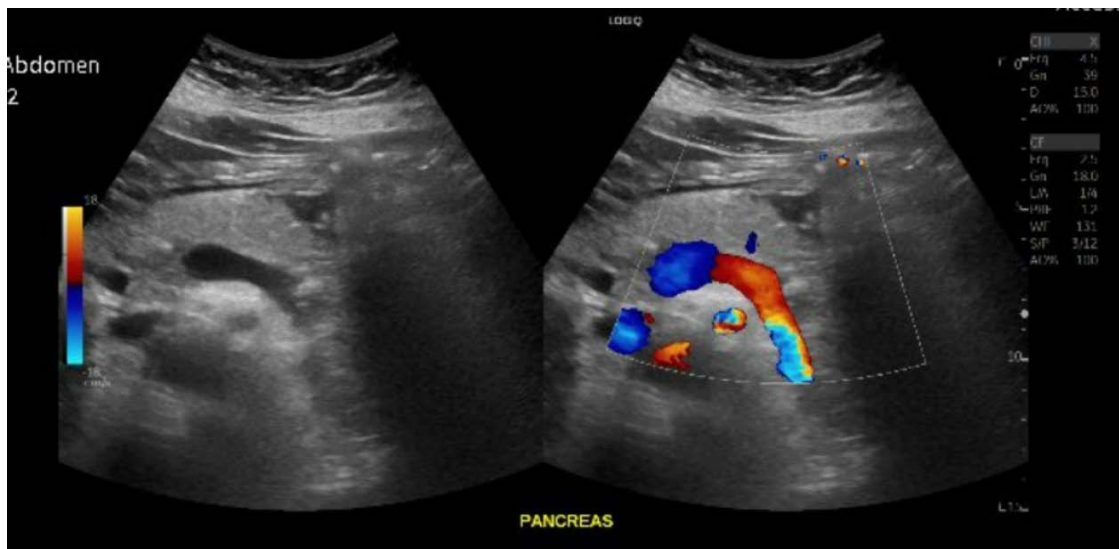

Figure 2: Doppler Ultrasound imaging shows no signal in the small rim of peri-pancreatic fluid