

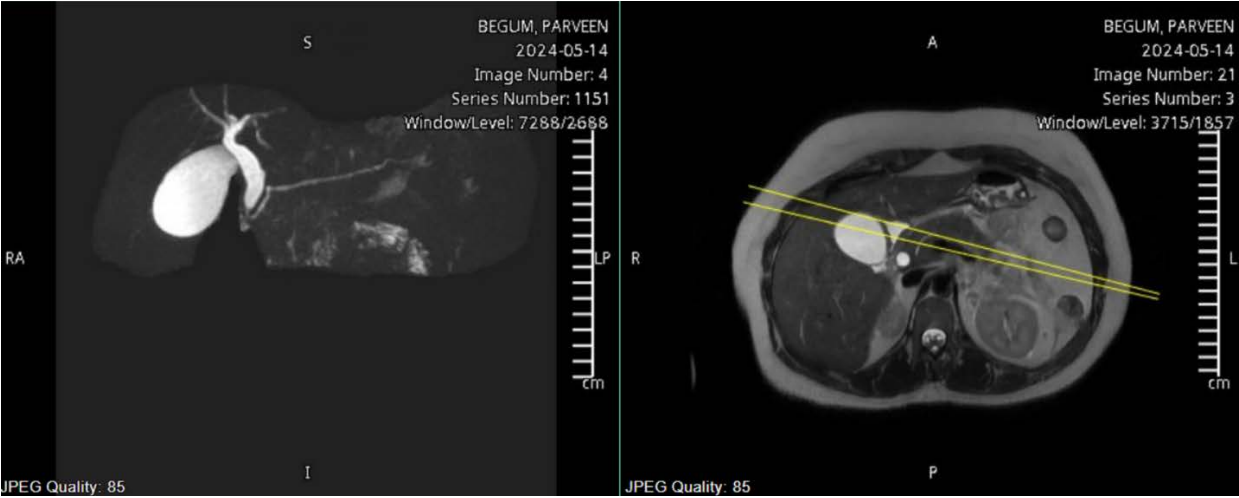


Figure 3: MRCP. 42 year old female diagnosed with acute pancreatitis. There is abnormal signal intensity in the body of pancreas suggestive of focal pancreatitis changes along with diffuse interstitial pancreatitis changes. There is minimal peripancreatic fluid noted

Table 1: Laboratory values at admission and after 24 hours

Laboratory Parameter	Day 1	Day 2
WBC ($\times 10^3/\mu\text{L}$)	23	19
Hb (g/dL)	11.8	11.1
Platelets ($\times 10^3/\mu\text{L}$)	330	281
Urea (mmol/L)	4	2.2
Creatinine ($\mu\text{mol/L}$)	93	61
Glucose (mmol/L)	7.8	
CRP (mg/dL)	7.1	300
Lipase (U/L)	3000	1285
Calcium (mmol/L)	2.34	2.24
Triglycerides (mmol/L)	0.9	
ALT (U/L)	17	33
AST (U/L)	12	12