

FIGURES



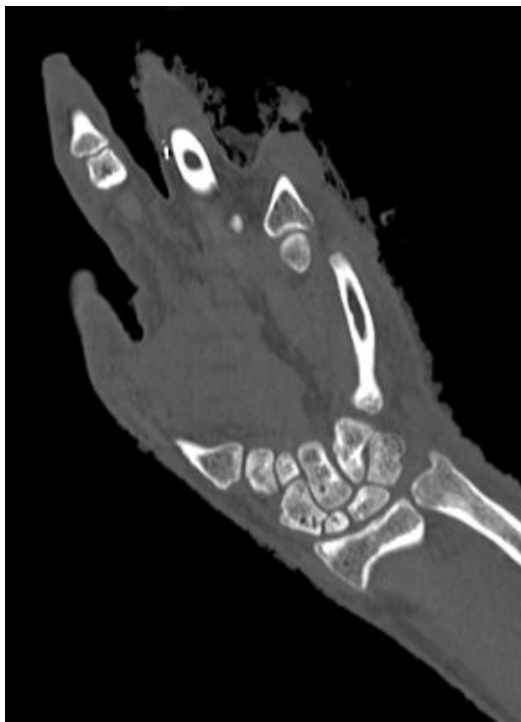

Figure 1: Coronal section scanner nonfractured wrist joint. This scaphoid is divided. The margins of both portions in the wrist are round and smooth



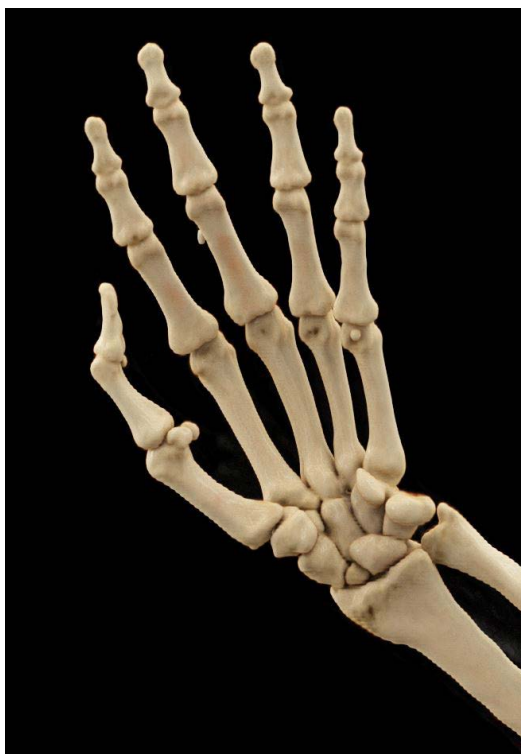

Figure 2: 3D reconstruction images of the wrists at the proximal carpal row. scaphoid is divided into 2 parts. Margins of the palmar and dorsal parts are smooth and corticalized. The divided scaphoid are well aligned with each other and with the joint surfaces of the radius and the lunatum.