

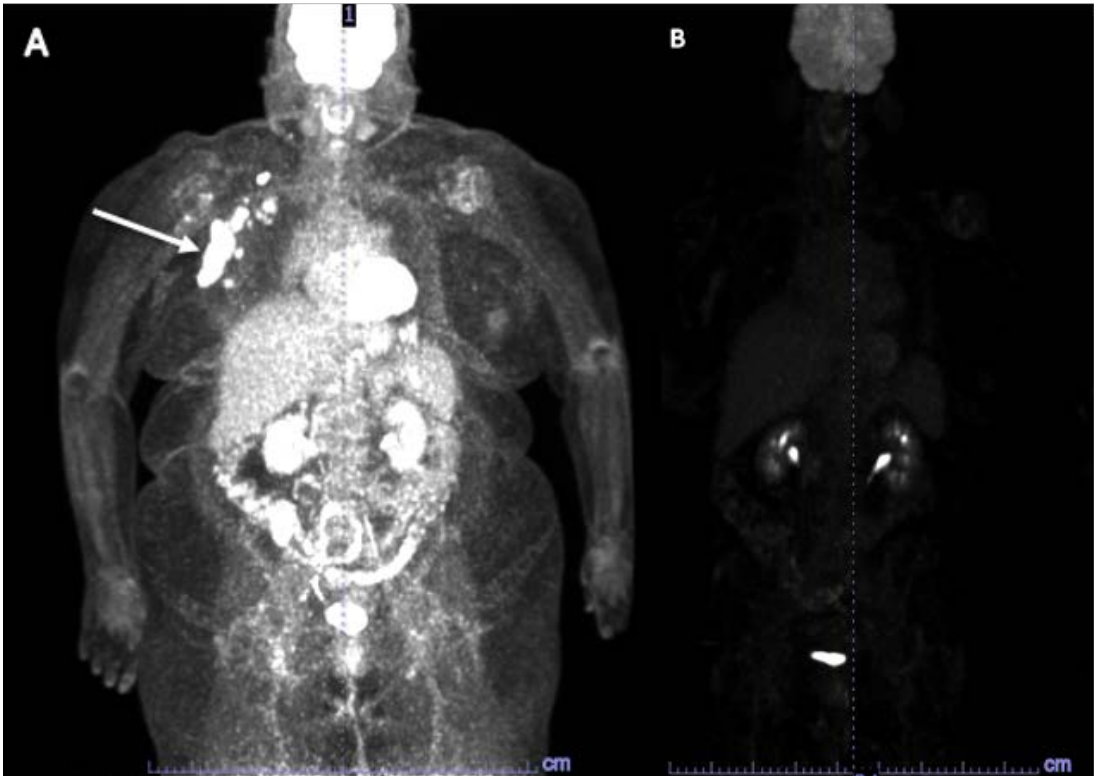


Figure 7: Maximum intensity projection sequences pre (A) and post-treatment (B) following six cycles of chemotherapy, axillary dissection, and radiation therapy. Findings: Resolution in right axillary lymphadenopathy. Technique: maximum intensity projection sequences of the axial fused PET scans in 6a and 6b.

SUMMARY TABLE

Table 1: Summary table of occult primary breast cancer

Occult Primary Breast Cancer	
Etiology	Approximately 70 percent are adenocarcinomas, 15 to 20 percent are poorly differentiated carcinomas, and an additional 10 percent represent poorly differentiated adenocarcinomas
Incidence	<1% of diagnosed breast cancers
Gender Ratio	Females more common than males
Age predilection	Increases with age
Risk factors	Late parity and family history of breast cancer
Treatment	Treat as a stage II breast cancer patient including chemotherapy and mastectomy
Prognosis	5-year survival rate: 81.6% 10-year survival rate: 68.8%
Findings on imaging	Mammogram often reveals axillary lymphadenopathy with no primary tumor. MRI microcalcifications and a spiculated well-demarcated mass with heterogenous enhancement. In addition, axillary lymphadenopathy is often seen.