## FIGURES



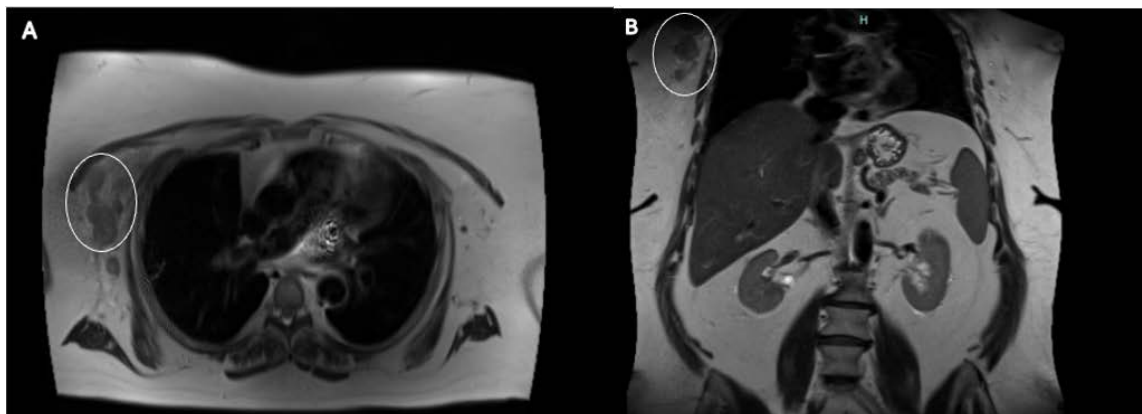

**Figure 1:** 66-year-old female with incidental right axillary lymphadenopathy found during routine abdominal MR surveillance for hemochromatosis. Findings: Several asymmetric large, enhancing right axillary lymph nodes suspicious for underlying malignancy, with primary breast cancer considered (white circle), which were not visualized on screening mammography six months prior. Technique: Axial (A) and coronal (B) T2 MRI of the abdomen without and without contrast (15 cc MultiHance).



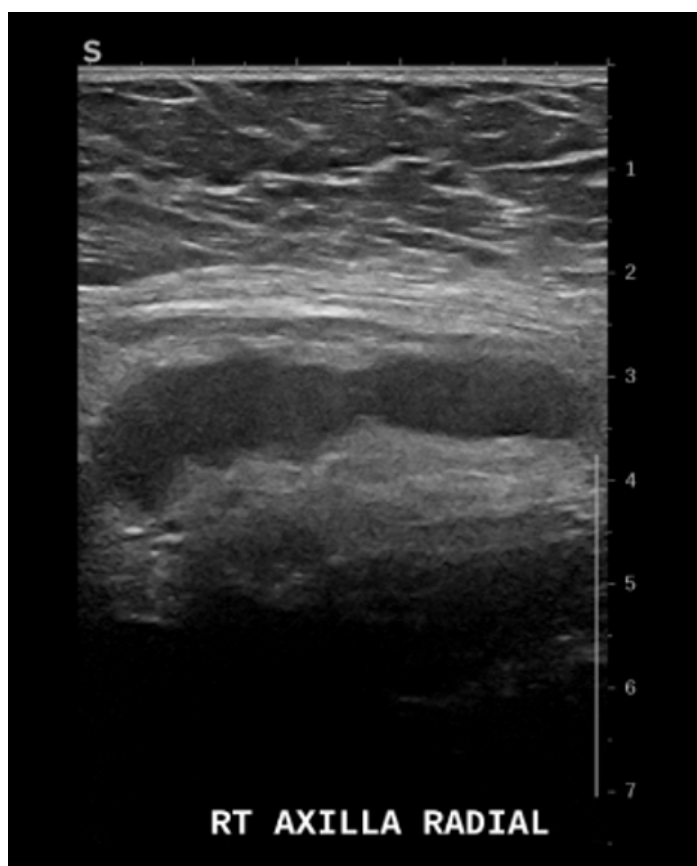

**Figure 2:** Diagnostic ultrasound following incidental finding of right axillary lymphadenopathy on MRI of the abdomen. Findings: Multiple level II lymph nodes (BI-RADS category 4), correlating with previous MRI findings. Biopsy of these lymph nodes was recommended for pathology and cytology. Technique: Diagnostic targeted greyscale right axillary ultrasound performed in a dedicated Breast Center.