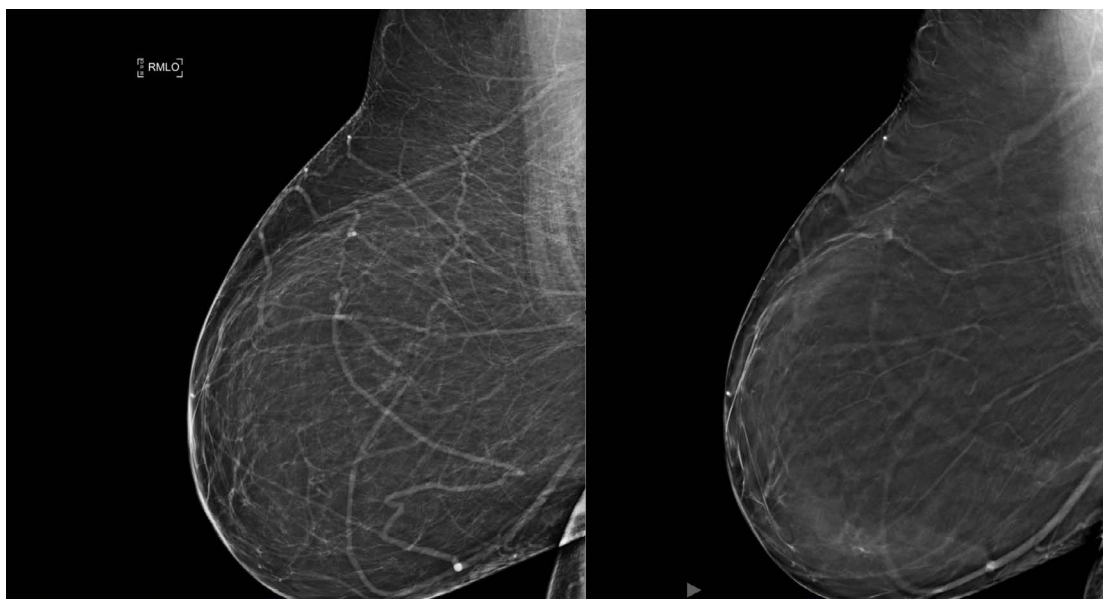
**Figure 3:** Right breast mammogram for a 66-year-old female found to have right axillary lymphadenopathy. Findings: No masses, calcifications, or other abnormalities were visualized within the right breast. No mammographic correlate of right axillary lymph nodes given depth of the lymph nodes. Technique: Diagnostic mammogram with right mediolateral oblique (left) and right mediolateral oblique with tomosynthesis (right).



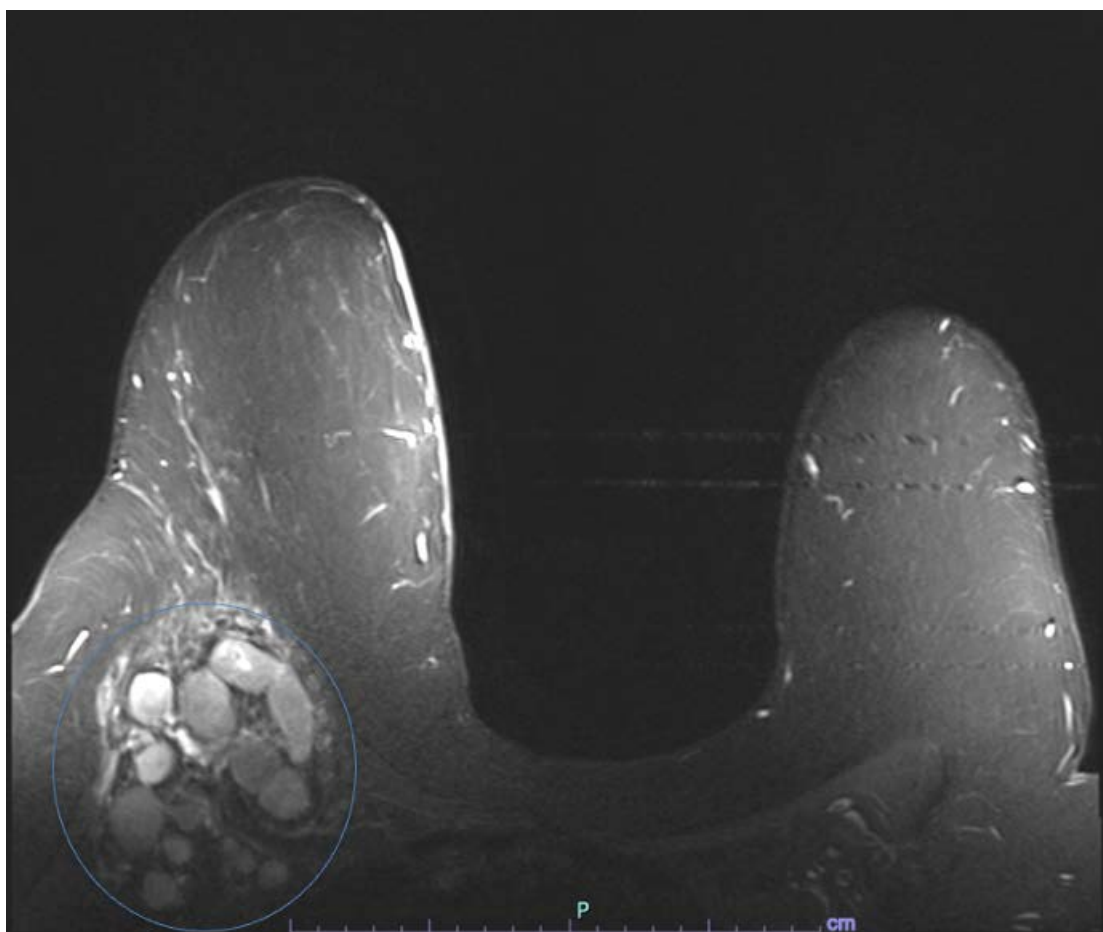

**Figure 4:** A 66-year-old female underwent bilateral breast MRI following biopsy proven right axillary lymph node, positive for metastatic invasive lobular carcinoma, to assess for site of primary breast malignancy. Findings: Bulky right axillary lymphadenopathy (blue circle) representing biopsy-proven metastatic breast carcinoma without suspicious finding in the right breast. Technique: Bilateral breast MRI (axial) using a 3T magnet performed with a dedicated 16 channel Sentinel breast coil. She received 0.1Mm/kg Multihance IV contrast 20 cc with a contrast delay of 20 seconds.