



Figure 5: Right axillary ultrasound following three cycles of chemotherapy to monitor therapeutic response. Findings: Decrease in size and cortical thickening of right axillary lymph nodes, with overall normalization of right axillary lymph nodes. Technique: Diagnostic targeted greyscale ultrasound of the right axilla.

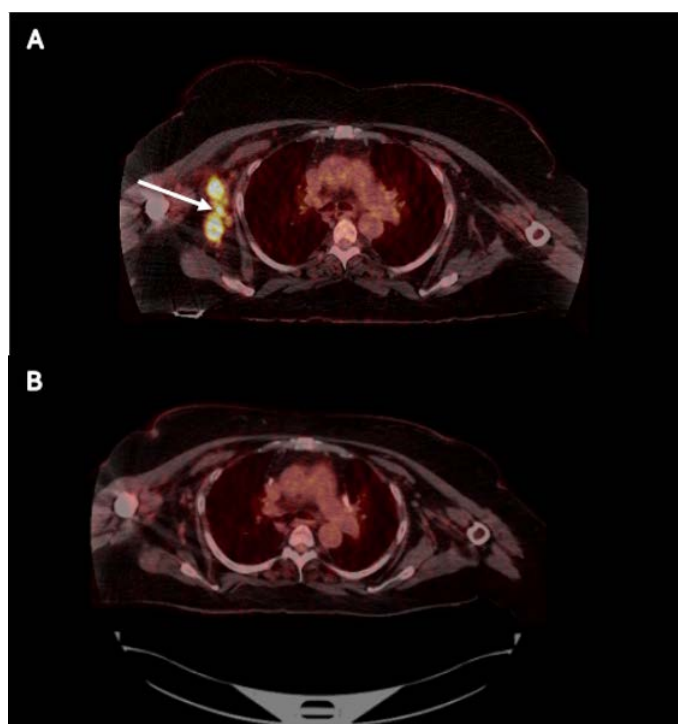

Figure 6: Pre (A) and post-treatment (B) PET scans following six cycles of chemotherapy, axillary dissection, and radiation therapy. Findings: Resolution of axillary lymphadenopathy (white arrow) between images A and B, the largest axillary lymph node in image A measured 2.1x3cm. Technique: axial fused PET scans over CT. Images were obtained from the base of the skull to mid-thigh 60 minutes after administration of the radiotracer, F-18 FDG. CT images were obtained without IV contrast for attenuation correction and localization.