

Analysis Report: Aneurysm

Patient Demographics

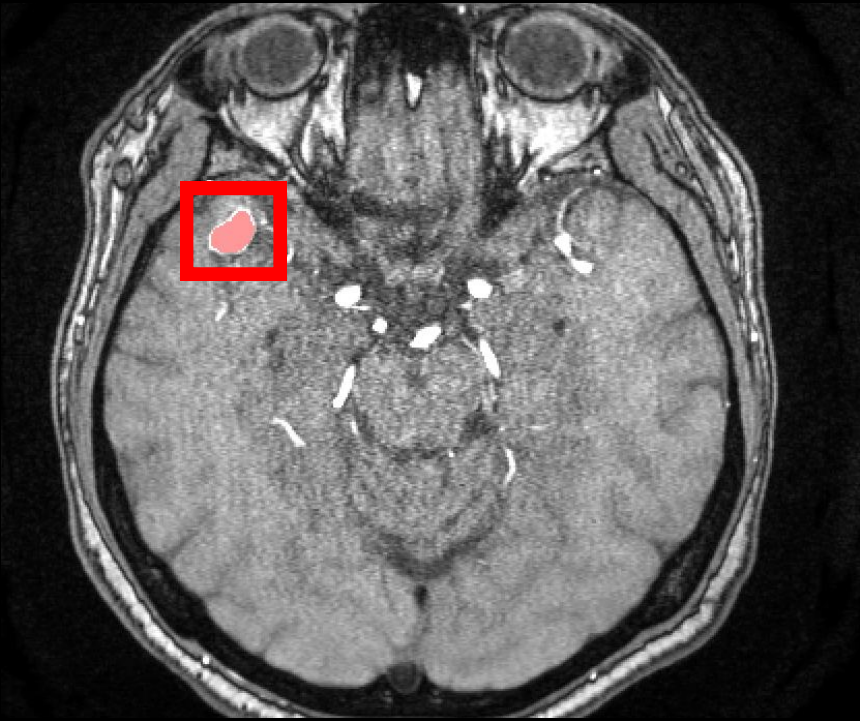

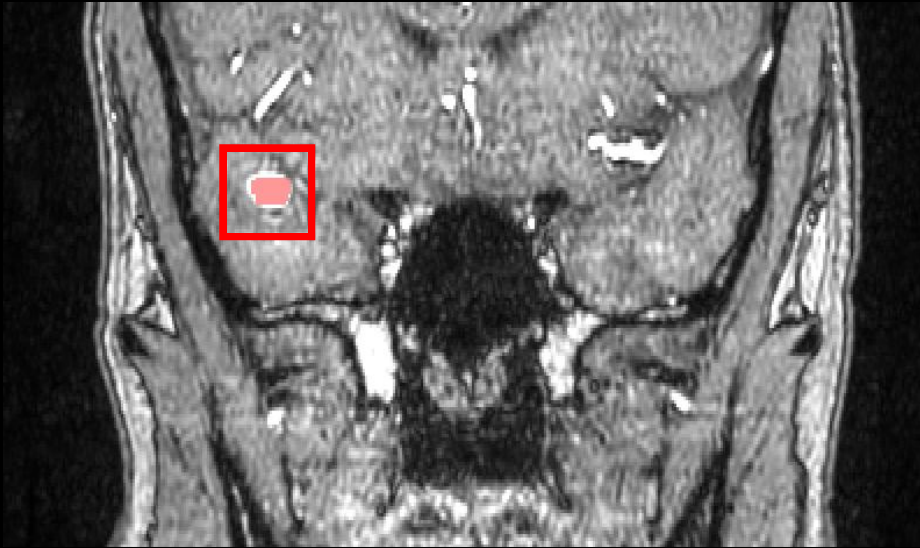

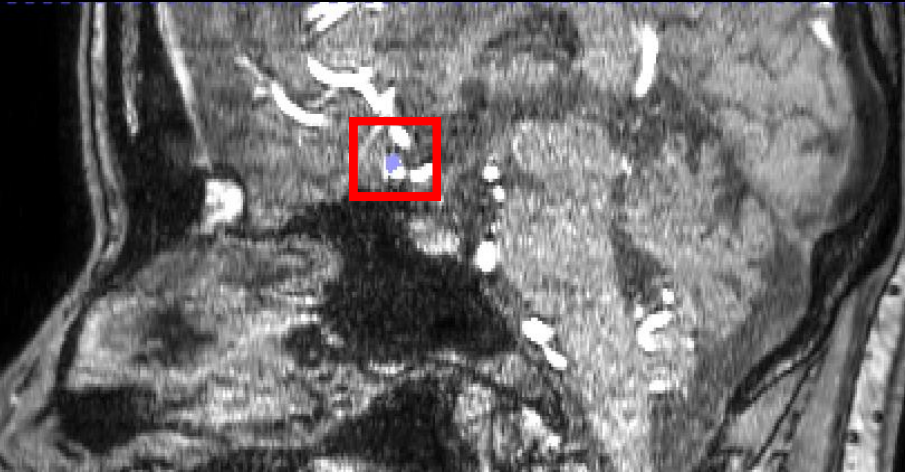


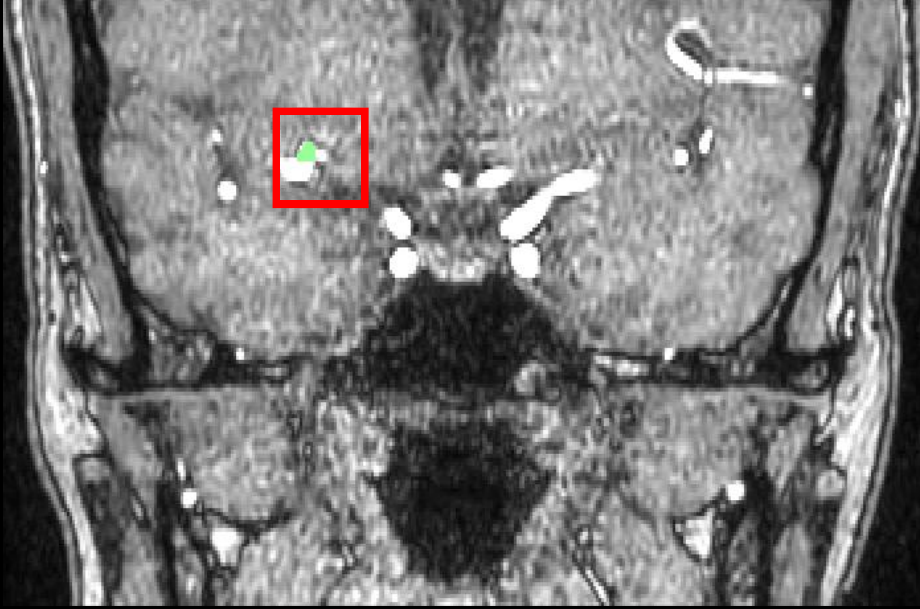
Patient ID	Patient Name
202111220000002	PT00002
Sex	Date of Birth (Age)
Female	1970-01-01 (55)

Image Information

Sequence	Scan Date
TOF MRA	2014-07-23 (45)

Aneurysm Suspected

Total Counts: 3

	Axial	Sagittal	Coronal
Aneurysm #1	<div><div>A</div><div></div><div><div>R</div><div>L</div></div></div>	<div><div>S</div><div></div><div><div>L</div><div>P</div></div></div>	<div><div>S</div><div></div><div><div>R</div><div>L</div></div></div>
Aneurysm #2	<div><div>P</div><div>8 / 256</div><div>A</div><div></div><div><div>R</div><div>L</div></div></div>	<div><div>I</div><div>128 / 256</div><div>S</div><div></div><div><div>L</div><div>P</div></div></div>	<div><div>I</div><div>128 / 256</div><div>S</div><div></div><div><div>R</div><div>L</div></div></div>
Aneurysm #3	<div><div>P</div><div>8 / 256</div><div>A</div><div></div><div><div>R</div><div>L</div></div></div>	<div><div>I</div><div>128 / 256</div><div>S</div><div></div><div><div>L</div><div>P</div></div></div>	<div><div>I</div><div>128 / 256</div><div>S</div><div></div><div><div>R</div><div>L</div></div></div>