A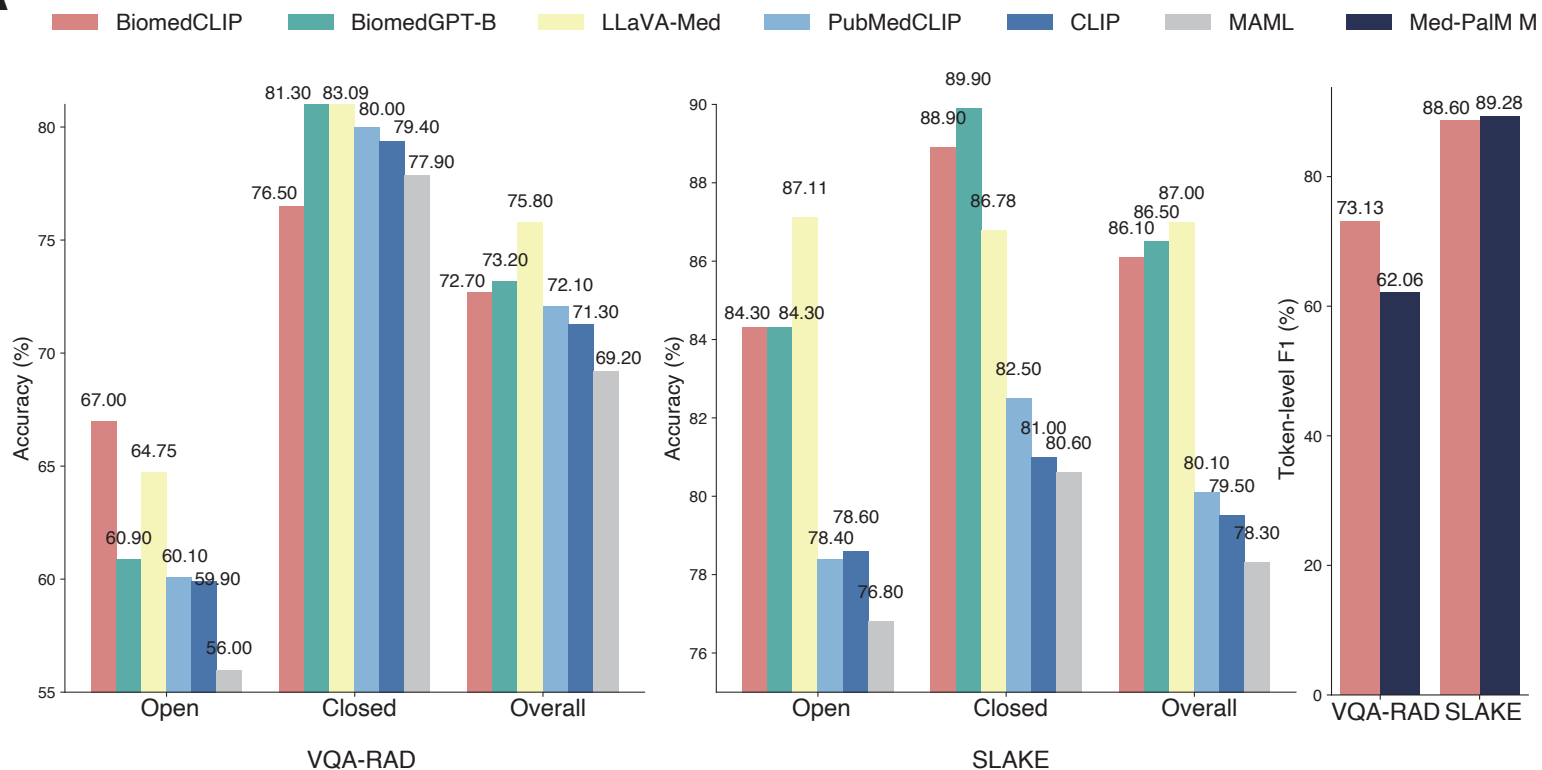 **B**

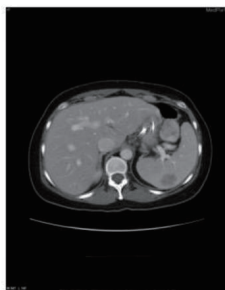

Question:

Are there multiple or just 1 metastatic focus?

Answer:

one

MEVF:

right chest ✗

QCR:

no ✗

PubMedCLIP:

yes ✗

BiomedCLIP:

right lobe of liver ✗

C

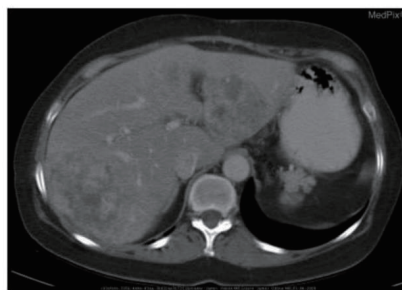

What are the hyperdensities on the periphery of the image?

ribs

storage of urine ✗

intestine ✗

spinal cord ✗

ribs ✓

D

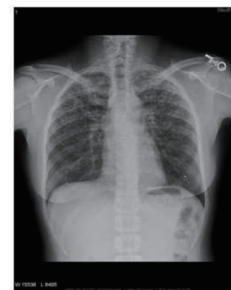

What is the biological sex of the patient?

female

inflammation ... ✗

treat brain diseases ... ✗

nodule ✗

female ✓