Predicted as debris



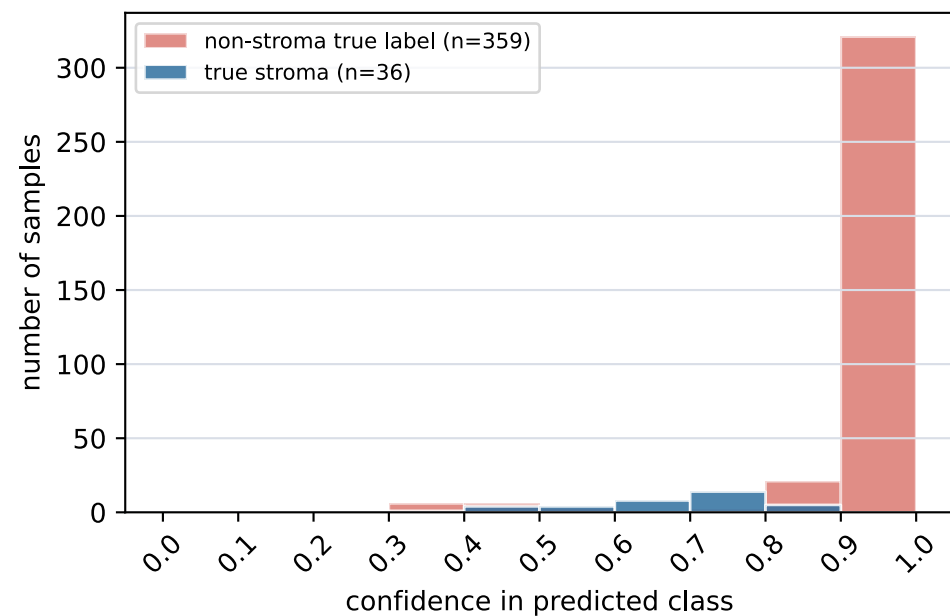

Predicted as smooth muscle



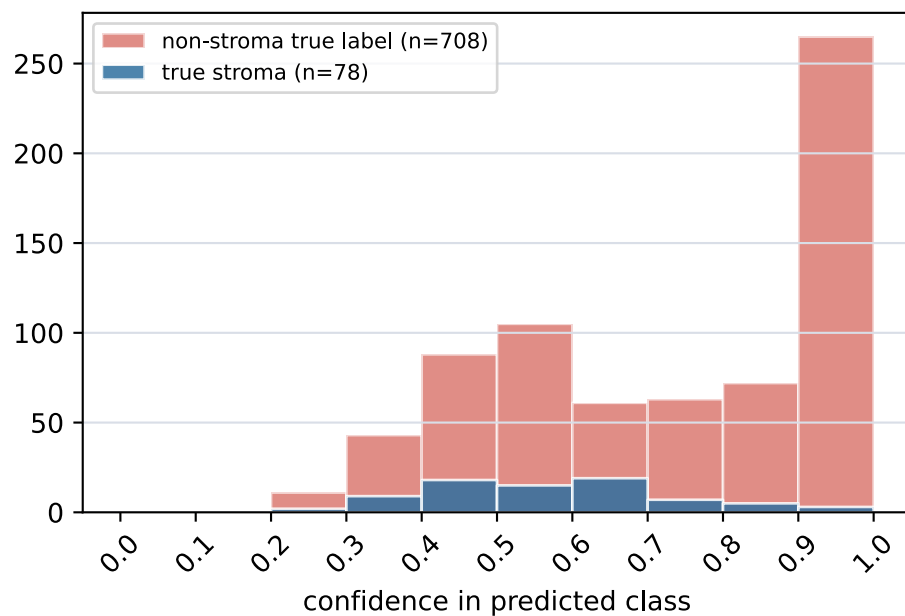

Predicted as colorectal adenocarcinoma epithelium

