Adipose



Background



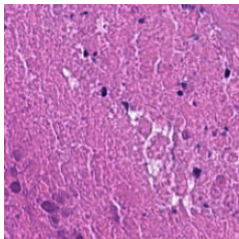

Debris



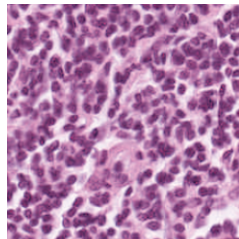

Lymphocytes



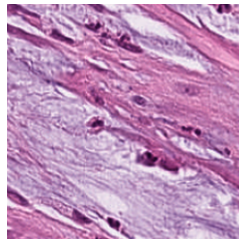

Mucus



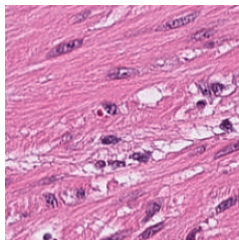

Smooth muscle



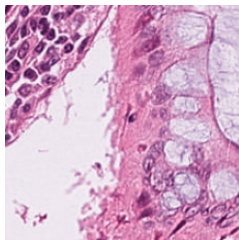

Normal colon
mucosa



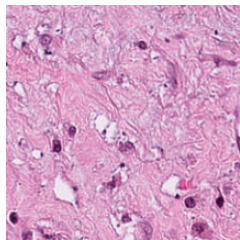

Cancer-associated
stroma



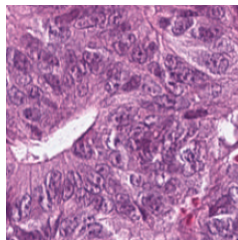

Colorectal
adenocarcinoma
epithelium