(a) 3D CT volume

axial slice stack



Benign patient

axial slice stack



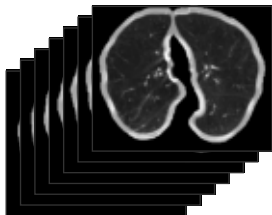

Malignant patient

(b) Representative axial slices



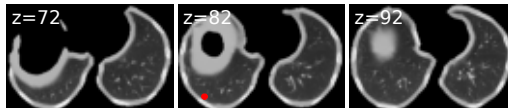

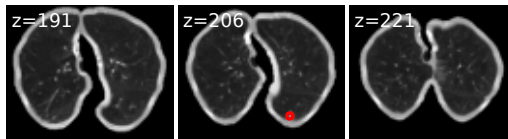

(c) Nodule close-up

