10 things you need to know to be a successful fMRI researcher

Peter A. Bandettini, Ph.D

Unit on Functional Imaging Methods
&
3T Neuroimaging Core Facility

Laboratory of Brain and Cognition
National Institute of Mental Health

The 10 Things

1. The Scanning Technique (MRI)
2. Necessary Technical skills and/or People
3. Imaging and Processing steps
4. Types of Functional Contrast
5. Details of Functional Contrast
6. Types of Artifacts
7. Methods to Bypass or Remove Artifacts
8. Types of Applications
9. Limits of Techniques and Applications
10. Some “rules of thumb”

The 10 Things

1. The Scanning Technique (MRI)
2. Necessary Technical skills and/or People
3. Imaging and Processing steps
4. Types of Functional Contrast
5. Details of Functional Contrast
6. Types of Artifacts
7. Methods to Bypass or Remove Artifacts
8. Types of Applications
9. Limits of Techniques and Applications
10. Some “rules of thumb”

General Electric 3 Tesla Scanner

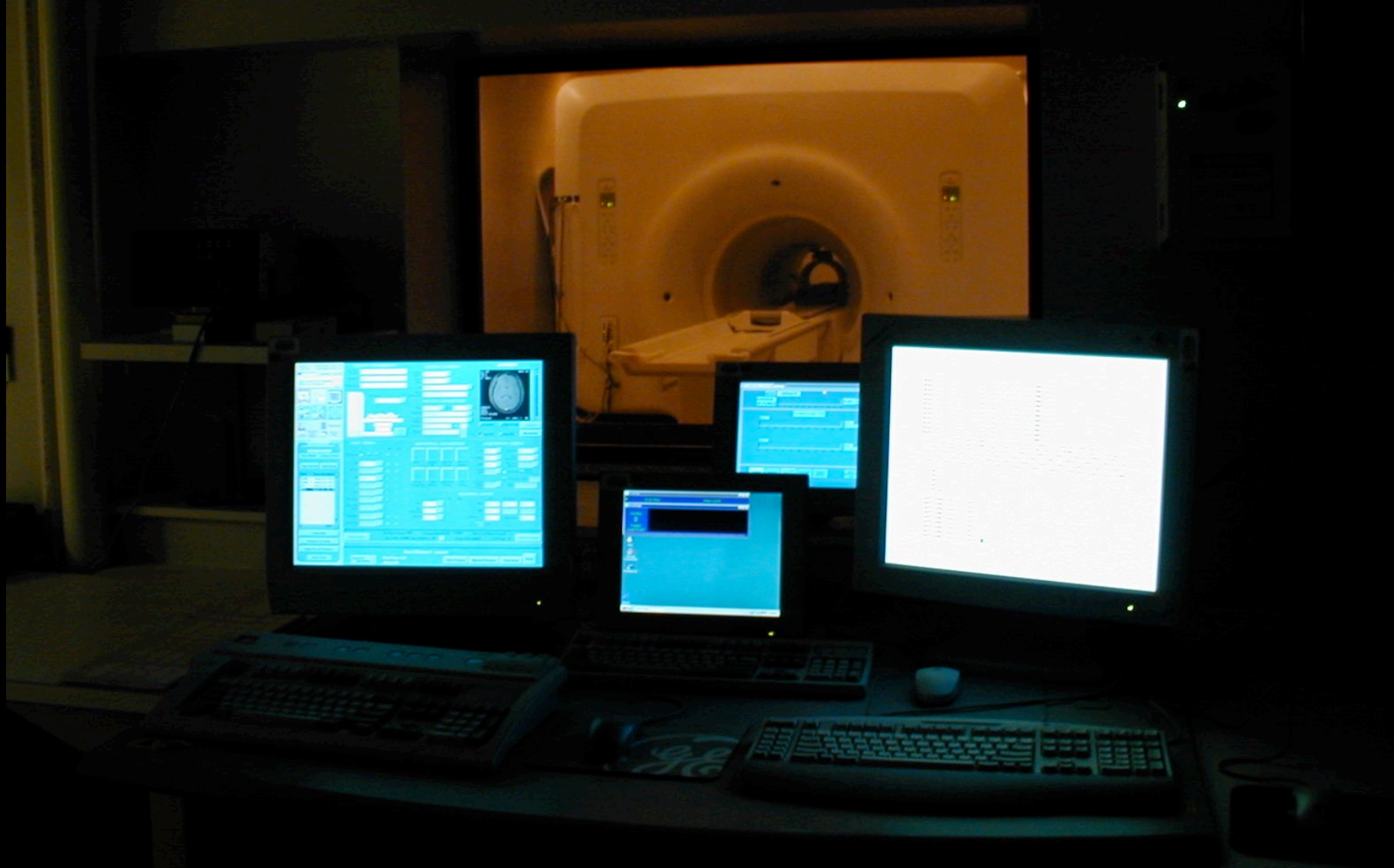

Imaging System Components

Gradient Coil
Shim Coils
Main Magnet
RF Coil

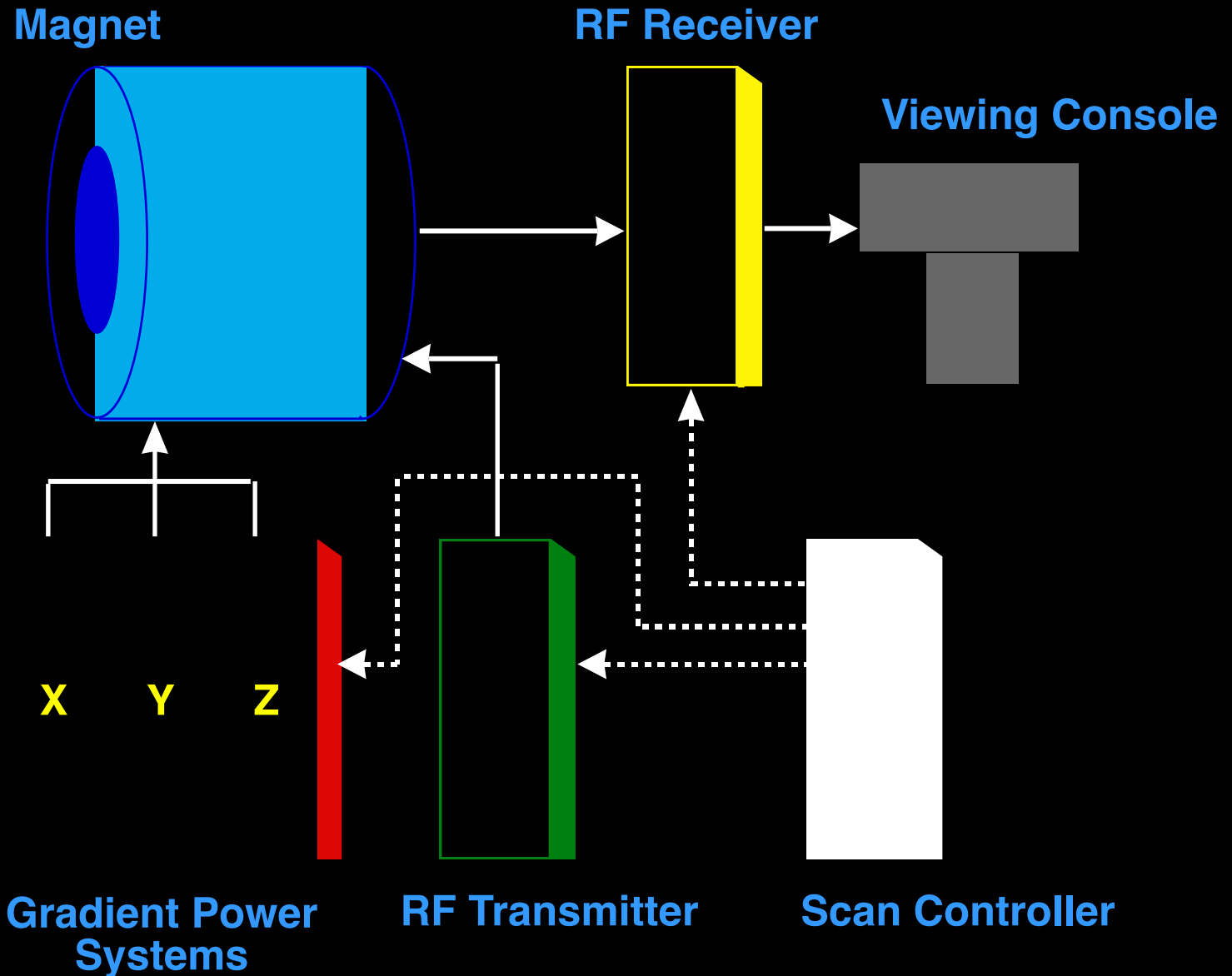

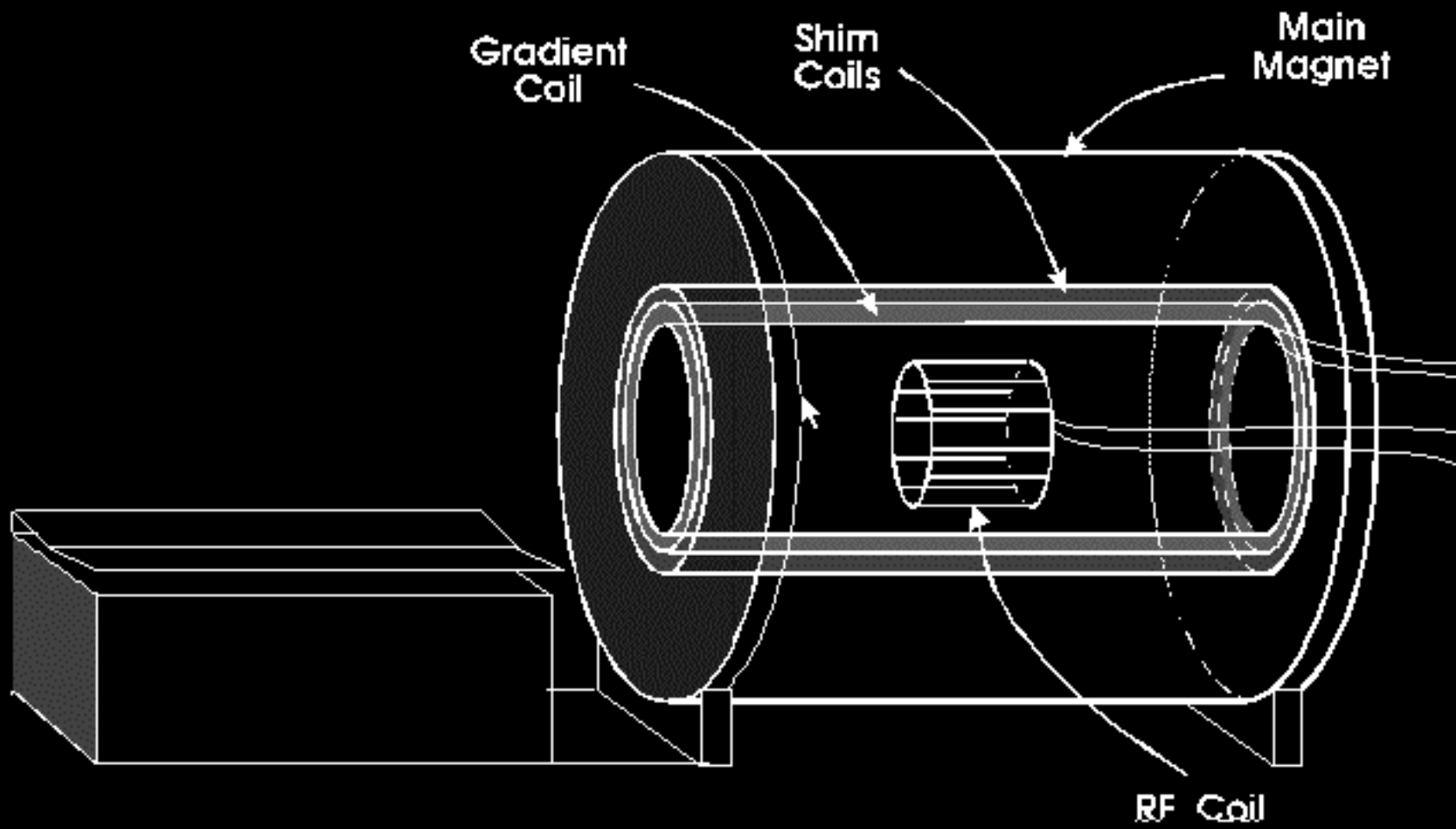

To perform an MRI Experiment:

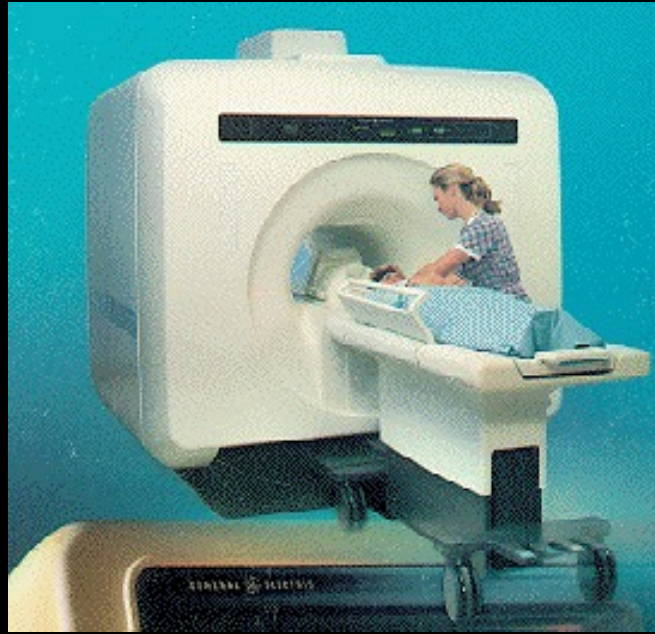

1. Place patient in magnet
2. Send in a radio frequency (RF) wave
3. Turn off the RF wave.
4. Patients emits a signal
5. Image is reconstructed

The Concept of Contrast (or Weighting)

- *Contrast* = difference in RF signals — emitted by water protons — between different tissues
- Example: gray-white contrast is possible because T1 is different between these two types of tissue

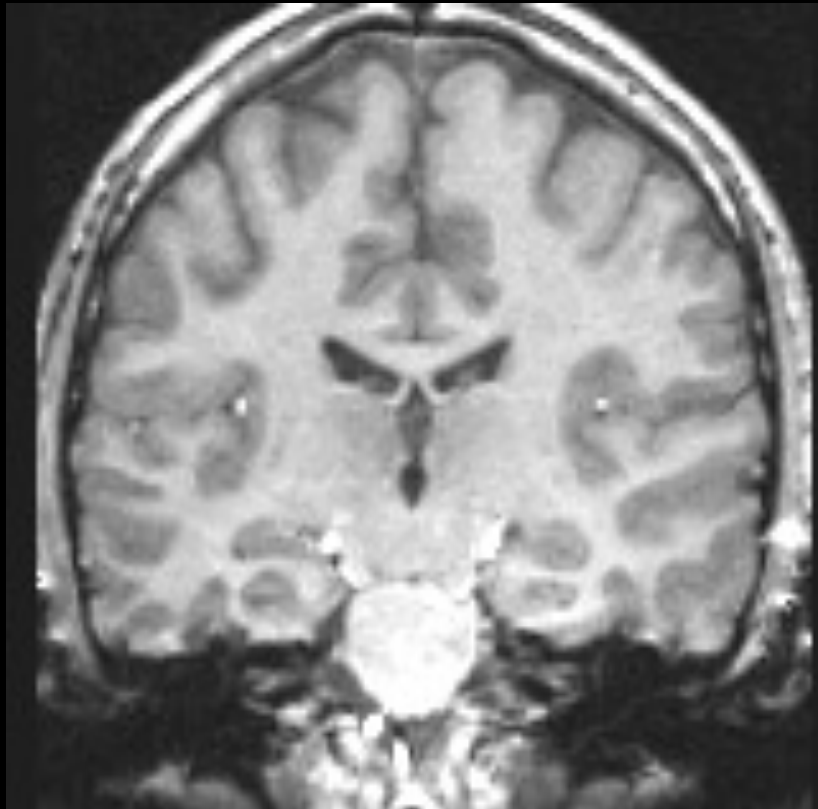

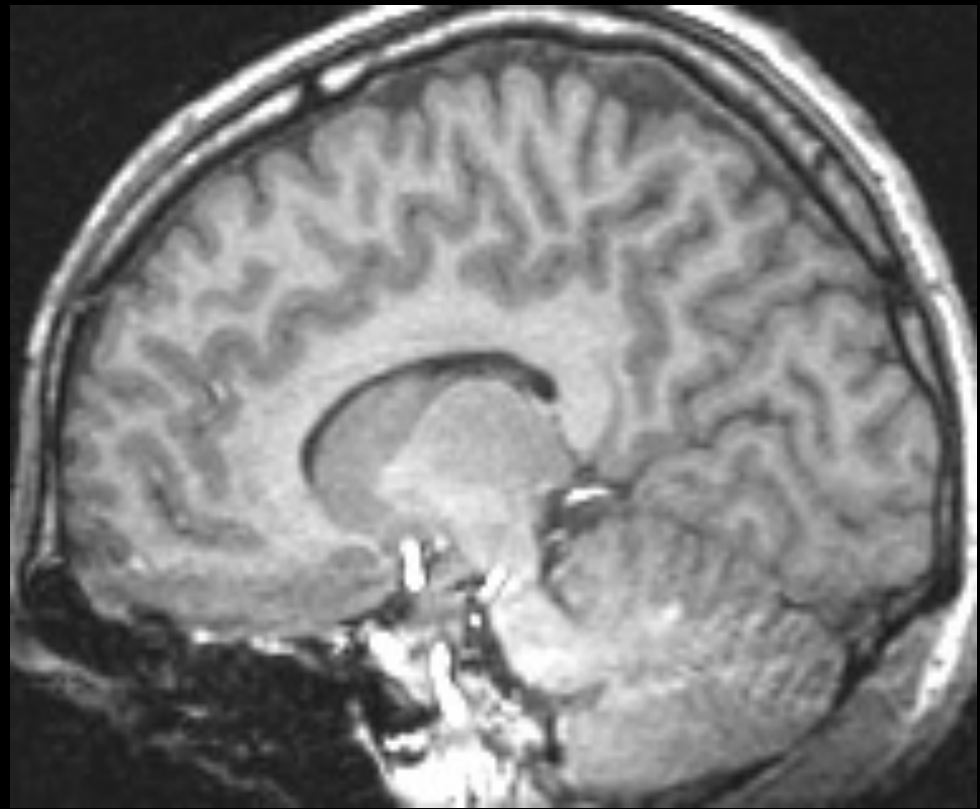

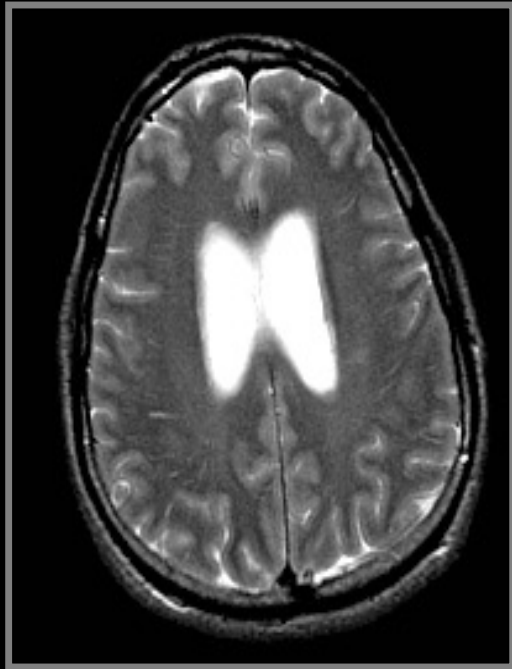

Anatomic

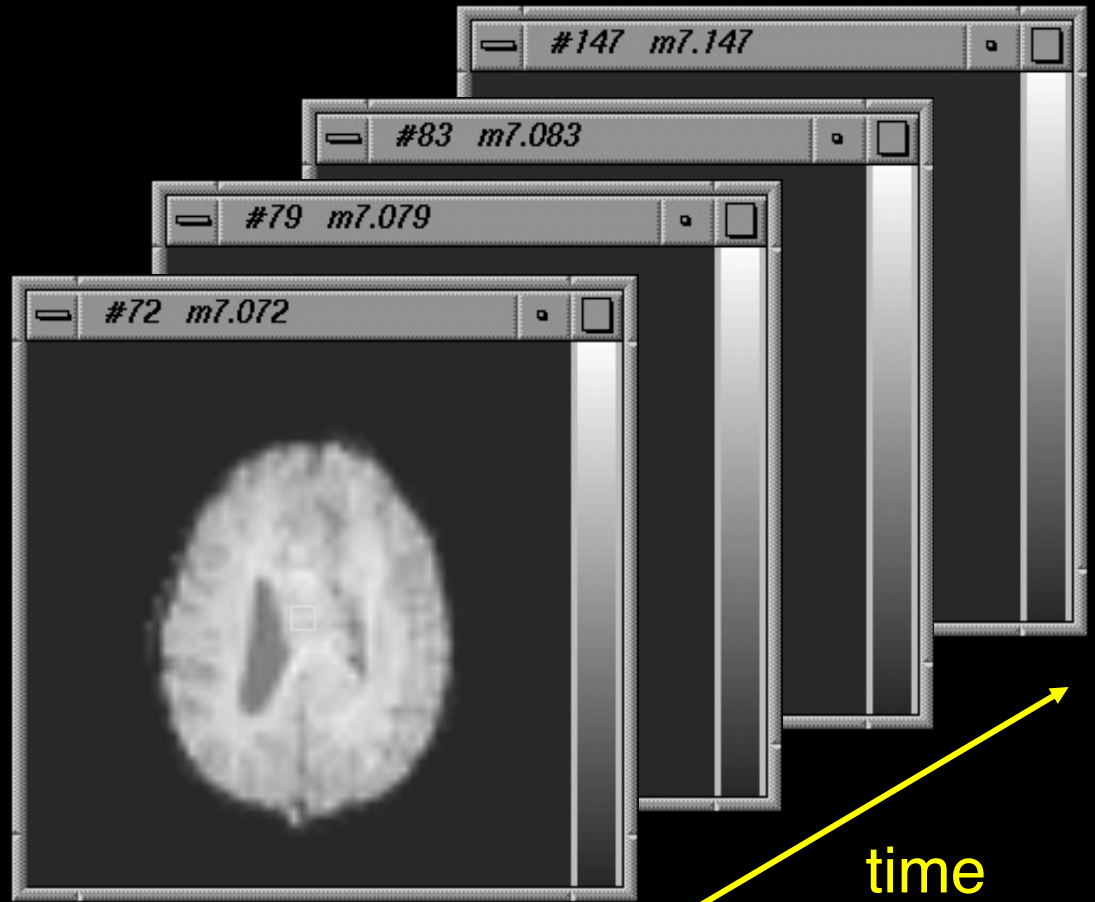

Functional

Echo-Planar Imaging

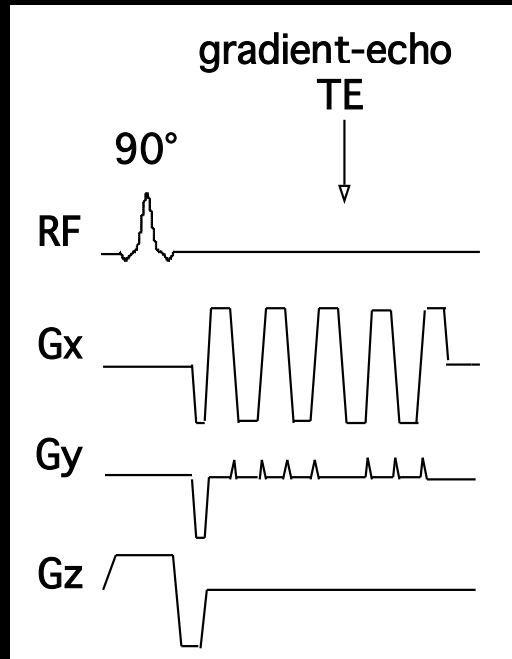

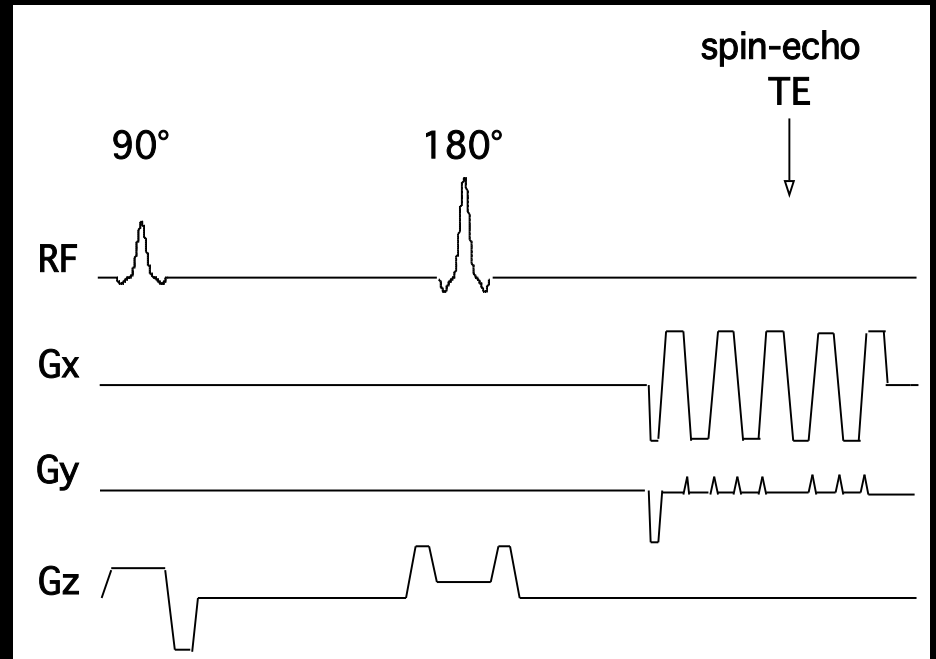

Single Shot Imaging

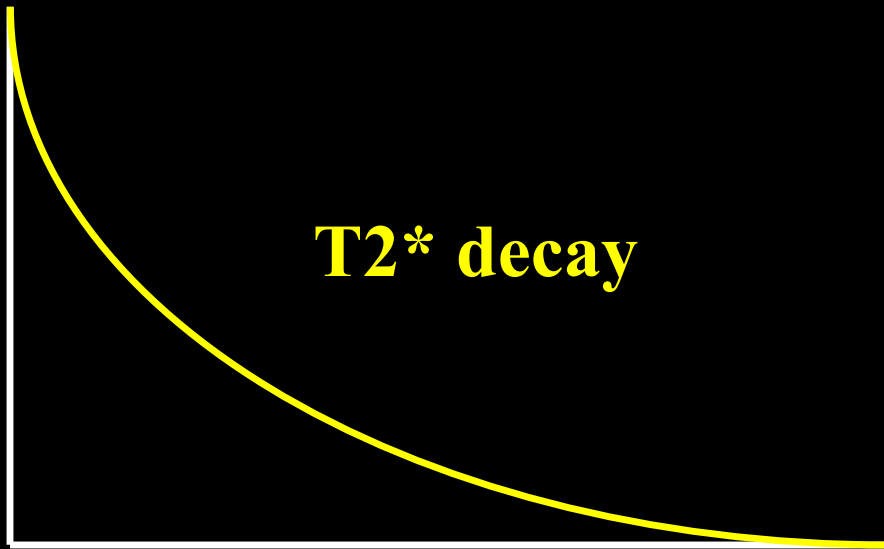

≈ 20 to 40 ms

Imaging System Components

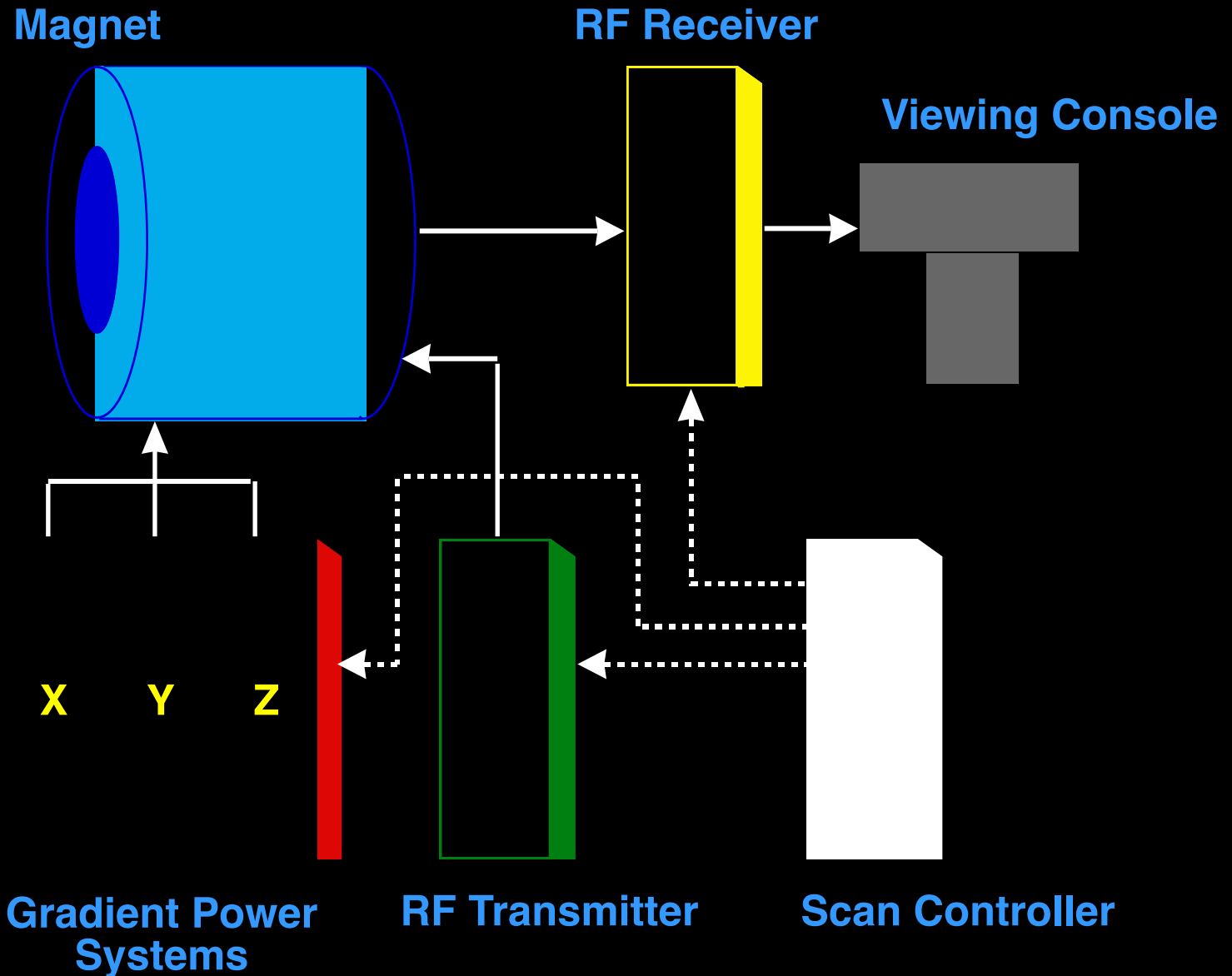

1991-1992

1992-1999

2 G/cm, 350 T/m/s

4 G/cm, 150 T/m/s

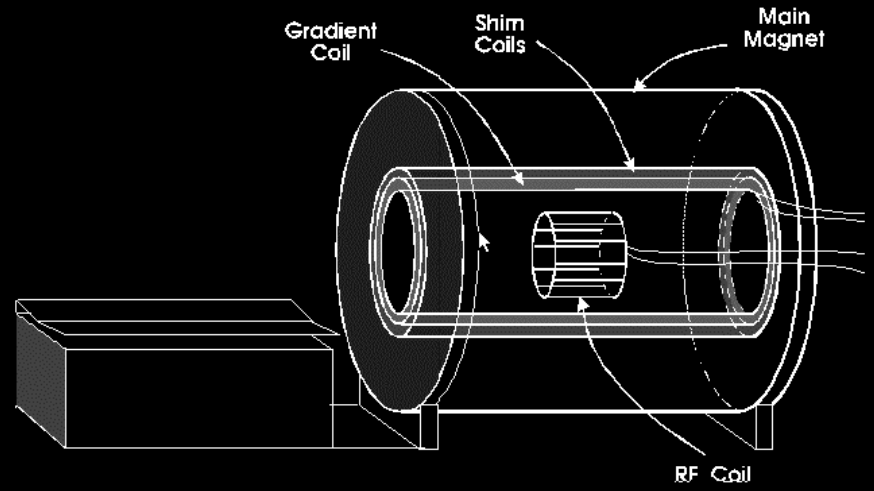

10 G/cm, 1000 T/m/s

The use of fMRI to Investigate Brain Function

Where?

When?

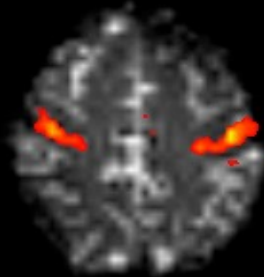

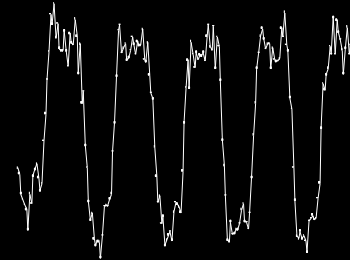

How much?

How to get the brain to do what we want it to do in the context of an fMRI experiment?

The 10 Things

1. The Scanning Technique (MRI)
2. Necessary Technical skills and/or People
3. Imaging and Processing steps
4. Types of Functional Contrast
5. Details of Functional Contrast
6. Types of Artifacts
7. Methods to Bypass or Remove Artifacts
8. Types of Applications
9. Limits of Techniques and Applications
10. Some “rules of thumb”

Minimum Staff

Physicist (or Engineer)
Computer Specialist
Scanning Technologist
Researcher and team

- -paradigm design
- -paradigm construction
- -processing
- -interpretation

The 10 Things

1. The Scanning Technique (MRI)
2. Necessary Technical skills and/or People
3. Imaging and Processing steps
4. Types of Functional Contrast
5. Details of Functional Contrast
6. Types of Artifacts
7. Methods to Bypass or Remove Artifacts
8. Types of Applications
9. Limits of Techniques and Applications
10. Some “rules of thumb”

Imaging and Processing Steps

- Shimming
- Localizer
- High resolution anatomical image
- Functional time series collection
- Image reconstruction
- Time series analysis
  - Registration
  - Correlation, Regression, t-test, etc..
  - Statistical threshold
  - Display
  - Image normalization
  - Multiple subject comparison
- Interpretation

The 10 Things

1. The Scanning Technique (MRI)
2. Necessary Technical skills and/or People
3. Imaging and Processing steps
4. Types of Functional Contrast
5. Details of Functional Contrast
6. Types of Artifacts
7. Methods to Bypass or Remove Artifacts
8. Types of Applications
9. Limits of Techniques and Applications
10. Some “rules of thumb”

A Primary Challenge:

...to make progressively more precise inferences using fMRI without making too many assumptions about non-neuronal physiologic factors.

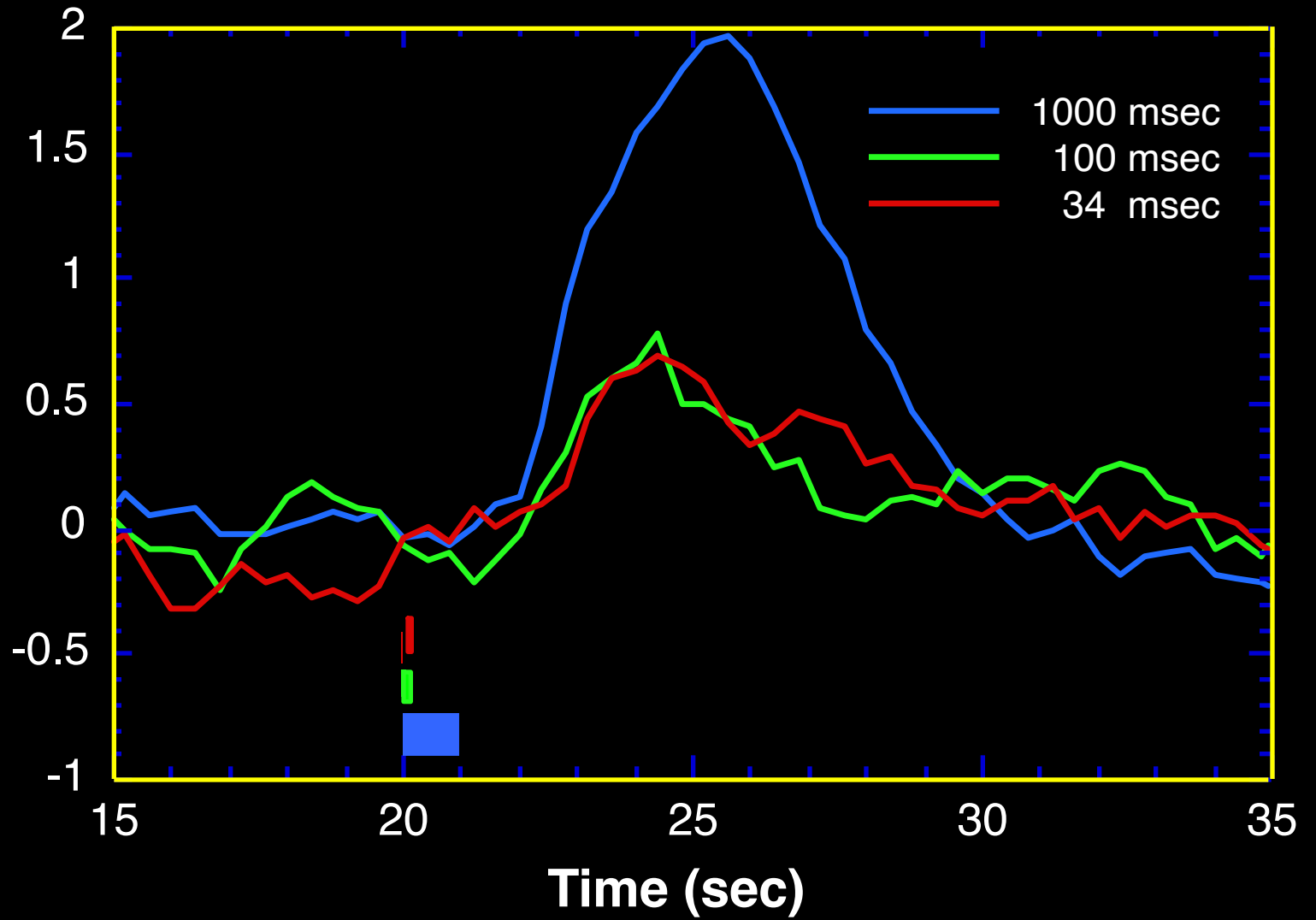

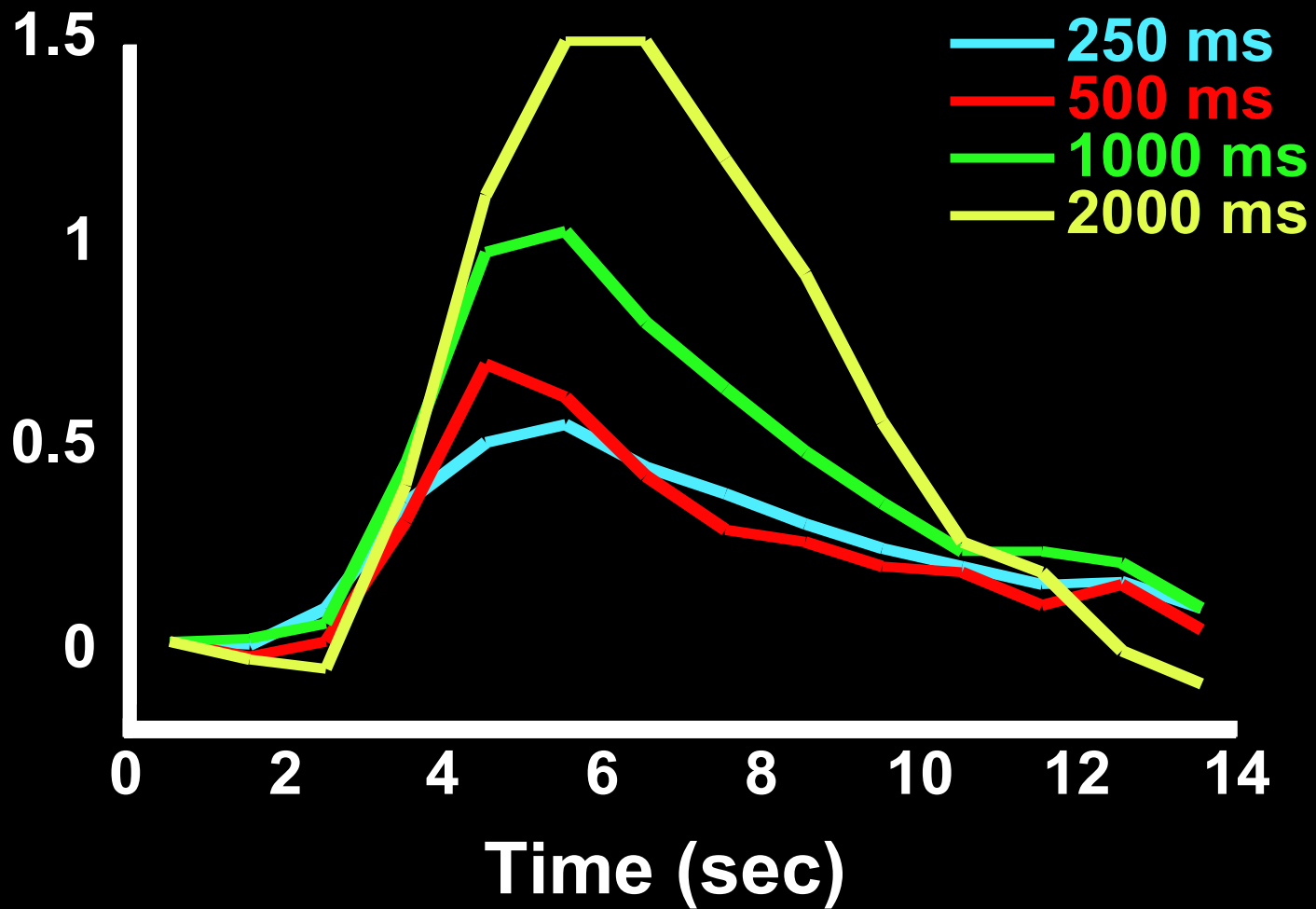

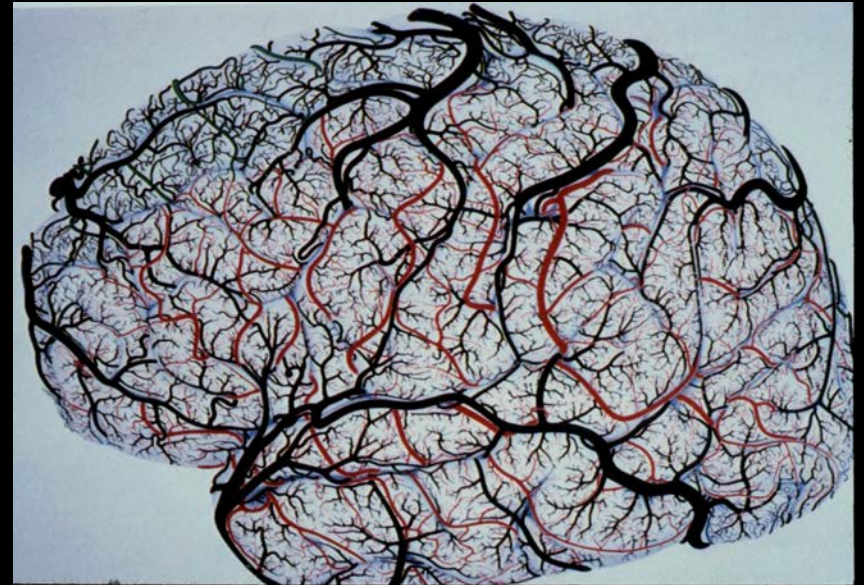

Contrast in Functional MRI

- **Blood Volume**
  - Contrast agent injection and time series collection of T2* or T2 - weighted images
- **BOLD**
  - Time series collection of T2* or T2 - weighted images
- **Perfusion**
  - T1 weighting
  - Arterial spin labeling
- **$CMRO_2$**
  - BOLD and Perfusion w/

  Normalization to Global Perfusion Change

Resting Active

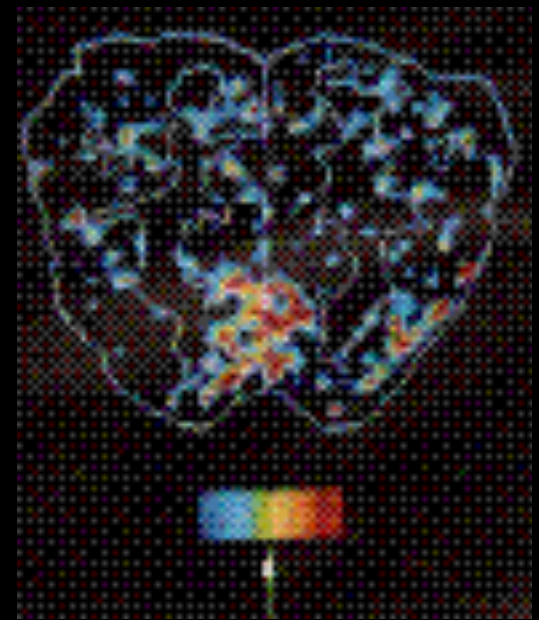

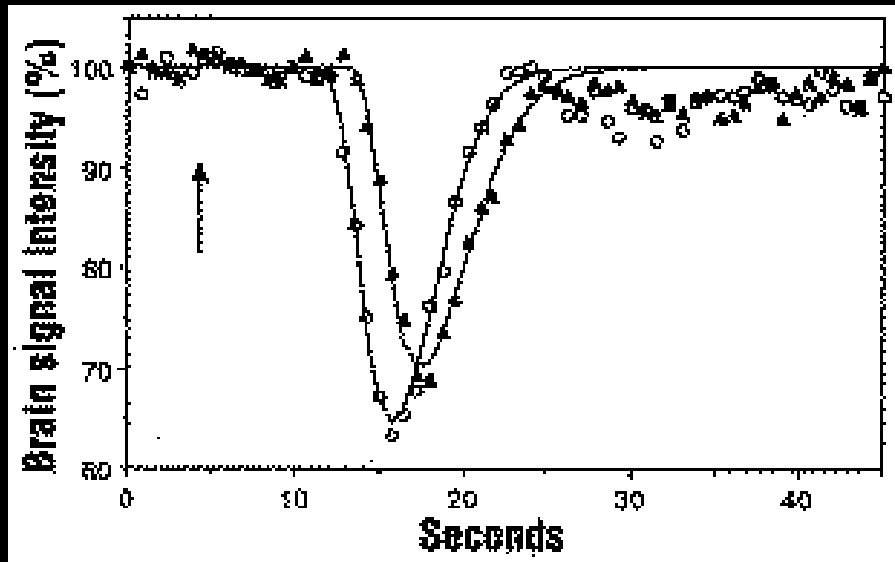

Photic Stimulation

MRI Image showing activation of the Visual Cortex

From Belliveau, et al. Science Nov 1991

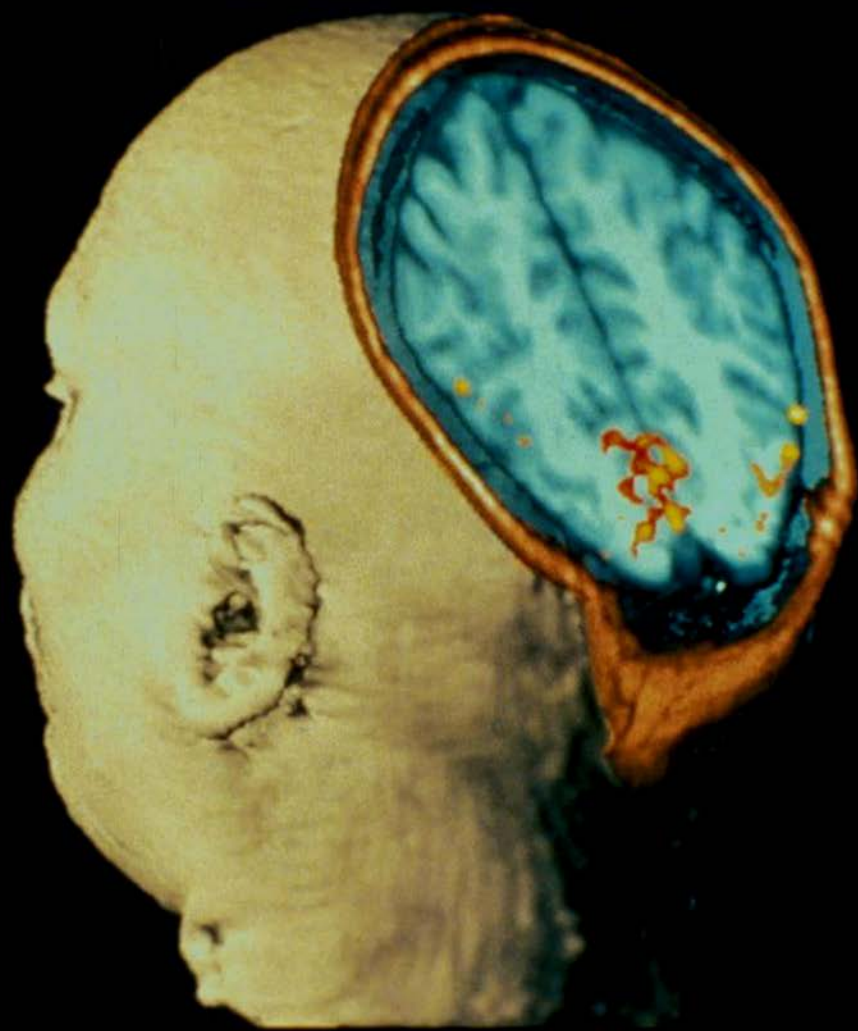

Susceptibility-Induced Field Distortion in the Vicinity of a Microvessel $\perp$ to B_o.

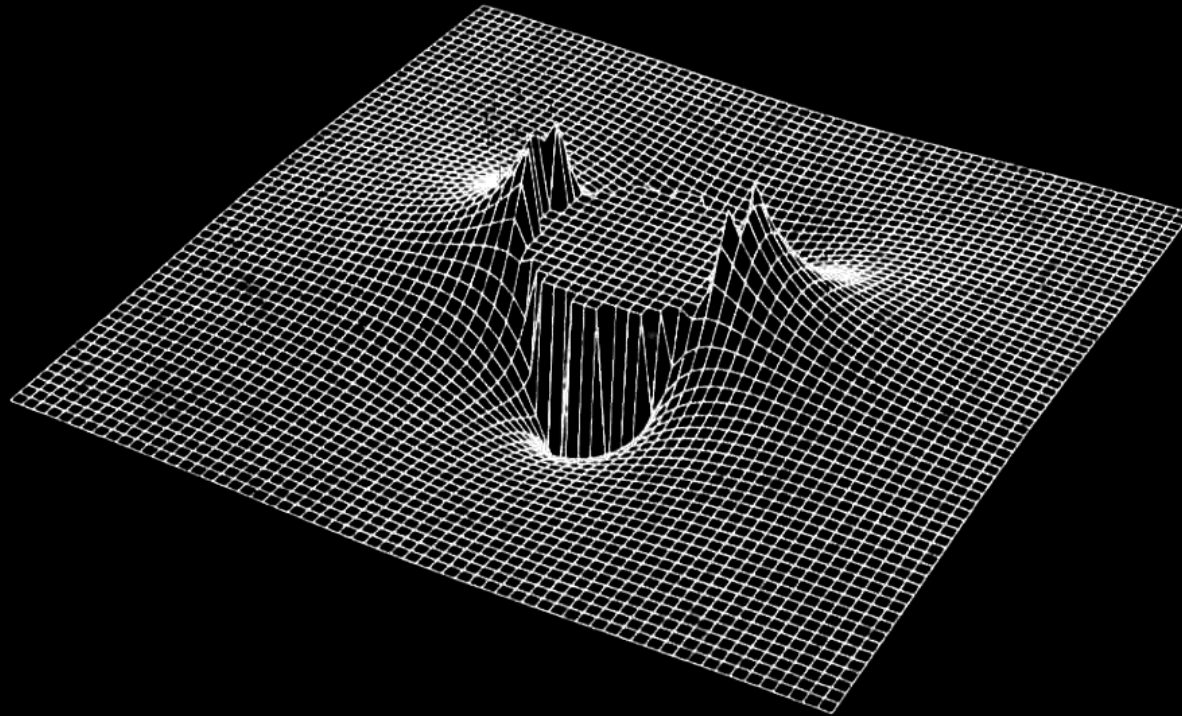

BOLD Contrast in the Detection of Neuronal Activity

Cerebral Tissue Activation

↓

Local Vasodilation

↓

Increase in Cerebral Blood Flow and Volume → Oxygen Delivery Exceeds Metabolic Need

↓

Increase in Capillary and Venous Blood Oxygenation

↓

Decrease in Deoxy-hemoglobin

Deoxy-hemoglobin: paramagnetic
Oxy-hemoglobin: diamagnetic

↓

Decrease in susceptibility-related intravoxel dephasing → Increase in T2 and T2*

↓

Local Signal Increase in T2 and T2* - weighted sequences

The BOLD Signal

Blood Oxygenation Level Dependent (BOLD) signal changes

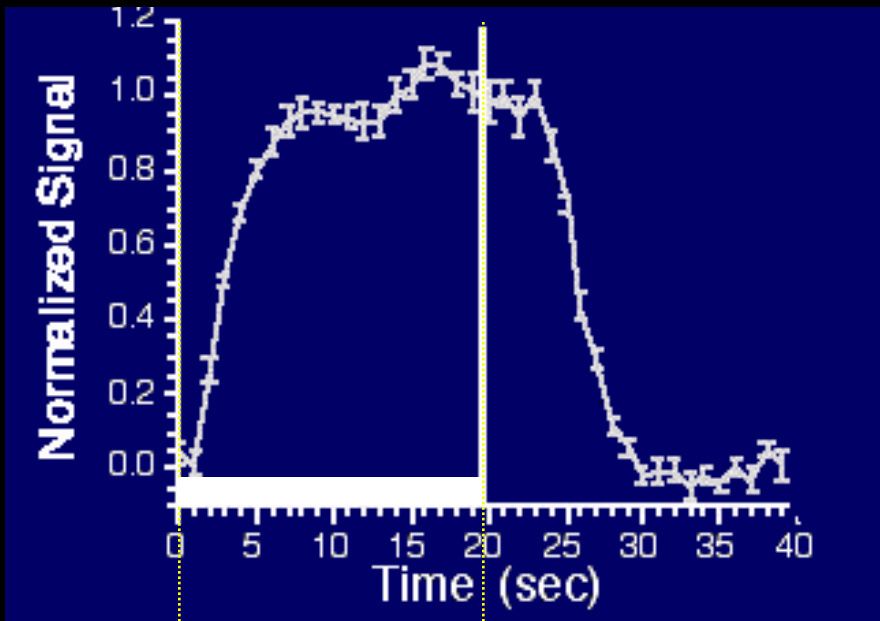

task

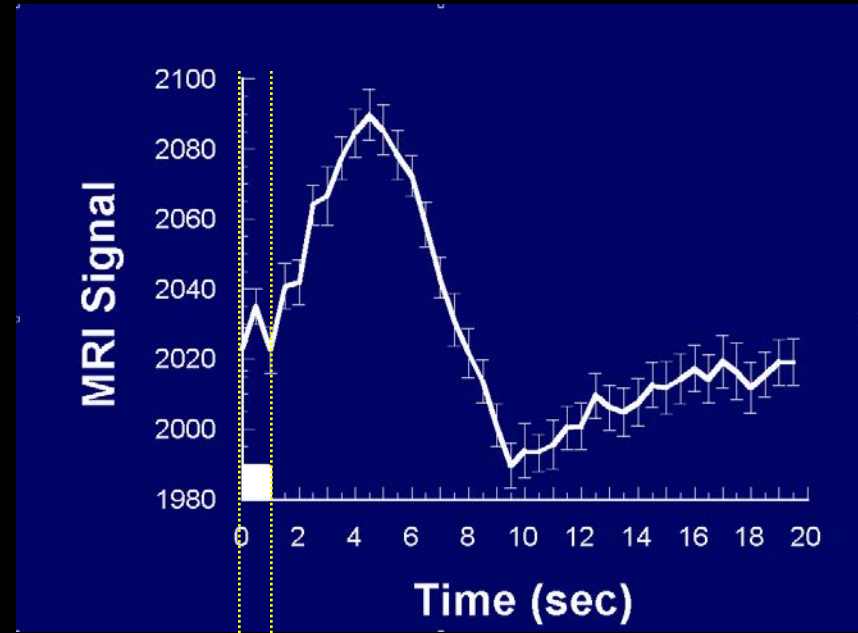

task

Alternating Left and Right Finger Tapping

~ 1992

Creating a Functional Image

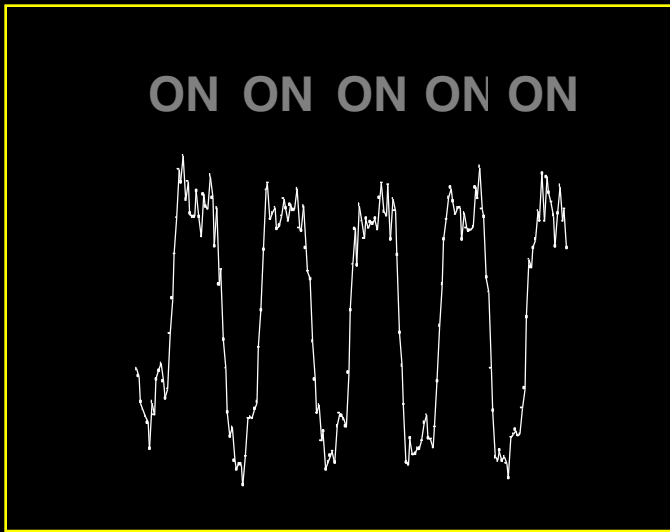

Signal Time Course

X

Reference Function

=

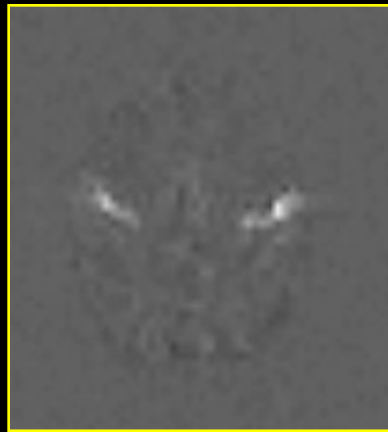

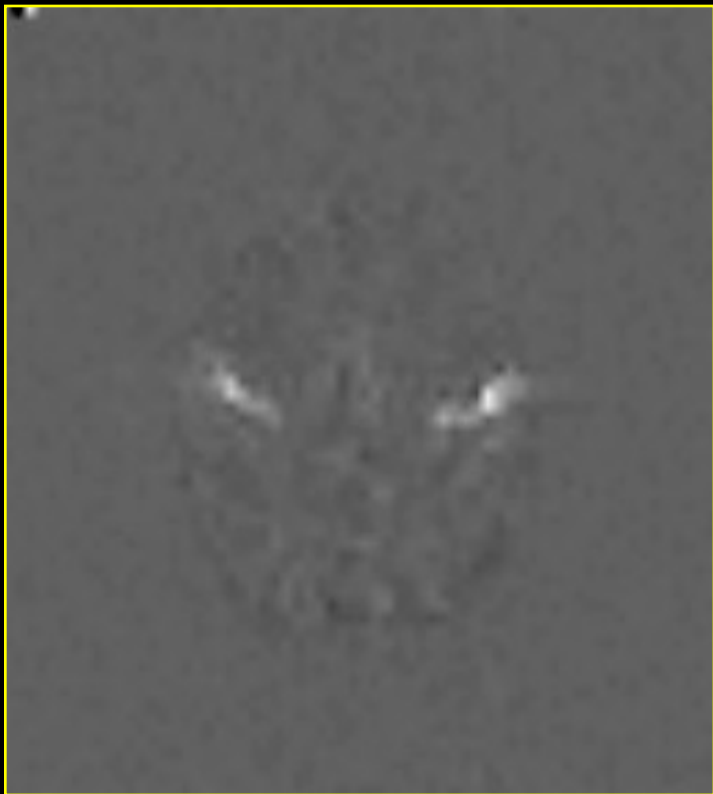

Cross Correlation Image

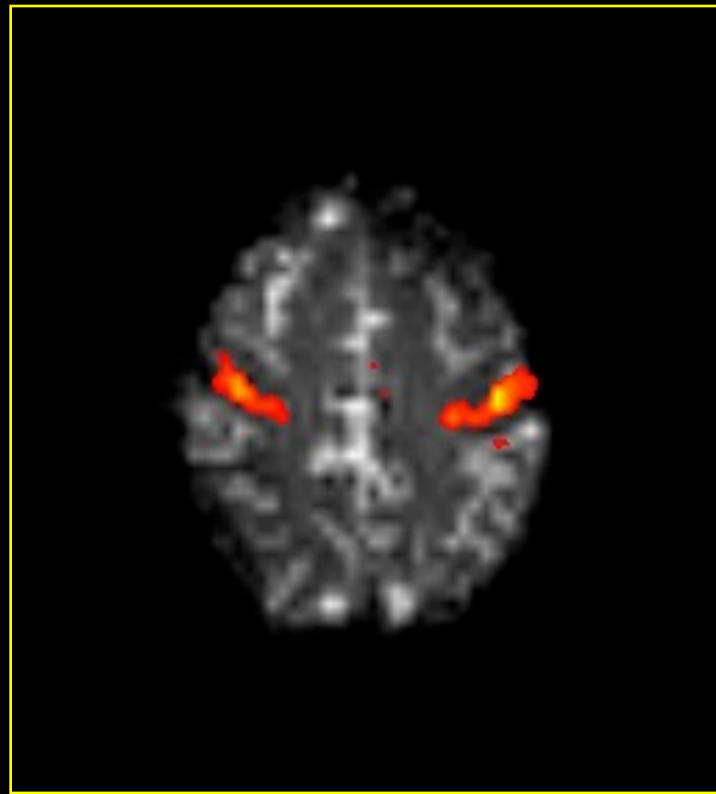

Cross Correlation Image
Anatomical Image

Perfusion / Flow Imaging

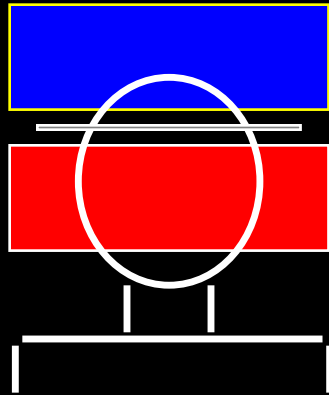

TI (ms)	FAIR	EPISTAR
200		
400		
600		
800		
1000		
1200		

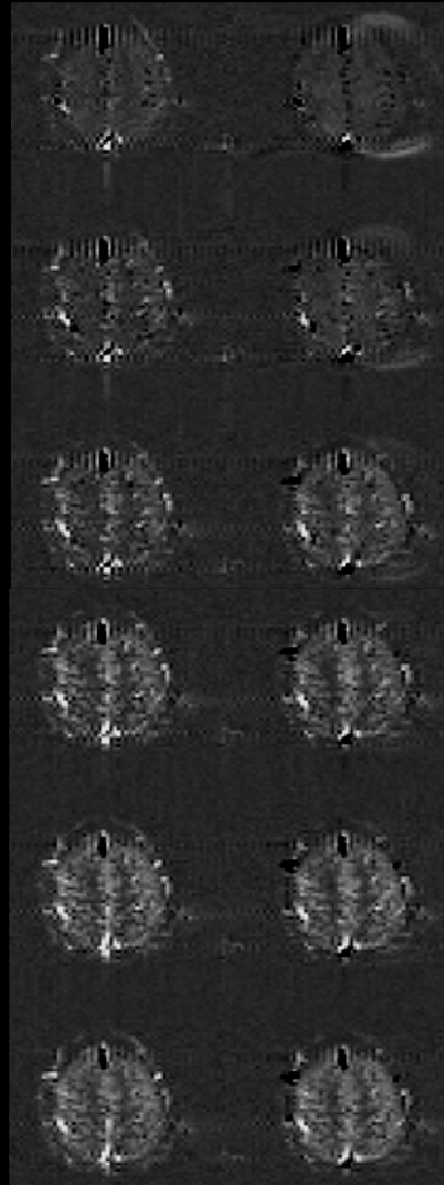

Resting ASL Signal

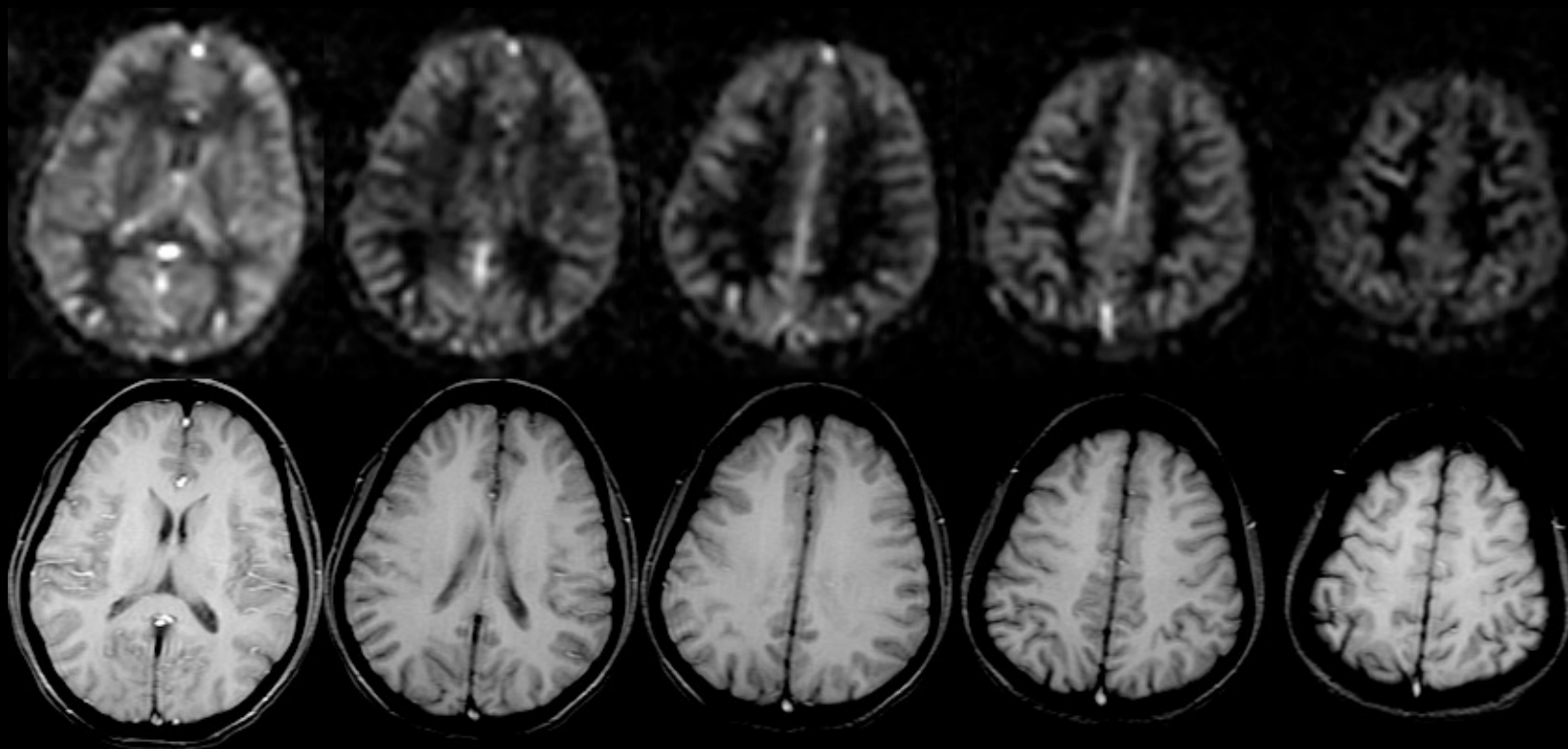

Comparison with Positron Emission Tomography

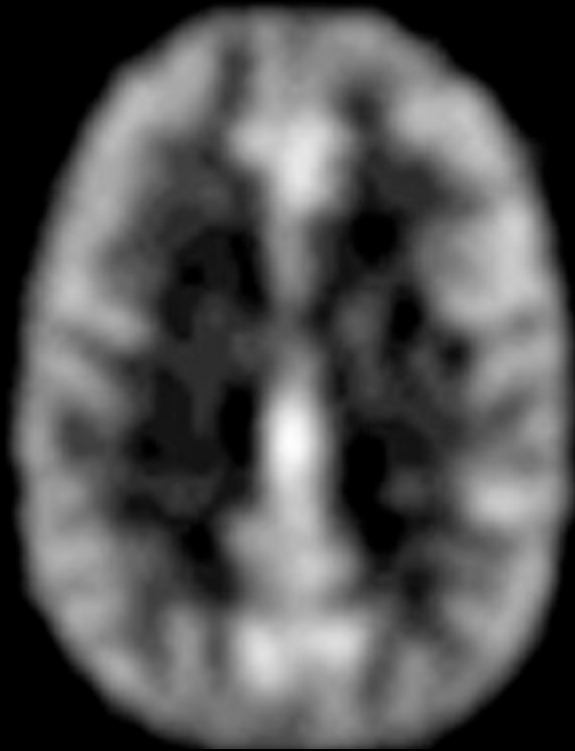

PET: $H_2{}^{15}O$

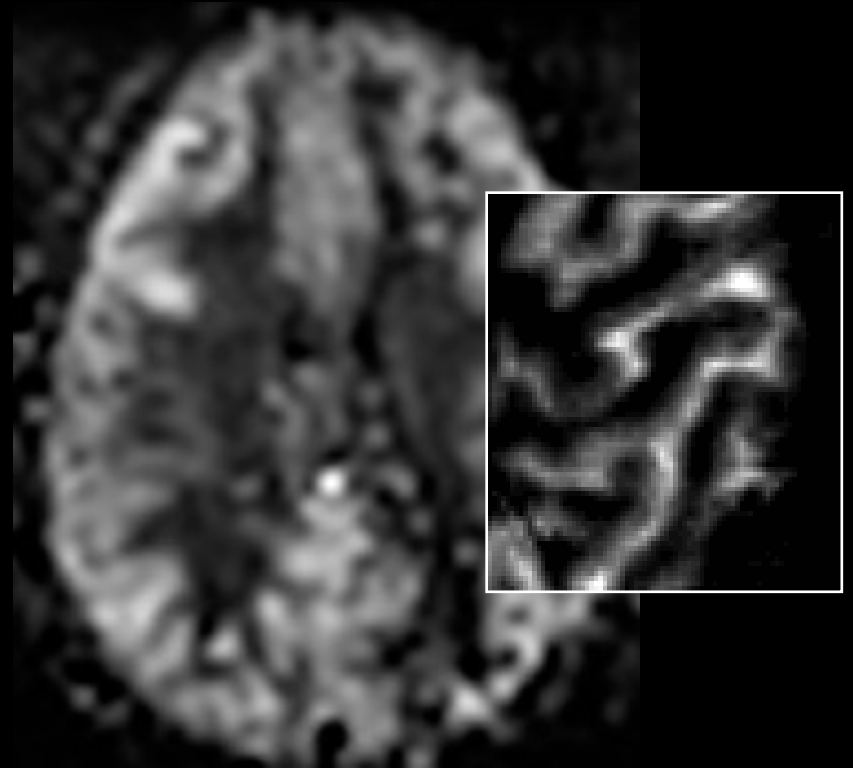

MRI: ASL

Perfusion

BOLD *Rest* *Activation*

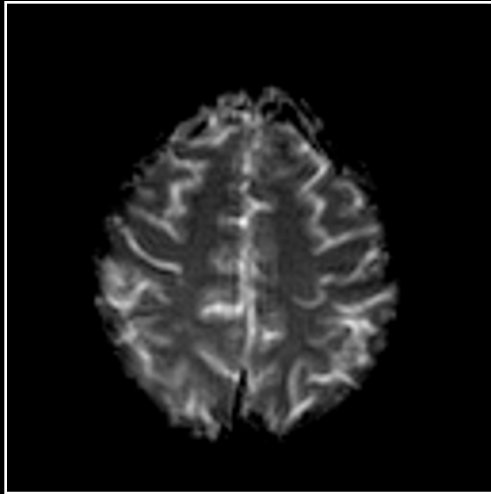

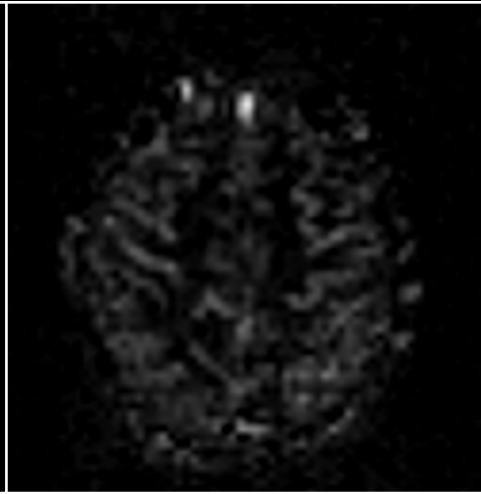

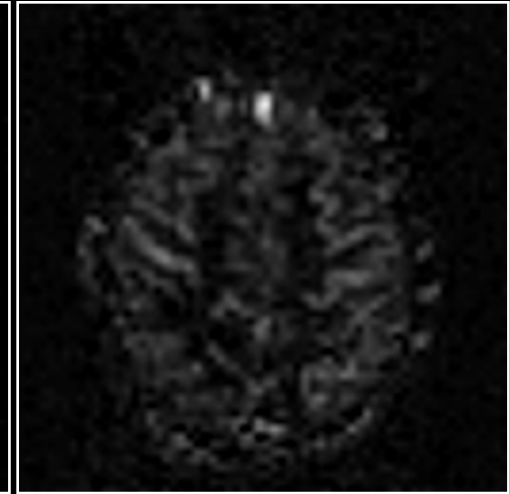

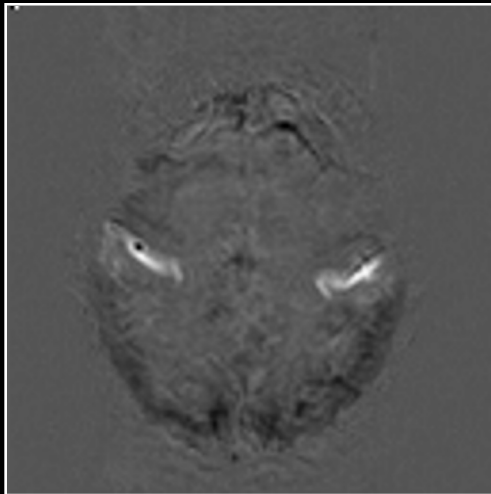

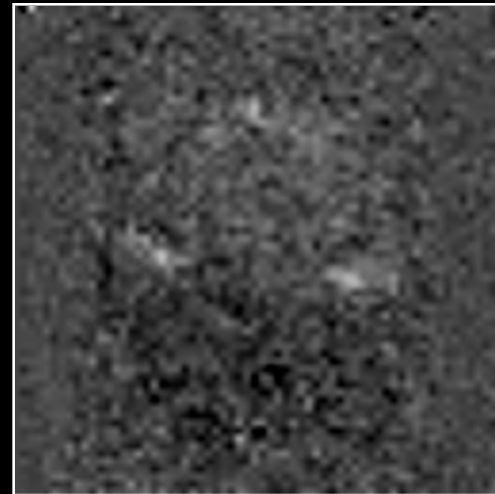

Anatomy

BOLD

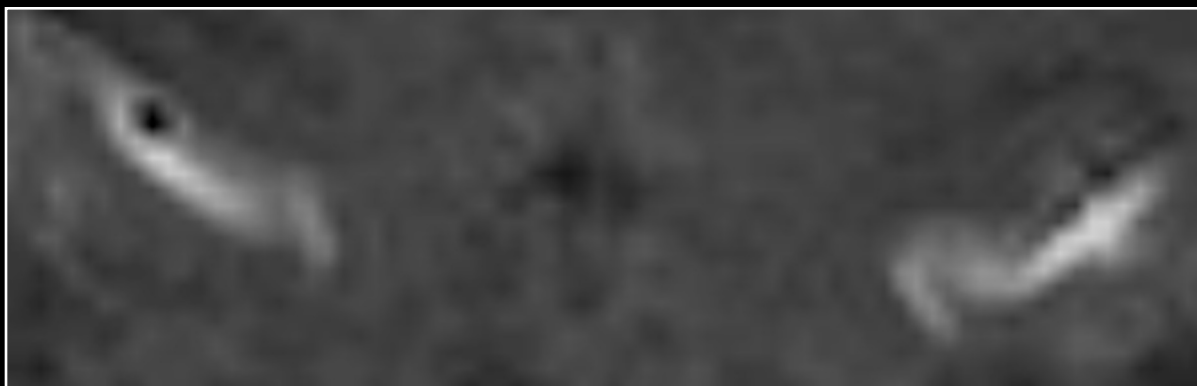

Perfusion

Hemodynamic Specificity

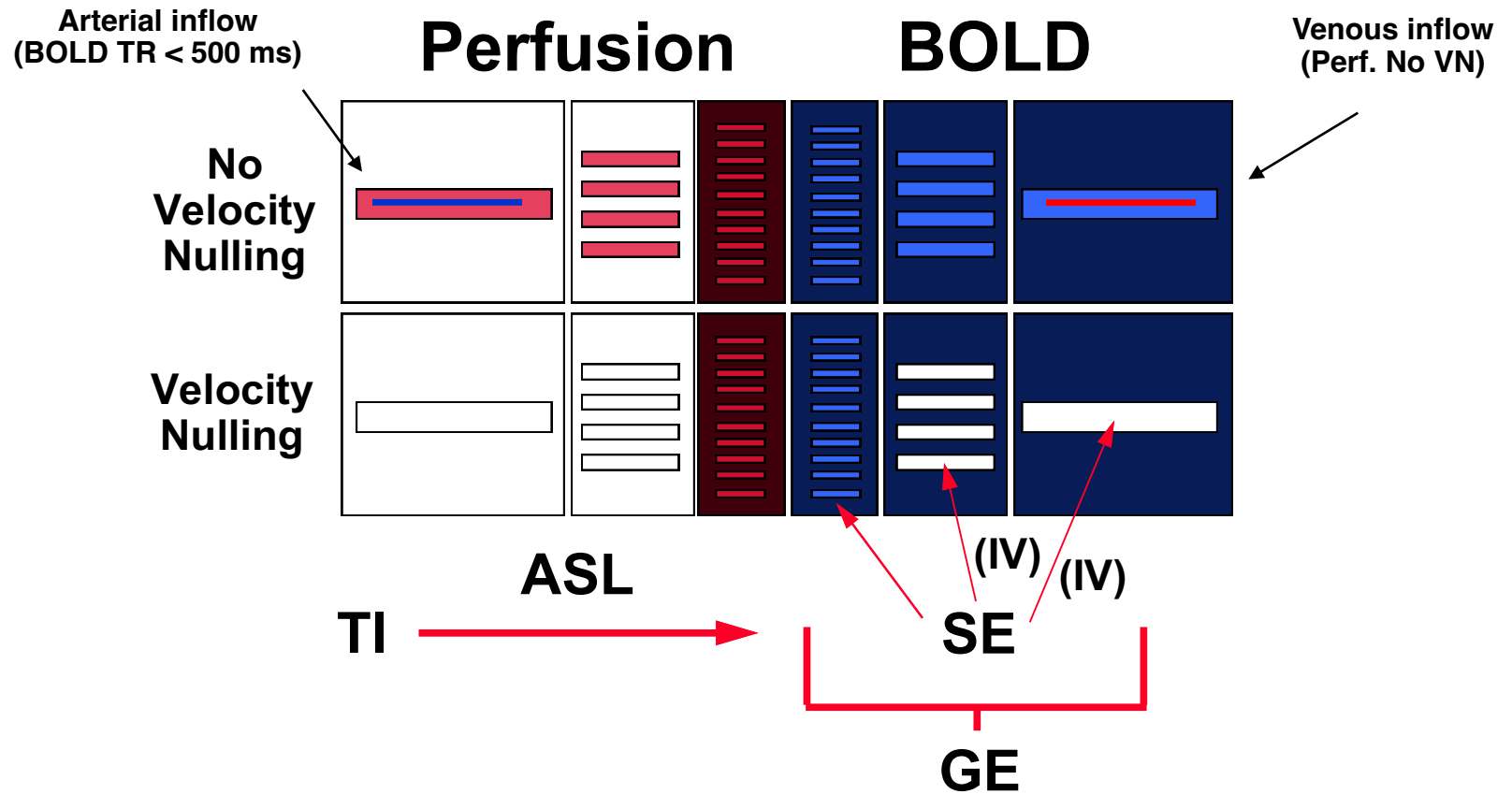

Hemdodynamic Stress Calibration

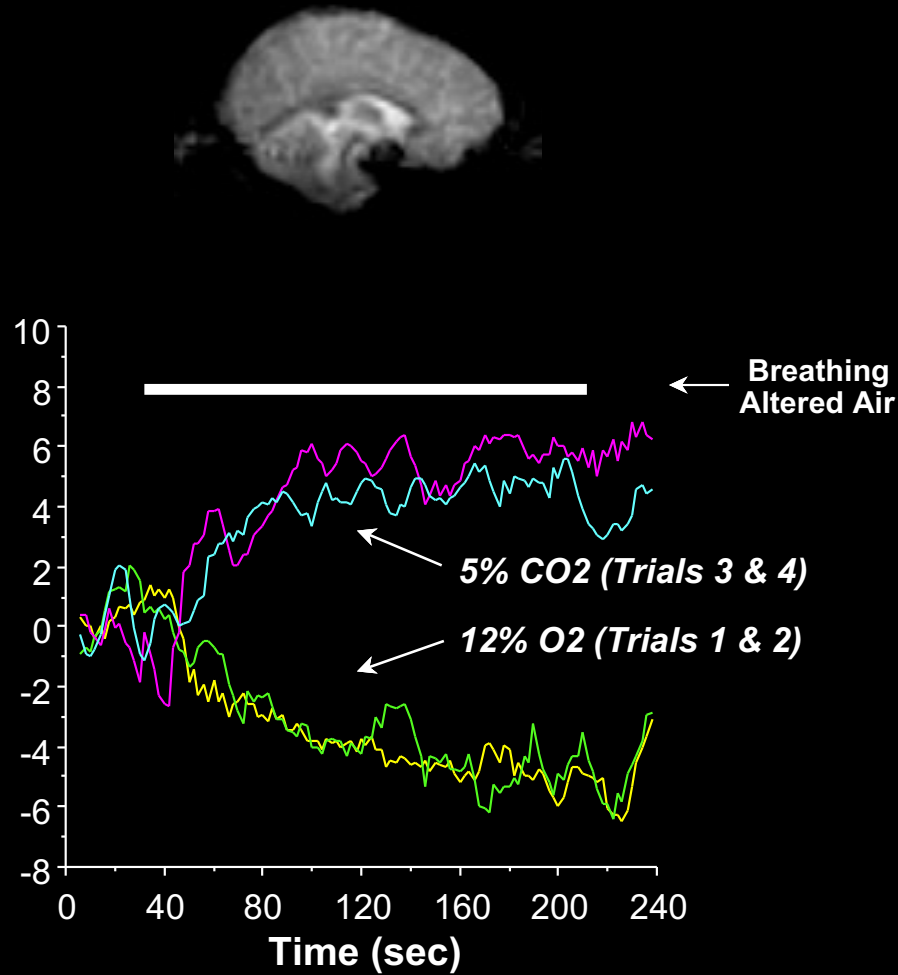

5% CO2

12% O2

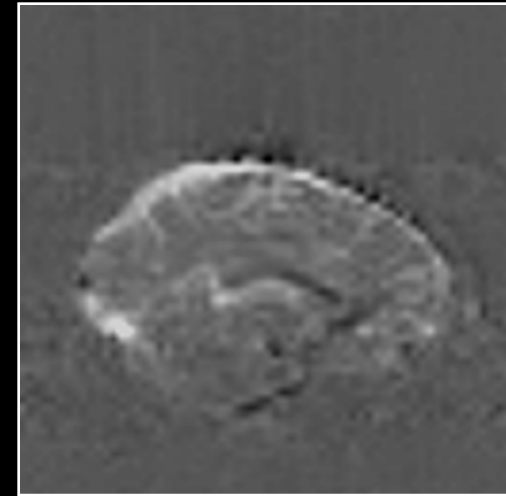

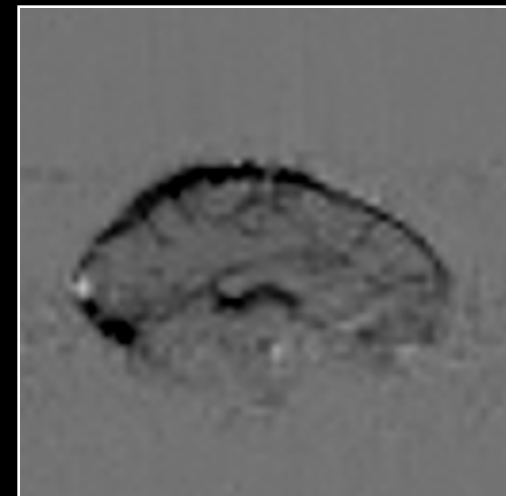

$CMRO_2$-related BOLD signal deficit:

Hoge, et al.

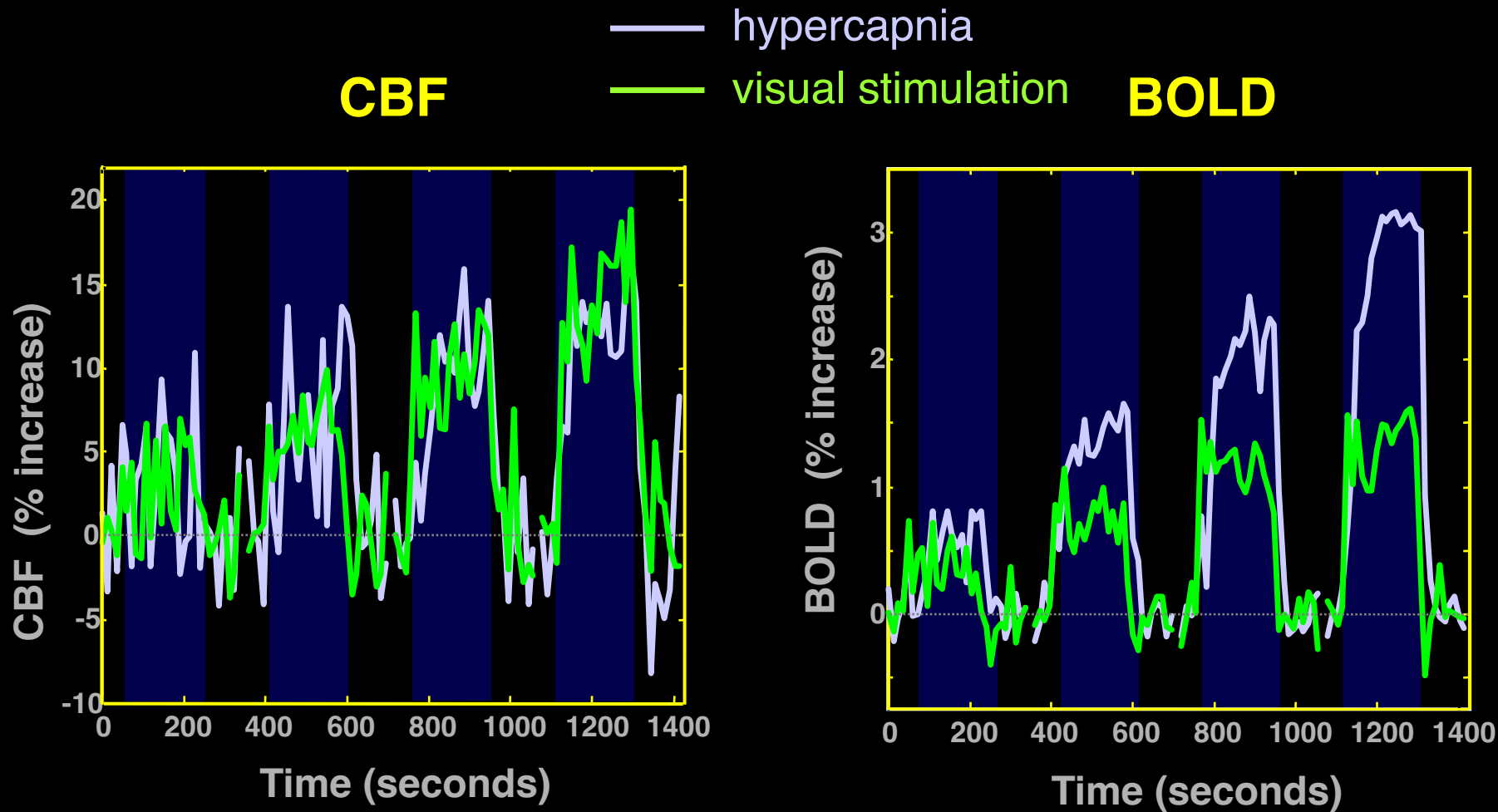

Simultaneous Perfusion and BOLD imaging during graded visual activation and hypercapnia

N=12

CBF-$CMRO_2$ coupling

Hoge, et al.

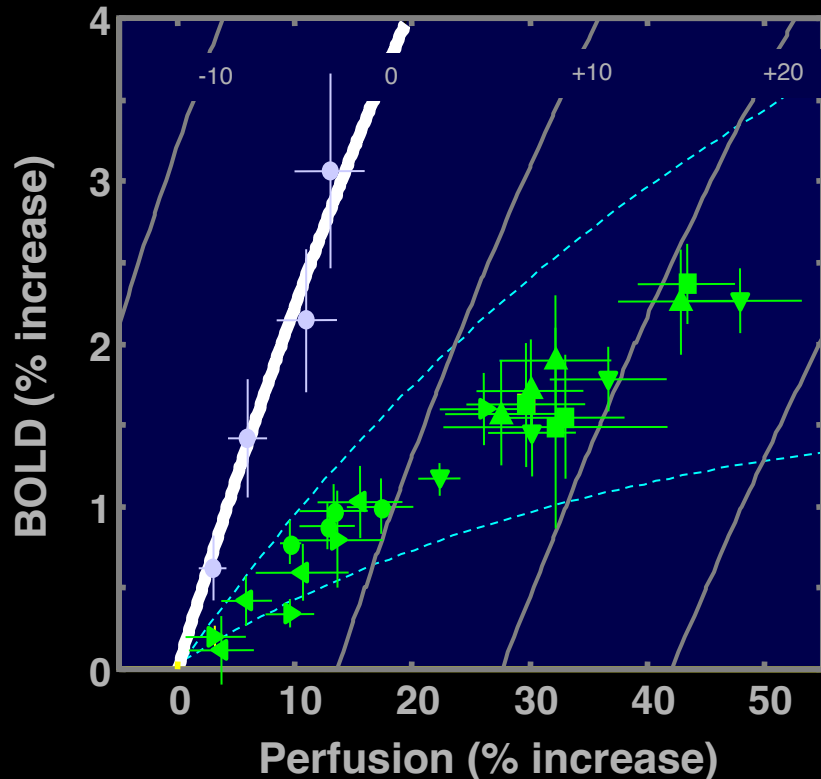

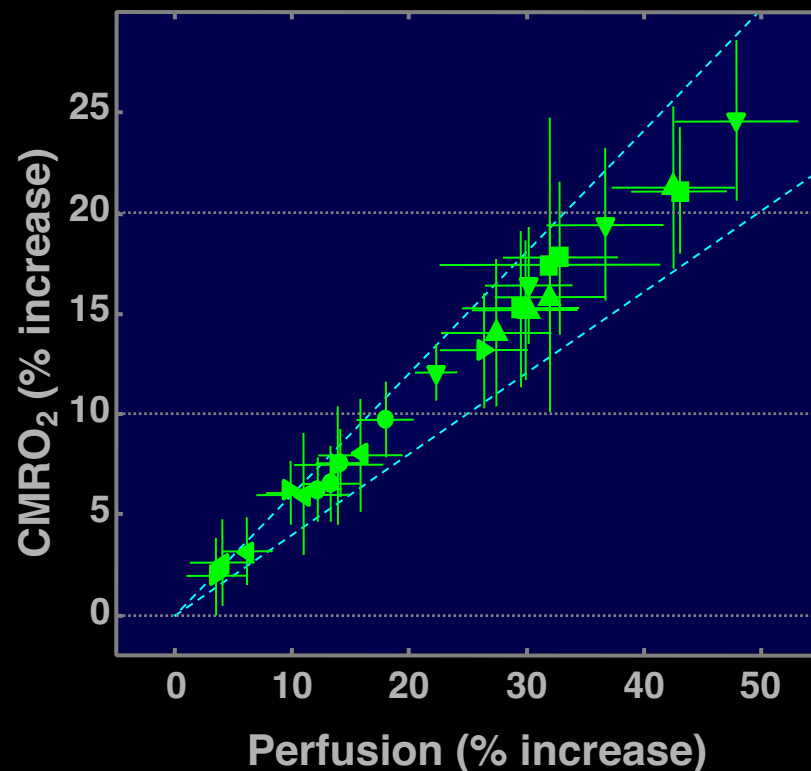

Characterizing Activation-induced $CMRO_2$ changes using calibration with hypercapnia

Hoge, et al.

Computed $CMRO_2$ changes

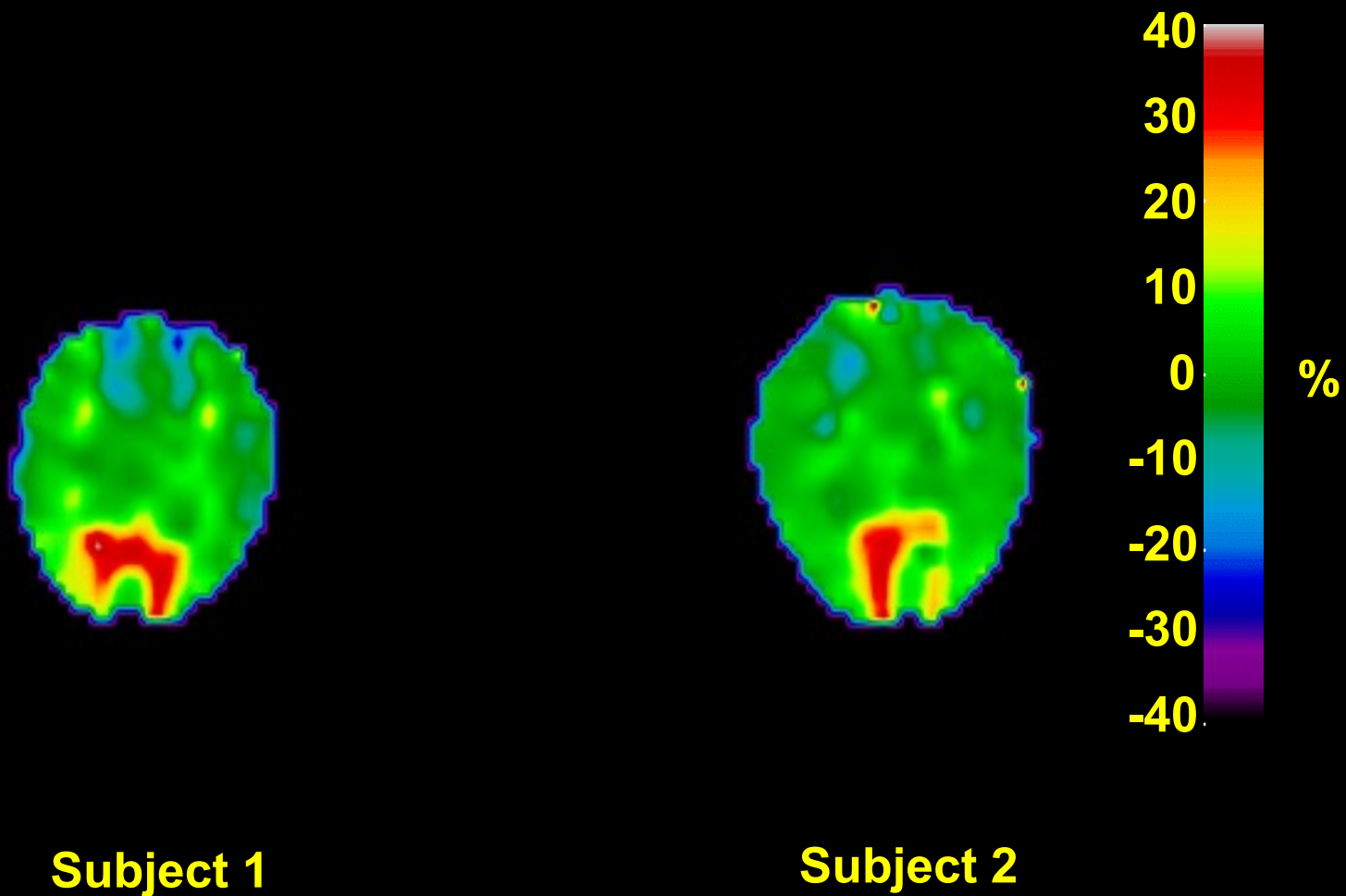

Quantitative Measurements of Cerebral Metabolic Rate of Oxygen (CMRO2) Using MRI: A Volunteer Study

Hongyu AN[1], Weili LIN[2], Azim CELIK[3], Yueh Z. LEE[4]

[1]Washington University, 600 Airport Road, Chapel Hill, NC USA; [2]UNC-Chapel Hill, Department of Radiology, CB#7515, Chapel Hill, NC USA; [3]GE Medical Systems, ; [4]UNC-Chapel Hill, ;

The 10 Things

1. The Scanning Technique (MRI)
2. Necessary Technical skills and/or People
3. Imaging and Processing steps
4. Types of Functional Contrast
5. Details of Functional Contrast
6. Types of Artifacts
7. Methods to Bypass or Remove Artifacts
8. Types of Applications
9. Limits of Techniques and Applications
10. Some “rules of thumb”

Hemodynamic Transfer Function

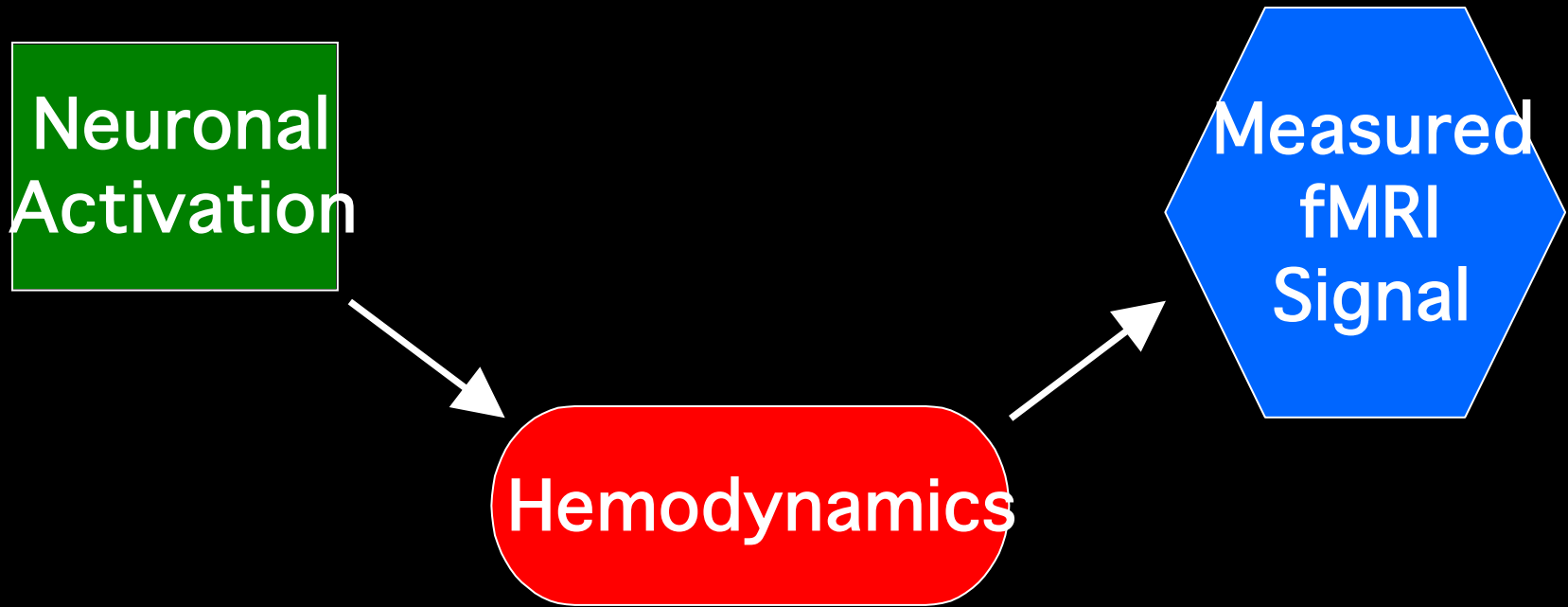

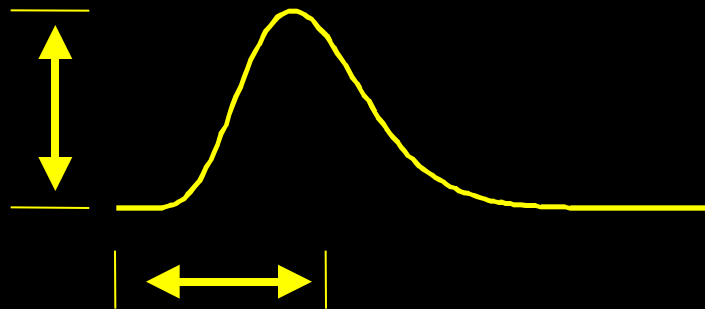

2
1.5
1
0.5
0
-0.5
-1
15
20
25
30
35
Time (sec)
1000 msec
100 msec
34 msec

1.5
1
0.5
0
0
2
4
6
8
10
12
14
Time (sec)
250 ms
500 ms
1000 ms
2000 ms

0.021 Hz ("on/off" = 24/24 sec)
0.042 Hz ("on/off" = 12/12 sec)
0.055 Hz ("on/off" = 9/9 sec)
0.083 Hz ("on/off" = 6/6 sec)
0.167 Hz ("on/off" = 3/3 sec)
0.500 Hz ("on/off" = 1/1 sec)
530
510
490
470
0
32
64
96
128
MRI Signal
Time (seconds)

Relative Activation - Induced MR Signal Change
1.0
0.8
0.6
0.4
0.2
0.0
0
10
20
30
40
50
On - Off Cycle Length (sec)
∞
0.100
0.050
0.033
0.025
0.020
On - Off Frequency (Hz)

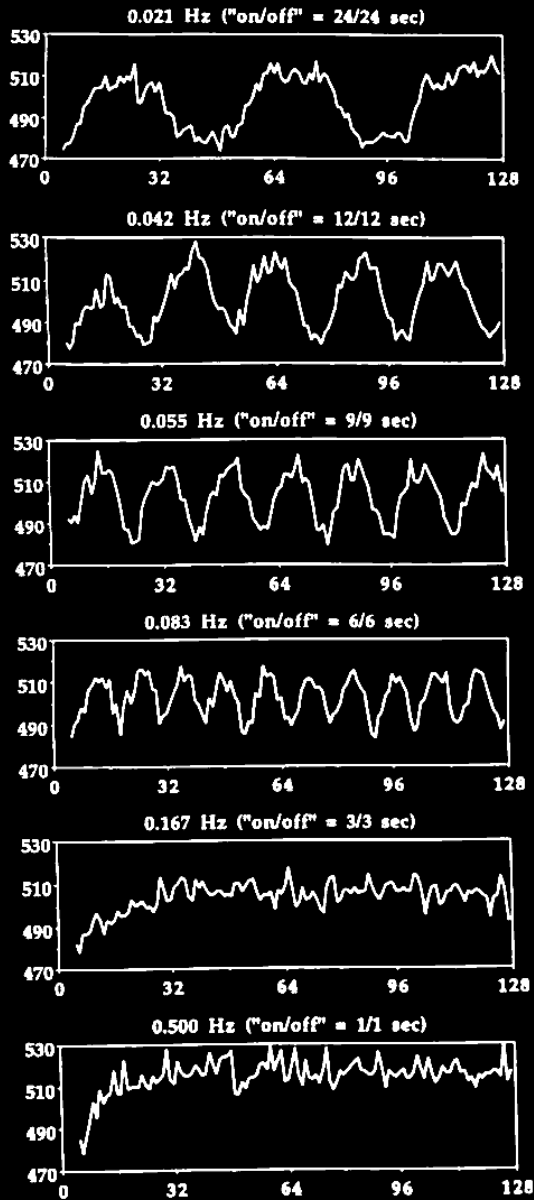

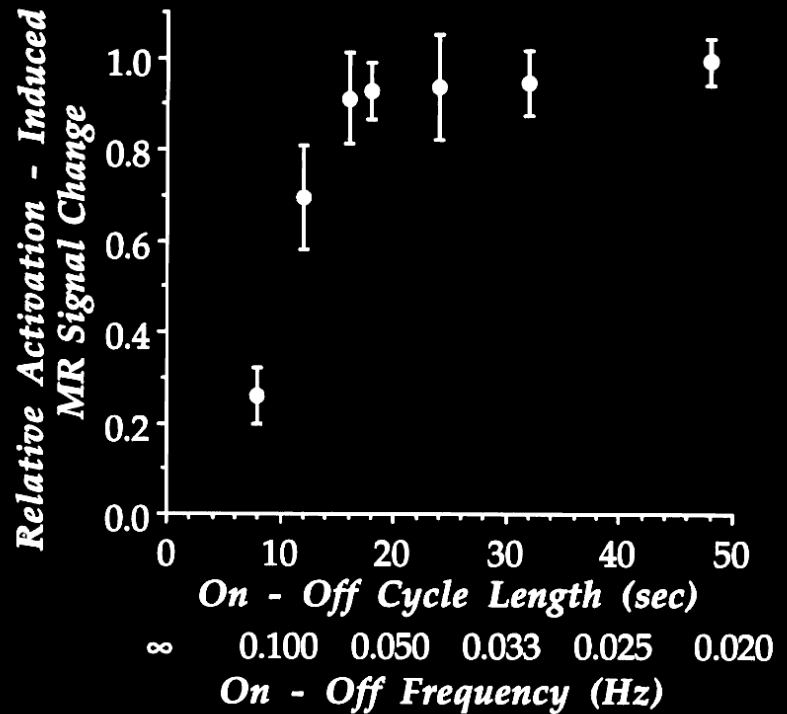

Time Course Comparison Across Brain Regions

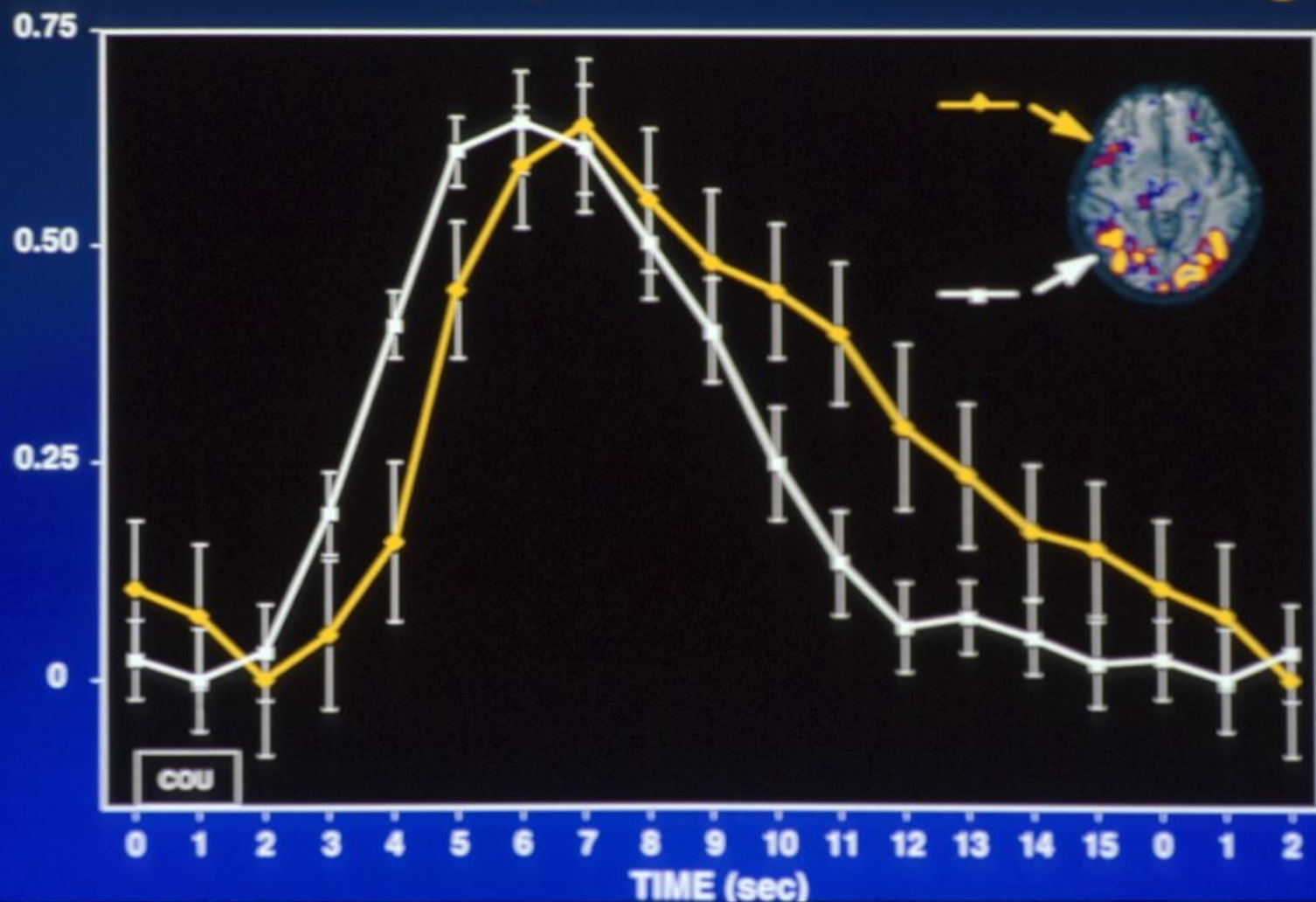

Latency

Magnitude

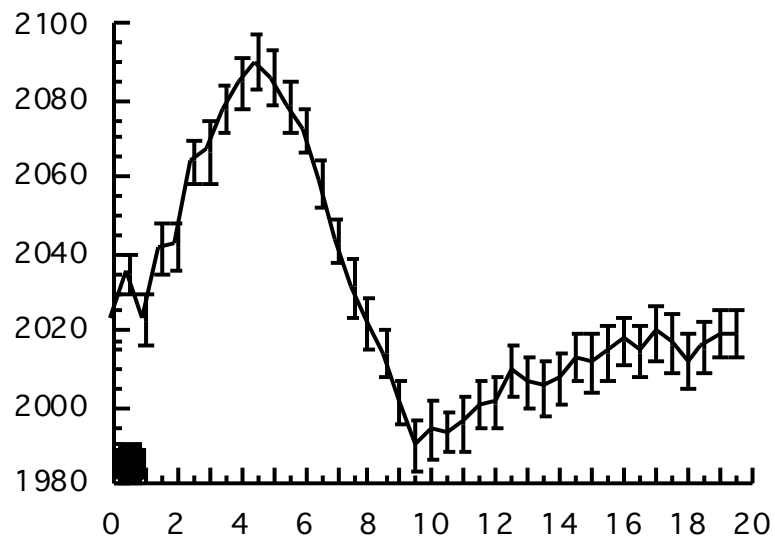

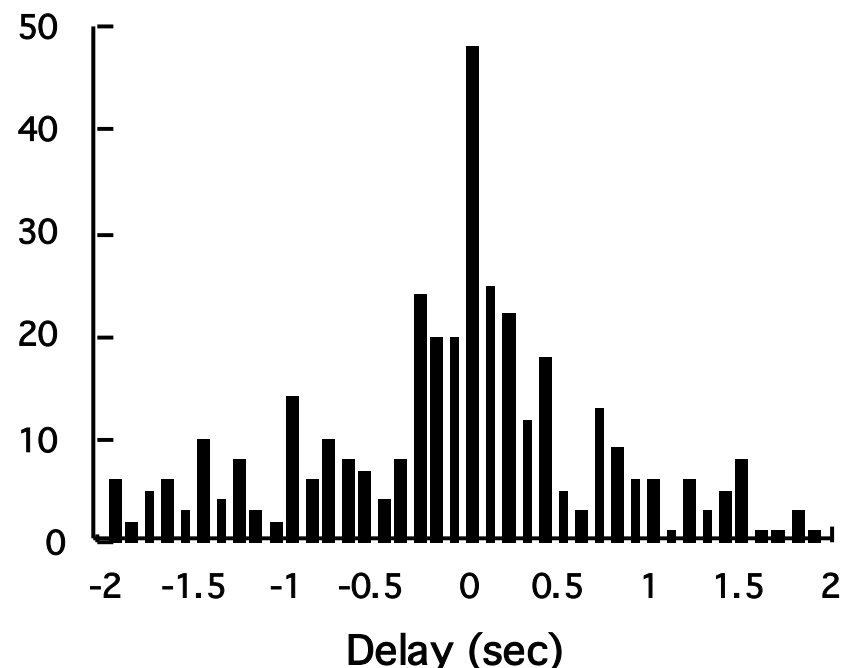

+ 2 sec

- 2 sec

Observed Responses

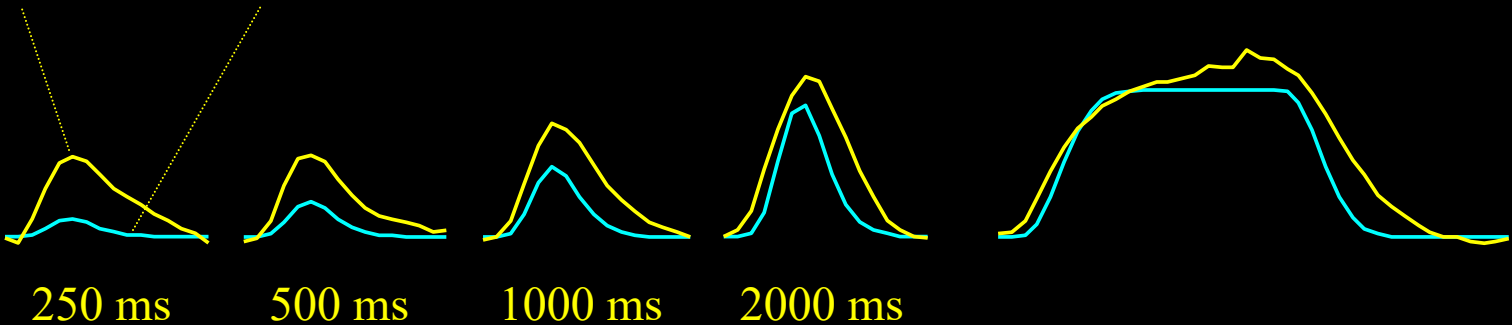

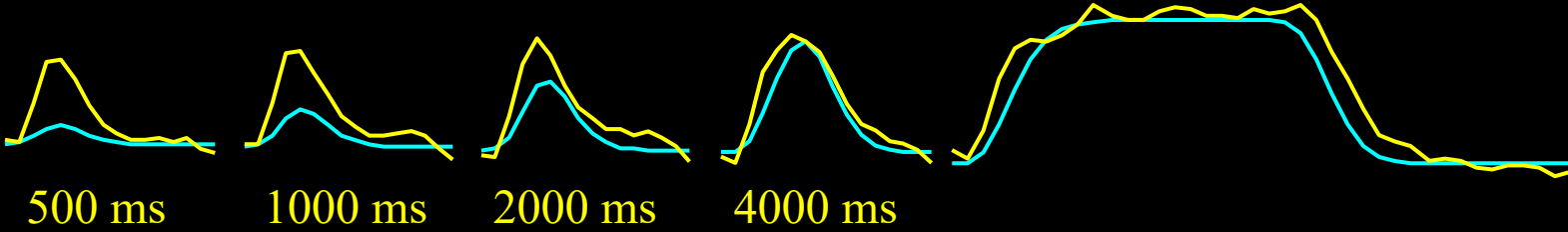

BOLD response is nonlinear

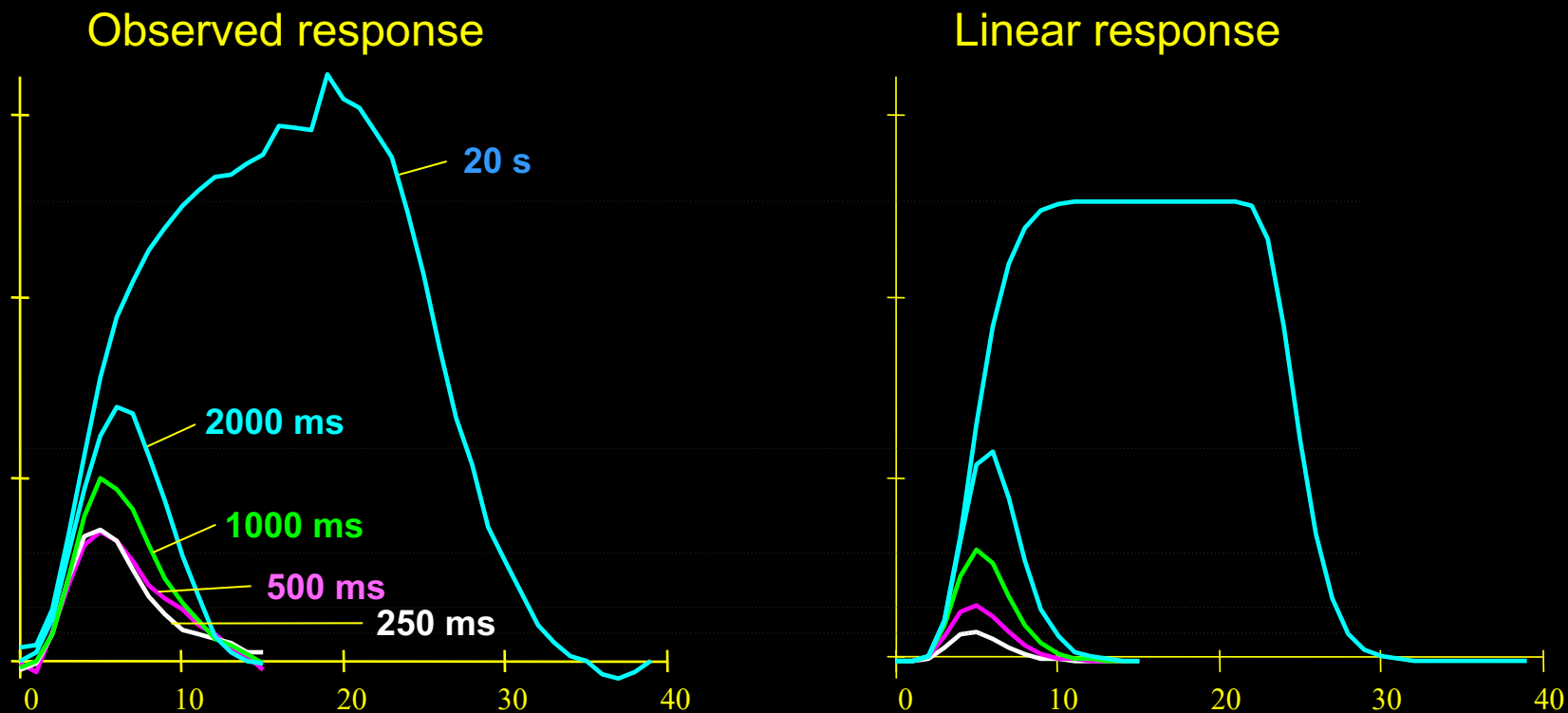

Short duration stimuli produce larger responses than expected

Results – visual task

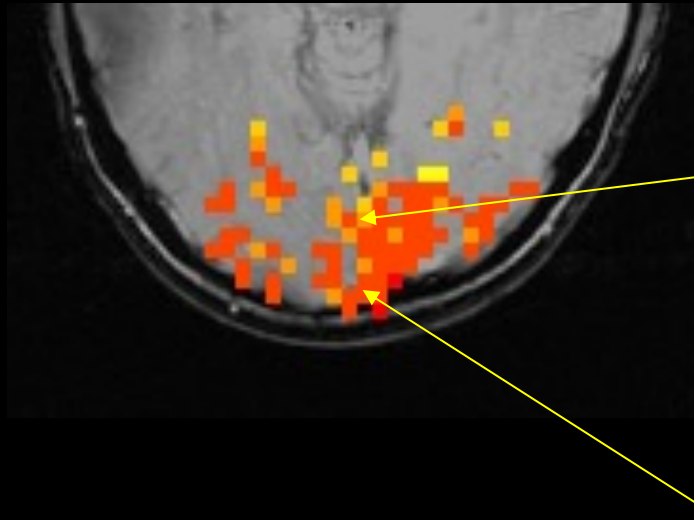

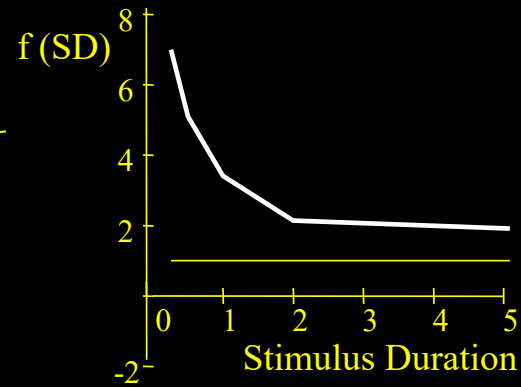

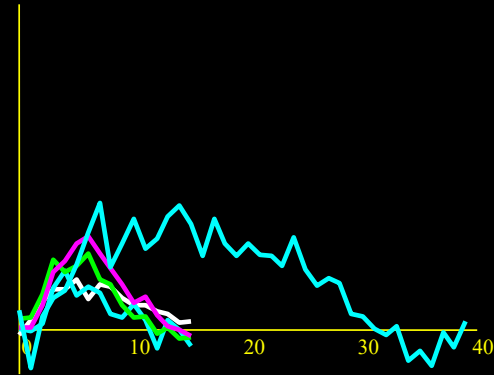

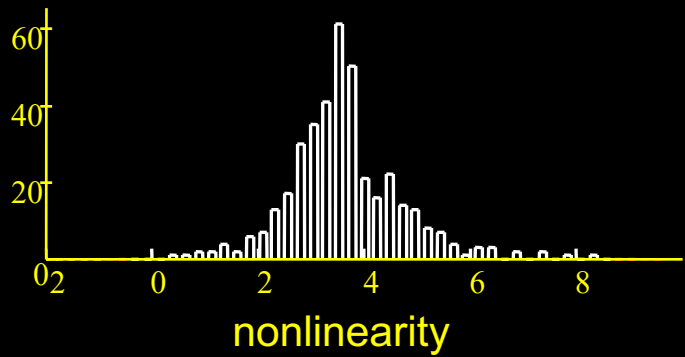

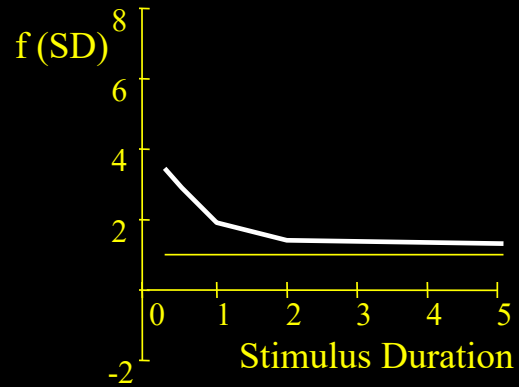

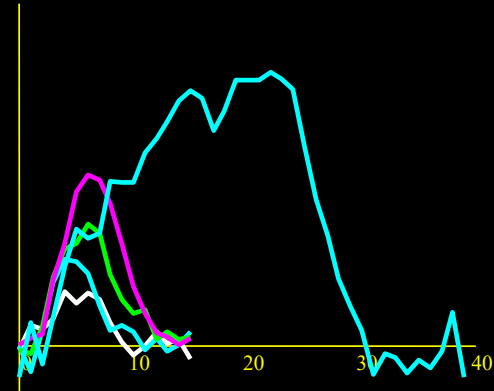

Sources of this Nonlinearity

- Neuronal

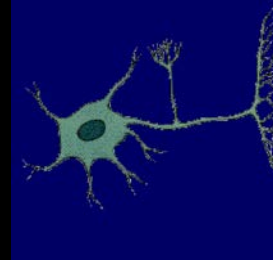

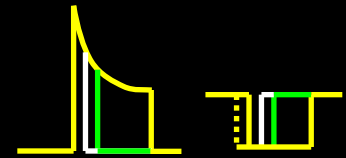

- Hemodynamic
  - Oxygen extraction
  - Blood volume dynamics

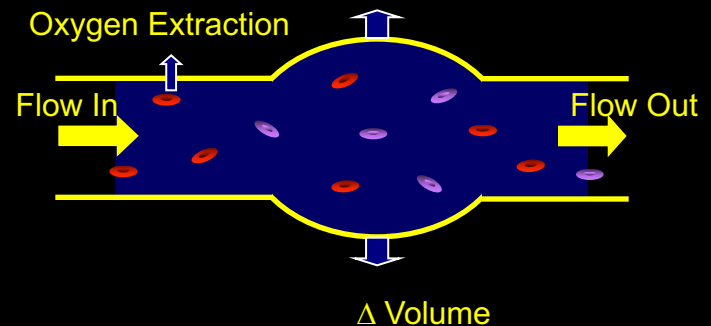

BOLD Correlation with Neuronal Activity

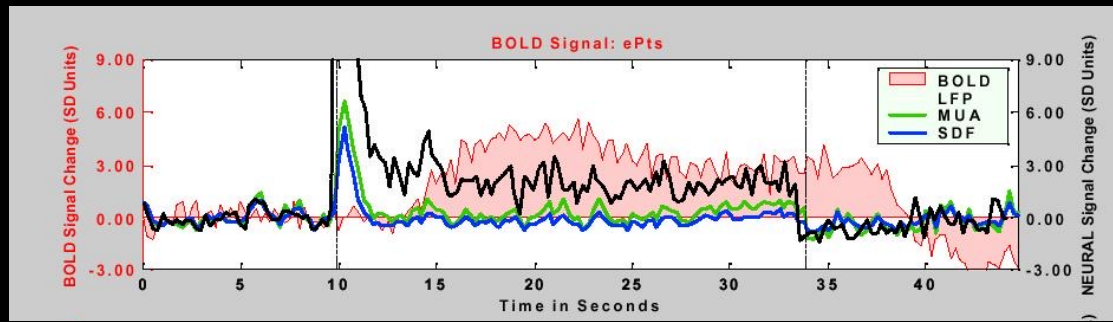

Logothetis et al. Nature, 412, 150-157

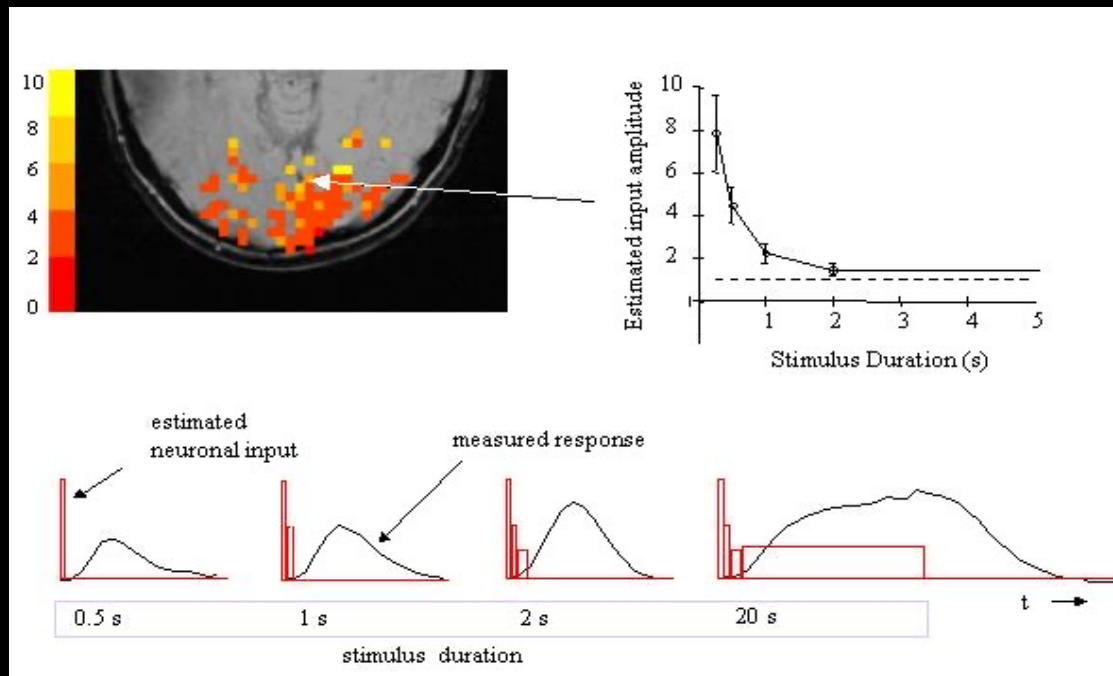

Bandettini and Ungerleider, Nature Neuroscience, 4, 864-866

Motor Cortex

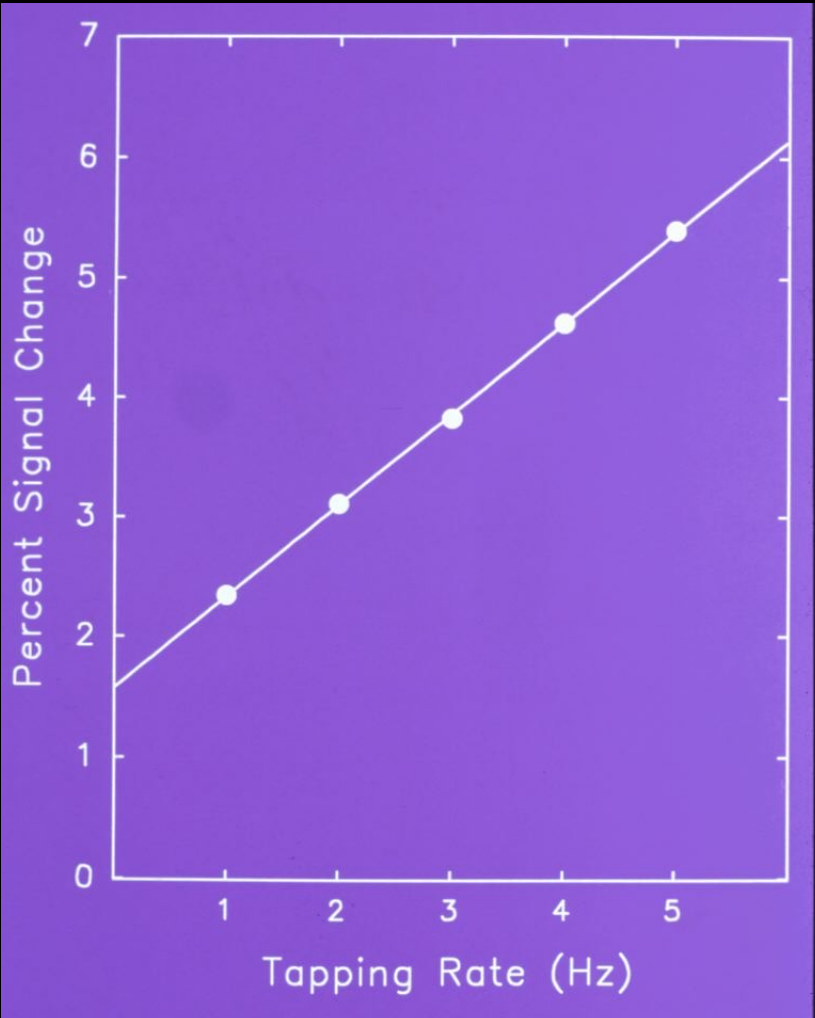

Auditory Cortex

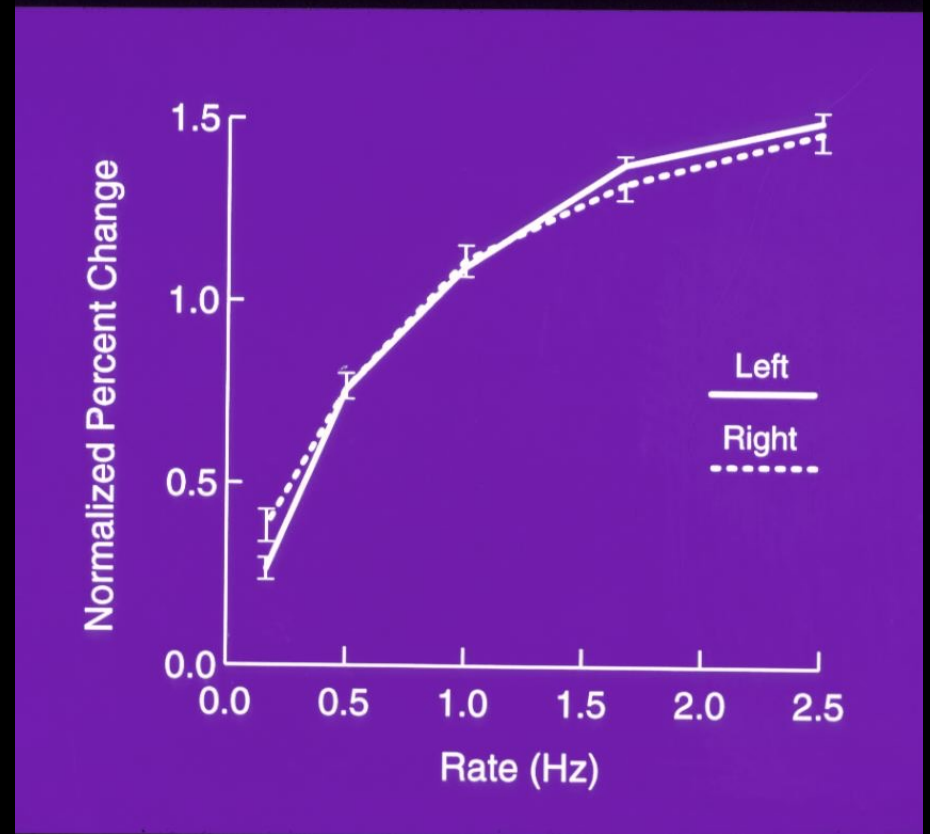

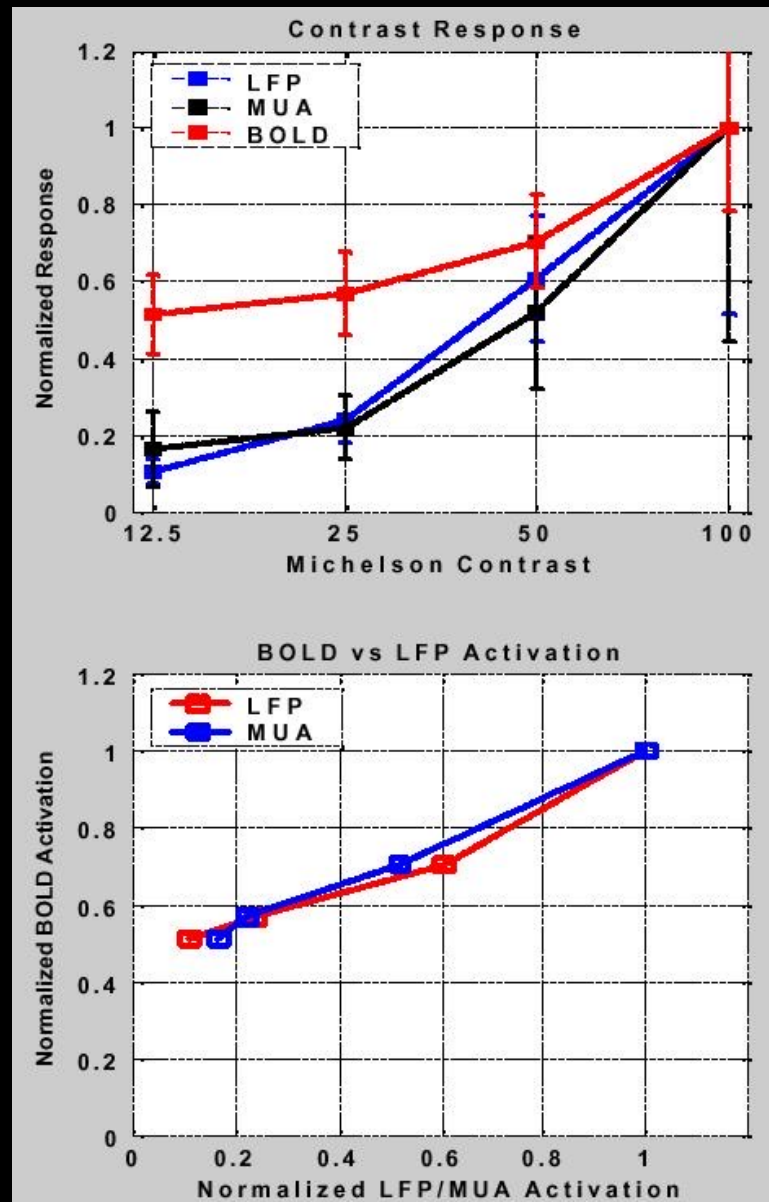

Logothetis et al. Nature, 412, 150-157

The 10 Things

1. The Scanning Technique (MRI)
2. Necessary Technical skills and/or People
3. Imaging and Processing steps
4. Types of Functional Contrast
5. Details of Functional Contrast
6. Types of Artifacts
7. Methods to Bypass or Remove Artifacts
8. Types of Applications
9. Limits of Techniques and Applications
10. Some “rules of thumb”

Types of Artifacts & Nature of Noise

- Drift (scanner and/or subject)
- Stimulus correlated motion
- Cardiac, respiratory motion
- Bo changes (mouth movement, etc..)
- Eye movement
- Equipment in scanner room (RF interference)
- Scanner spiking

Higher Signal to Noise in a single image does not necessarily translate to higher Signal to Noise over time.

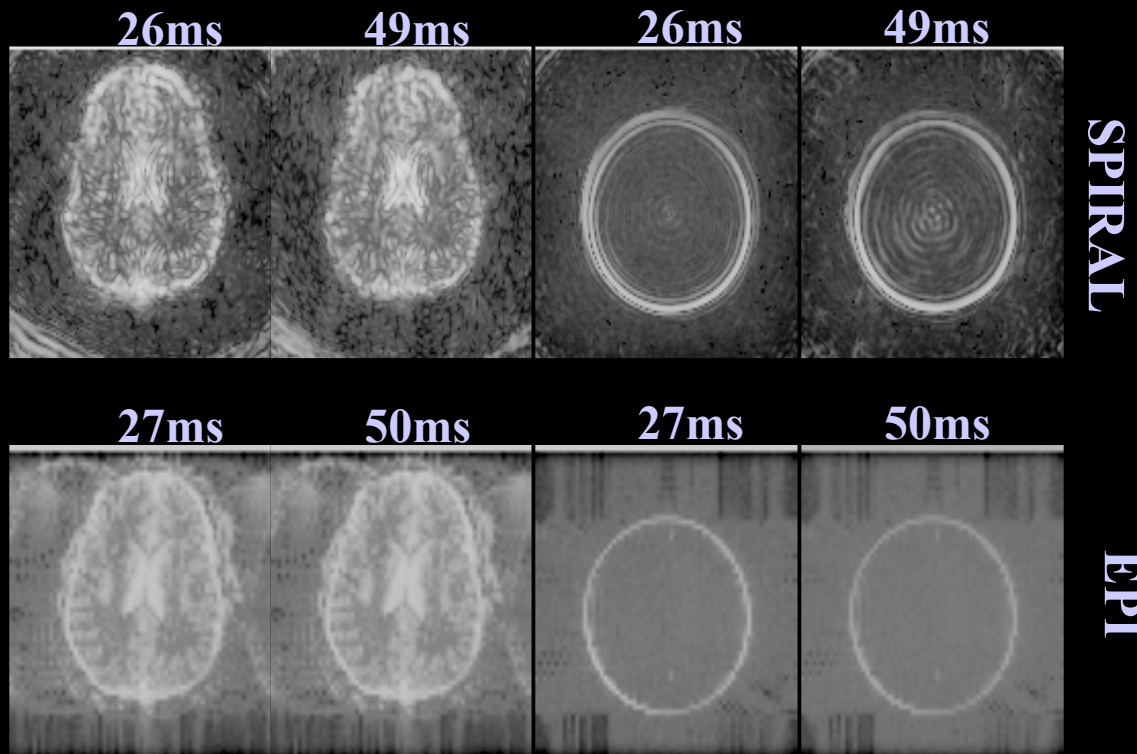

0.25 Hz Breathing at 3T

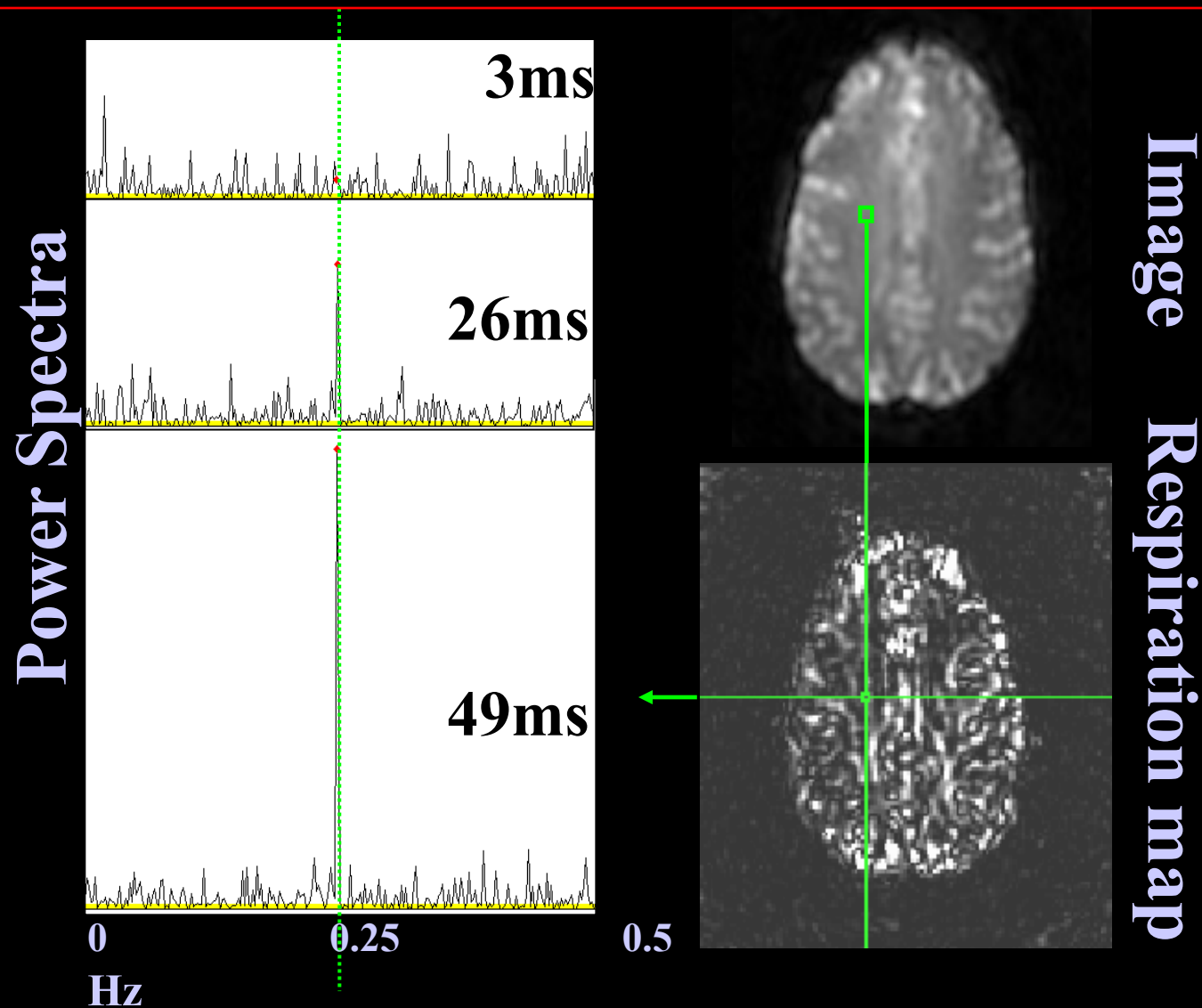

0.68 Hz Cardiac rate at 3T

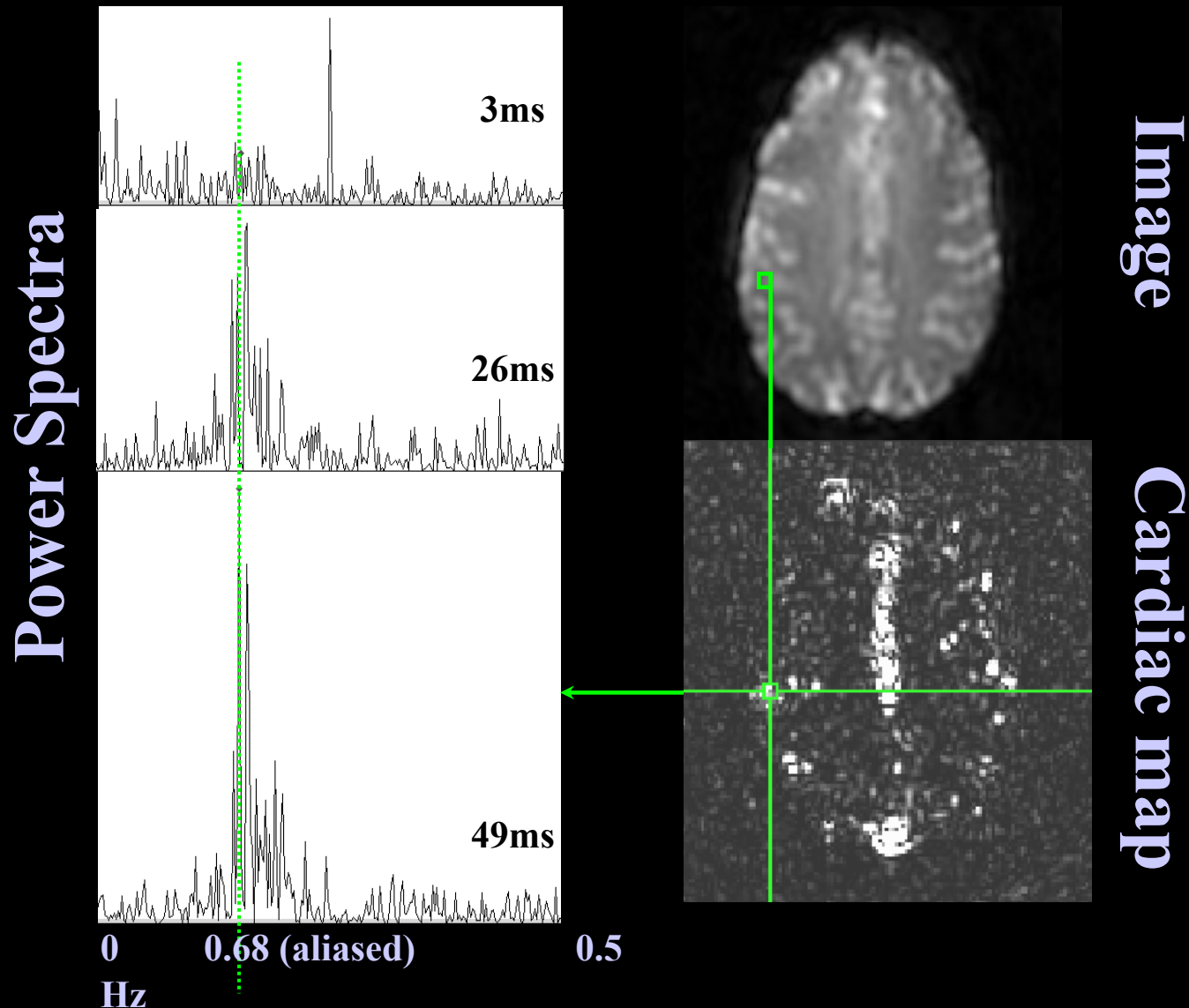

Temporal S/N vs. Image S/N

N. Petridou

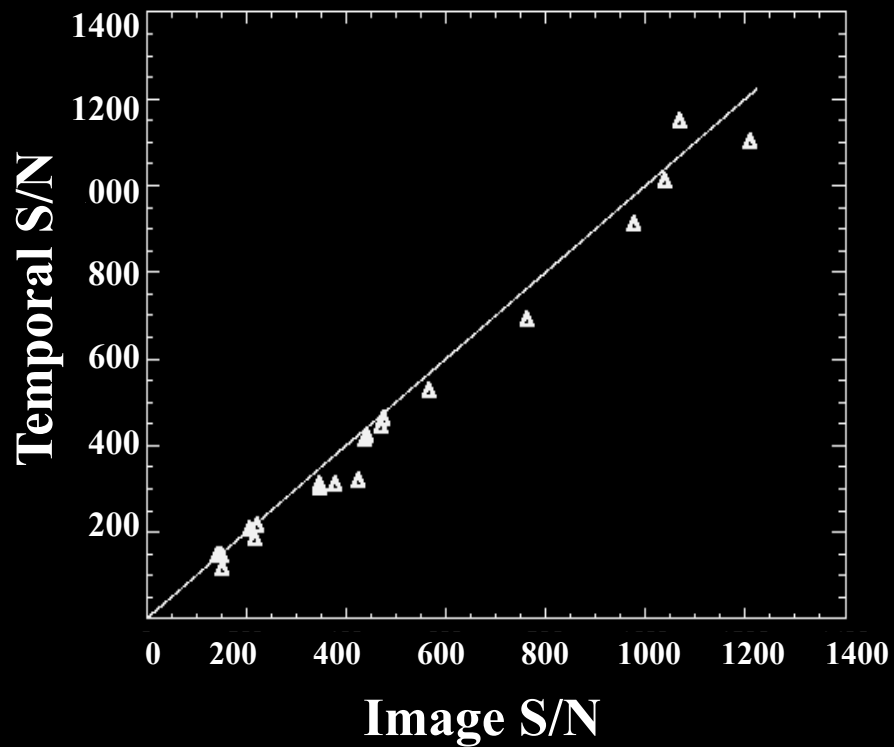

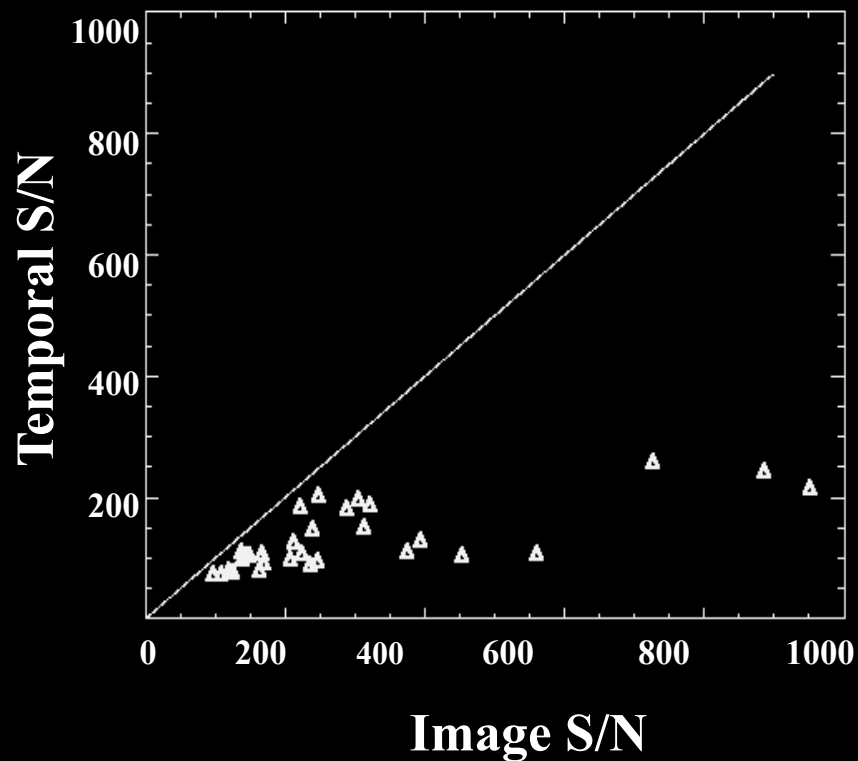

Continuously Growing Activation Area

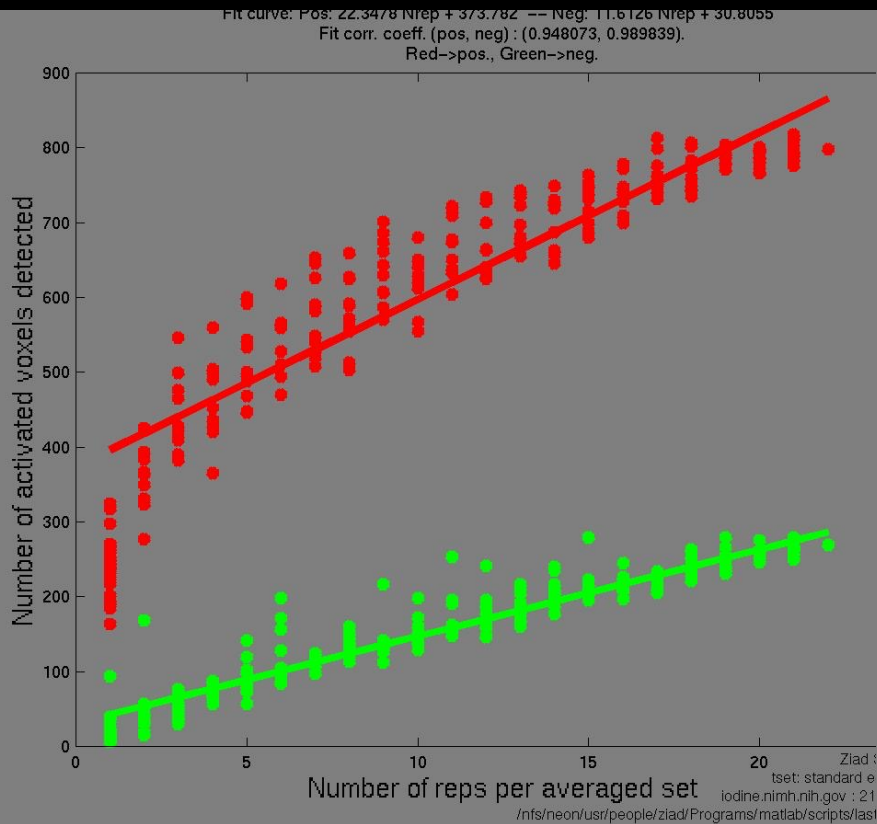

CC Histogram

Inflection Point

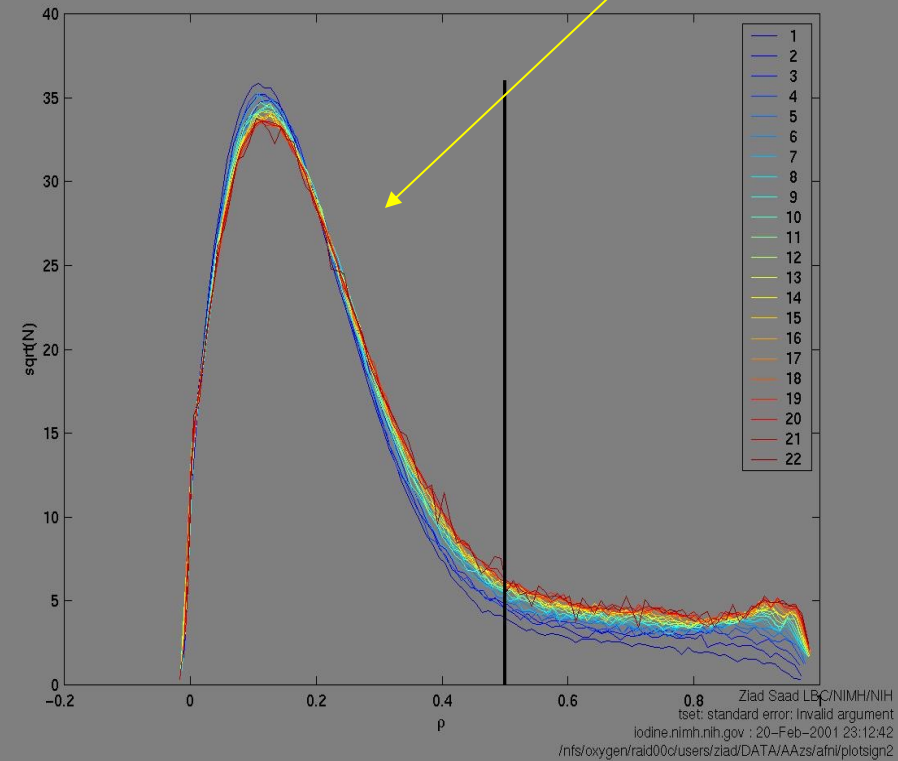

Ziad Saad, et al

Resting Hemodynamic Autocorrelations

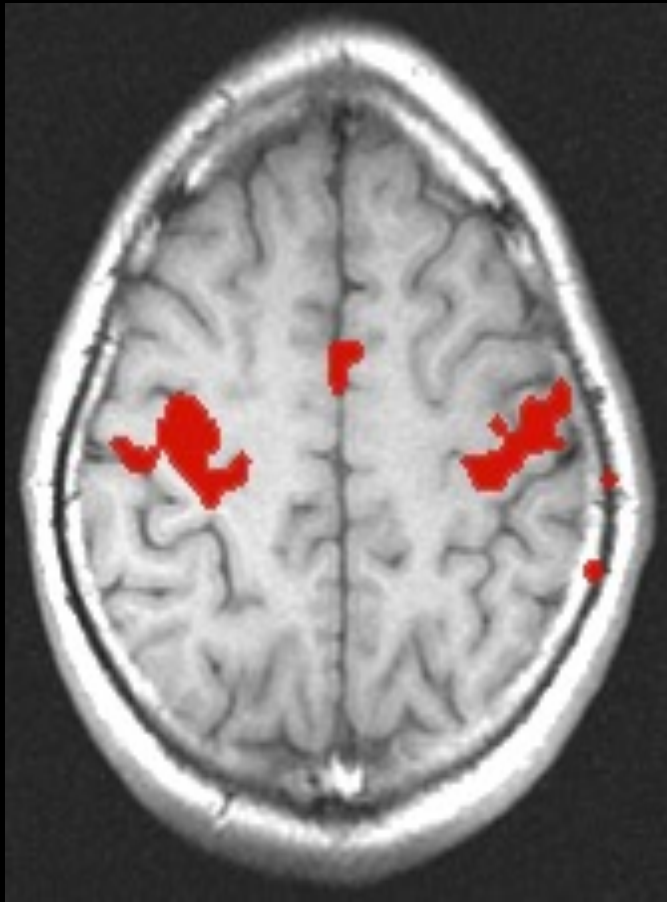

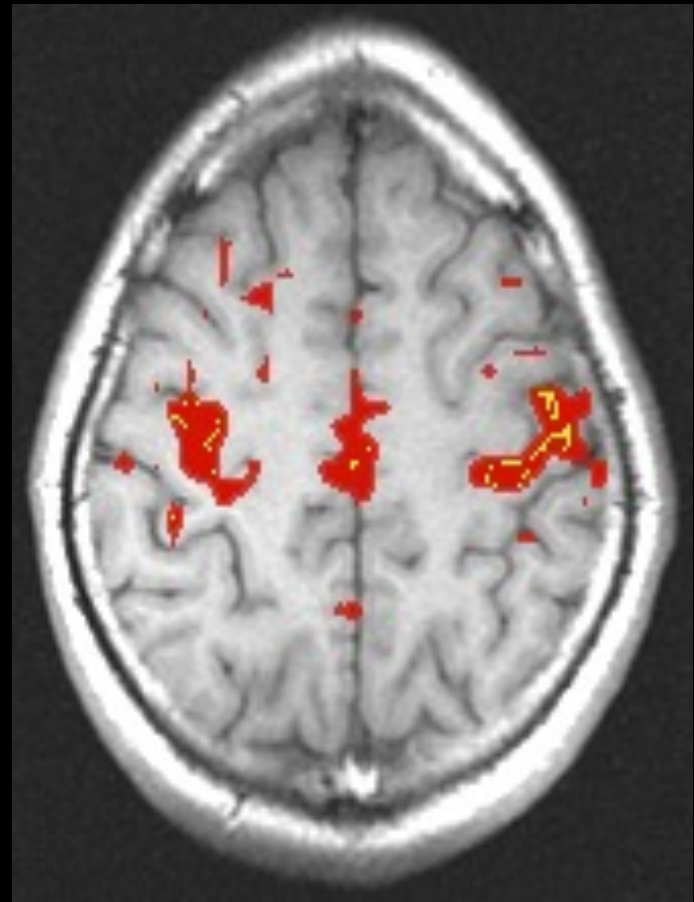

The 10 Things

1. The Scanning Technique (MRI)
2. Necessary Technical skills and/or People
3. Imaging and Processing steps
4. Types of Functional Contrast
5. Details of Functional Contrast
6. Types of Artifacts
7. Methods to Bypass or Remove Artifacts
8. Types of Applications
9. Limits of Techniques and Applications
10. Some “rules of thumb”

Neuronal Activation Input Strategies

1. Block Design

2. Frequency Encoding

3. Phase Encoding

4. Single Event

5. Orthogonal Block Design

6. Free Behavior Design.

Neuronal Activation Input Strategies

1. Block Design

2. Frequency Encoding

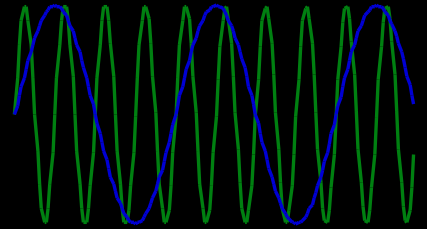

3. Phase Encoding

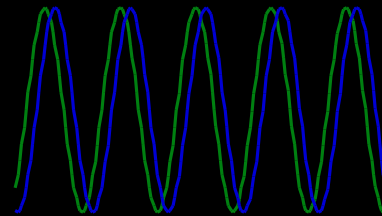

4. Single Event

5. Orthogonal Block Design

6. Free Behavior Design.

Both the Task and Presentation Rate
Affect the fMRI Response
Rate
Dependent
R1 R2 R3
Passive
Active
Rate
Independent
R1 R2 R3
Passive
Active

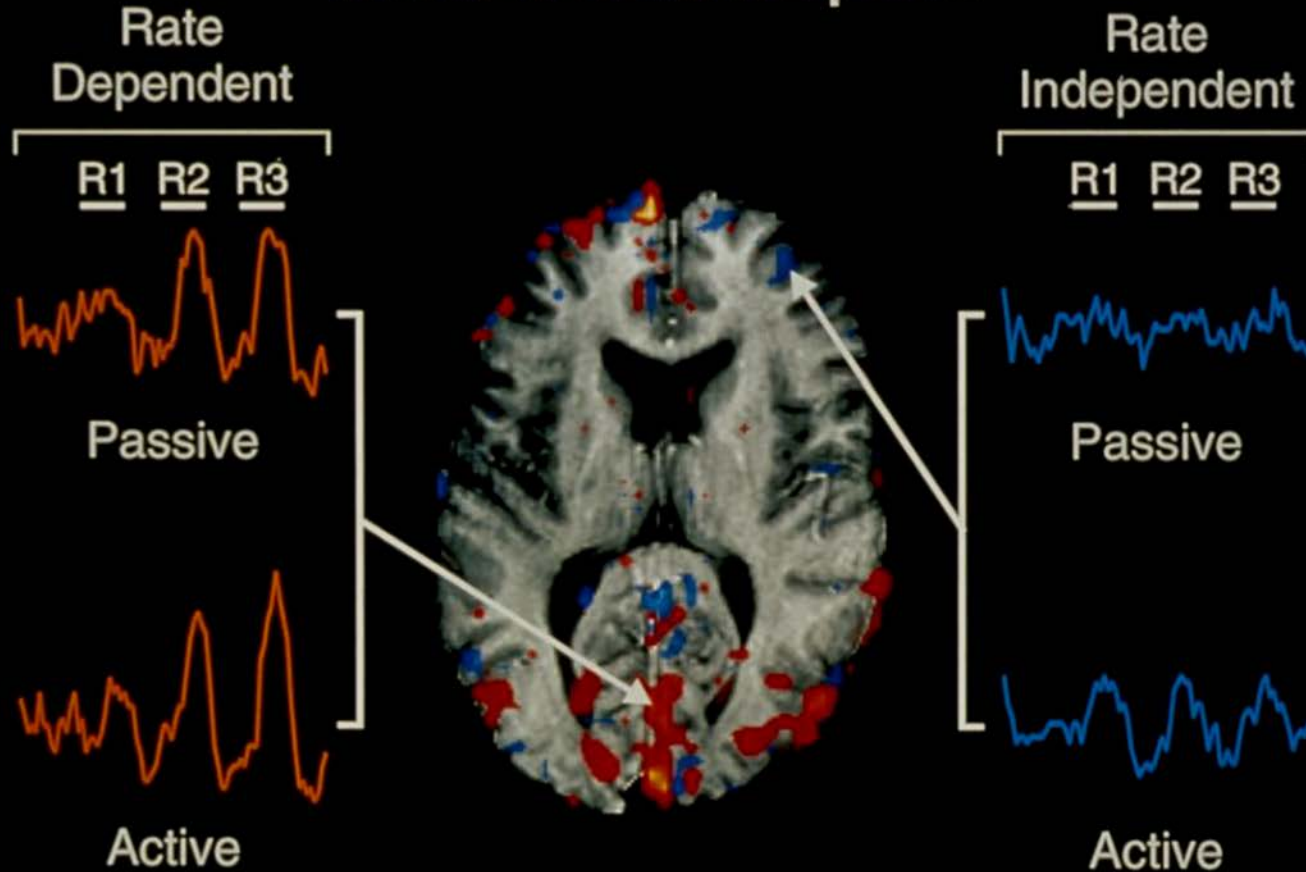

DeYoe et al.

Neuronal Activation Input Strategies

1. Block Design
2. Frequency Encoding

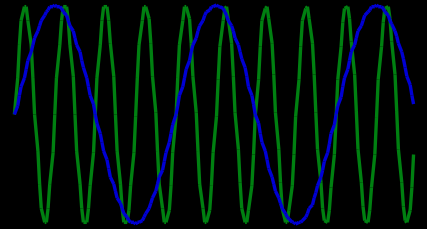

3. Phase Encoding

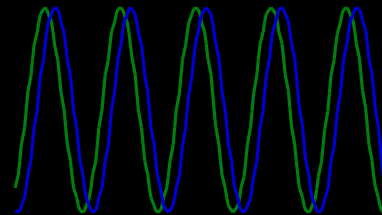

4. Single Event
5. Orthogonal Block Design

6. Free Behavior Design.

A
B

Left Fingers
Right Fingers
A
B
% Signal Change
2
0
4
2
0
-2
0
47
94
141
188
Time (seconds)

A
0.05 Hz
B
0.08 Hz
Spectral Density
0.00
0.05
0.10
0.15
0.20
0.25
Frequency (Hz)

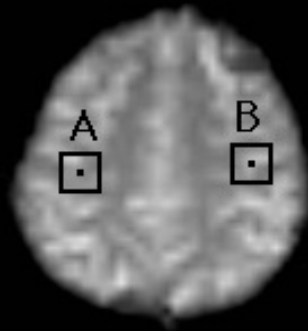

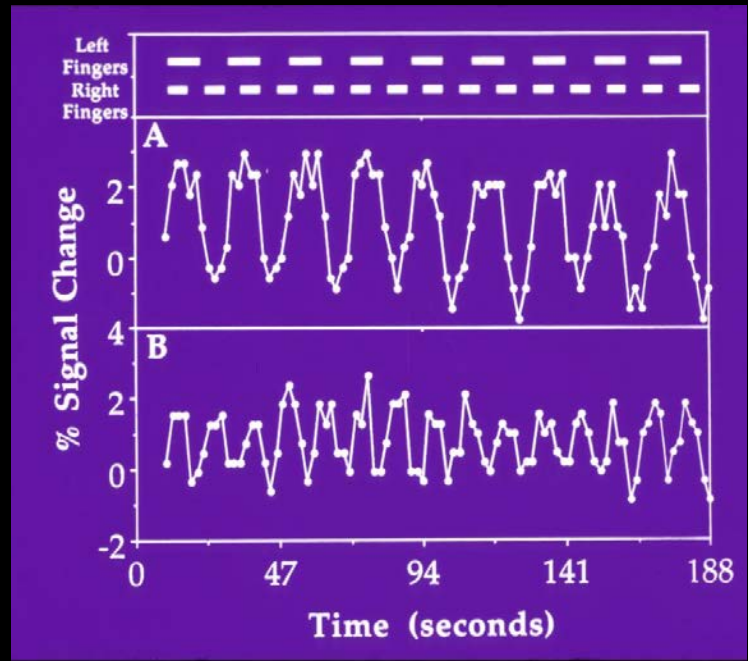

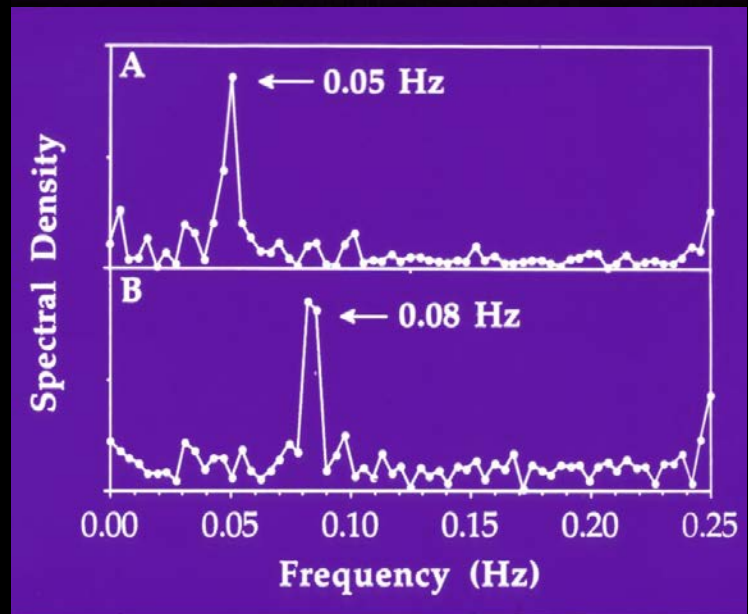

0.08 Hz
0.05 Hz
spectral density
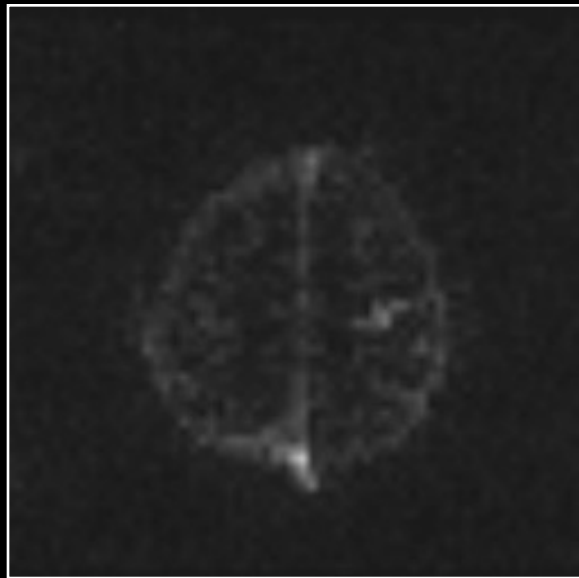

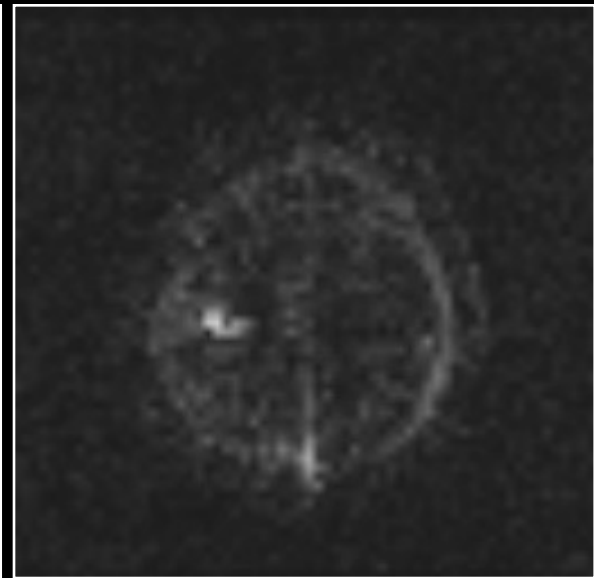

c.c. > 0.5 with spectra

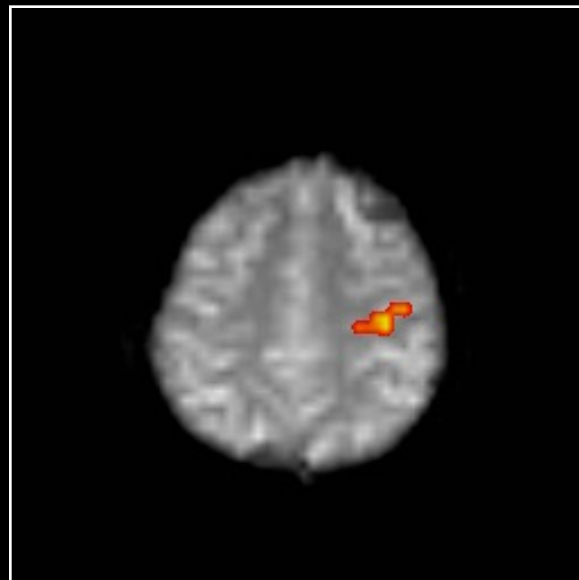

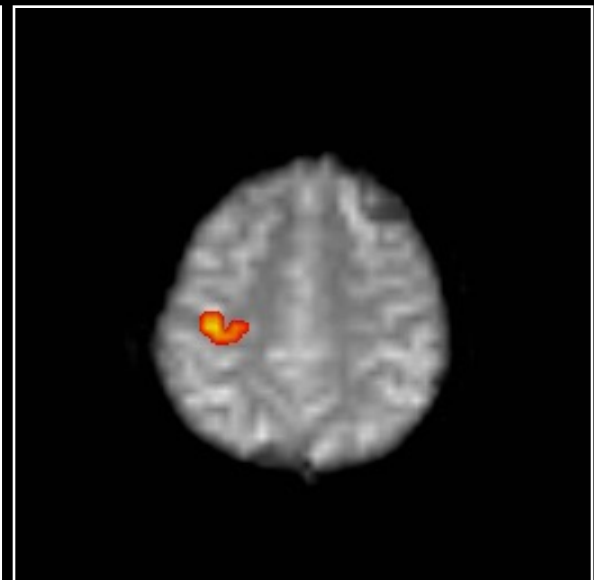

Neuronal Activation Input Strategies

1. Block Design
2. Frequency Encoding
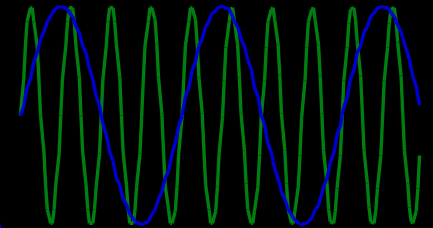

3. Phase Encoding
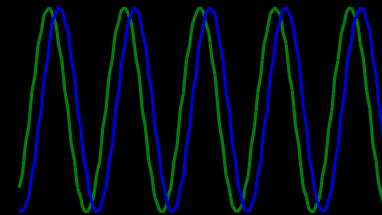

4. Single Event
5. Orthogonal Block Design

6. Free Behavior Design.

Stimulus
Right Visual Field
Mean Eccentricity (degrees)
24
20
14
8
5
3
A
POS
Cal. S.
B
POS
Cal. S.
C
POS
Cal. S.
A'
MT+
PVA
POS
Cal. S.
PO+?
Coll. S.
1 cm
zs_l
B'
MT+
PVA
POS
Cal. S.
PO+?
Coll. S.
1 cm
bs_l
C'
MT+
PVA
POS
PO+?
Cal. S.
Coll. S.
1 cm
jn_l

Stimulus
Right Visual Field
Mean Polar Angle (degrees)
0
90
180
A
POS
Cal. S.
B
POS
Cal. S.
C
POS
Cal. S.
A'
PVA
POS
Cal. S.
Coll. S.
1 cm
zs
B'
PVA
POS
Cal. S.
Coll. S.
1 cm
bs
C'
PVA
POS
Cal. S.
Coll. S.
1 cm
jn

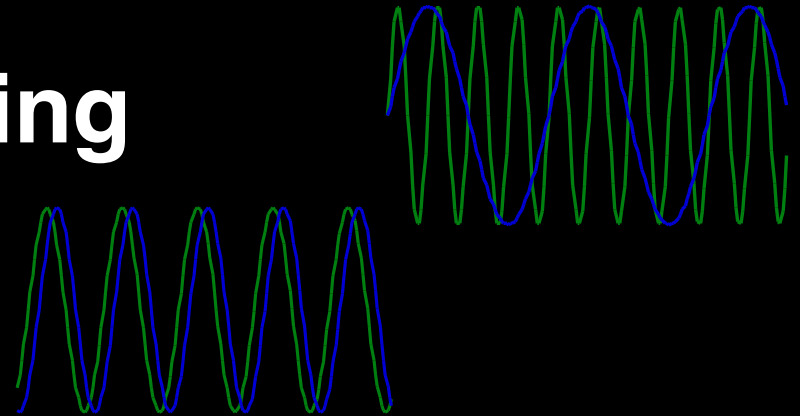

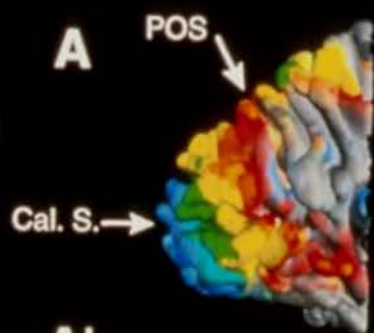

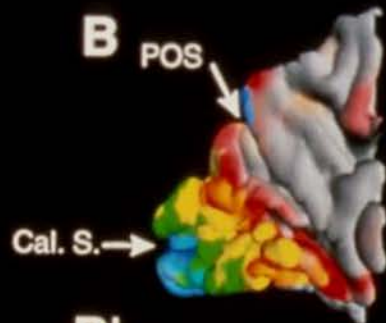

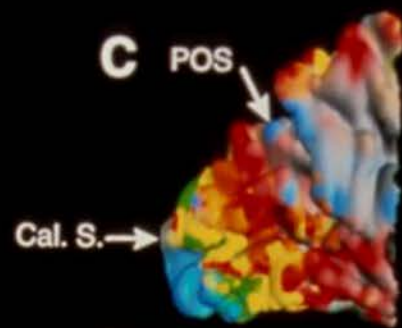

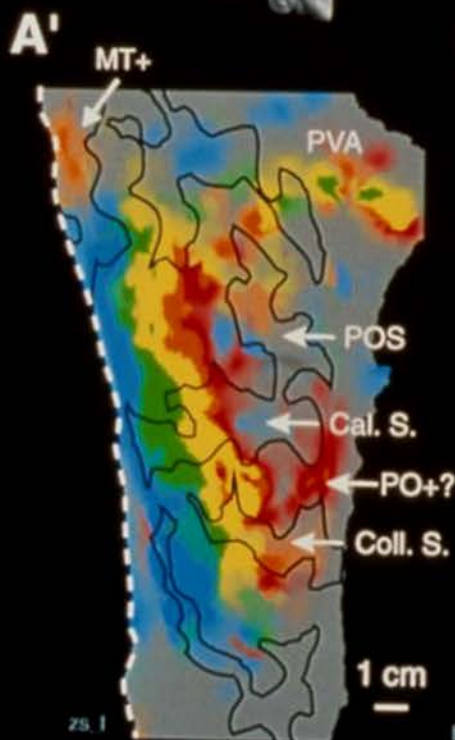

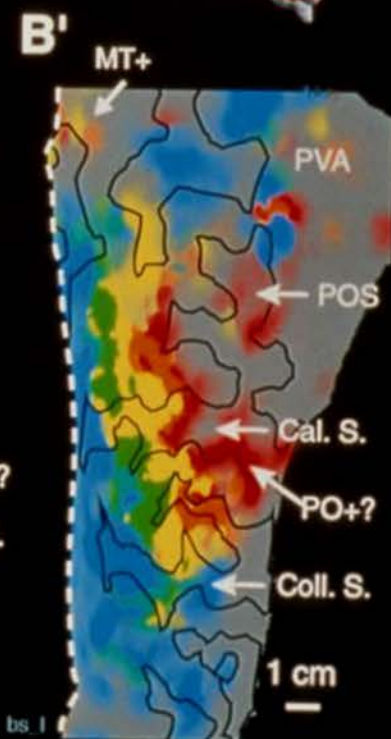

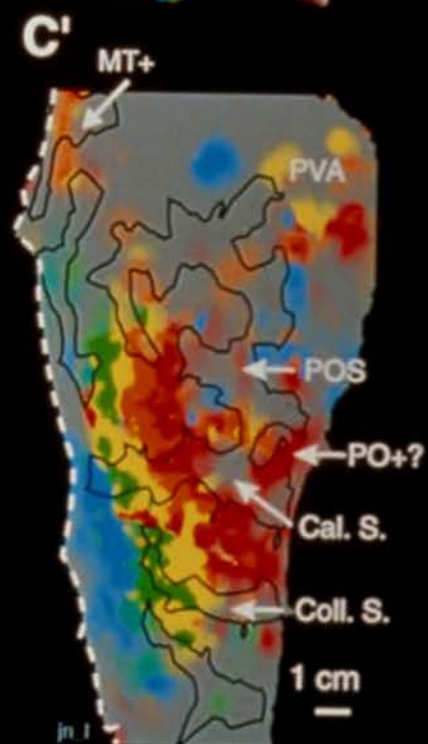

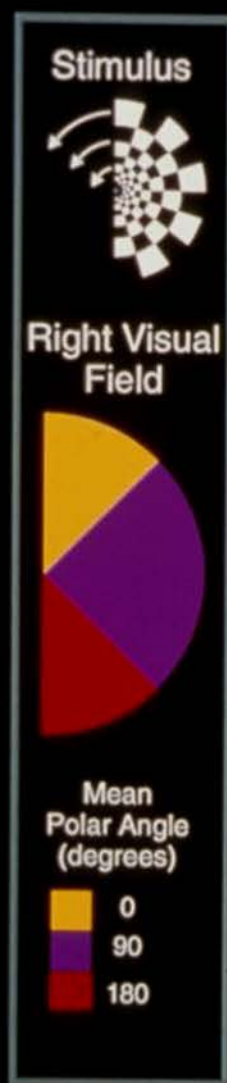

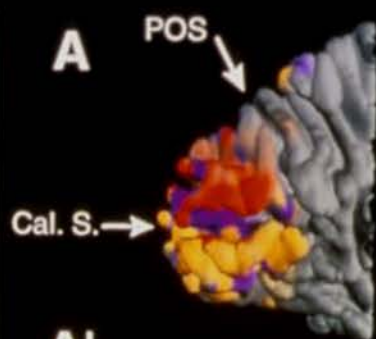

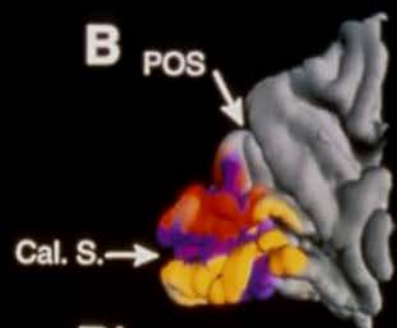

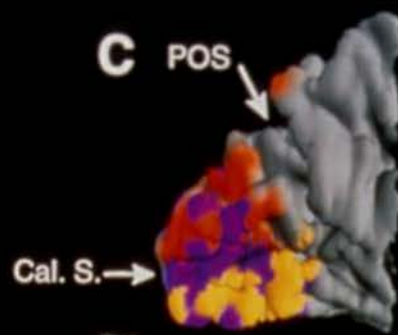

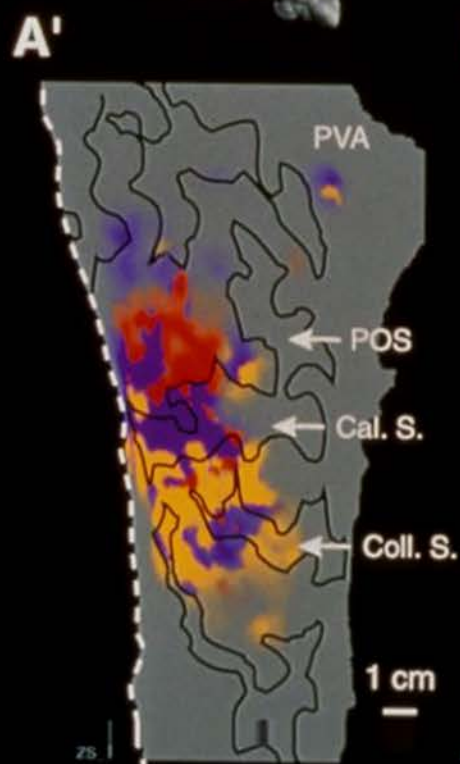

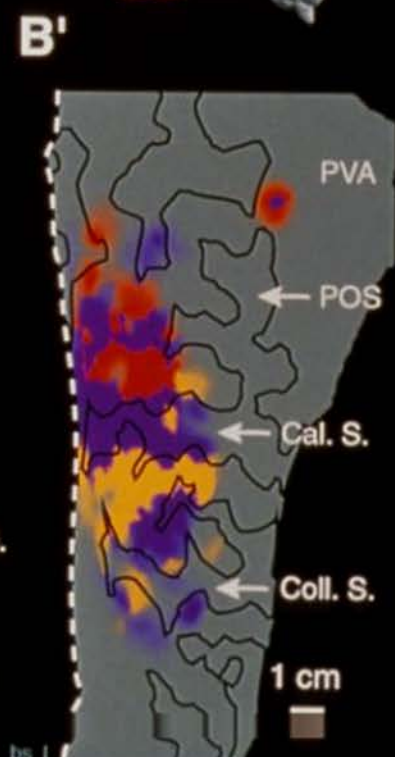

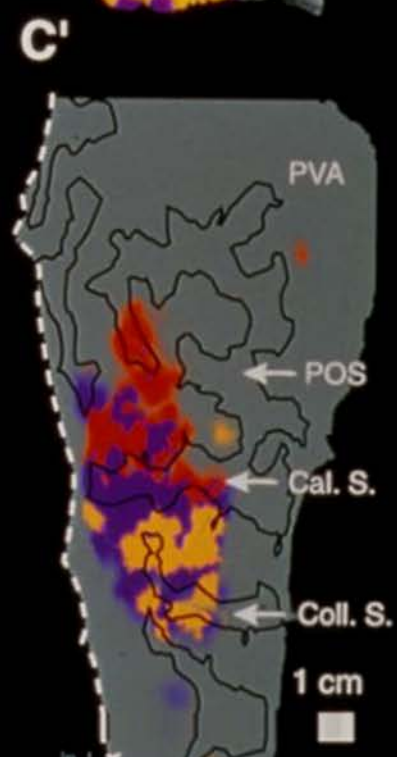

Neuronal Activation Input Strategies

1. Block Design

2. Frequency Encoding

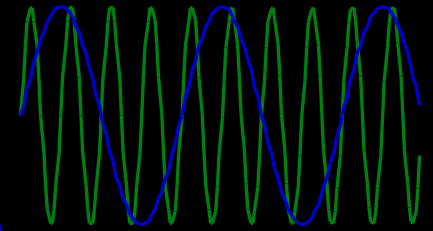

3. Phase Encoding

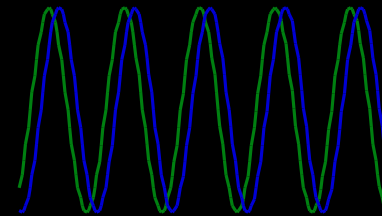

4. Single Event

5. Orthogonal Block Design

6. Free Behavior Design.

Detectability – constant ISI

SD – stimulus duration

ISI – inter-stimulus interval

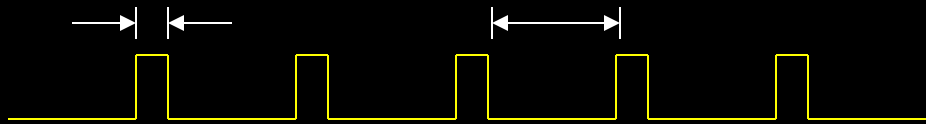

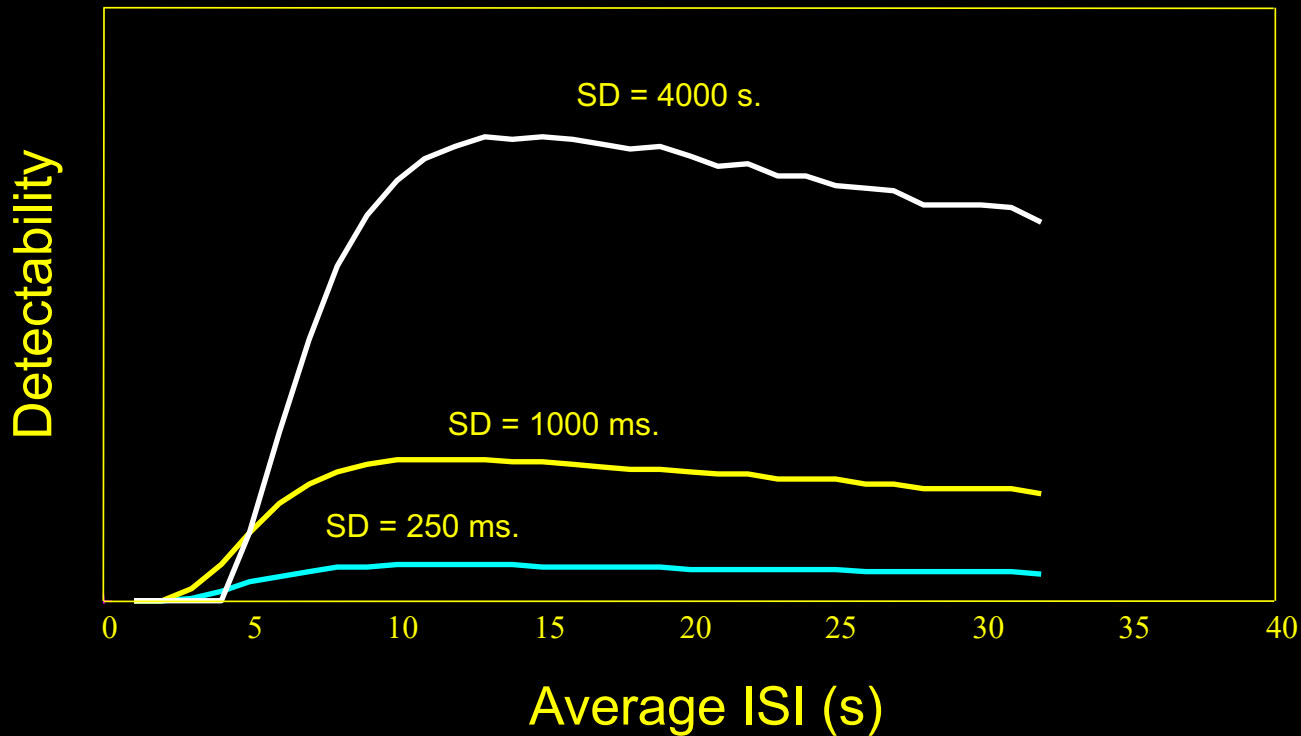

Visual Activation Paradigm: 1 , 2, & 3 Trials

0 sec 20 sec

0 sec2 sec 20 sec

0 sec2 sec4 sec 20 sec

Response to Multiple Trials: Subject RW

RAW DATA

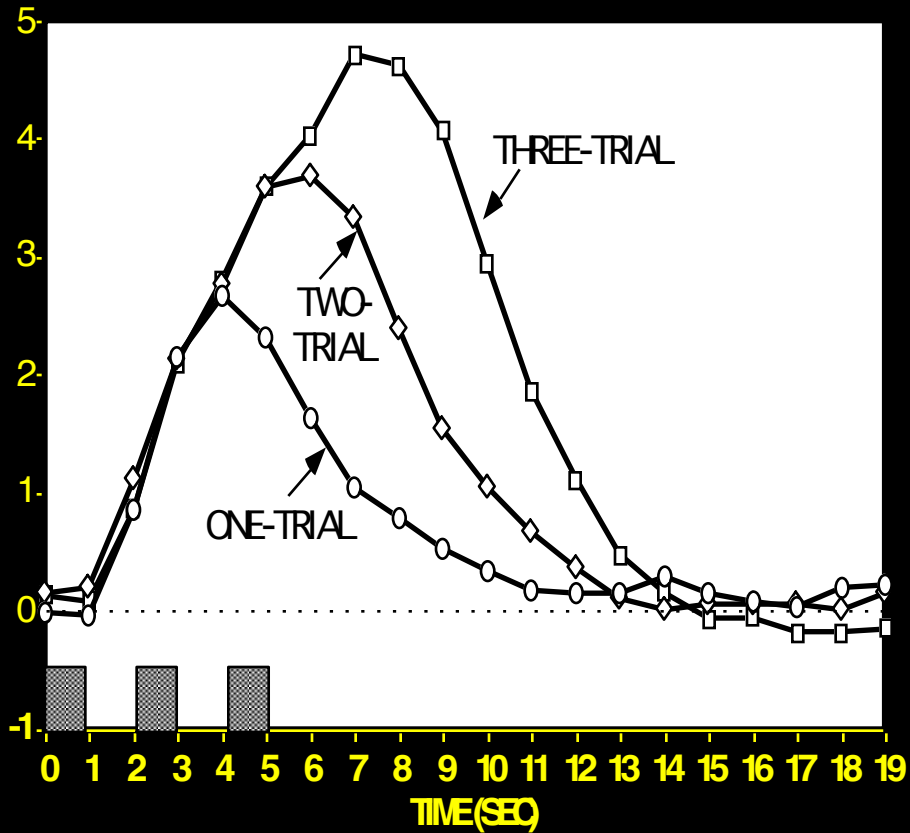

ESTIMATED RESPONSES

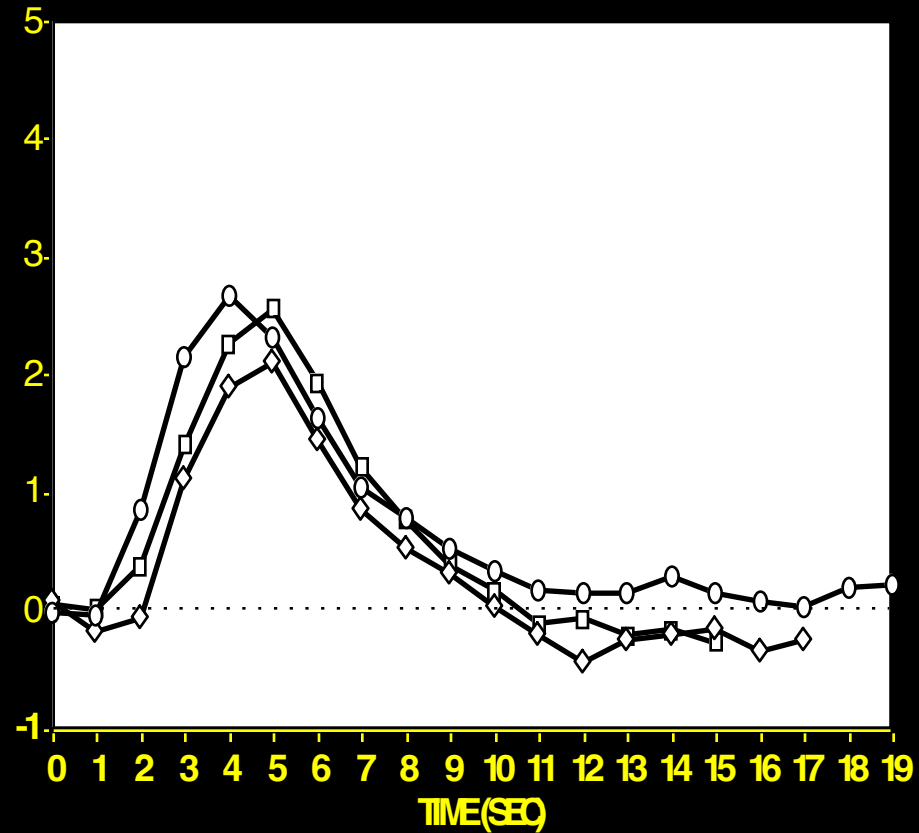

Detectability vs. Average ISI

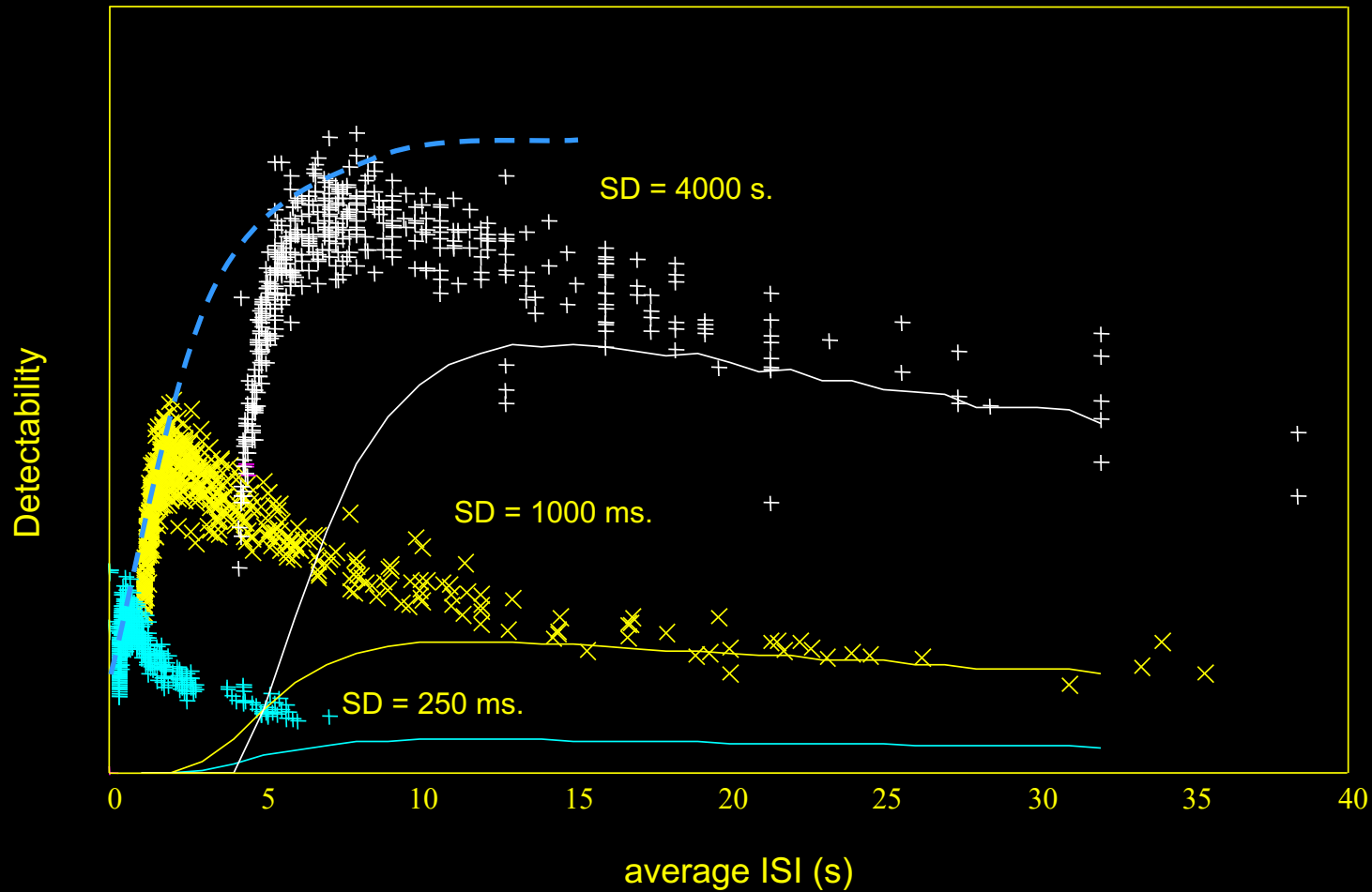

Speaking - Blocked Trial

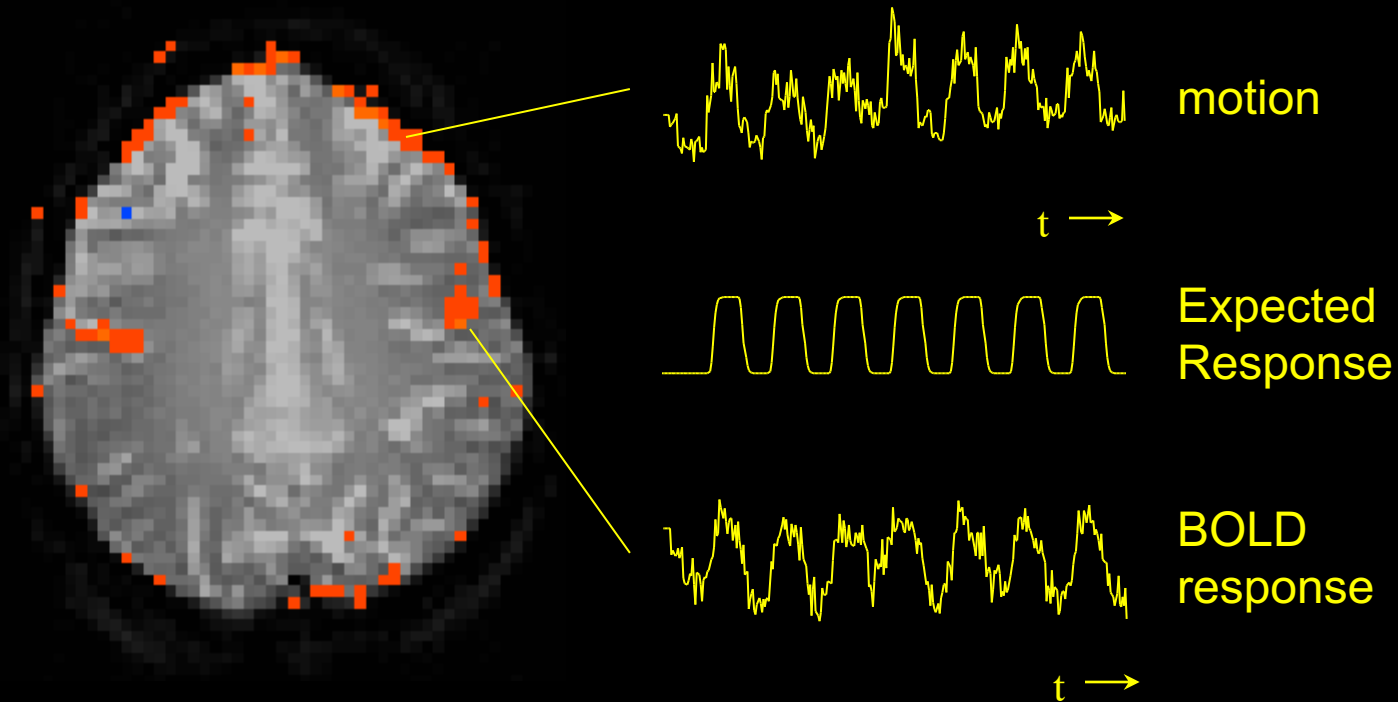

fMRI during tasks that involve brief motion

Blocked Design

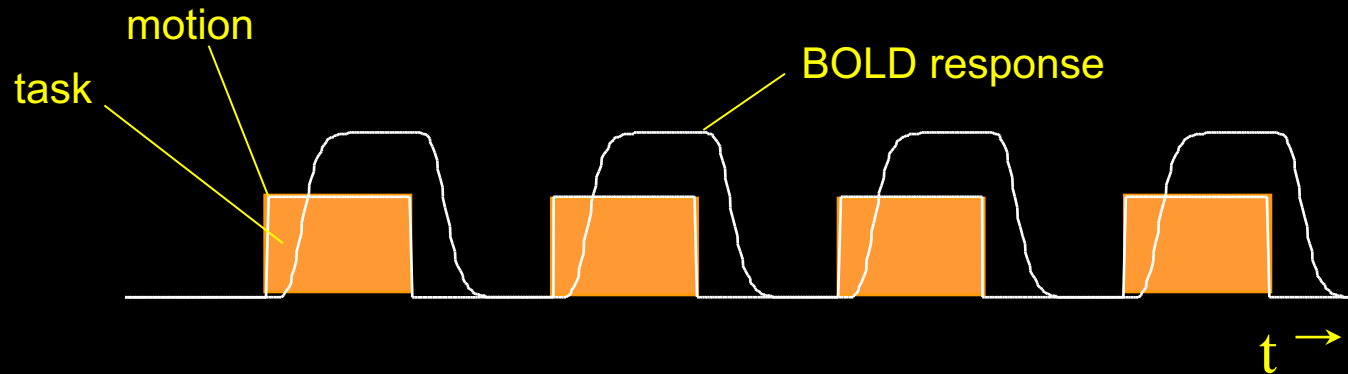

Event-Related Design

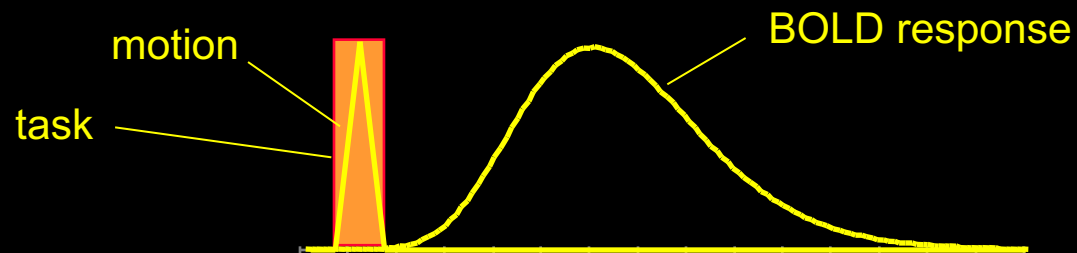

Overt Word Production

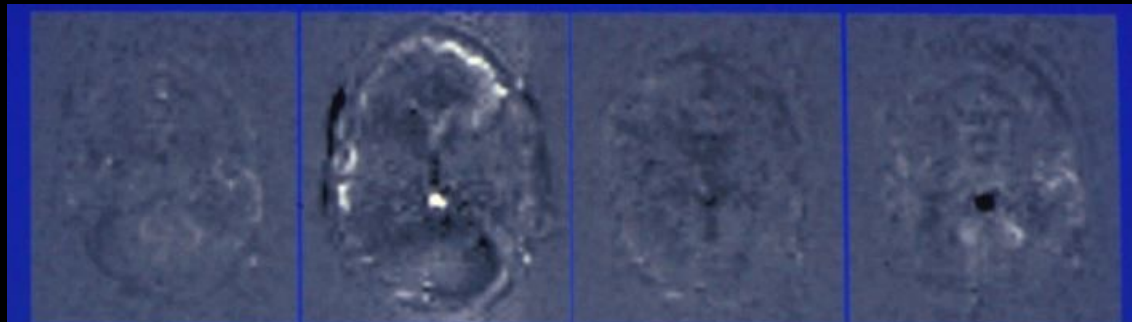

2 3 4 5

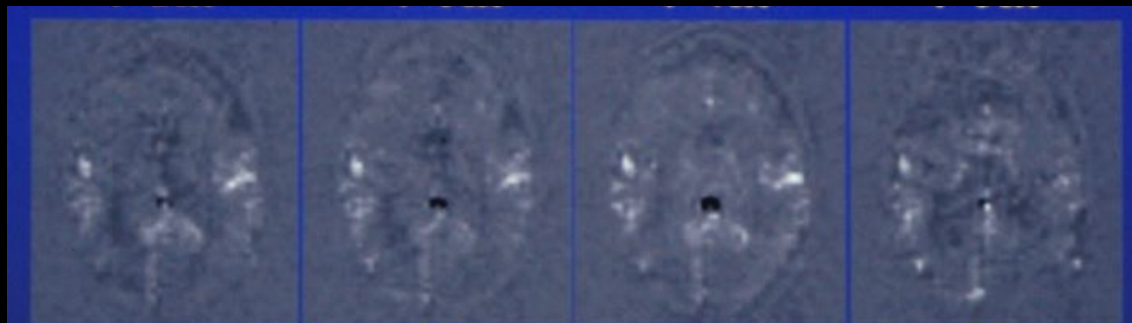

6 7 8 9

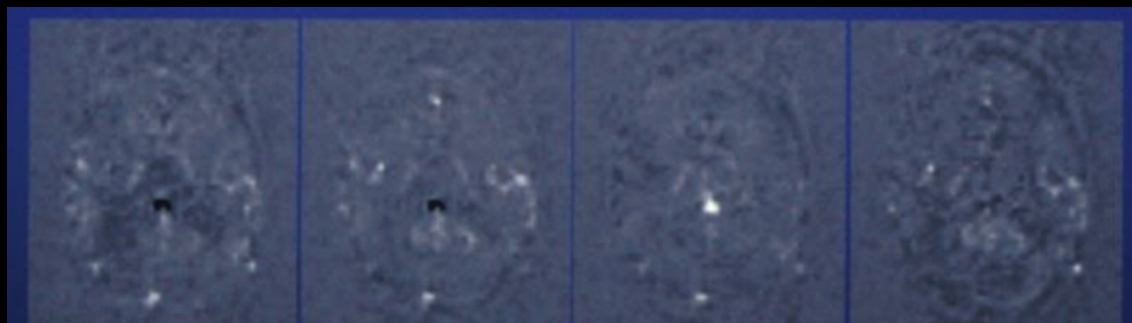

10 11 12 13

Motion-Decoupled fMRI:
Functional MRI during of overt word production

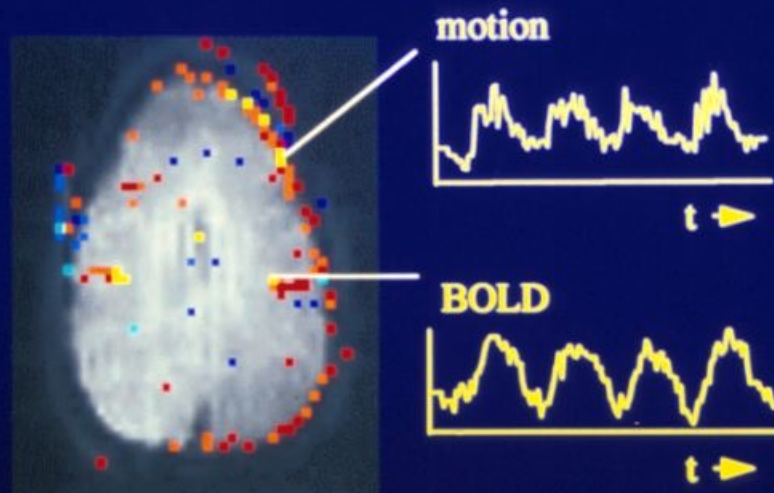

"block-trial" paradigm

Motion induced signal changes resemble functional (BOLD) signal changes

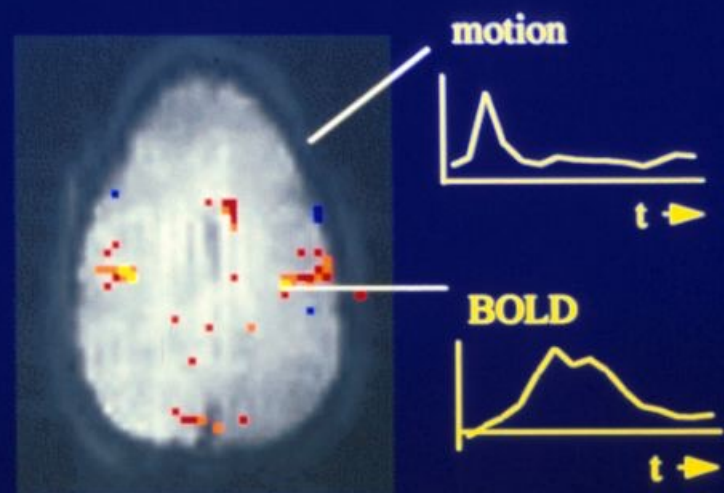

"single-trial" paradigm

Motion induced and BOLD signal changes are separated in time

R.M. Birn, et al.

Tongue Movement

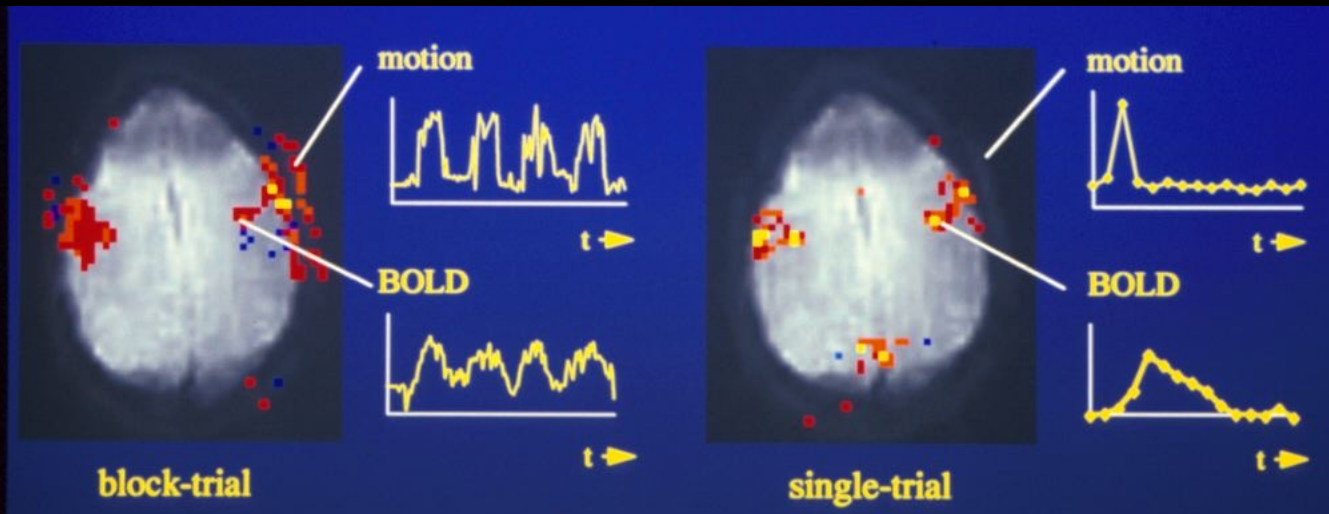

Jaw Clenching

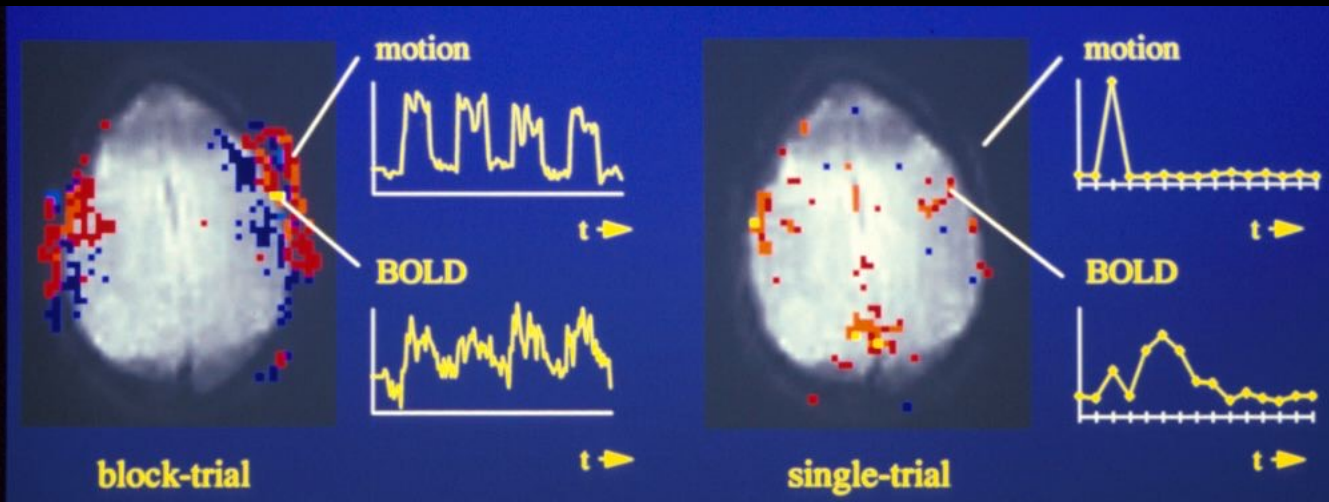

Constant ISI

Speaking - ER-fMRI

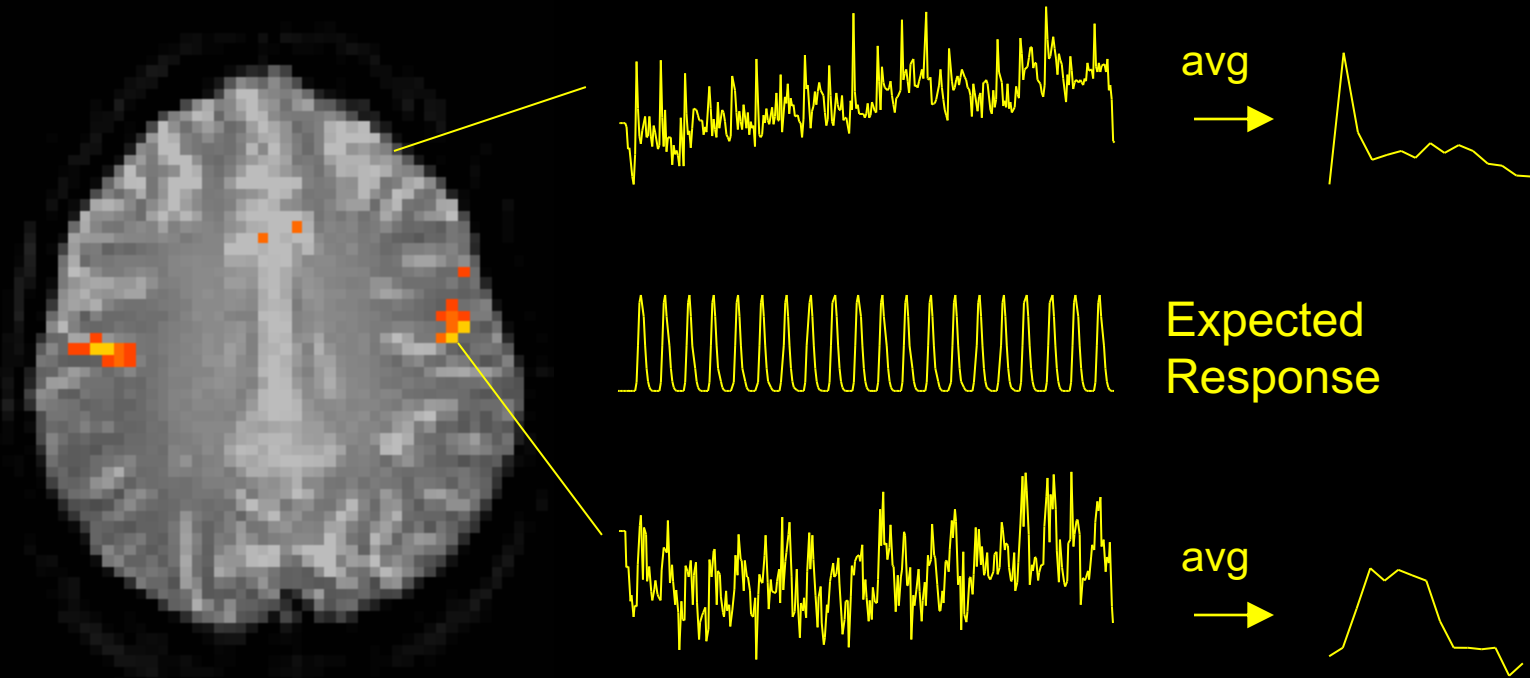

Swallowing - Event-Related

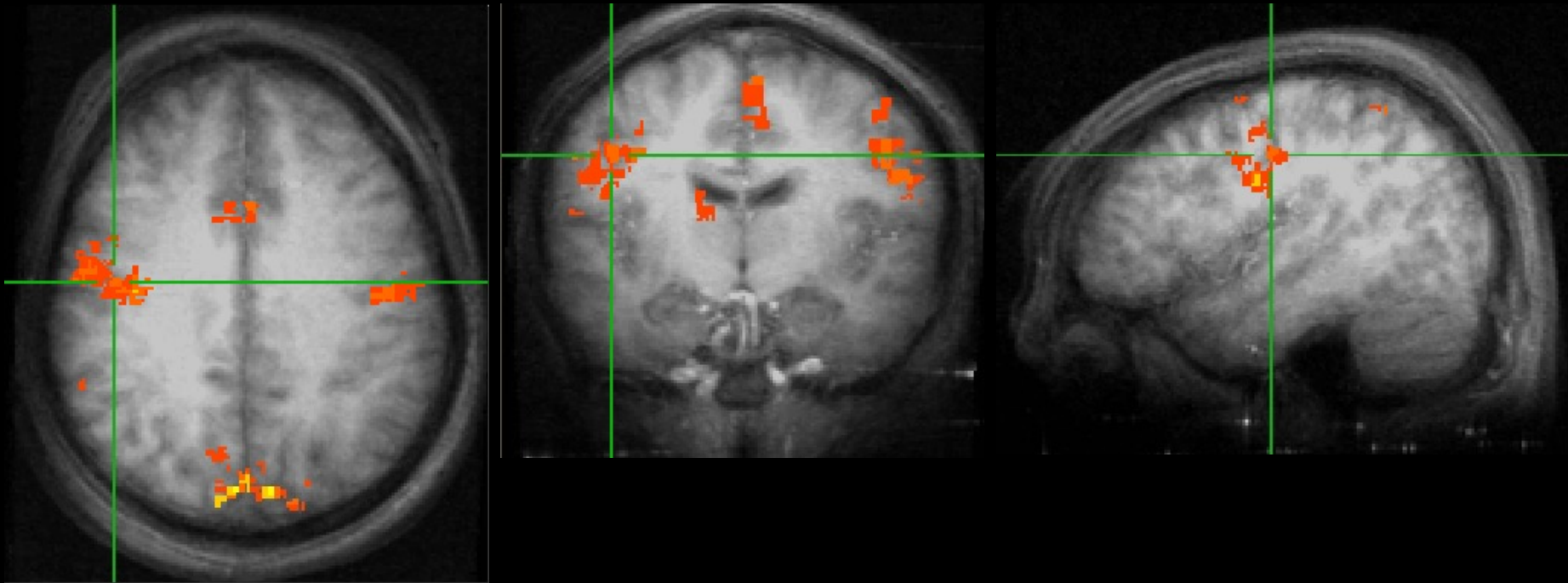

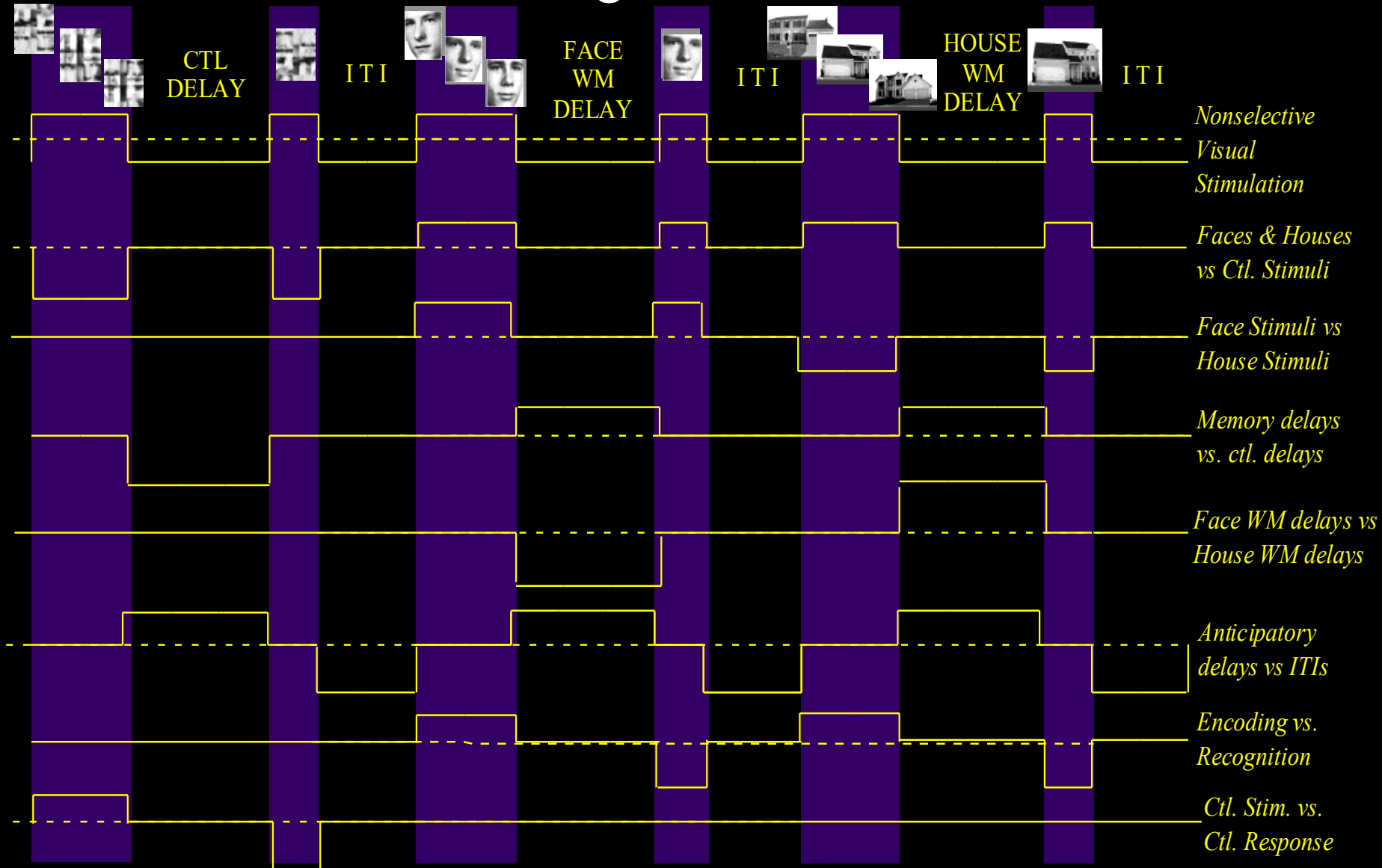

Neuronal Activation Input Strategies

1. Block Design

2. Frequency Encoding

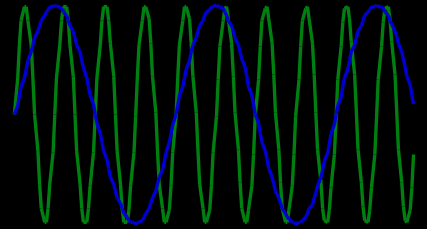

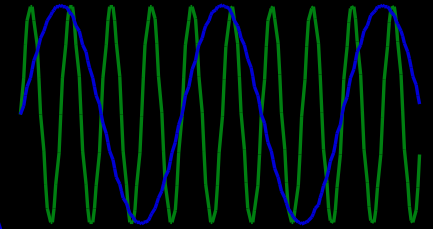

3. Phase Encoding

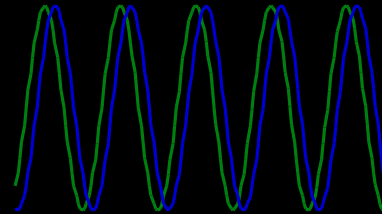

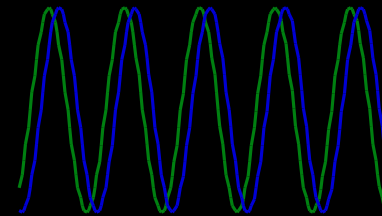

4. Single Event

5. Orthogonal Block Design

6. Free Behavior Design.

Example of a Set of Orthogonal Contrasts for Multiple Regression

Neuronal Activation Input Strategies

1. Block Design

2. Frequency Encoding

3. Phase Encoding

4. Single Event

5. Orthogonal Block Design

6. Free Behavior Design.

Free Behavior Design

Use a continuous measure as a reference function:

- Task performance
- Skin Conductance
- Heart, respiration rate..
- Eye position
- EEG

The Skin Conductance Response (SCR)

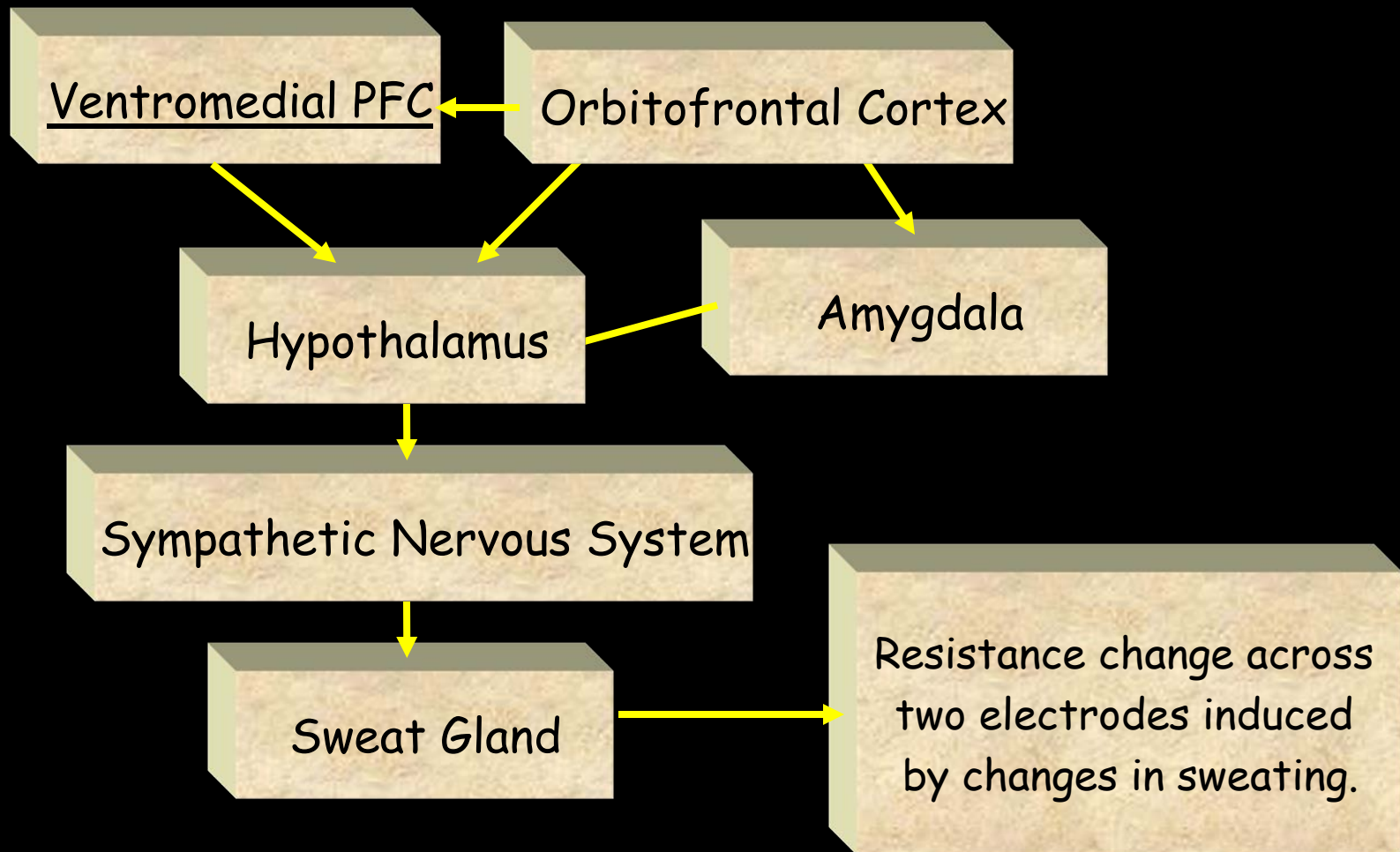

Skin Conductance Dynamics

FIGURE 1. Diagrammatic skin conductance response.

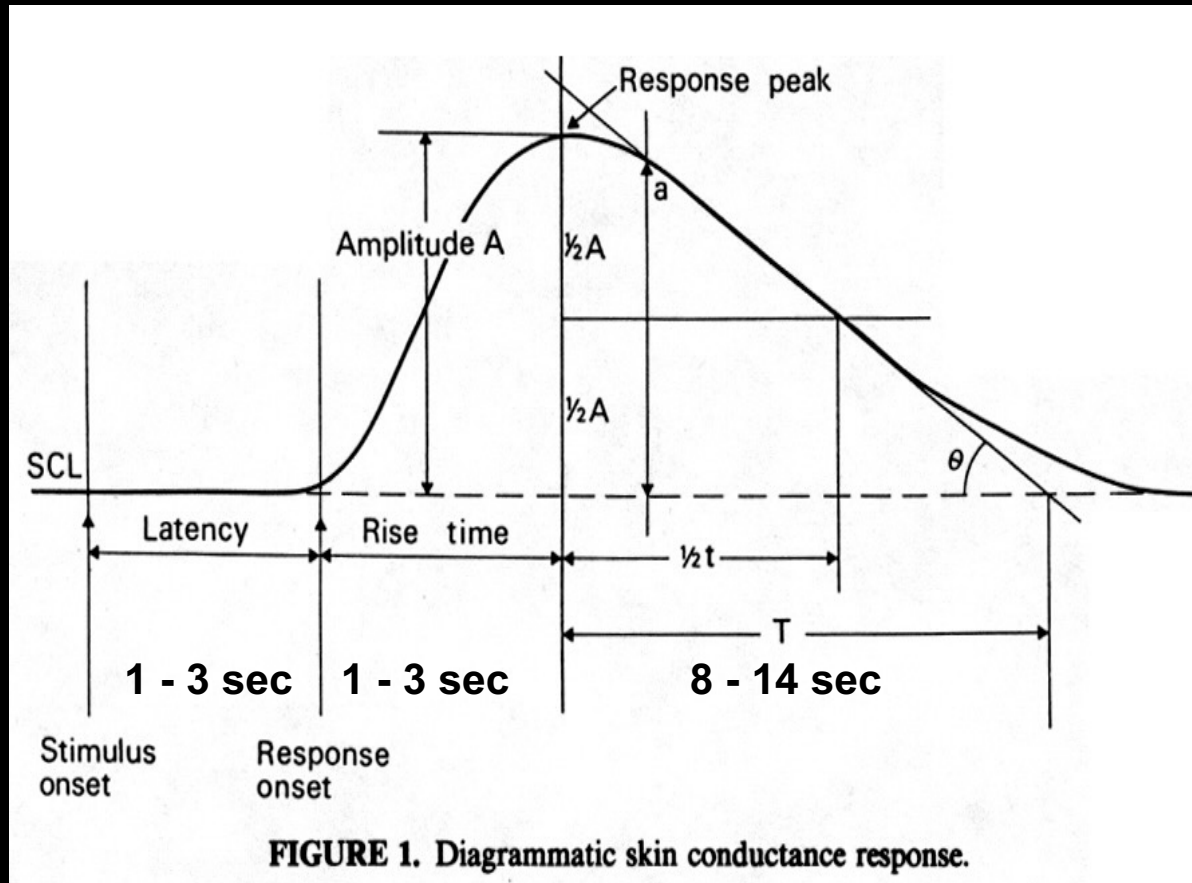

•Boucsein, Wolfram (1992). Electrodermal Activity. Plenum Press, NY

•Venables, Peter, (1991). Autonomic Activity ANYAS 620:191-207.

Brain activity correlated with SCR during “Rest”

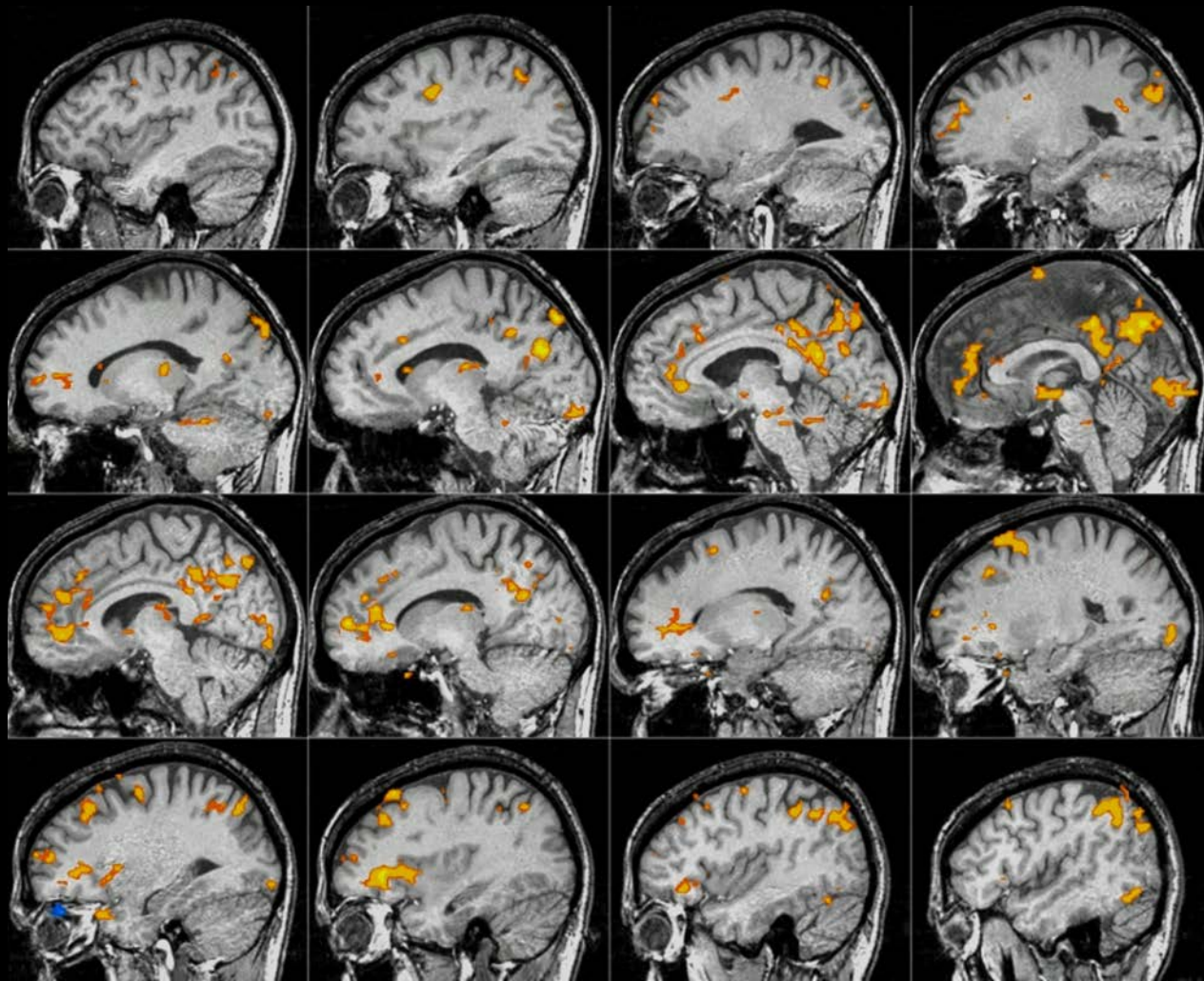

The 10 Things

1. The Scanning Technique (MRI)
2. Necessary Technical skills and/or People
3. Imaging and Processing steps
4. Types of Functional Contrast
5. Details of Functional Contrast
6. Types of Artifacts
7. Methods to Bypass or Remove Artifacts
8. Types of Applications
9. Limits of Techniques and Applications
10. Some “rules of thumb”

Types of Applications

- Clinical
  - presurgical mapping
  - perfusion mapping
  - correlation with disorders
- Physiology
- Basic Neuroscience
- Cognitive Neuroscience
- Psychiatry
- Psychology
- Pharmacology

The 10 Things

1. The Scanning Technique (MRI)
2. Necessary Technical skills and/or People
3. Imaging and Processing steps
4. Types of Functional Contrast
5. Details of Functional Contrast
6. Types of Artifacts
7. Methods to Bypass or Remove Artifacts
8. Types of Applications
9. Limits of Techniques and Applications
10. Some “rules of thumb”

Regions of Interest Used for Hemi-Field Experiment

Right Hemisphere

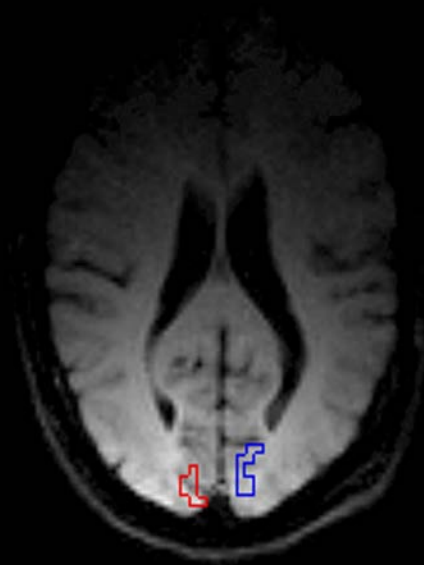

Left Hemisphere

9.0 seconds
15 seconds
500 msec
500 msec
10
20
30
Time (seconds)

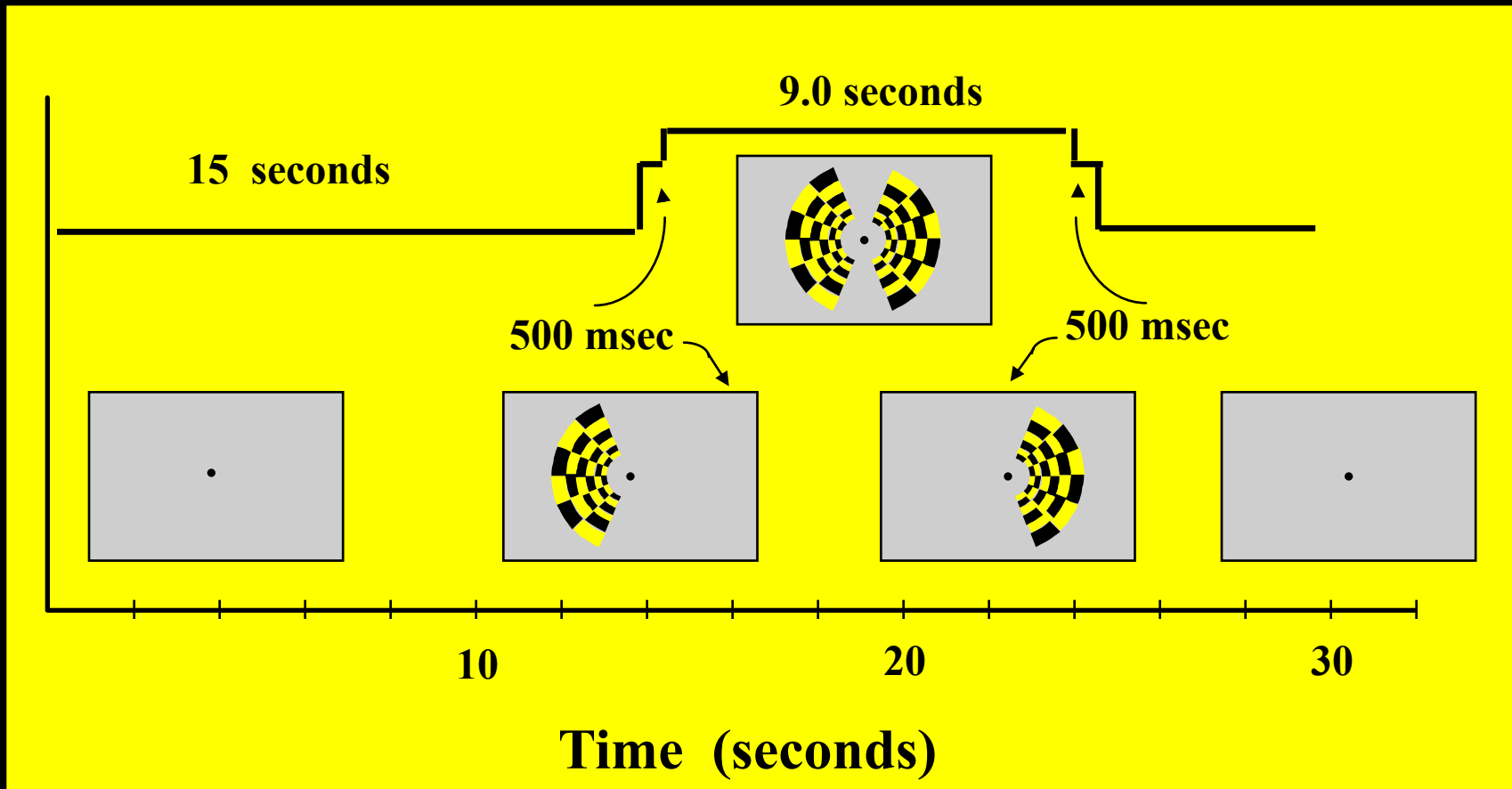

Hemi-field with 500 msec asynchrony

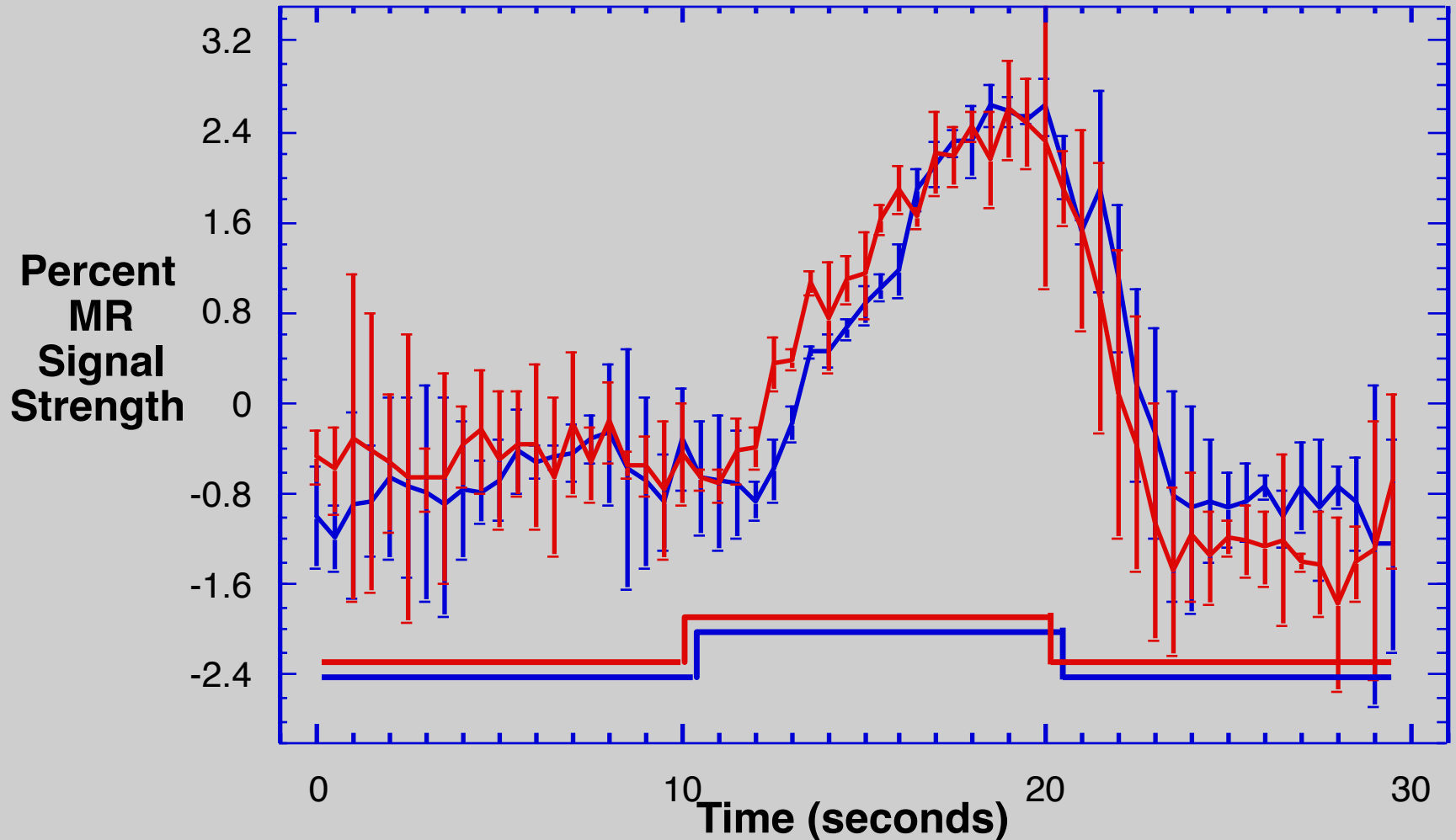

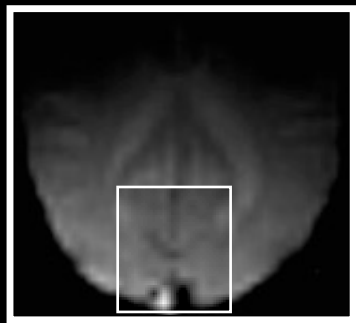

500 ms

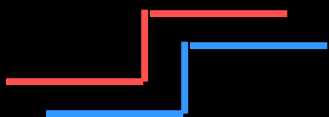

500 ms

Right Hemifield

Left Hemifield

+ 2.5 s

0 s

- 2.5 s

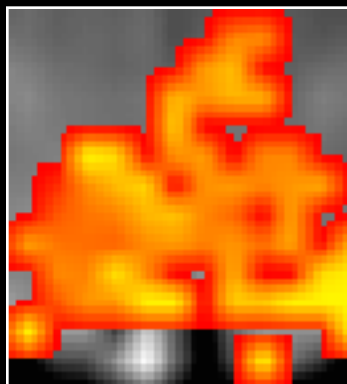

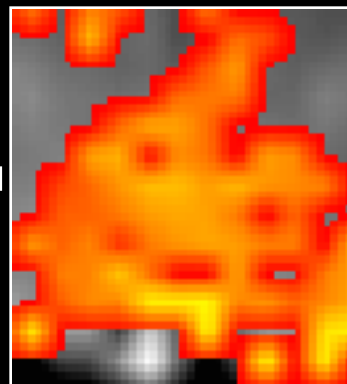

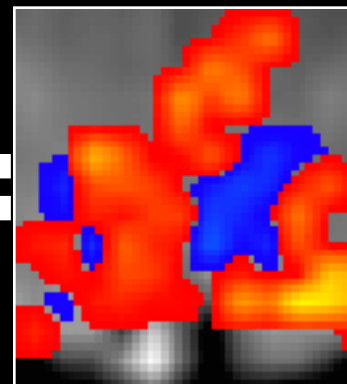

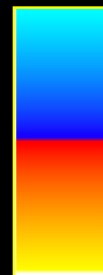

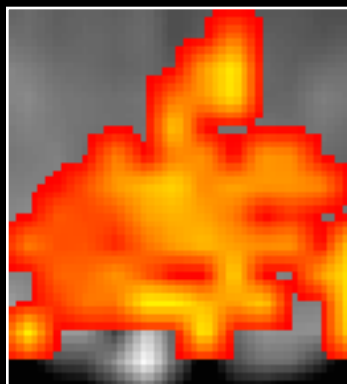

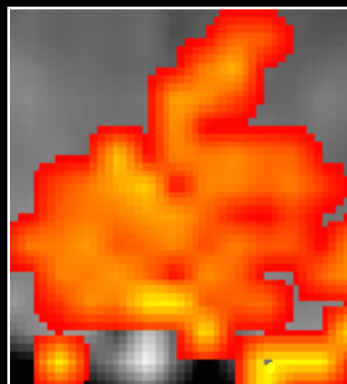

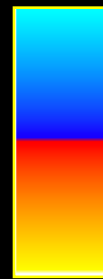

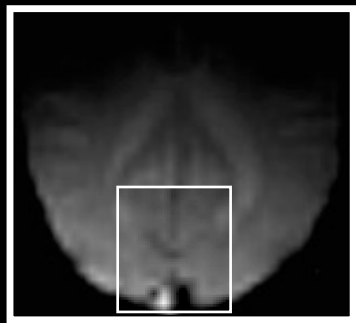

250 ms 250 ms

Right Hemifield

Left Hemifield

+ 2.5 s

0 s

- 2.5 s

Single Shot Imaging

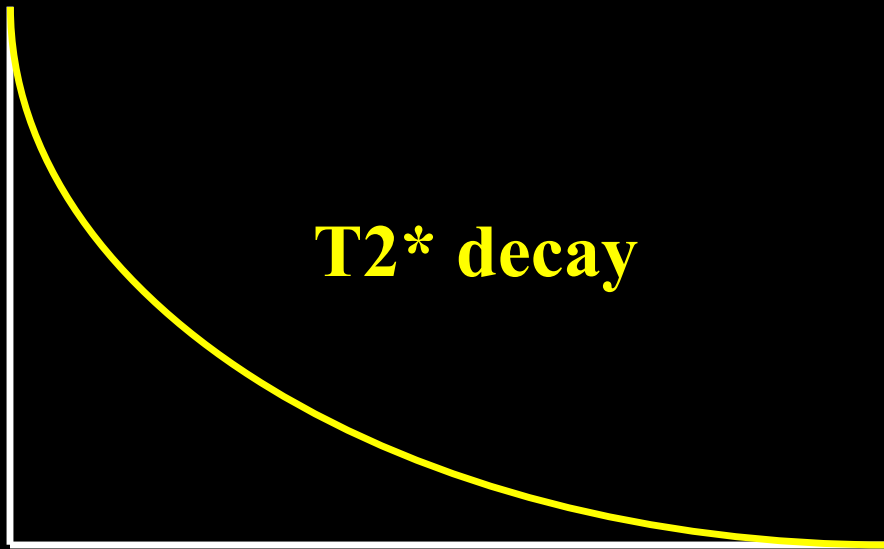

≈ 20 to 40 ms

Multishot Imaging

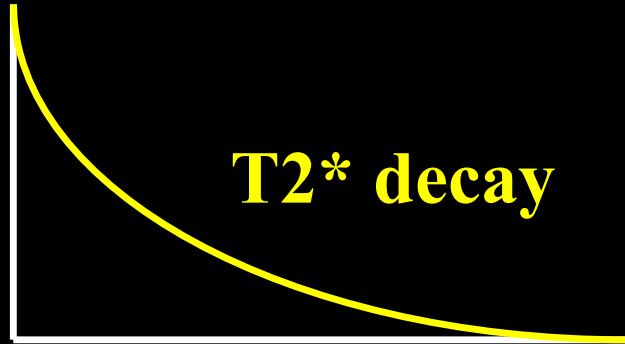

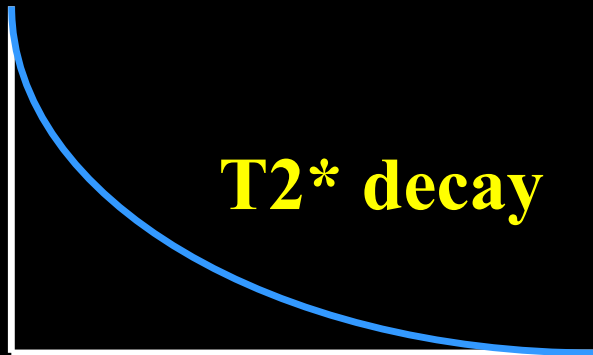

Multi Shot EPI

Excitations	1	2	4	8	
Matrix Size	64 x 64		128 x 128	256 x 128	256

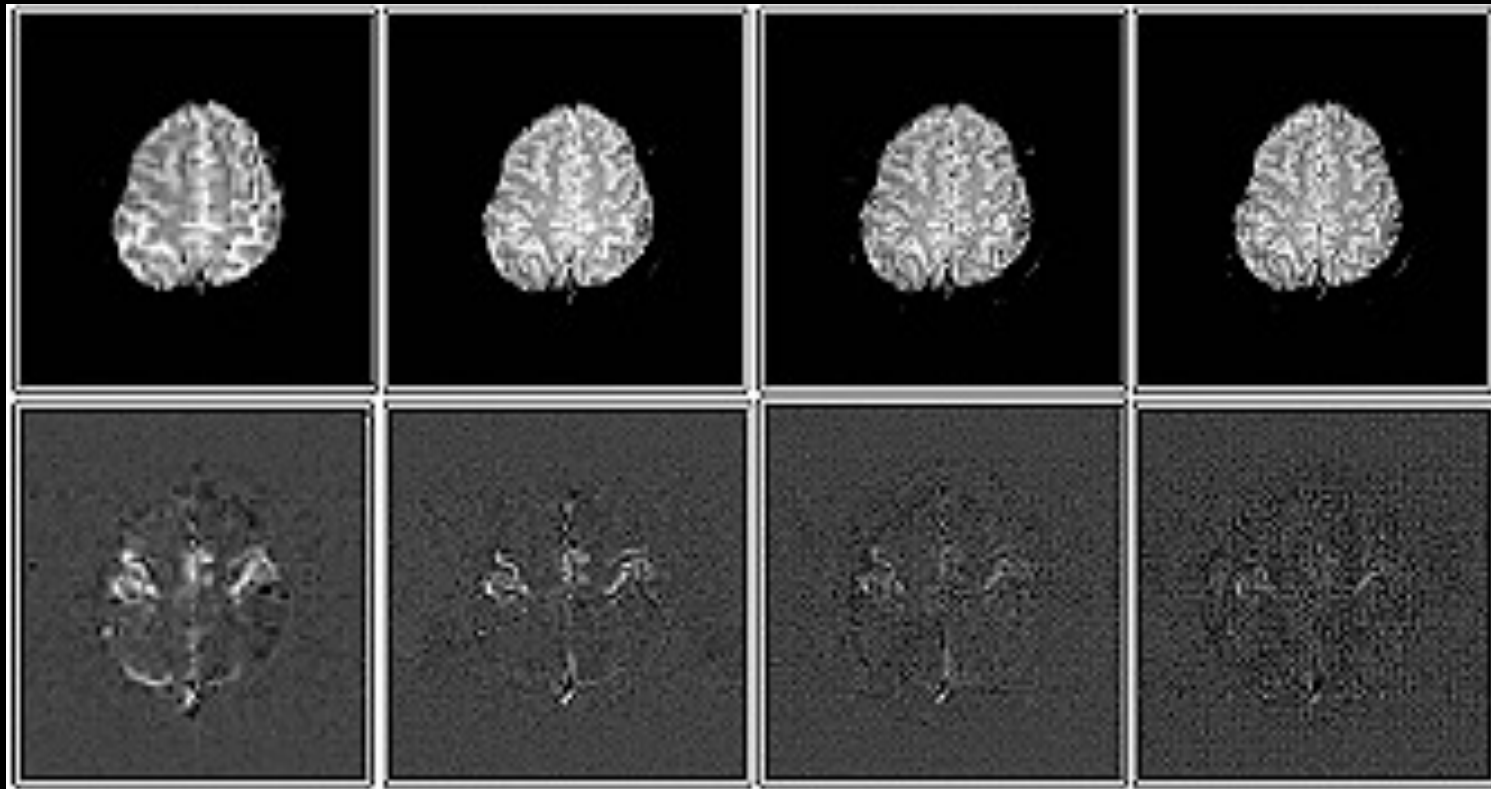

Partial k-space imaging

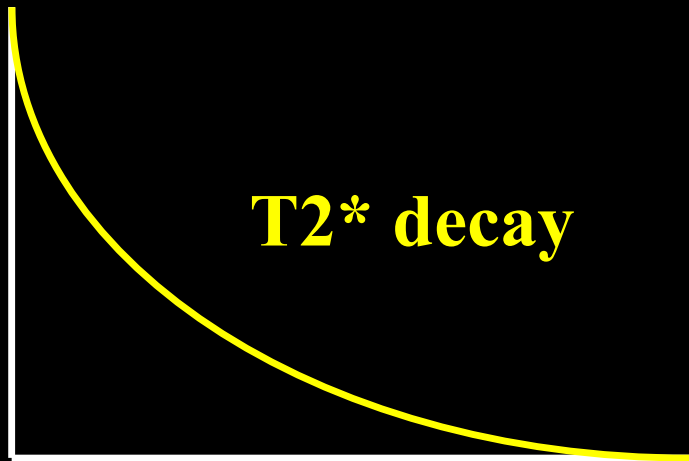

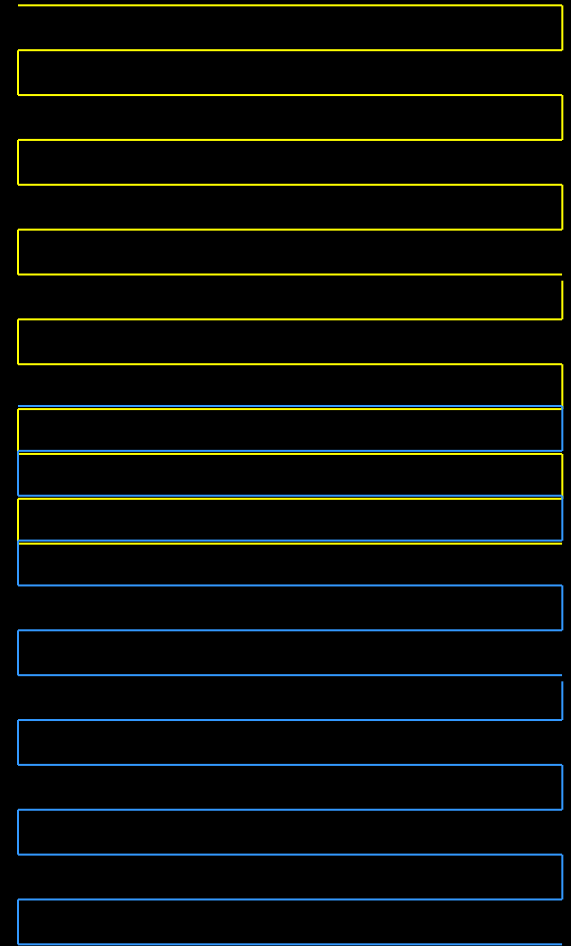

Single - Shot EPI at 3T:
Half NEX, 256 x 256, 16 cm FOV

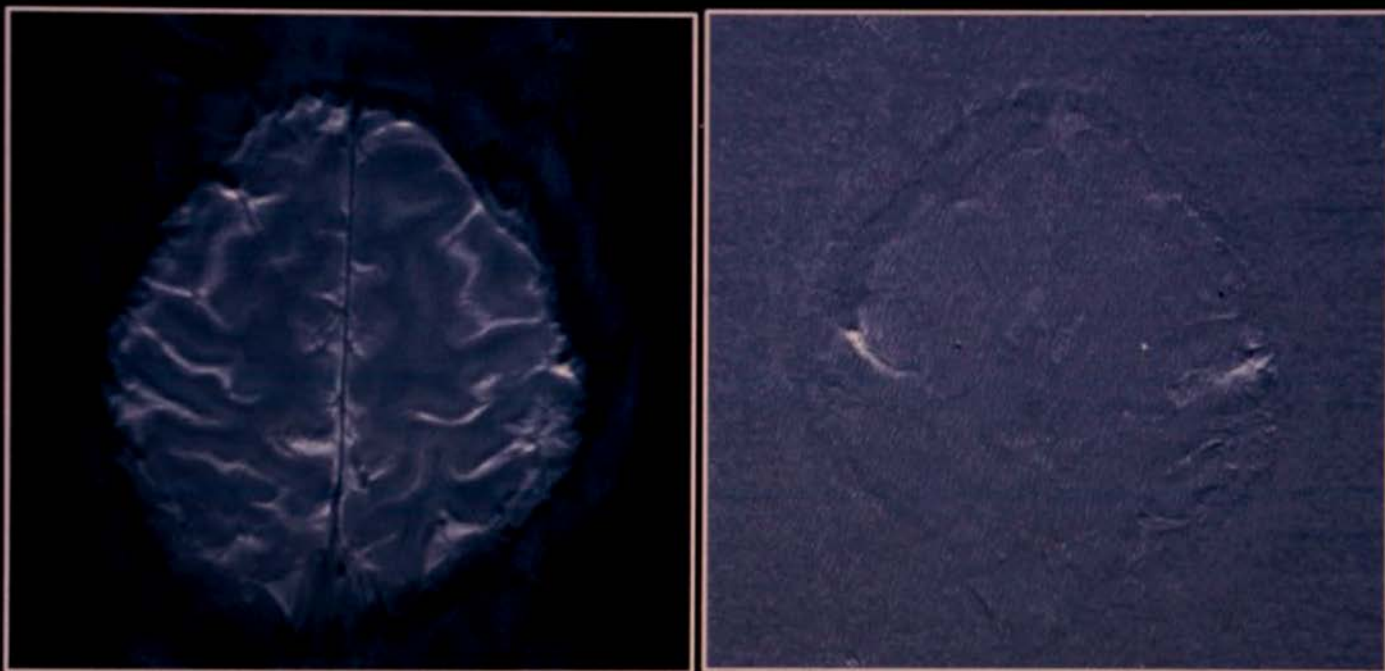

Fractional Signal Change
2.5 mm²
1.25 mm²
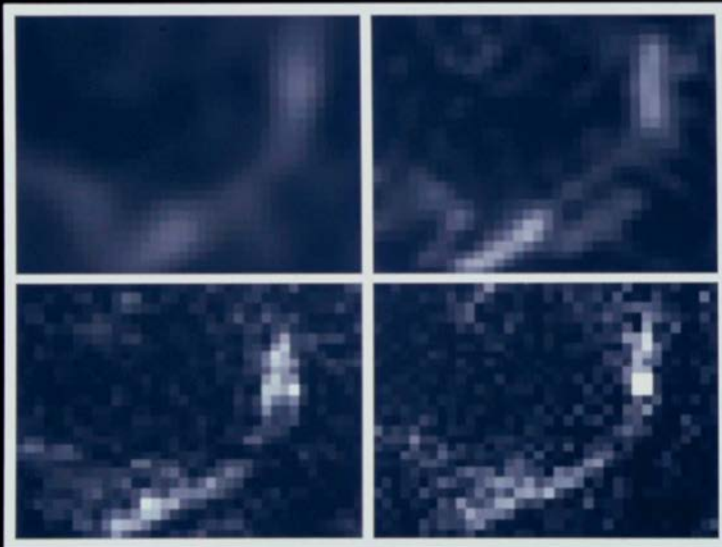

0.83 mm²
0.62 mm²
Number of Voxels
0
10
20
30
40
50
60
70
0
4
8
12
16
20
Fractional Signal Change
64 x 64 (2.5 mm)
96 x 96 (1.67 mm)
128 x 128 (1.25 mm)
192 x 192 (0.83 mm)

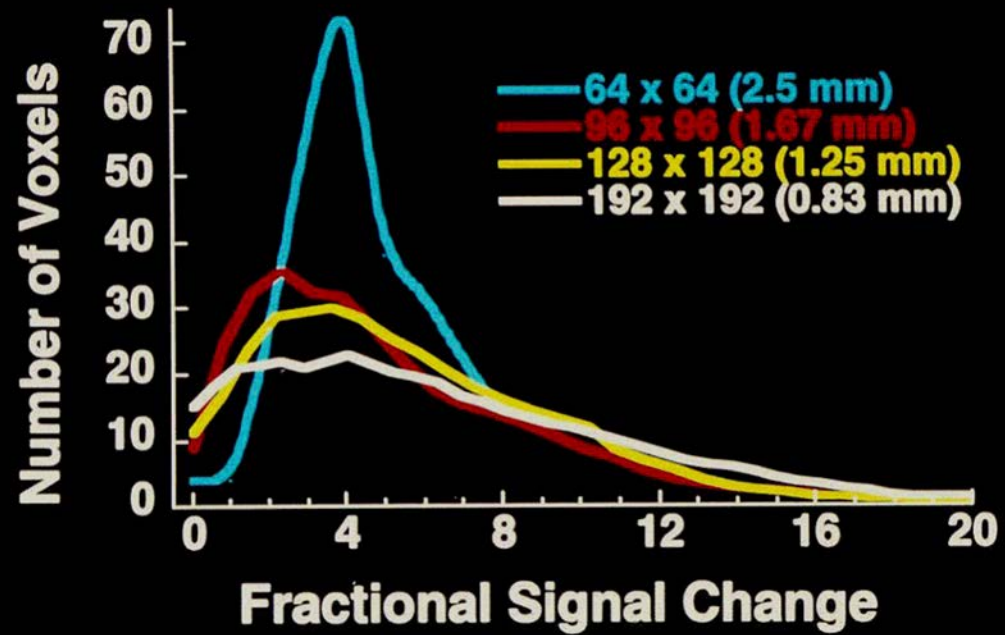

ODC Maps using fMRI

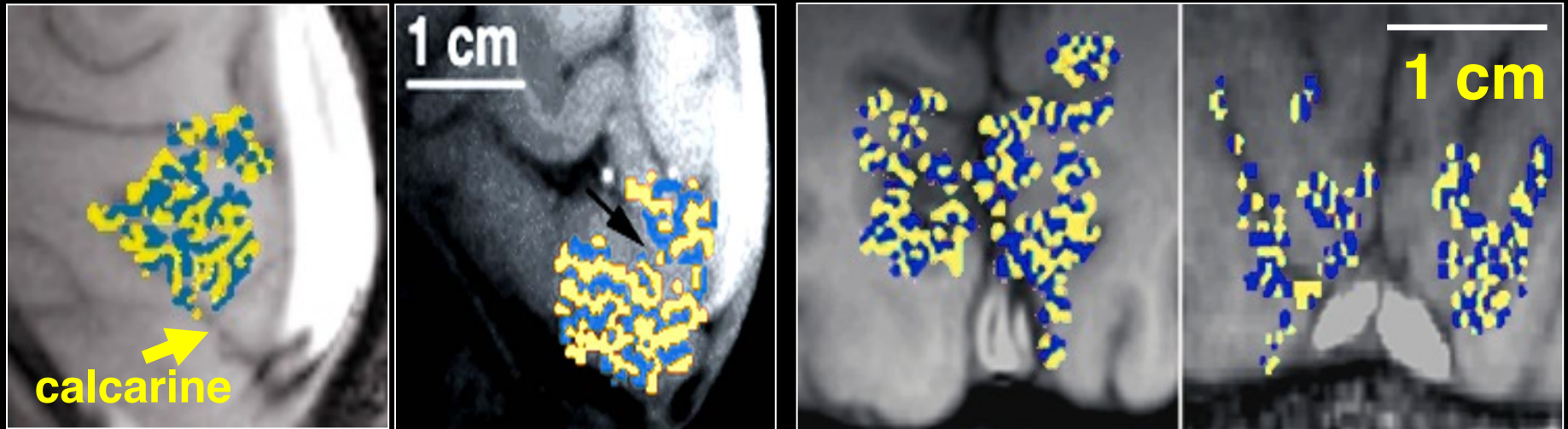

- Identical in size, orientation, and appearance to those obtained by optical imaging[1] and histology[3,4].

[1]Malonek D, Grinvald A. *Science* 272, 551-4 (1996).
[3]Horton JC, Hocking DR. *J Neurosci* 16, 7228-39 (1996).
[4]Horton JC, et al. *Arch Ophthalmol* 108, 1025-31 (1990).

The 10 Things

1. The Scanning Technique (MRI)
2. Necessary Technical skills and/or People
3. Imaging and Processing steps
4. Types of Functional Contrast
5. Details of Functional Contrast
6. Types of Artifacts
7. Methods to Bypass or Remove Artifacts
8. Types of Applications
9. Limits of Techniques and Applications
10. Some “rules of thumb”

“Rules of Thumb”

Signal Dropout – shimming limits
Image Warping
Resolution
Repetition Time (TR)
Echo Time (TE)
Time necessary for a slice
Amount of averaging necessary
Smoothing? (spatial, temporal)
RF coils
Comparisons within/across subjects

The 10 Things

1. The Scanning Technique (MRI)
2. Necessary Technical skills and/or People
3. Imaging and Processing steps
4. Types of Functional Contrast
5. Details of Functional Contrast
6. Types of Artifacts
7. Methods to Bypass or Remove Artifacts
8. Types of Applications
9. Limits of Techniques and Applications
10. Some “rules of thumb”

Additional Thanks To...

Eric Wong, UCSD
Robert Savoy, MGH
Richard Hoge, MGH
Randy Buckner, Wash. U.
Ted DeYoe, MCW
Sue Courtney, Johns Hopkins U
Rasmus Birn, NIH
Ziad Saad, NIH
Patrick Bellgowan, NIH

Functional Imaging Methods / 3T Group

Staff Scientists:

Sean Marrett

Jerzy Bodurka

Post Docs:

Rasmus Birn

Patrick Bellgowan

Ziad Saad

Graduate Student:

Natalia Petridou

Summer Student:

Dan Kelley

Program Assistant:

Kay Kuhns

August, 2000