

Patient Information

Patient Name	Test Patient	Patient ID	PT-001
Age	45	Examination Date	27/05/2026

AI Diagnosis Result

DR Grade	Grade 2 — Moderate NPDR
Confidence	79.5%
Clinical Action	■ REFER TO SPECIALIST
Recommendation	Moderate NPDR detected. Refer to specialist.
Description	Moderate NPDR. More microaneurysms, hemorrhages, and exudates.

Grade Probability Distribution

DR Grade	Probability	Risk Level
Grade 0 — No DR	0.6%	None
Grade 1 — Mild NPDR	16.9%	Low
Grade 2 — Moderate NPDR	79.5%	Moderate
Grade 3 — Severe NPDR	0.1%	High
Grade 4 — Proliferative DR	3.0%	Critical

Retinal Analysis — Grad-CAM Explainability



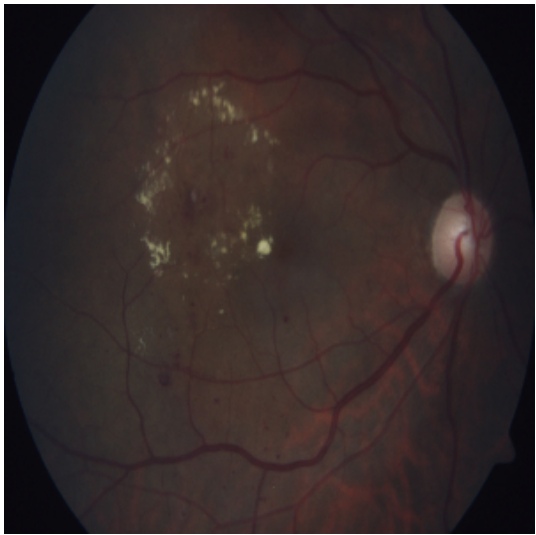

Original retinal image



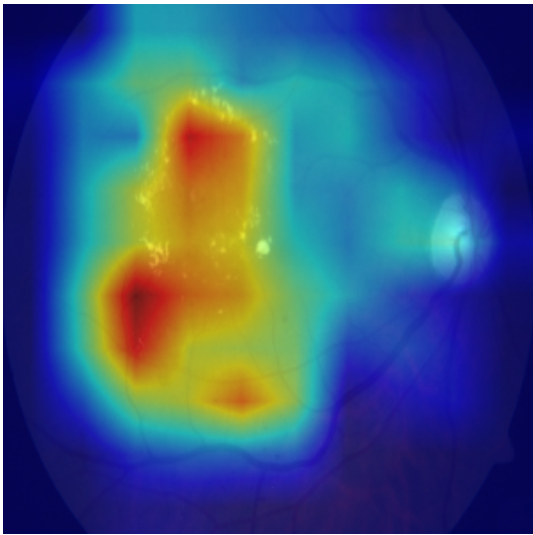

Grad-CAM: Red areas show where AI focused

Disclaimer: This report is generated by an AI screening tool and is intended for clinical decision support only. It does not replace the judgment of a qualified ophthalmologist. All findings should be confirmed by a licensed medical professional before clinical action is taken. AutoDR v1.0 | QWK=0.8832 | Sensitivity=91.03% | AUC=0.9825