

# Medical Image Analysis Report

Date: 2025-05-03 19:29:17

User: nis

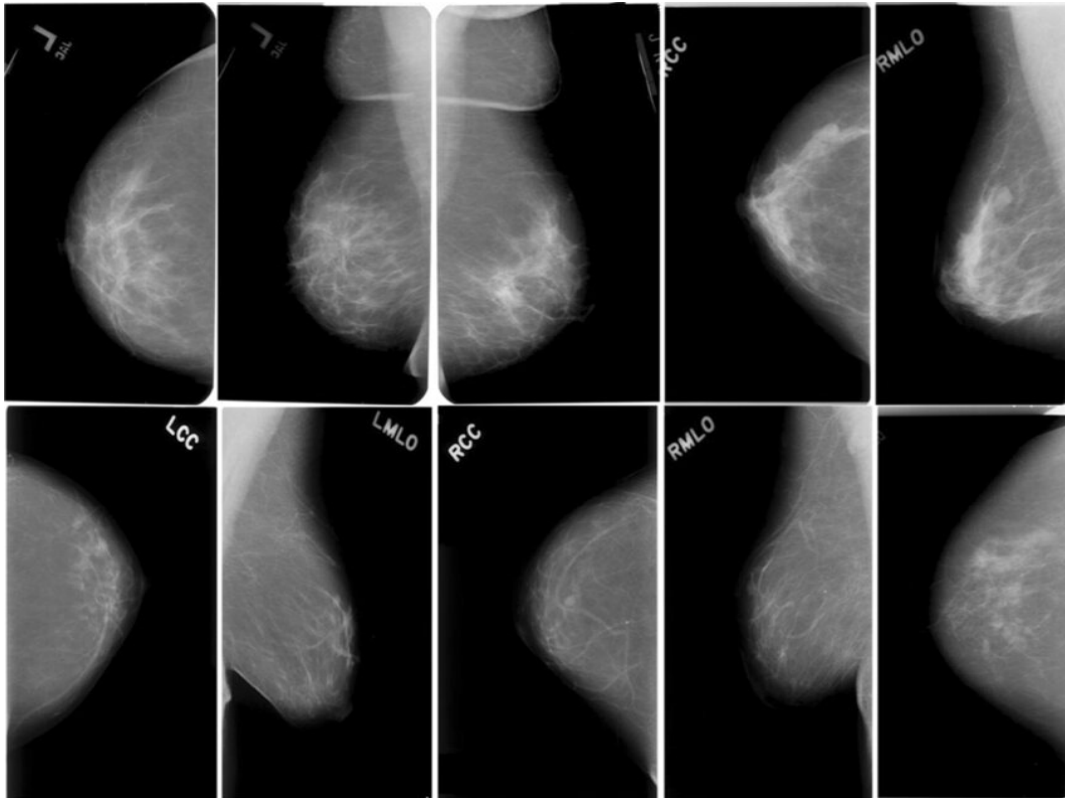

## Image Classification

Type: Mammogram (Breast X-ray)

## Analysis Results

Findings: Multiple mammogram views showing breast tissue with varying density patterns. No obvious masses or calcifications detected.

Recommendation: Regular follow-up recommended as per screening guidelines.

Confidence Score: 0.92

**DISCLAIMER:** This is a simulated report for demonstration purposes only. Not for clinical use.