



Kⁿ case of (L) occipital AVM.

she had sudden onset headache &
visual obscuration - June 2017.

2 sittings of embolization { June 2017
Oct 2017 }.

Now grossly asympt.

Occasional c/o visual obscuration.

CT/S - NAD.

MRI Brain & Angio (Nov 18')

Shows residual (L) occipital region AVM.

The arterial supply is from (L) PCA
and drainage is in SSS & deep venous
system - vein of Galen & (L) Trans-sinus.
No hydroceph.

Adv. Gamma knife R.S.

Ophthal check-up

VA

Perimetry.

DR. KETAN DESAI
MS., M.Ch. (Neurosurgery)
CONSULTANT NEUROSURGEON
P. D. HINDUJA NATIONAL HOSPITAL
MEDICAL RESEARCH CENTRE
Reg. No. 070763

Pain Score

0	1	2	3	4	5	6	7	8	9	10
No Pain										Maximum Pain

C/O Blm Vn

AR

H/o NODM, NCHT

Sickle cell mx Stopped.

Vn 6/6
Egless 6/6

A CCT 0.0 6/6 25
-0.50x165 6/6 25

R.O.O

L +0.25-0.50x165

WCTT 15
14

CCTT 502
521

Liab.

R -0.50-0.25x25

L -0.50-0.50x175

Ant. seg }
(F) } BE Normal

No need for glasses
JK

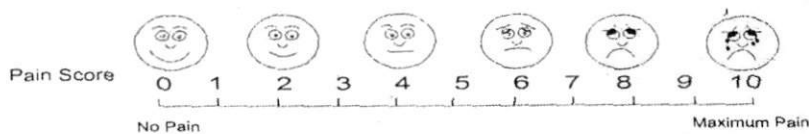

Kⁿ case of (L) occipital AVM.

she had sudden onset headache &
visual obscuration - June 2017¹.

2 sittings of embolization - June 2017
Oct 2017 }.

Now grossly asympt.

Occasional c/o visual obscuration.

ctxs - normal.

MRI Brain & Angio (Nov 18¹)

shows residual (L) occipital region AVM.

The arterial supply is from (L) PCA
and drainage is in SSS & deep venous
system - Vein of Galen & (L) Trans-sinus.
No hydroceph.

Adv. Gamma Knife R.S.

Ophthalmic check-ups

VA

Perimetry.

DR. KETANI. DESAI
MS., M.Ch., (Neurosurgery)
CONSULTANT NEUROSURGEON
HINDUJA NATIONAL HOSPITAL
& MEDICAL RESEARCH CENTRE
Reg. No. 070763