

Brain Tumor MRI Diagnostic & Explainability Report

Patient Information

Patient Name	John Doe	Patient ID	PT-12345
Age	N/A	Gender	N/A
Ref. Doctor	Research AI System	Scan Date	August 12, 2026

Diagnosis Summary & Calibration

Meningioma	Raw Conf.	99.0%
	Calibrated Conf.	98.2%
	Severity	Medium

Meningiomas arise from the meningeal membranes surrounding the brain.

Tumor Characteristics

• Arises from dural/meningeal membranes
• Predominantly extra-axial growth
• Usually benign (~90% of cases)

Recommended Medical Management

Observation, surgical removal, stereotactic radiosurgery
--

Model Attention Region & Explainability (Multi-XAI)



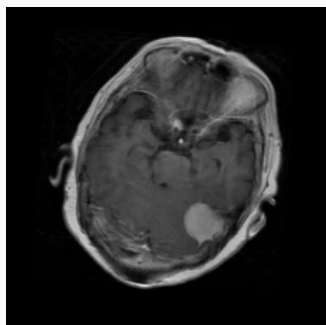

Original MRI



Grad-CAM



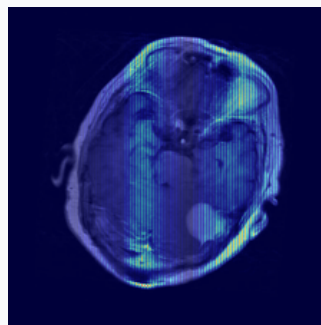

Integrated Gradients

Note: Grad-CAM and Integrated Gradients highlight feature regions that contributed to the model prediction.

Classification Confidence Scores (Calibrated)

Meningioma		98.2%
Glioma		1.3%
Pituitary		0.4%
No Tumor		0.1%

■ ■ **DISCLAIMER:** *This system is intended for research and educational purposes only. It does NOT provide a medical diagnosis and should NOT replace evaluation by a qualified medical professional.*

Generated by NeuroScan AI • August 12, 2026 at 17:21:55 • Model: EfficientNetB0_Transfer