Patient ID: BWH-480170



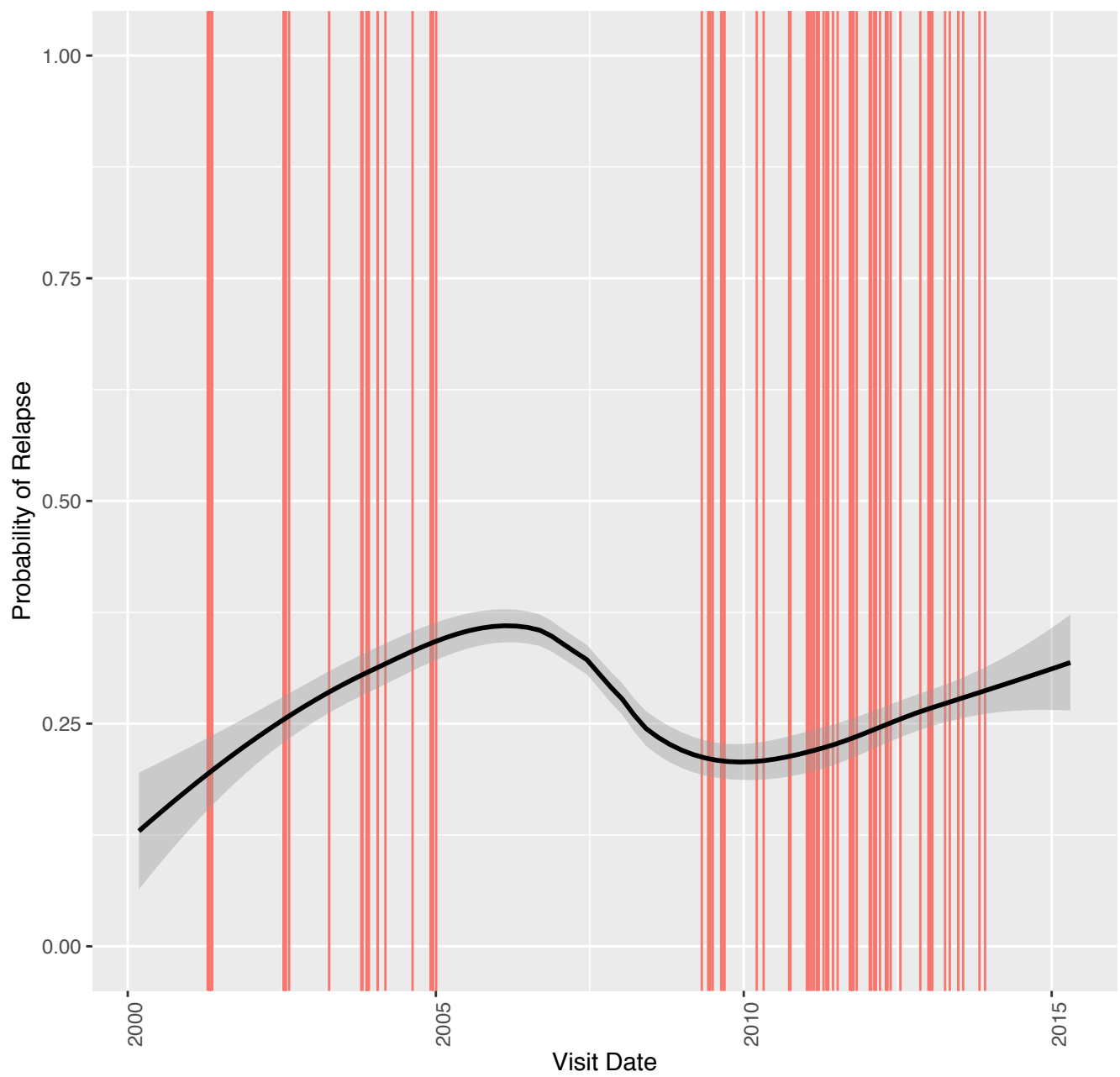

Patient ID: BWH-480314



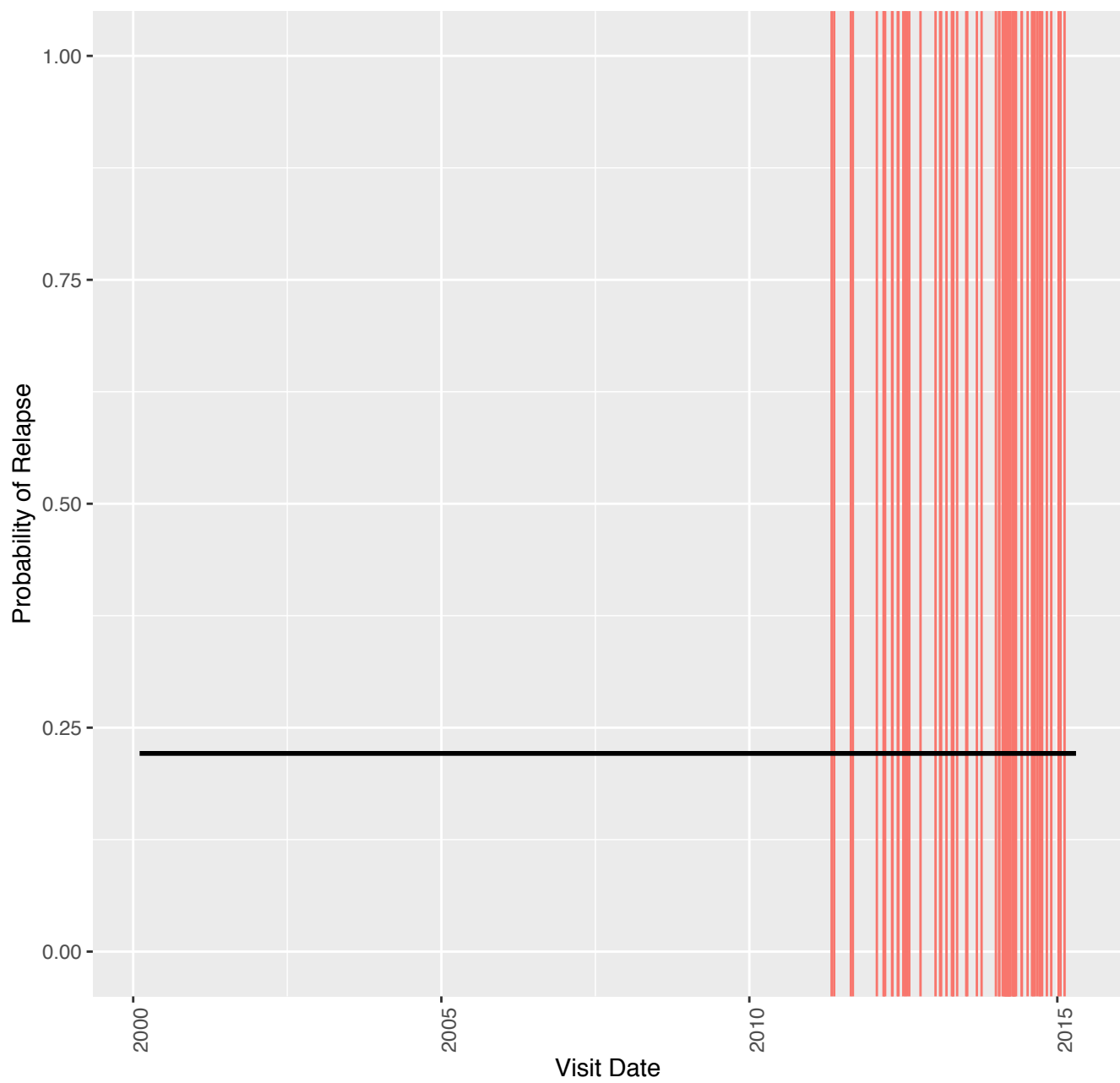

Patient ID: BWH-480822



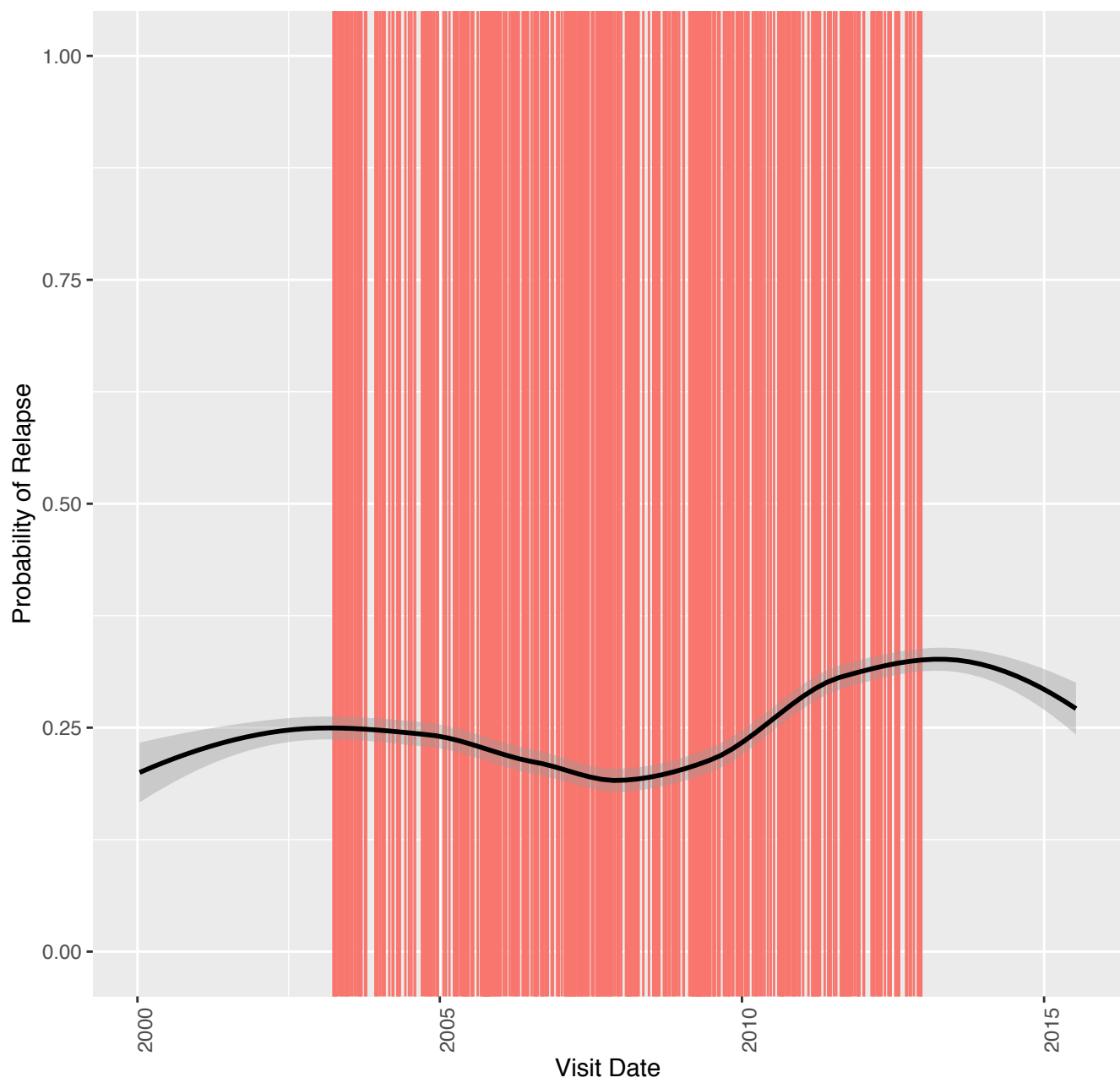

Patient ID: BWH-481357



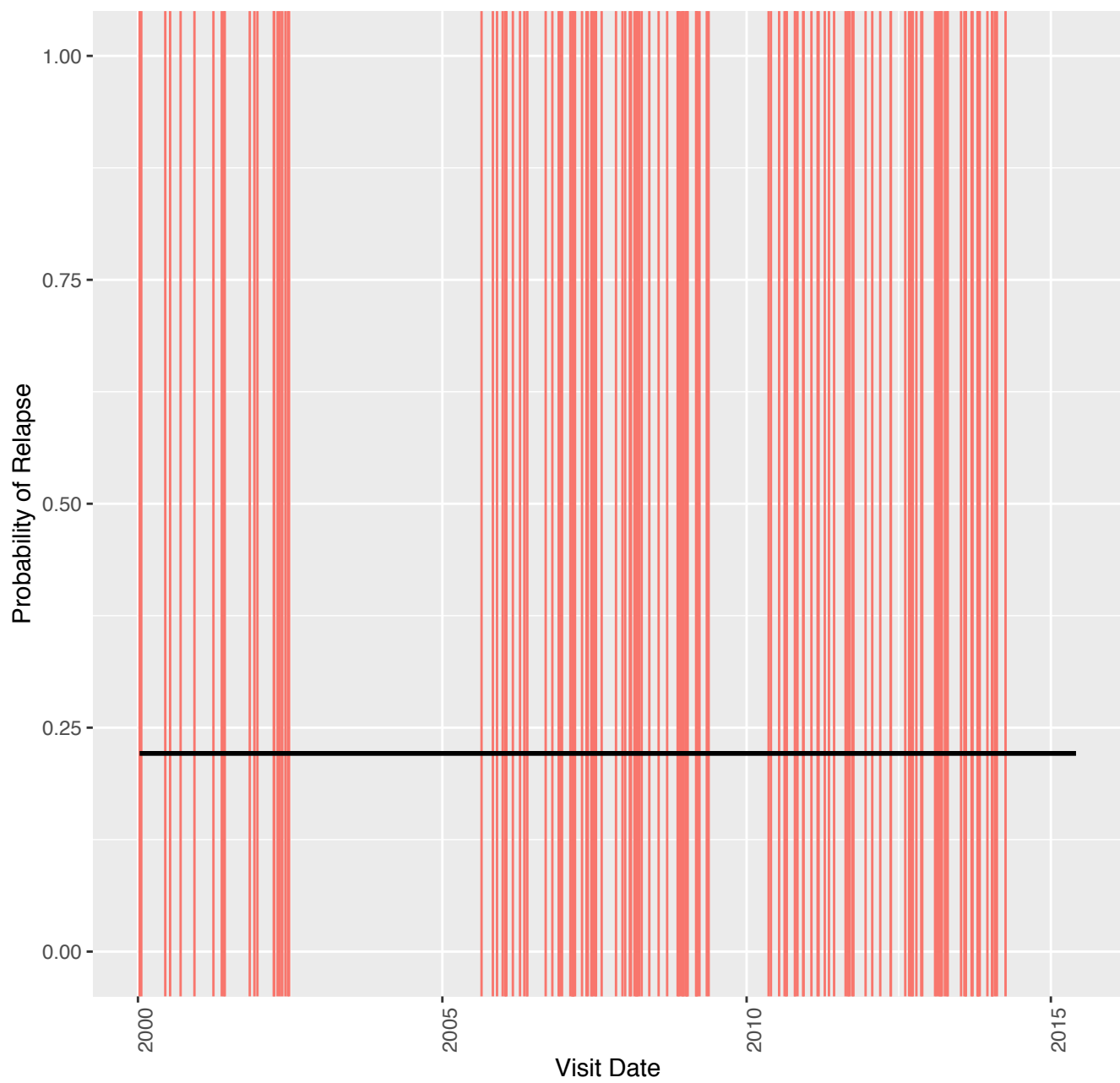

Patient ID: BWH-481626



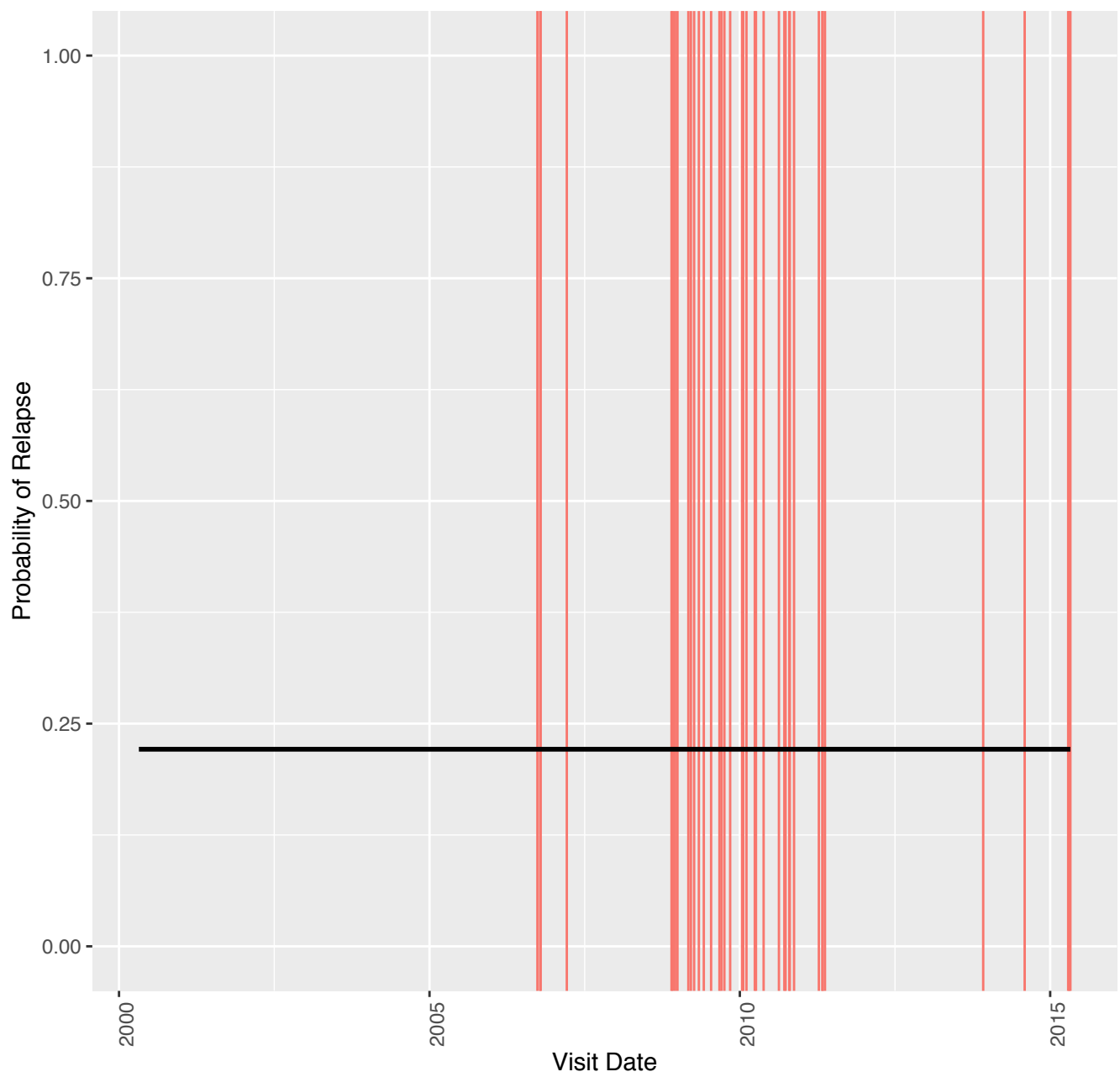

Patient ID: BWH-481668



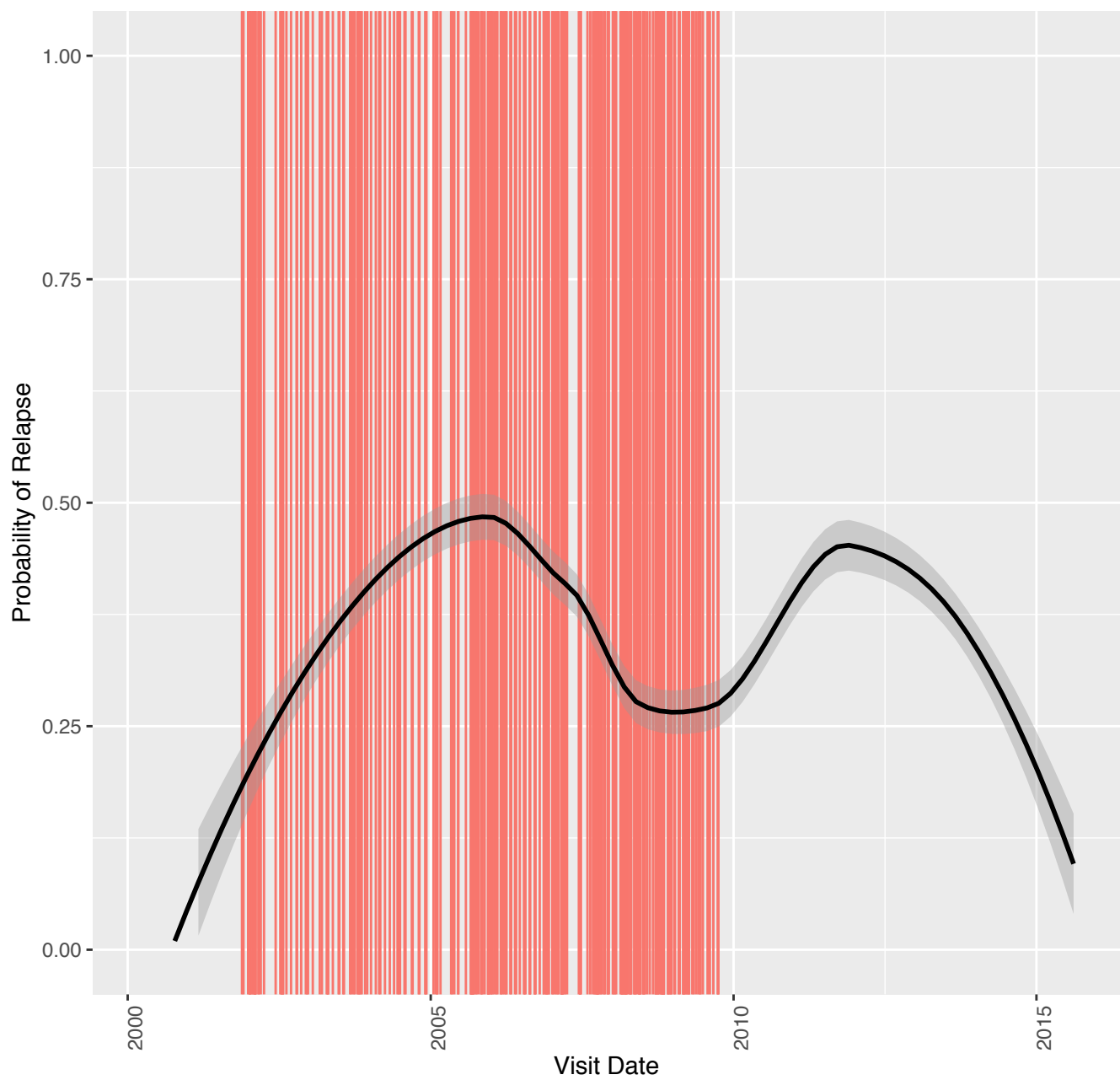

Patient ID: BWH-482683



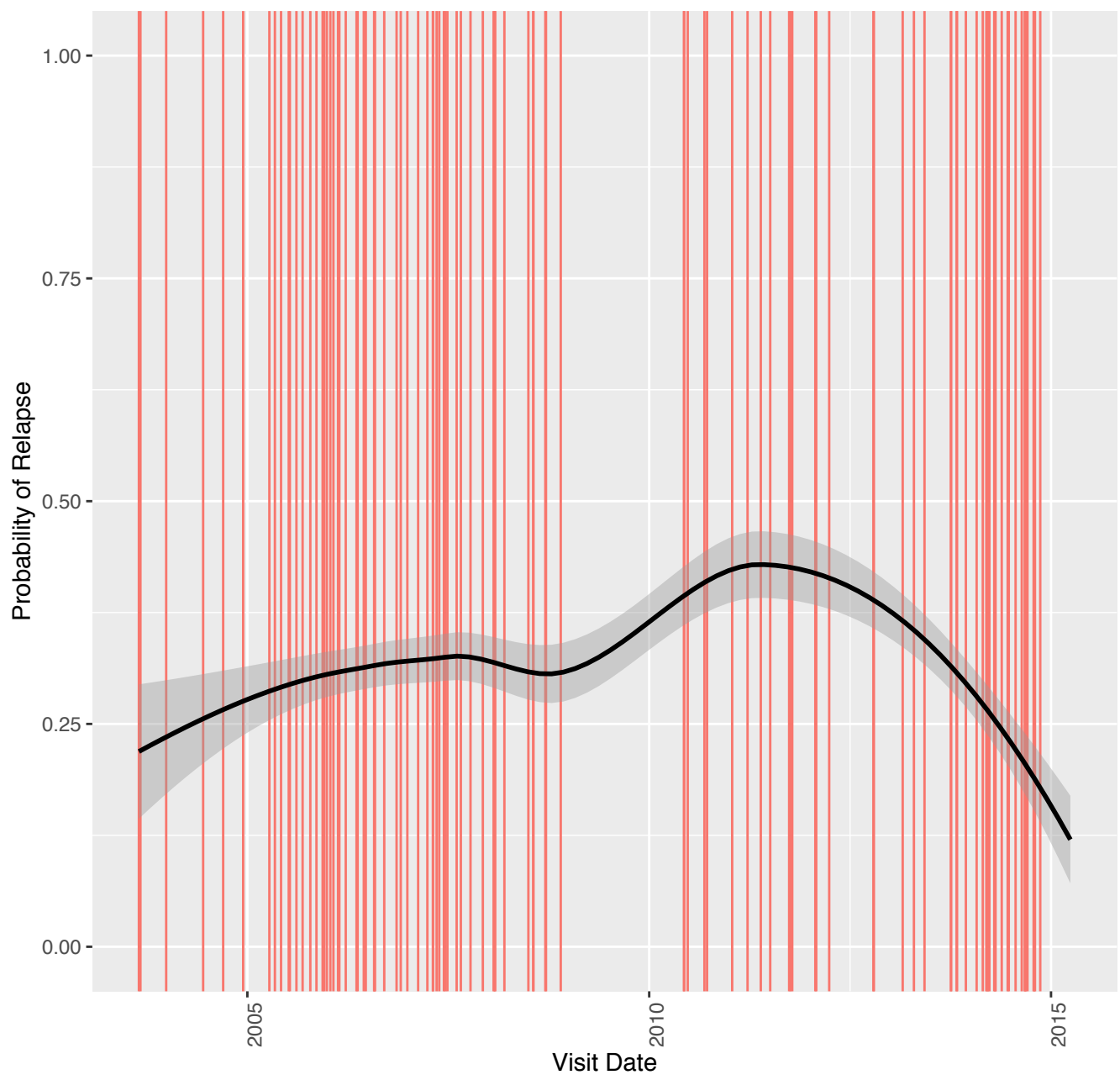

Patient ID: BWH-482769



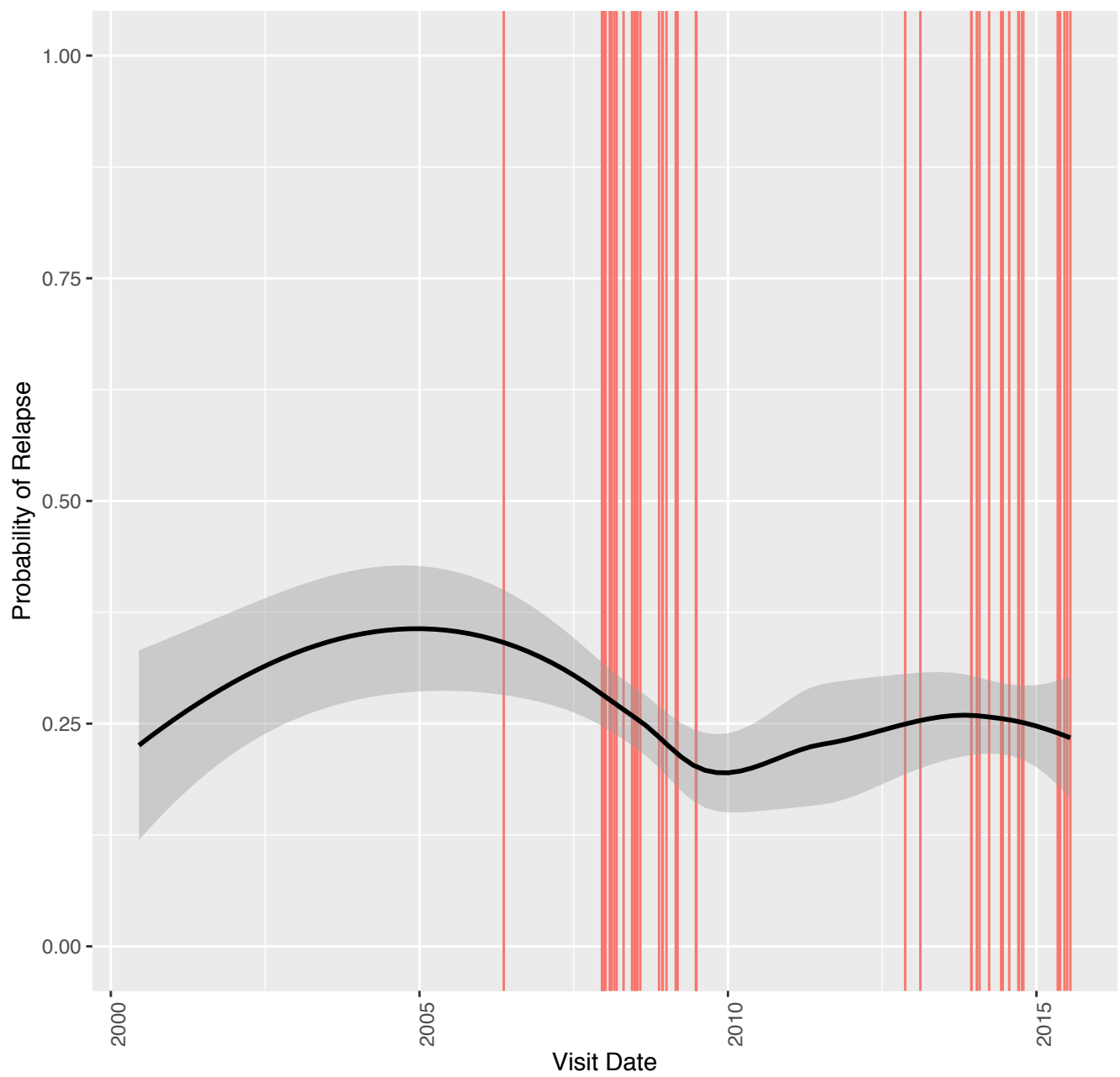

Patient ID: BWH-483176



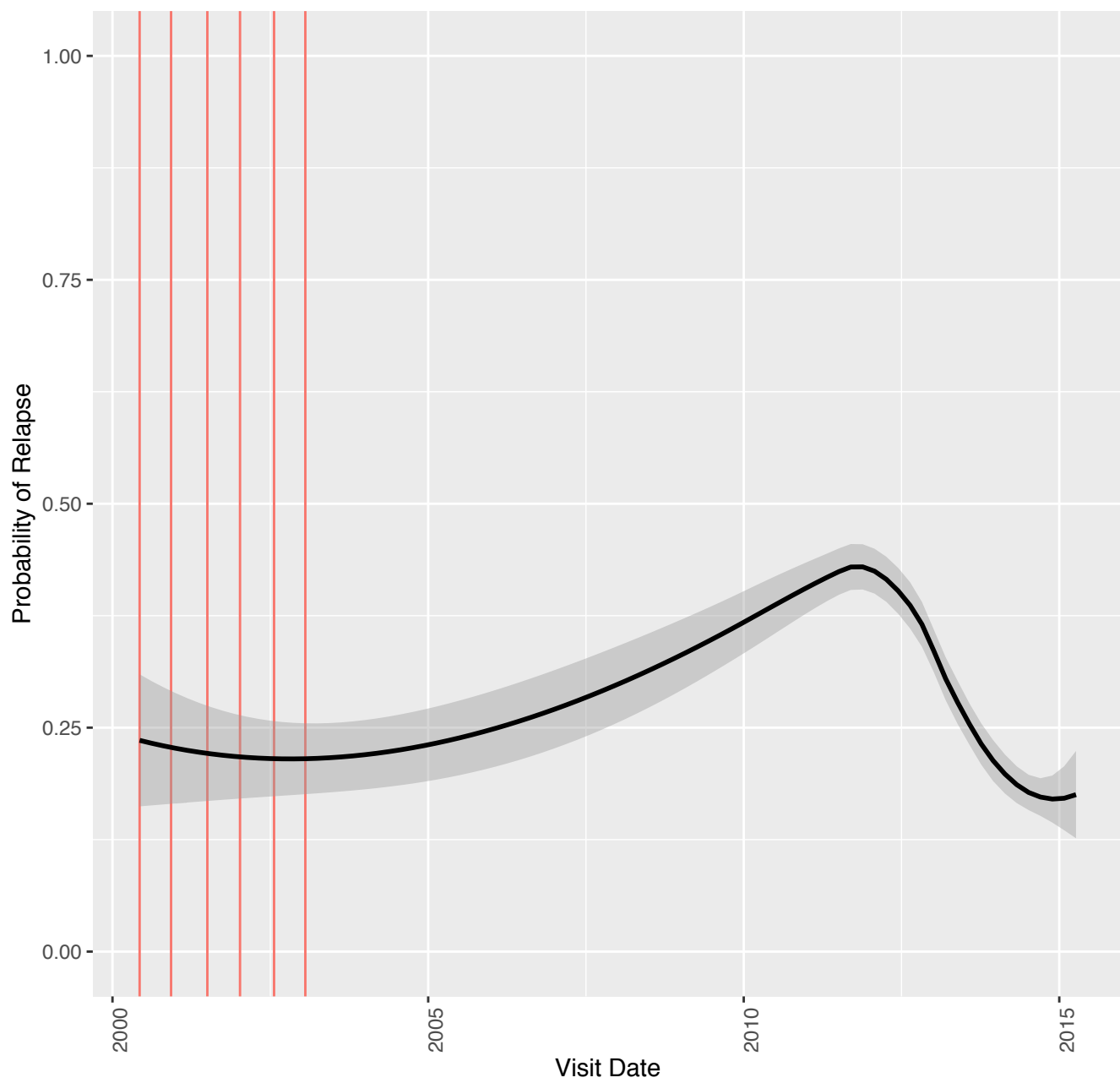

Patient ID: BWH-483242



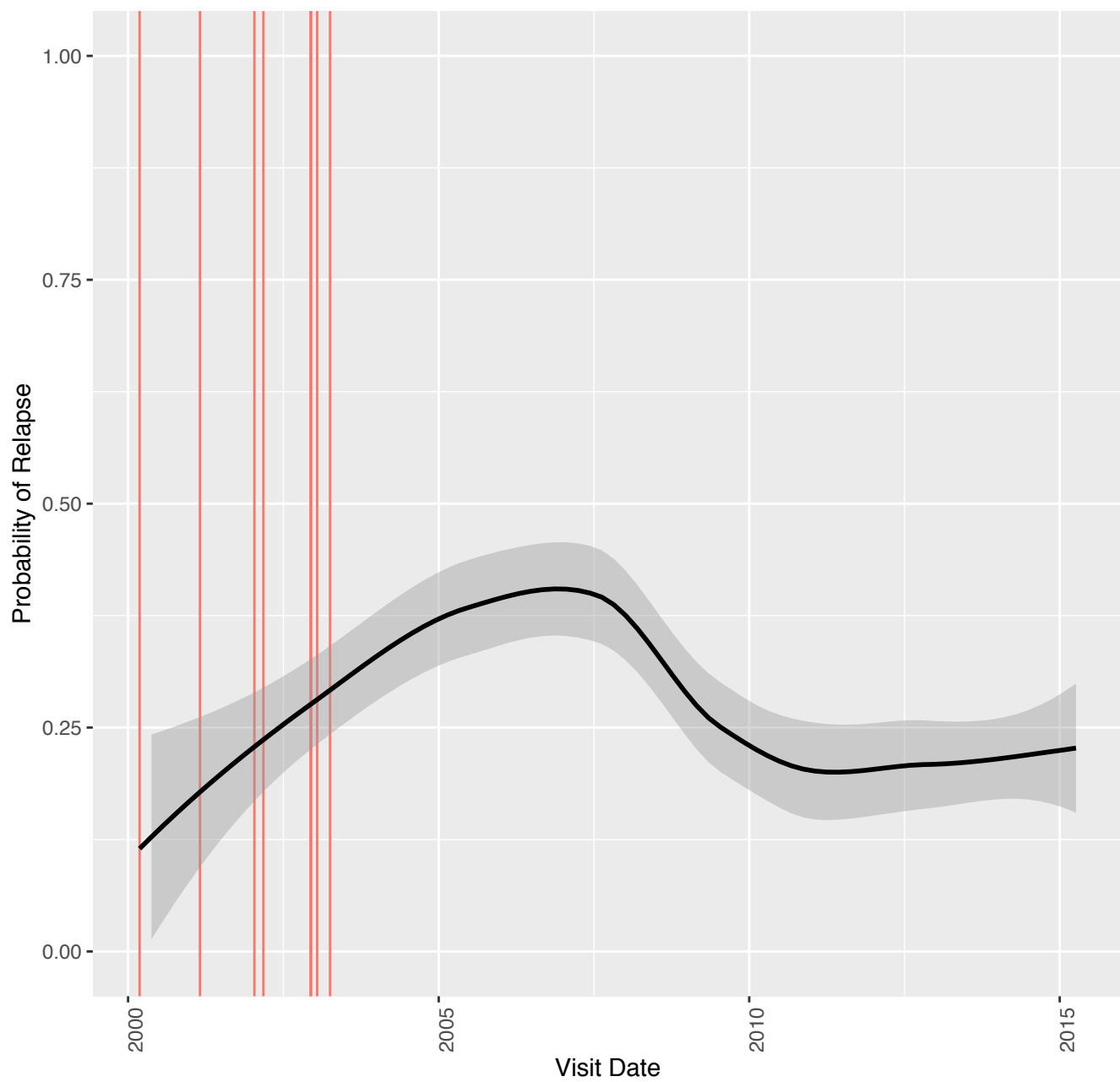

Patient ID: BWH-483417



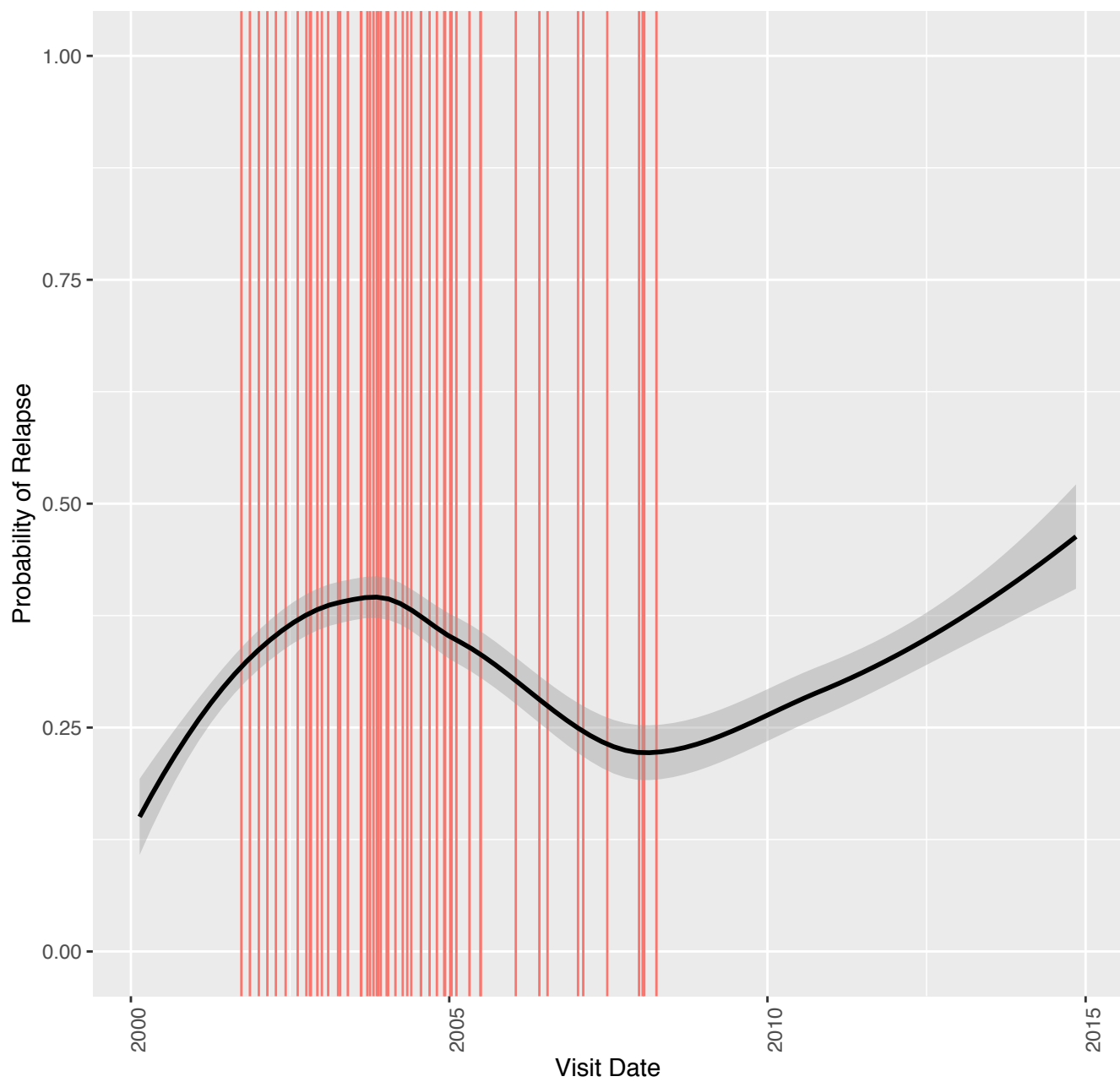

Patient ID: BWH-483869



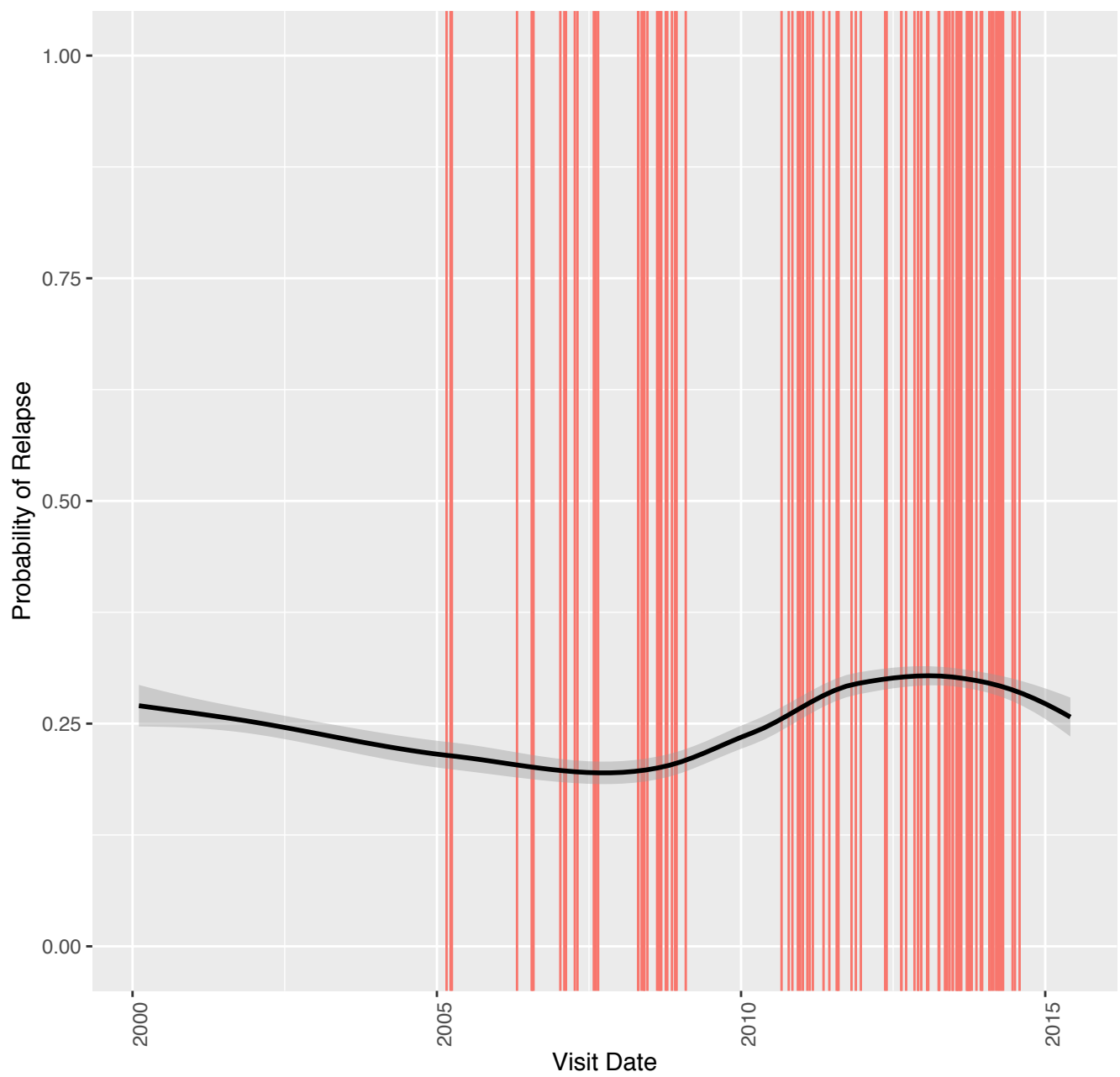

Patient ID: BWH-484089



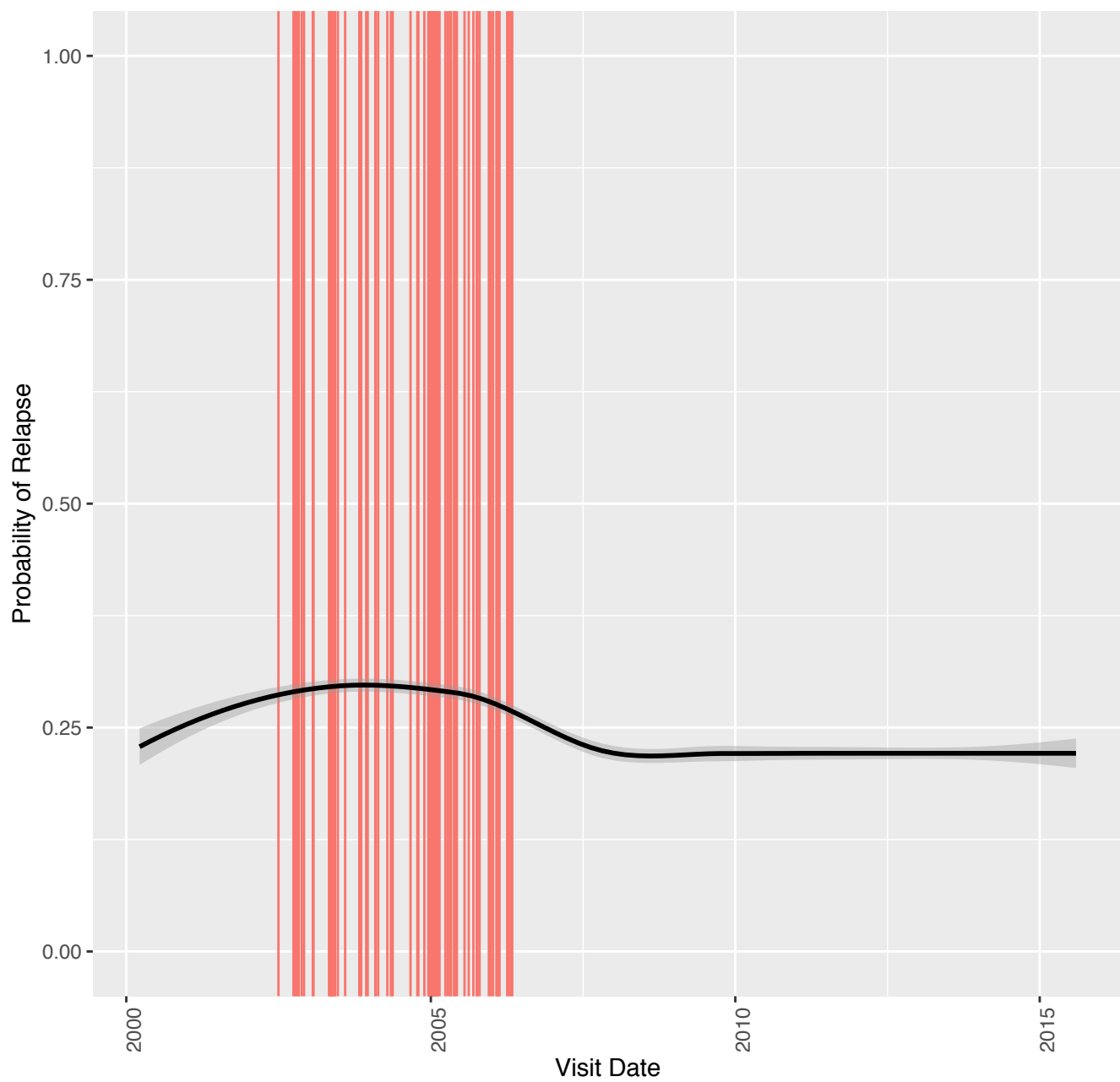

Patient ID: BWH-484185



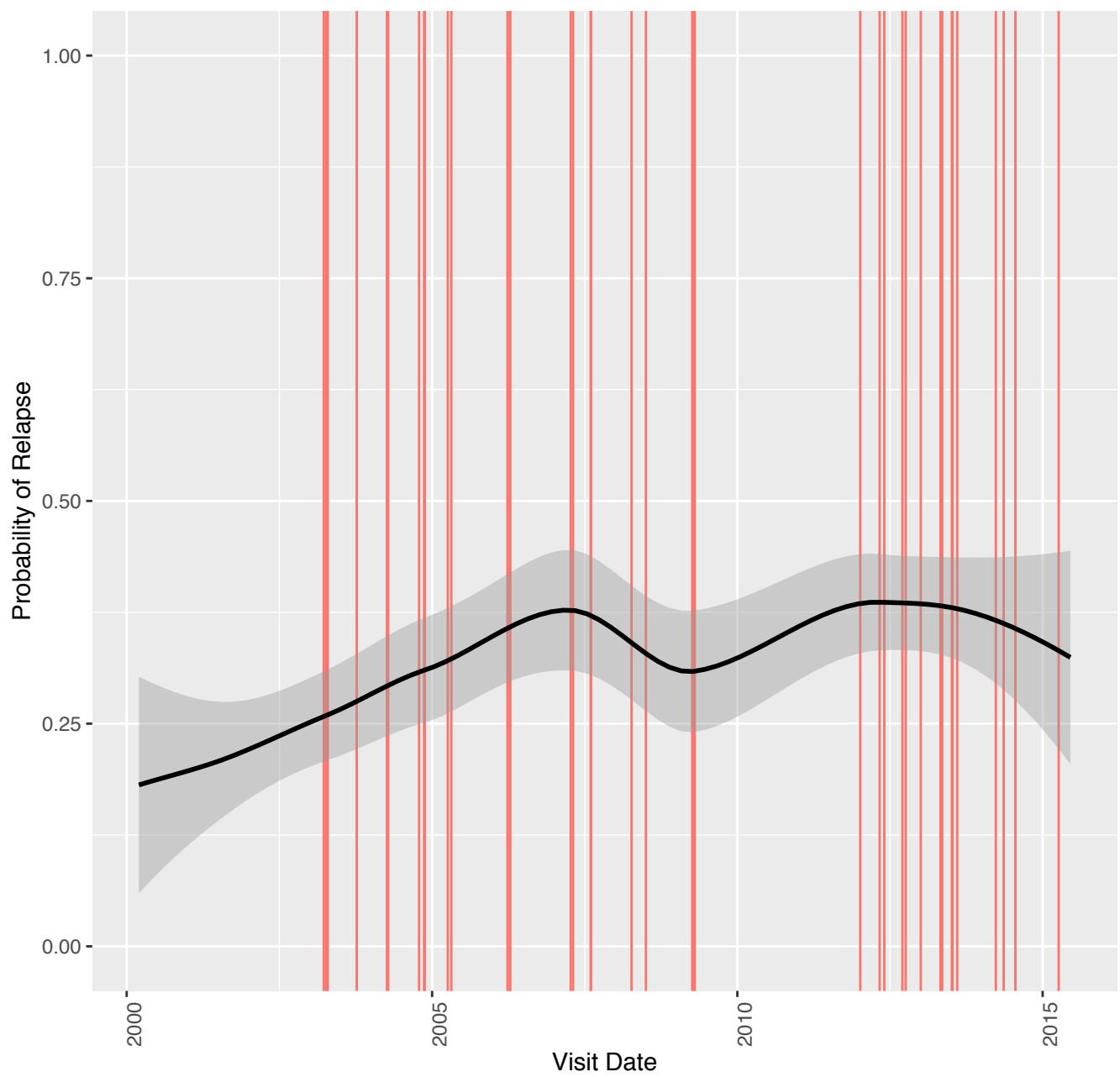

Patient ID: BWH-484892



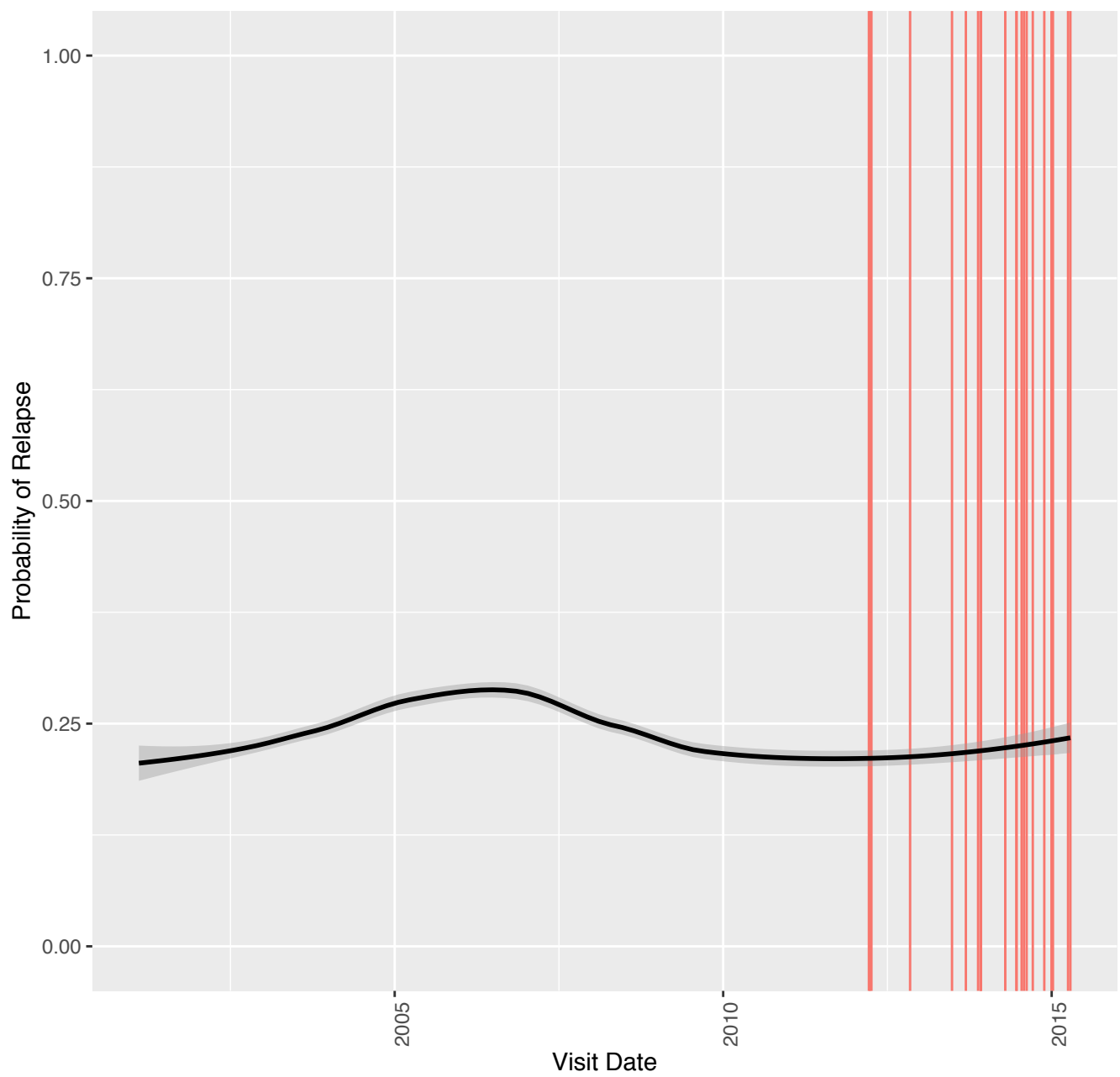

Patient ID: BWH-484977



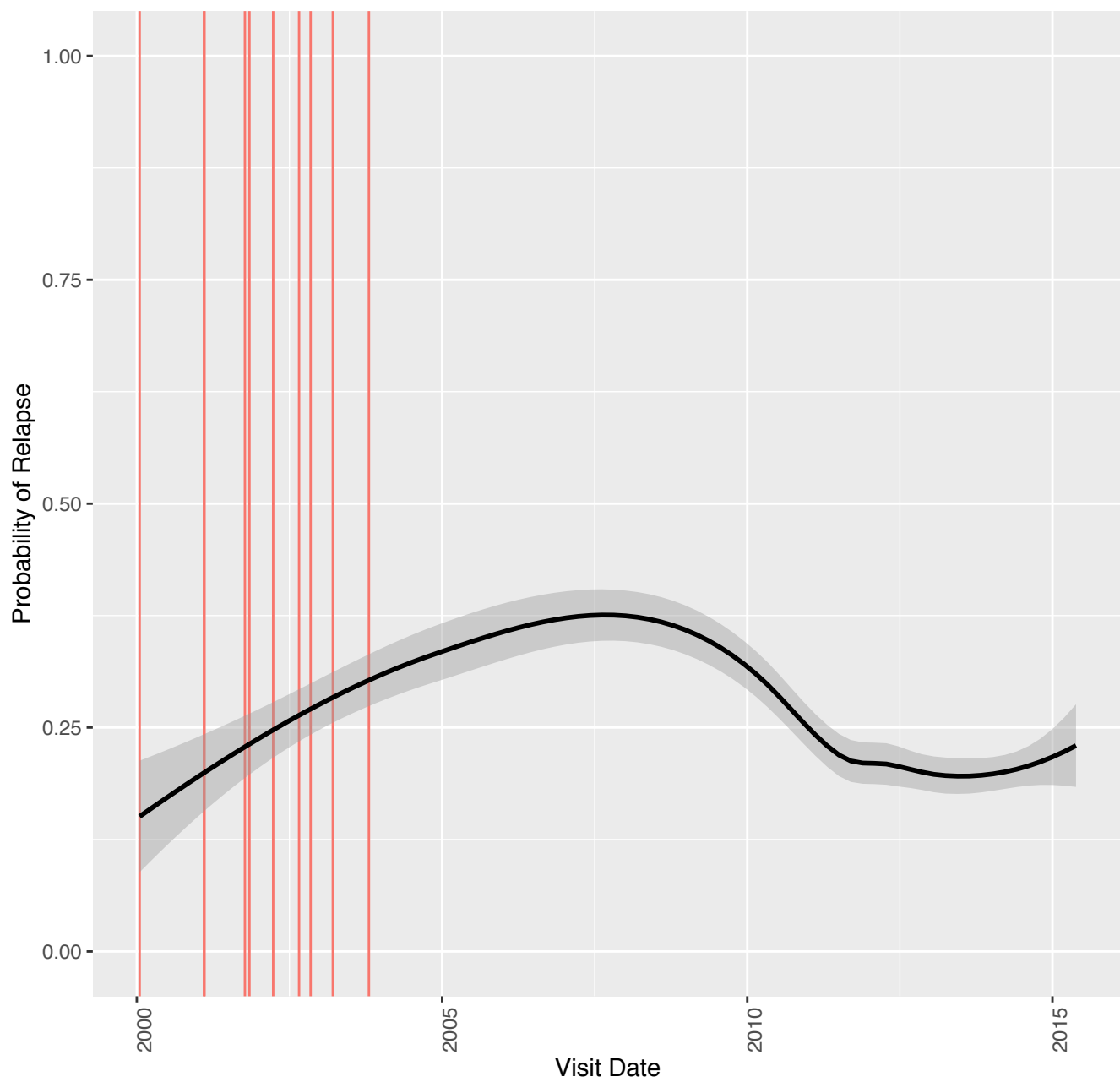

Patient ID: BWH-485231



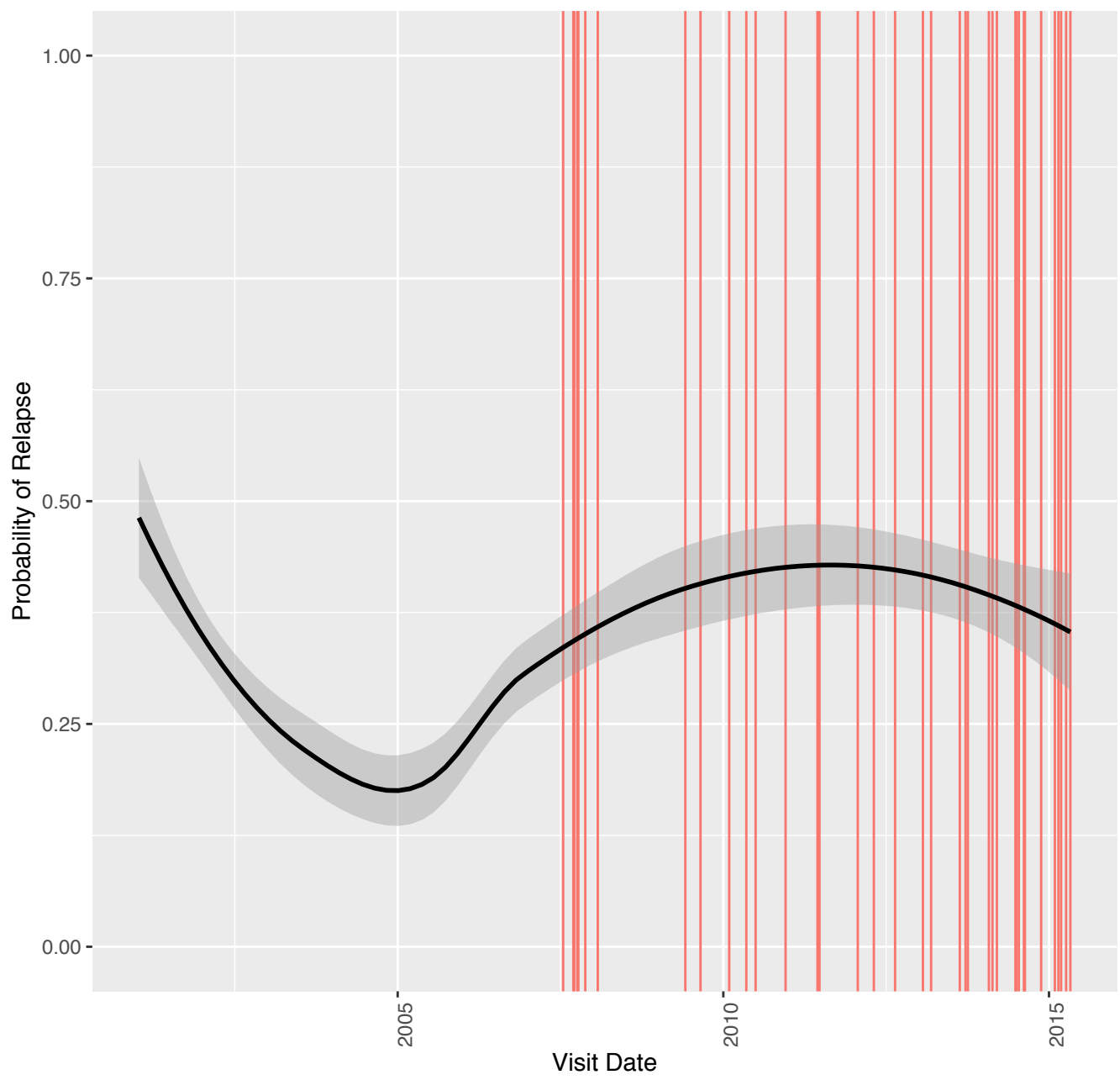

Patient ID: BWH-485513



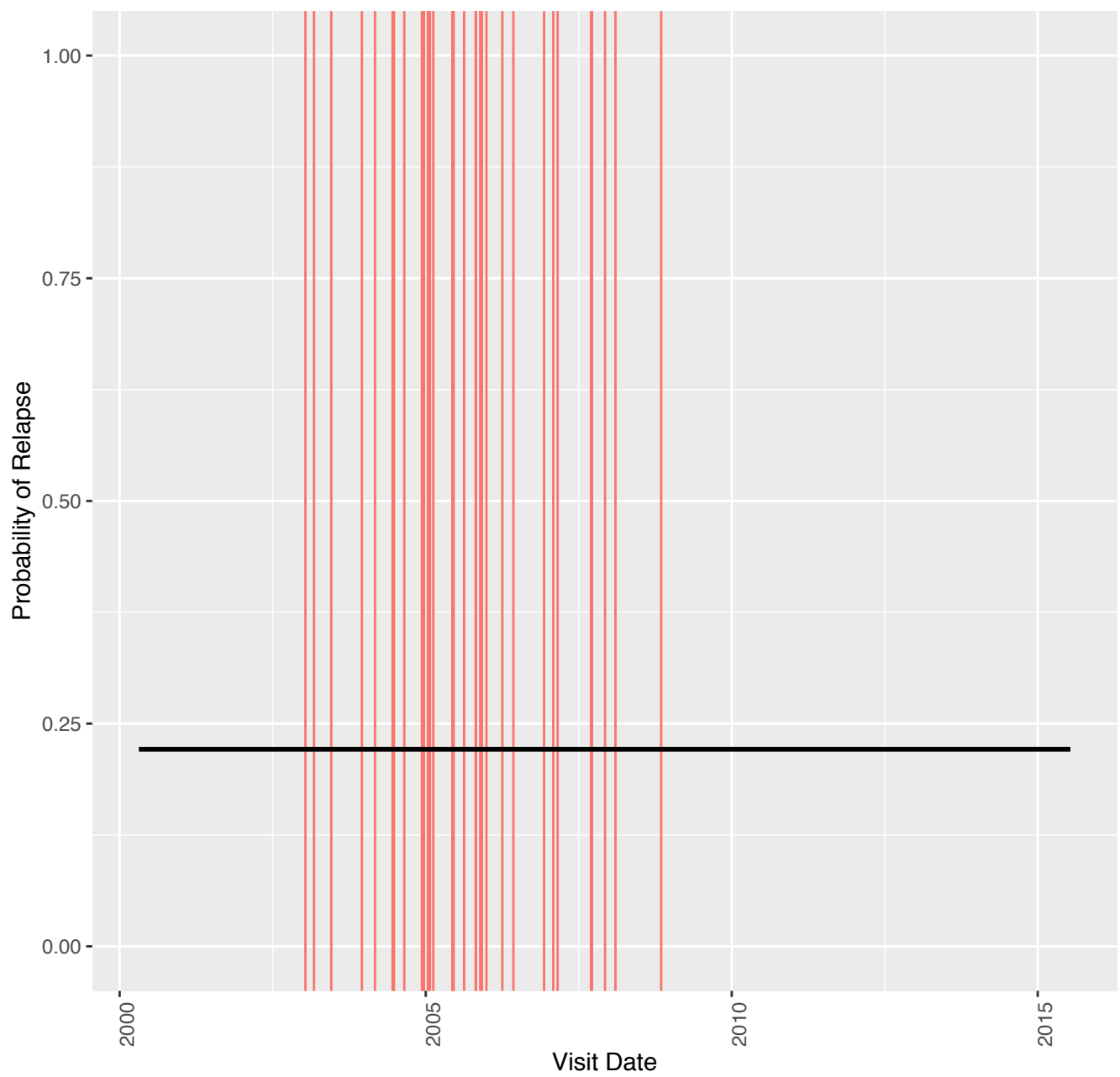

Patient ID: BWH-485563



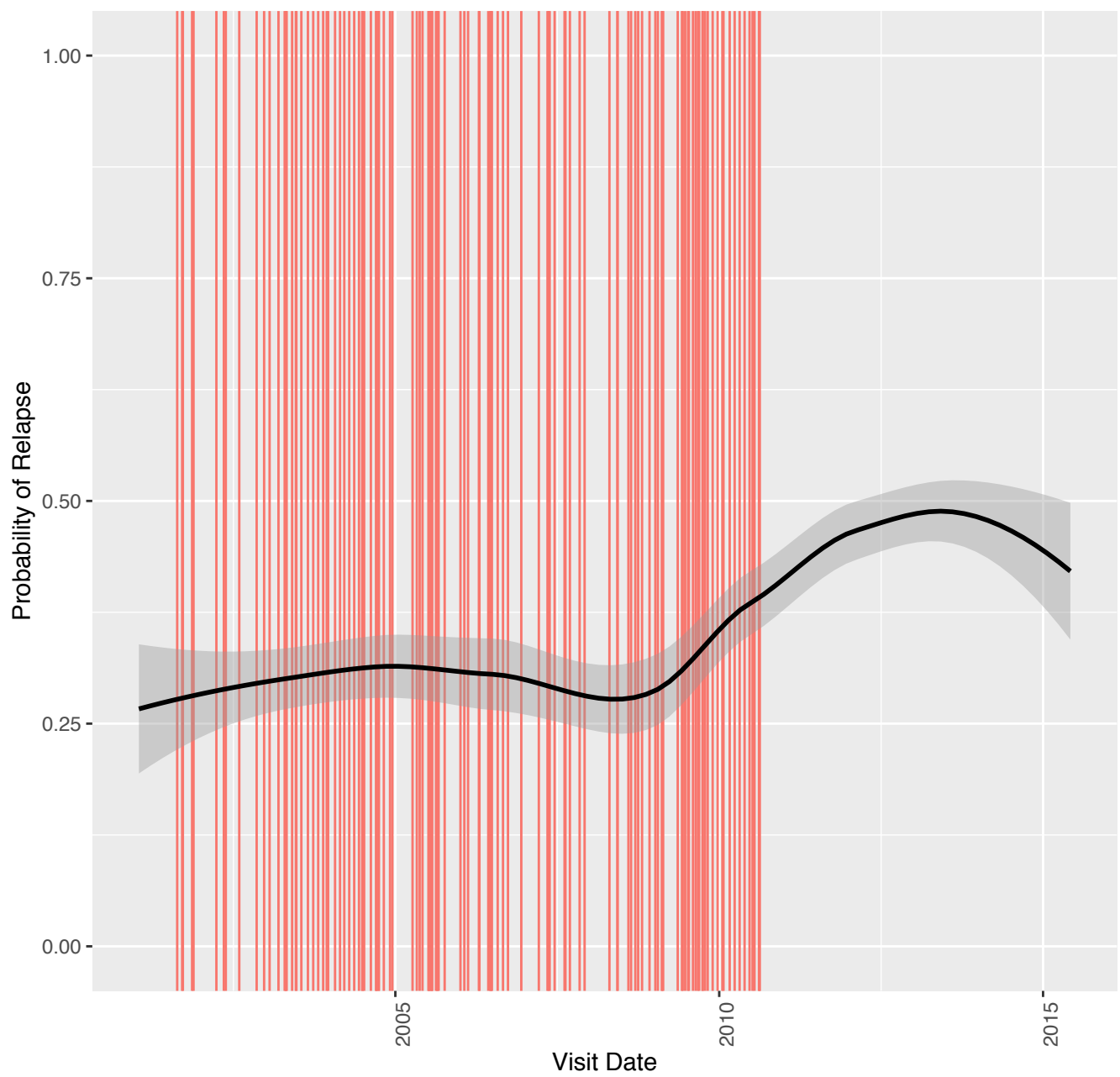

Patient ID: BWH-485571



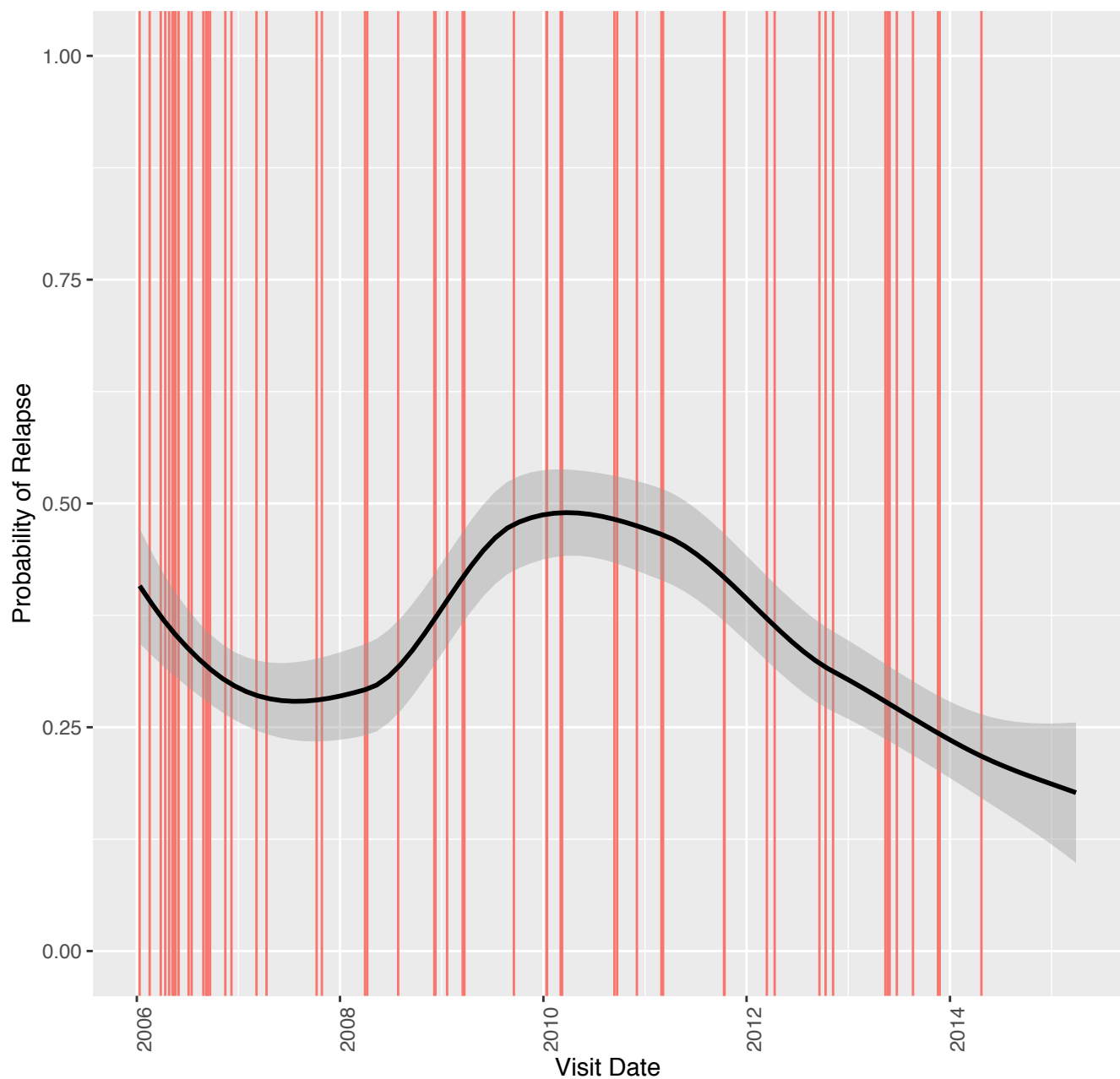

Patient ID: BWH-485636



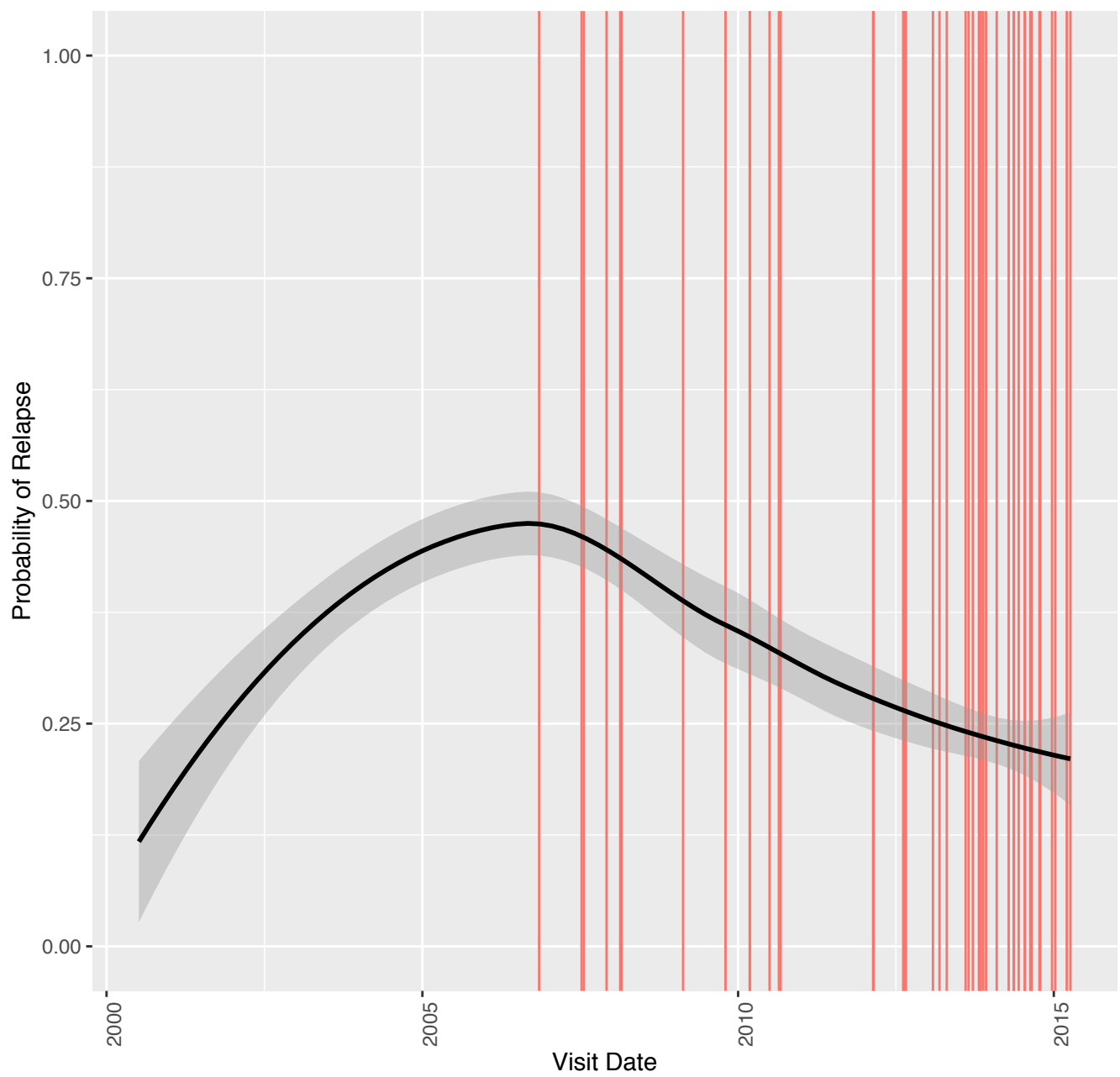

Patient ID: BWH-485698



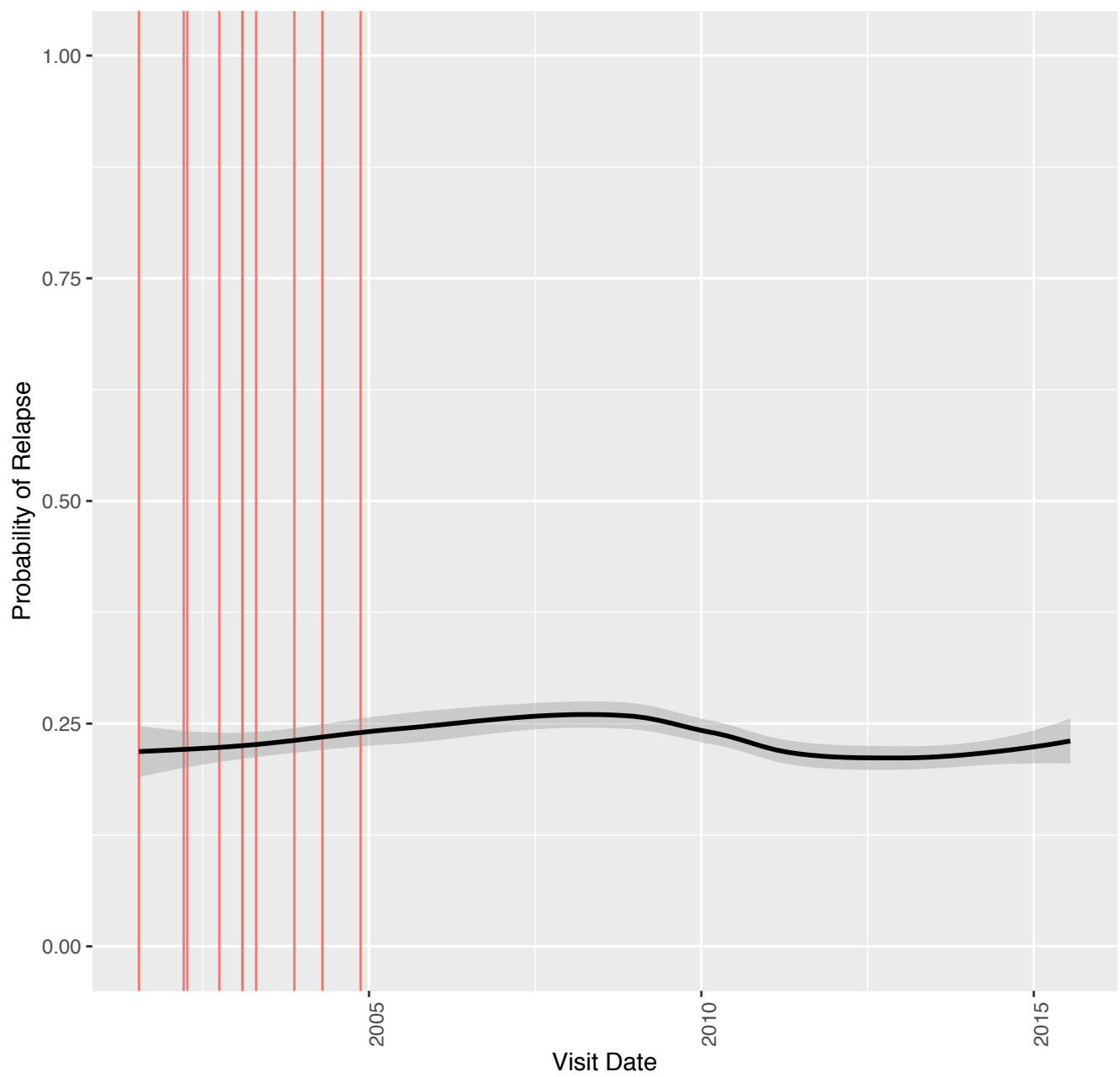

Patient ID: BWH-485719



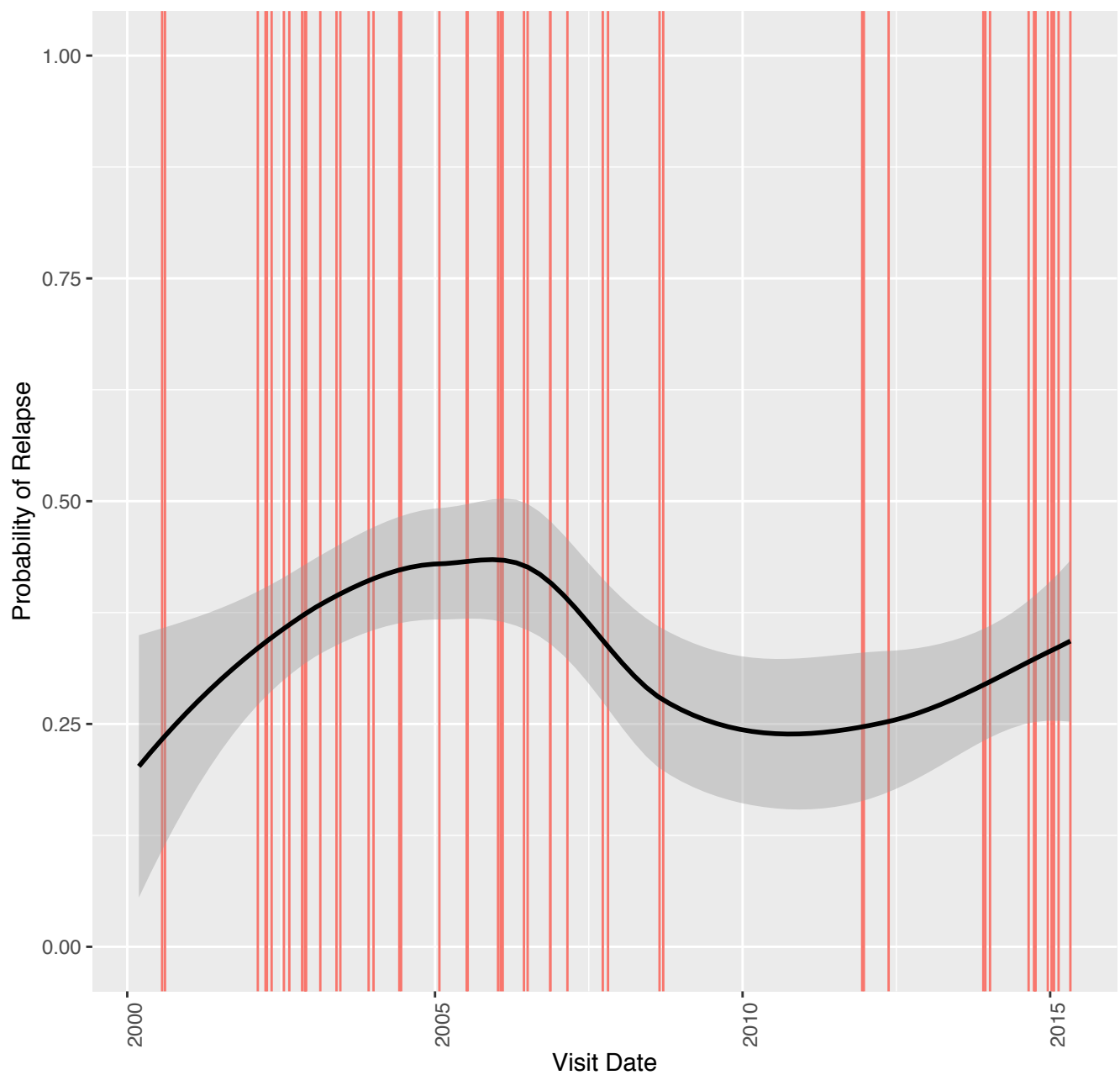

Patient ID: BWH-485840



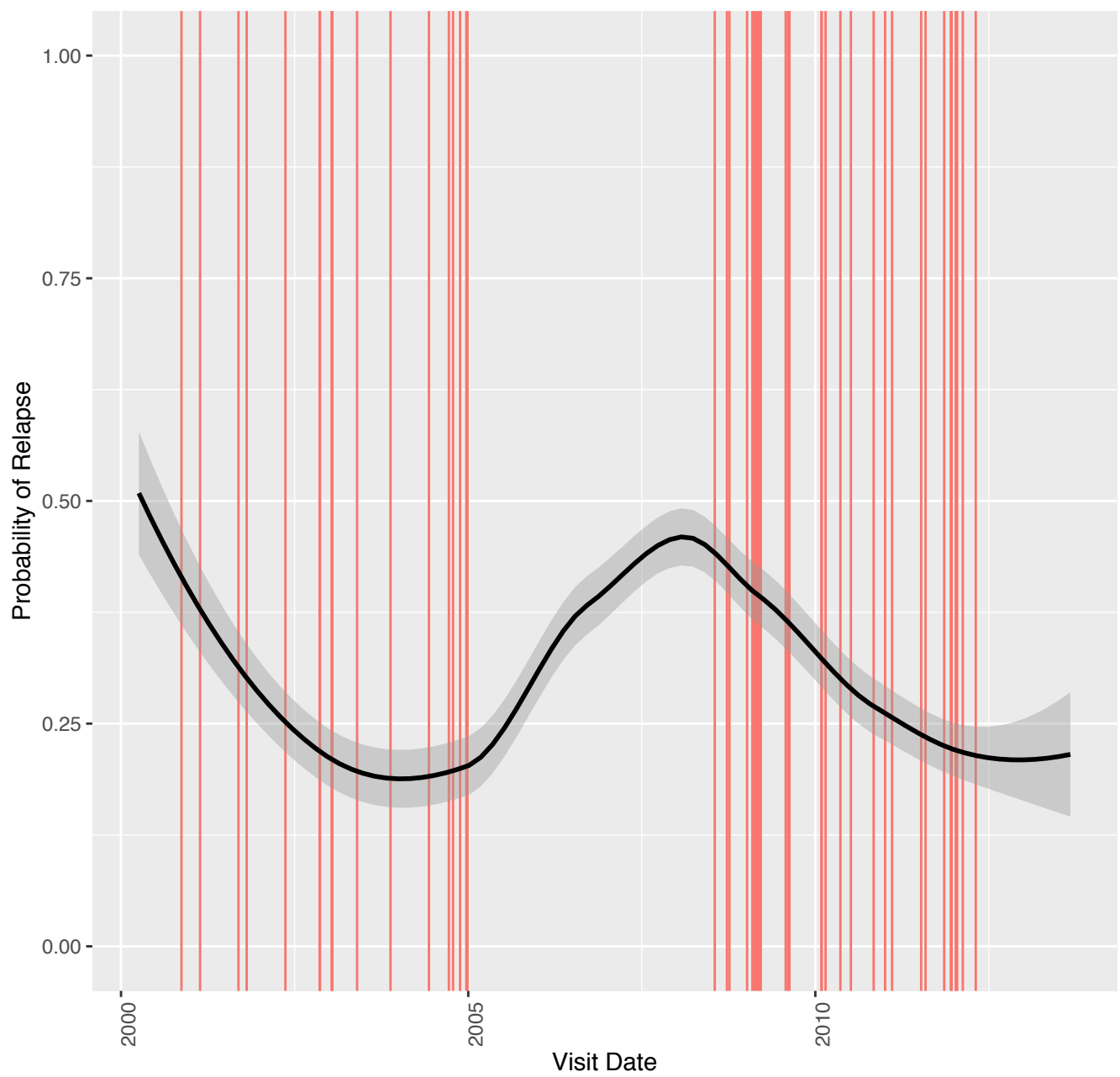

Patient ID: BWH-486316



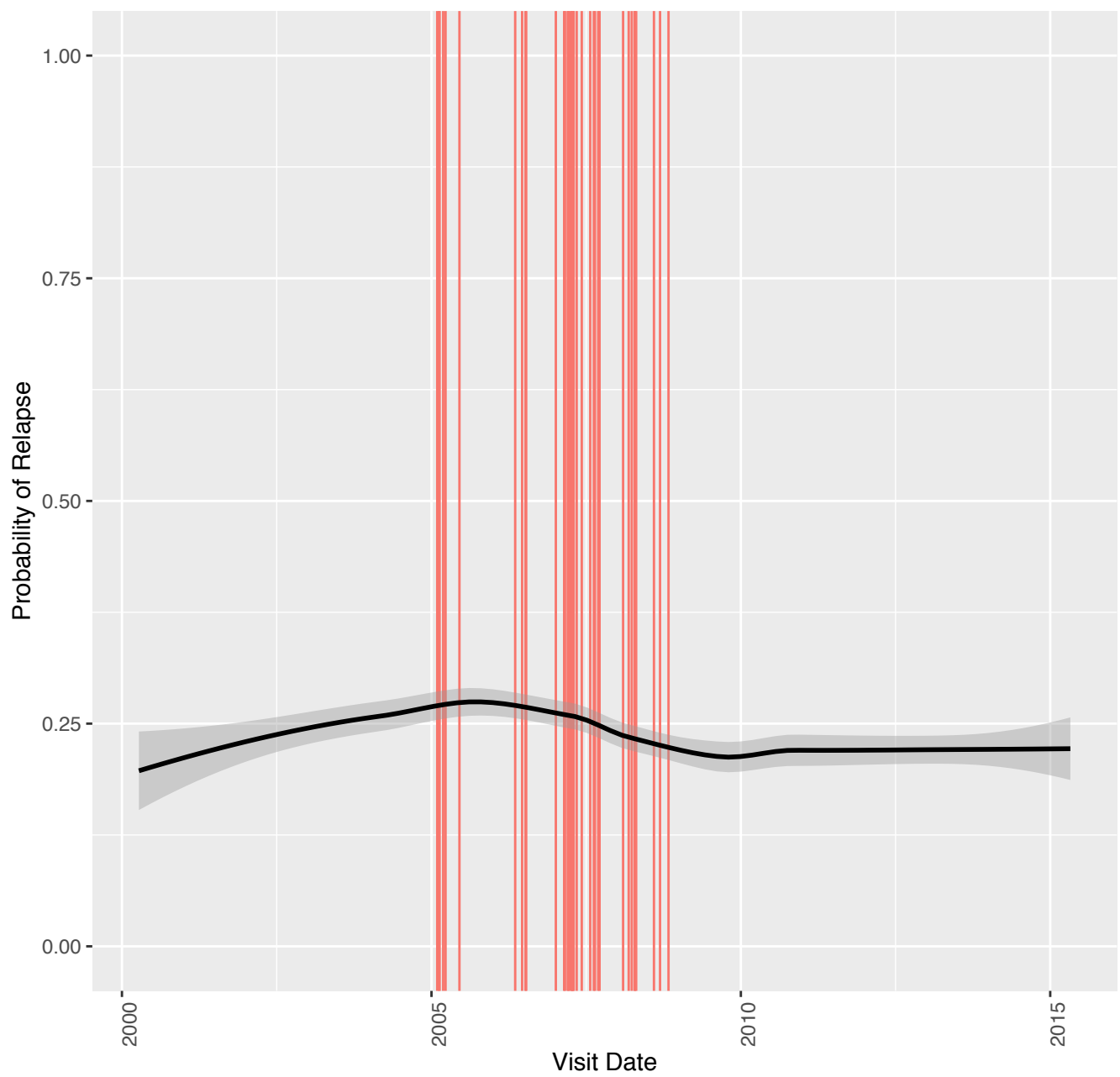

Patient ID: BWH-486341



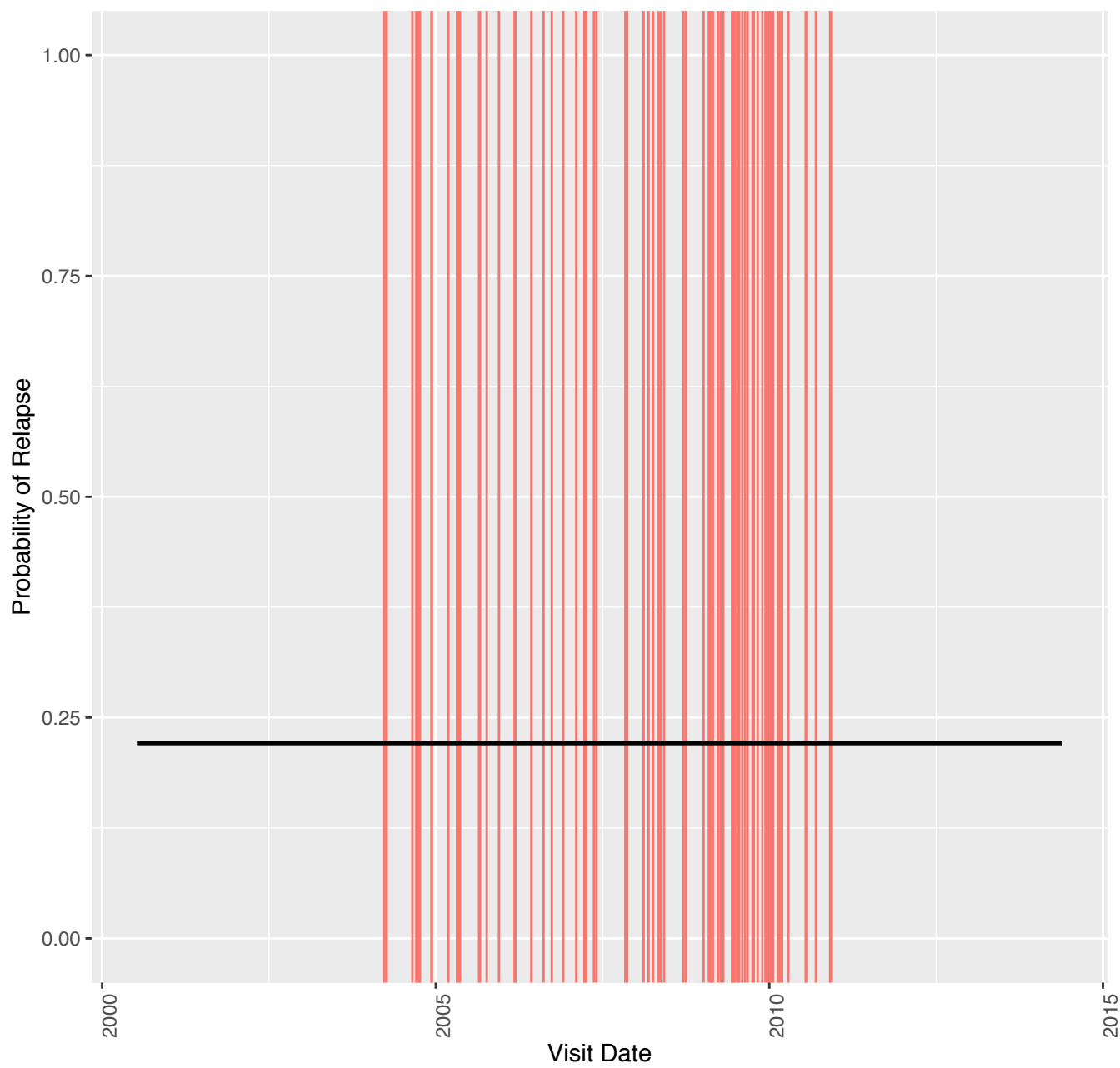

Patient ID: BWH-486438



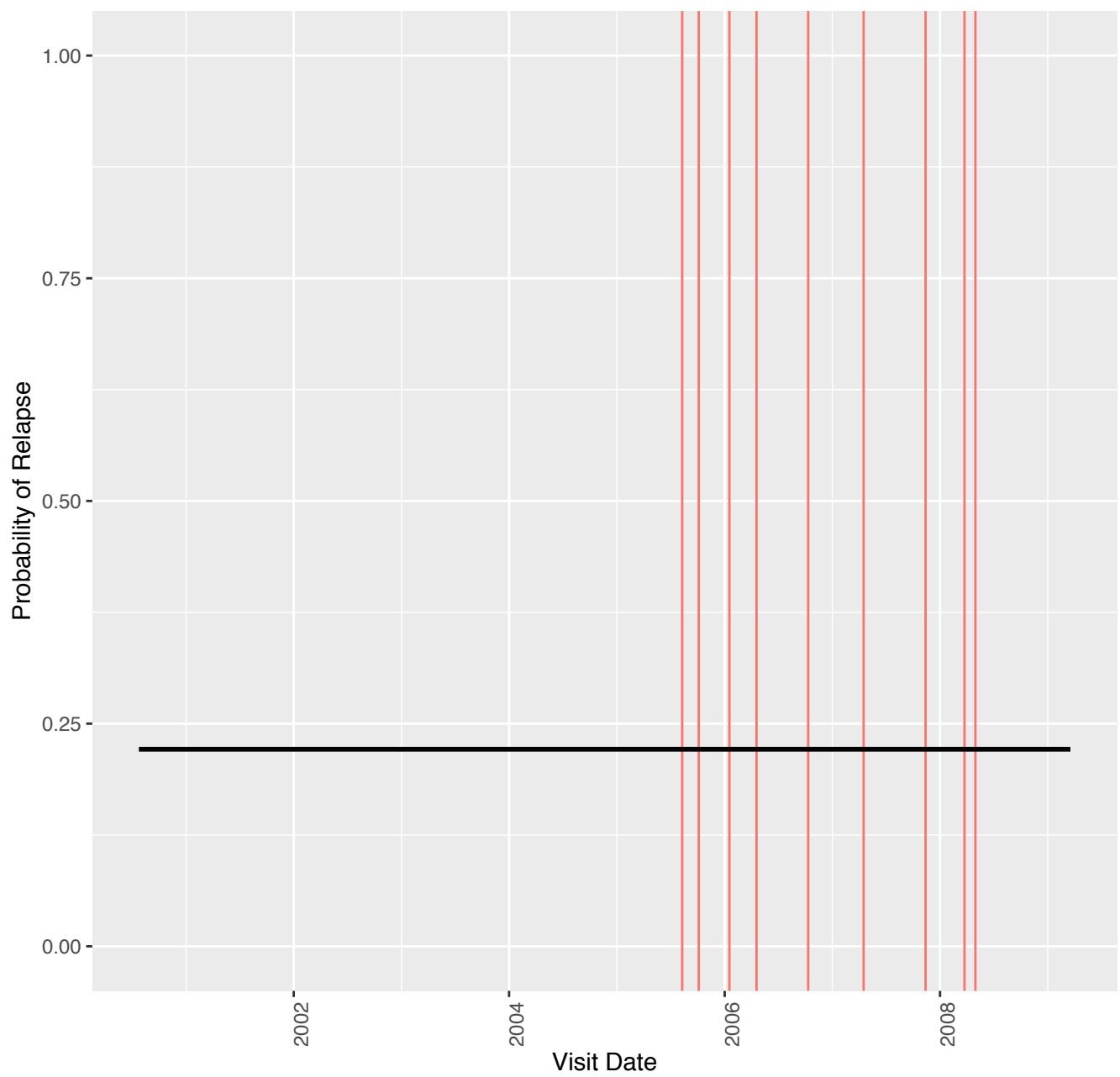

Patient ID: BWH-486580



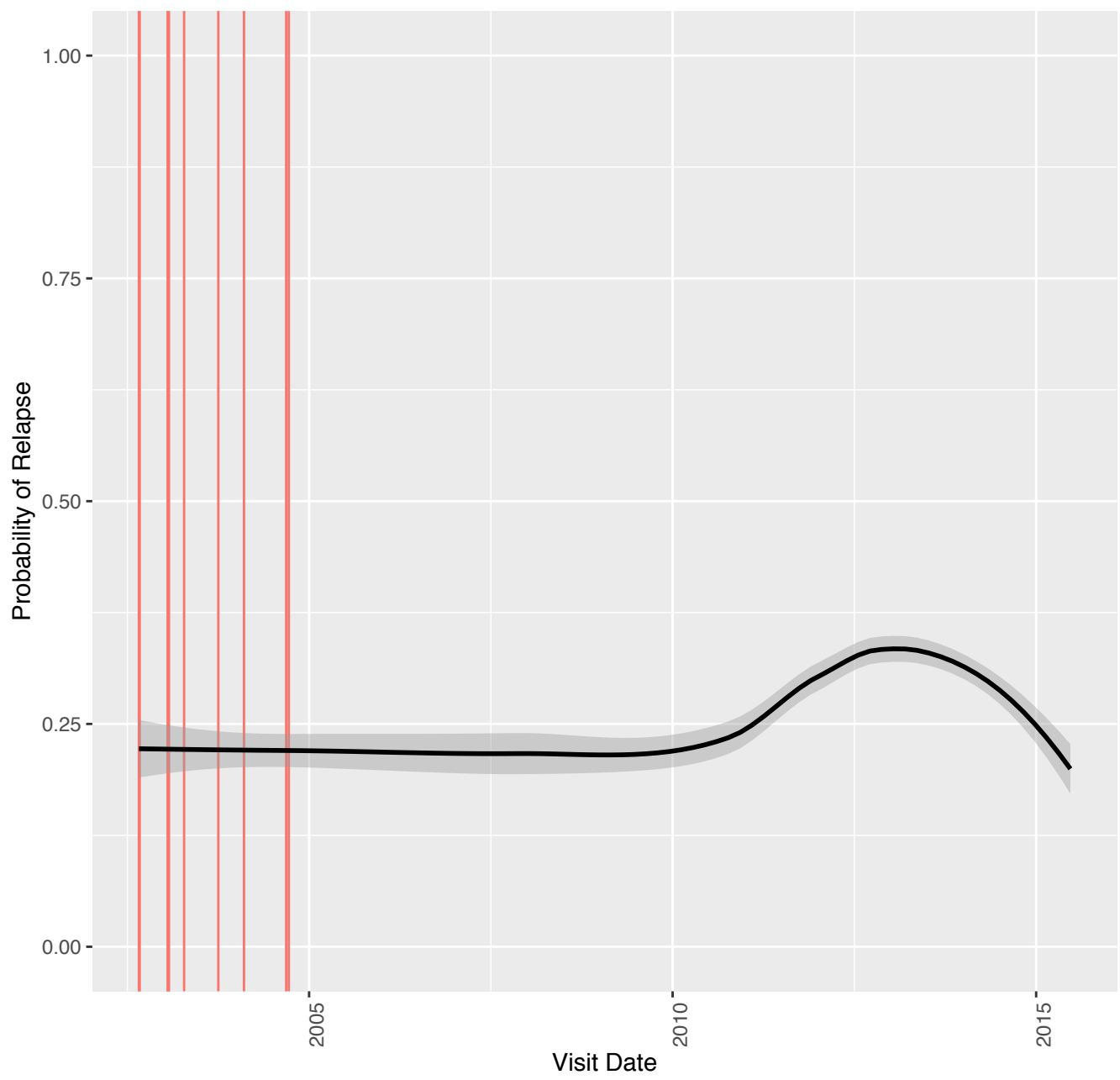

Patient ID: BWH-486757



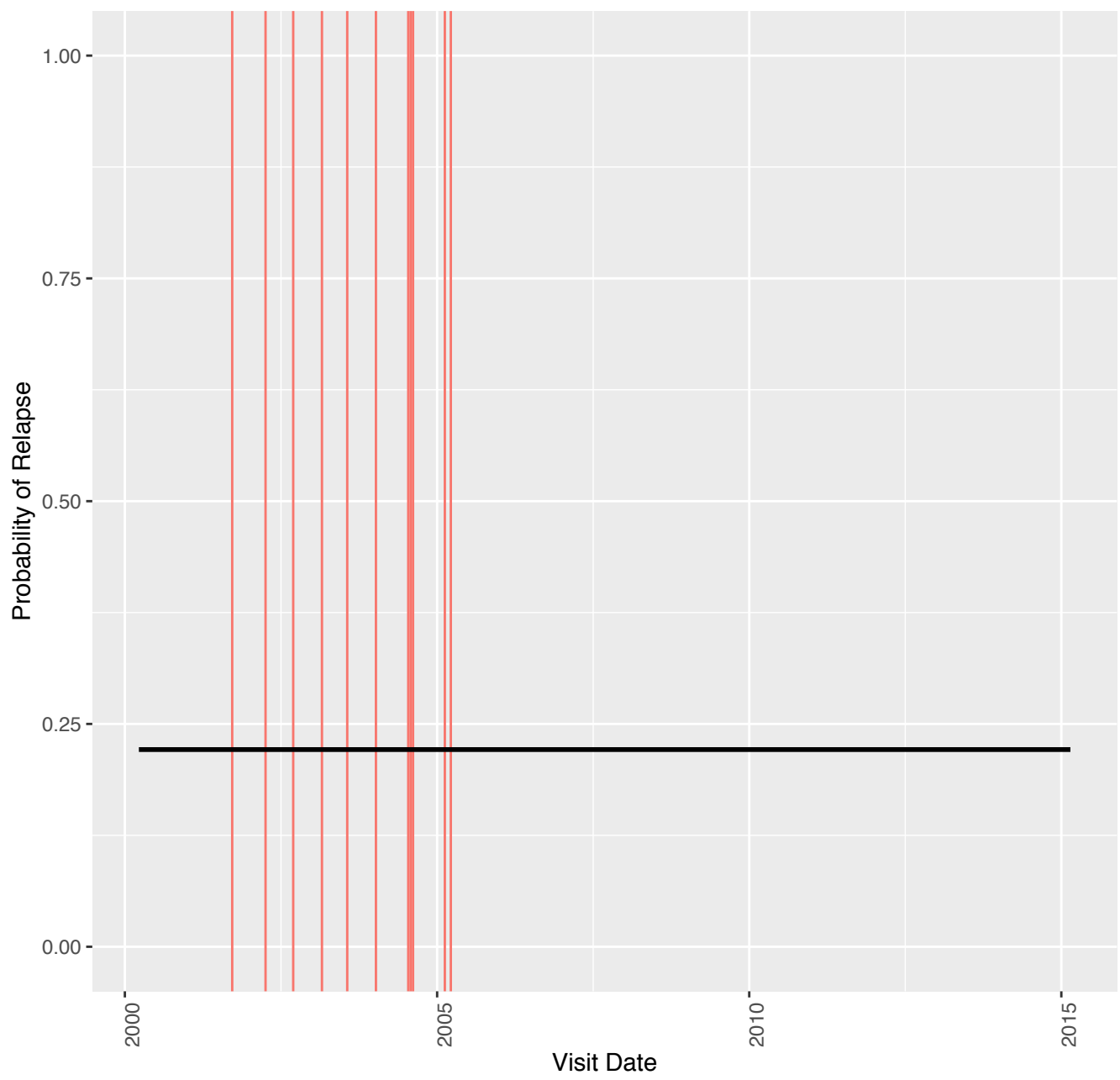

Patient ID: BWH-486759



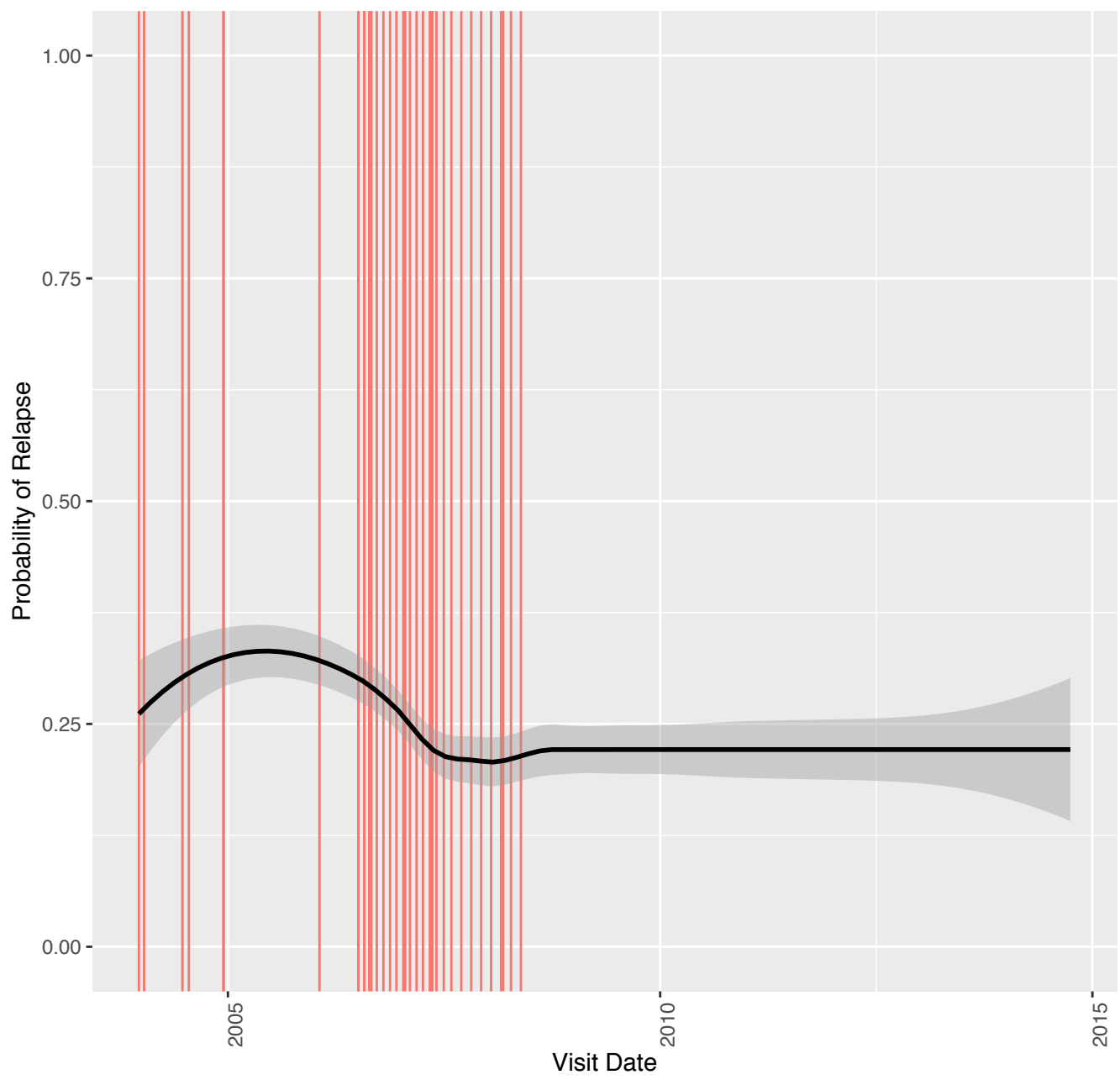

Patient ID: BWH-486782



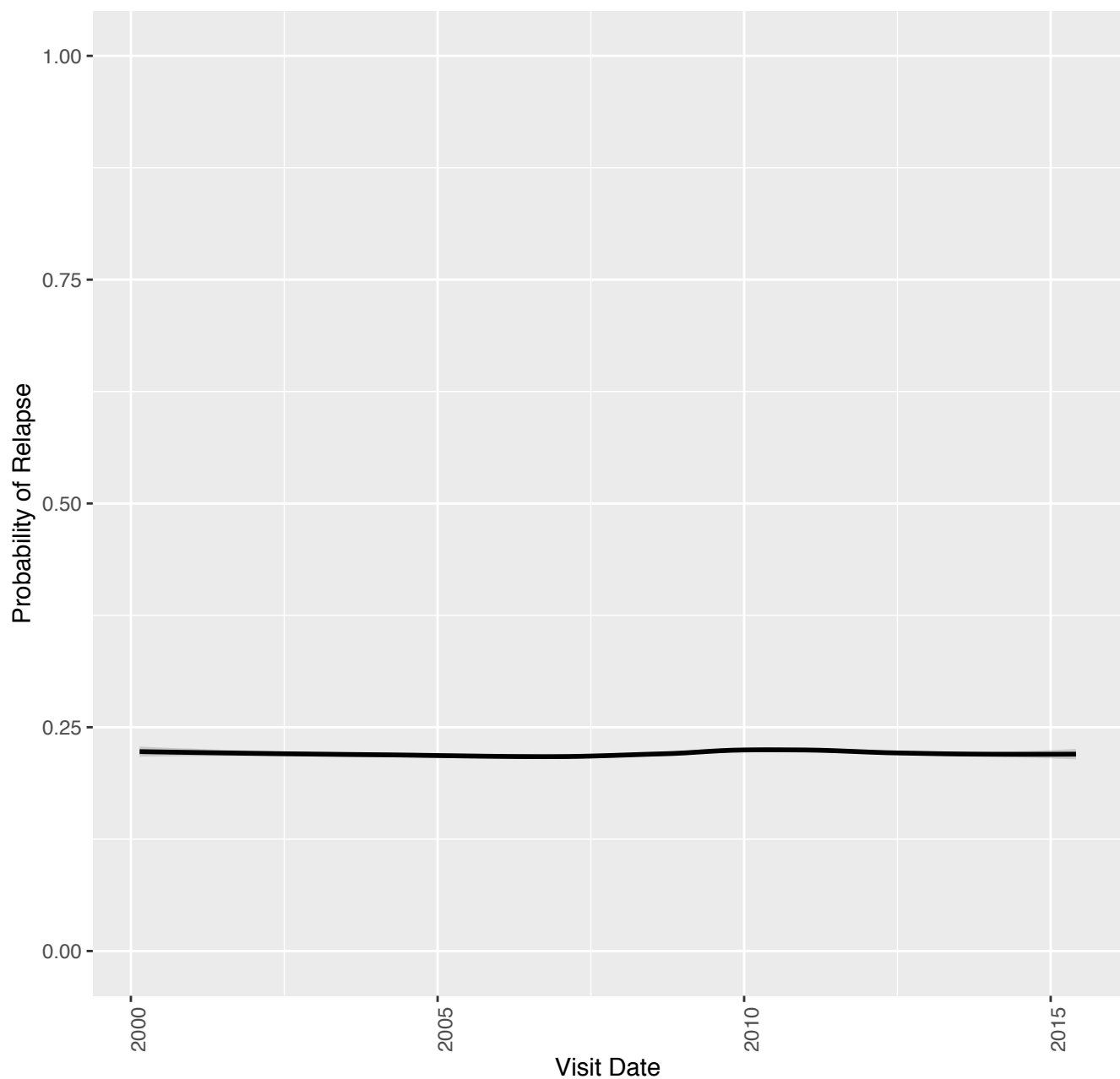

Patient ID: BWH-486823



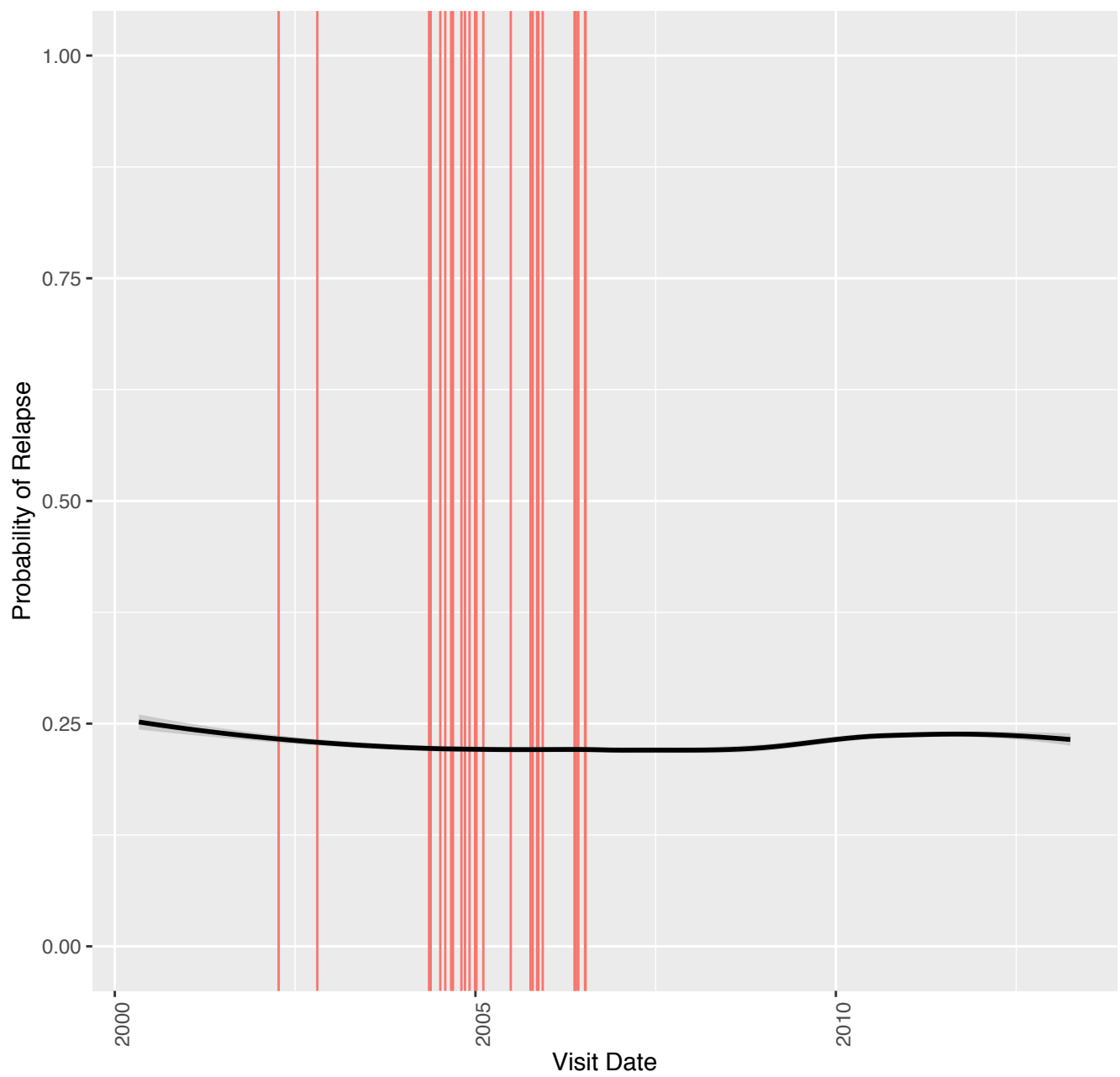

Patient ID: BWH-487011

Probability of Relapse

1.00
0.75
0.50
0.25
0.00

2002

2004

2006

Visit Date



Patient ID: BWH-487099



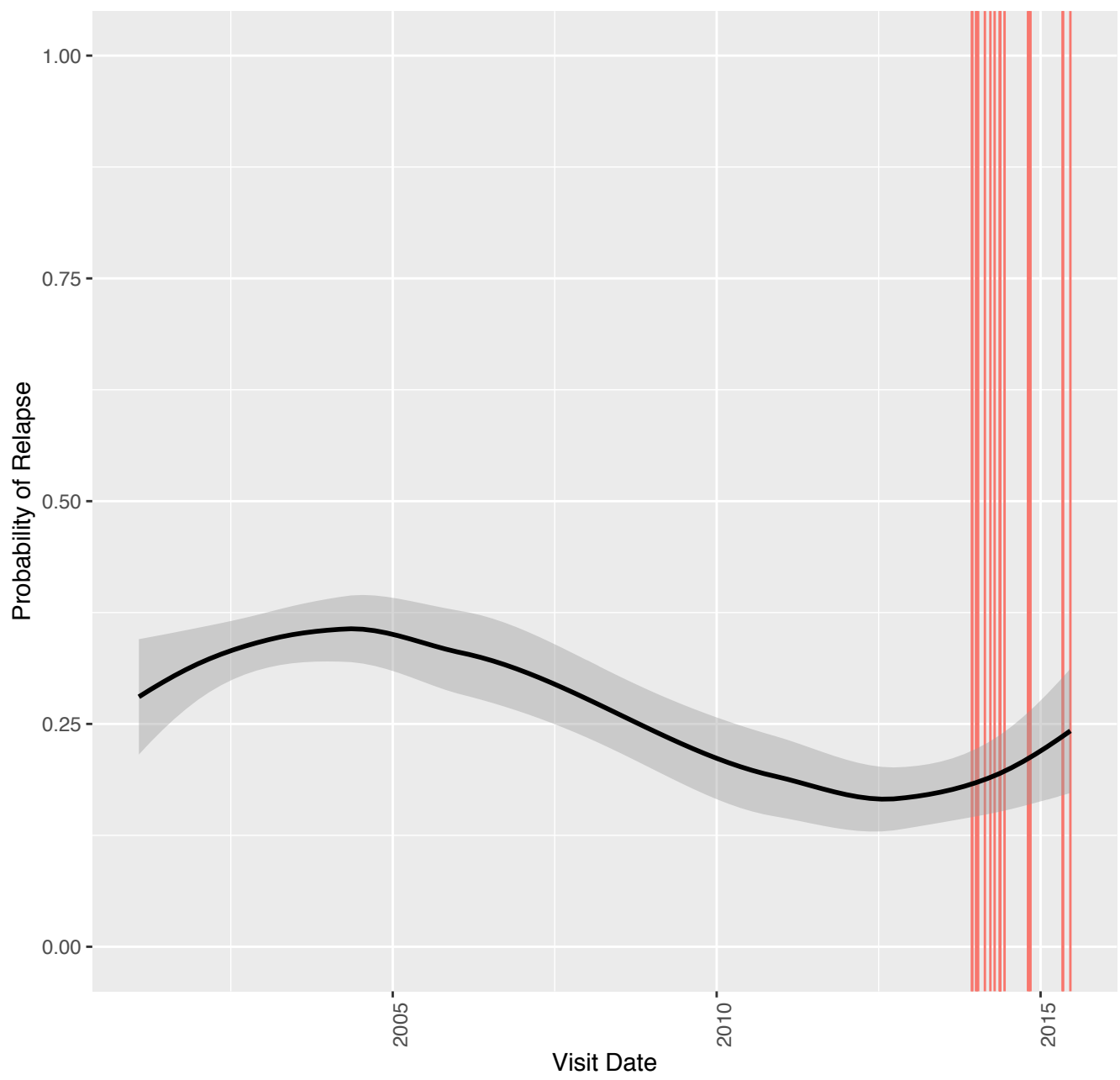

Patient ID: BWH-487370



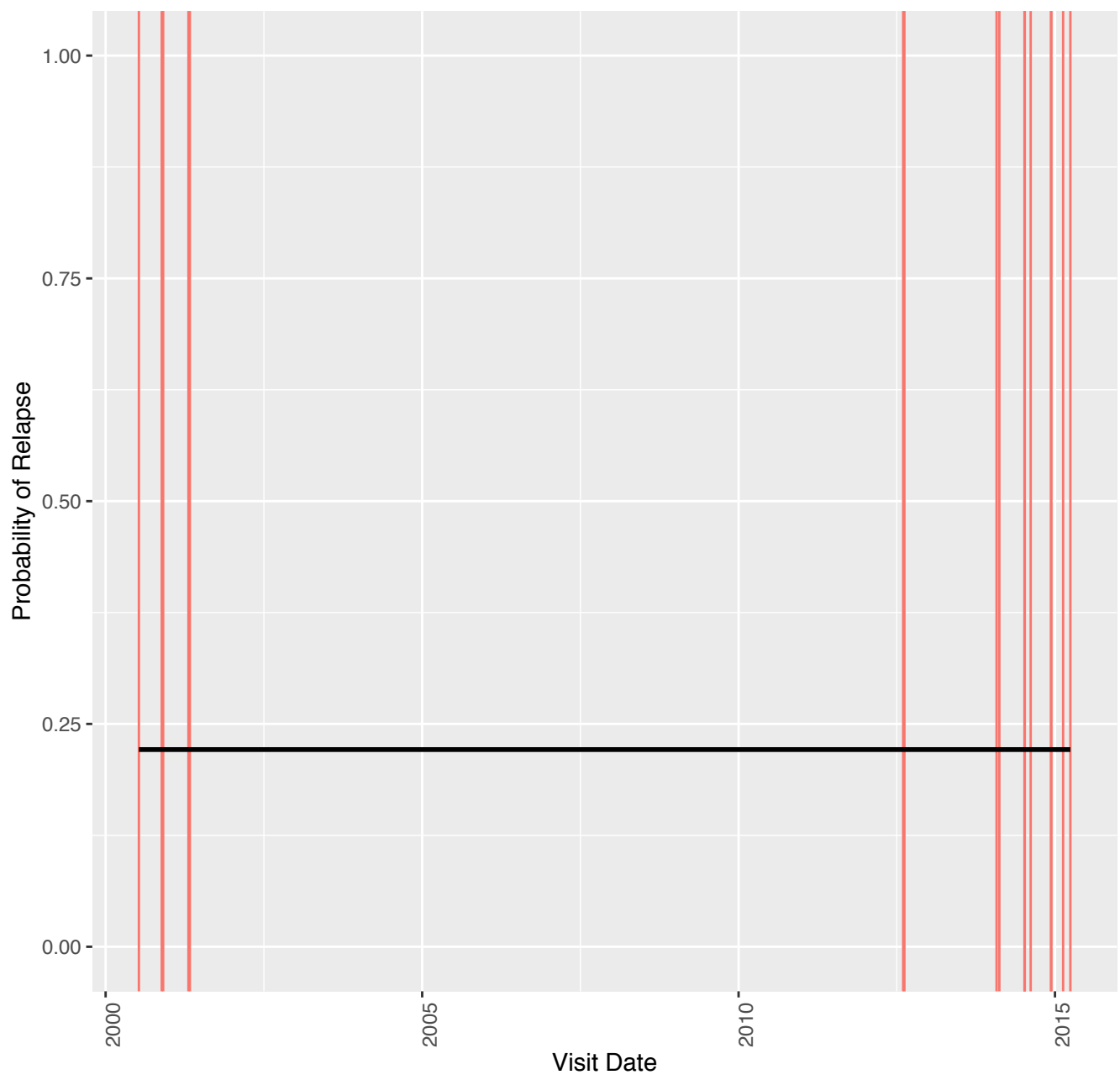

Patient ID: BWH-487423



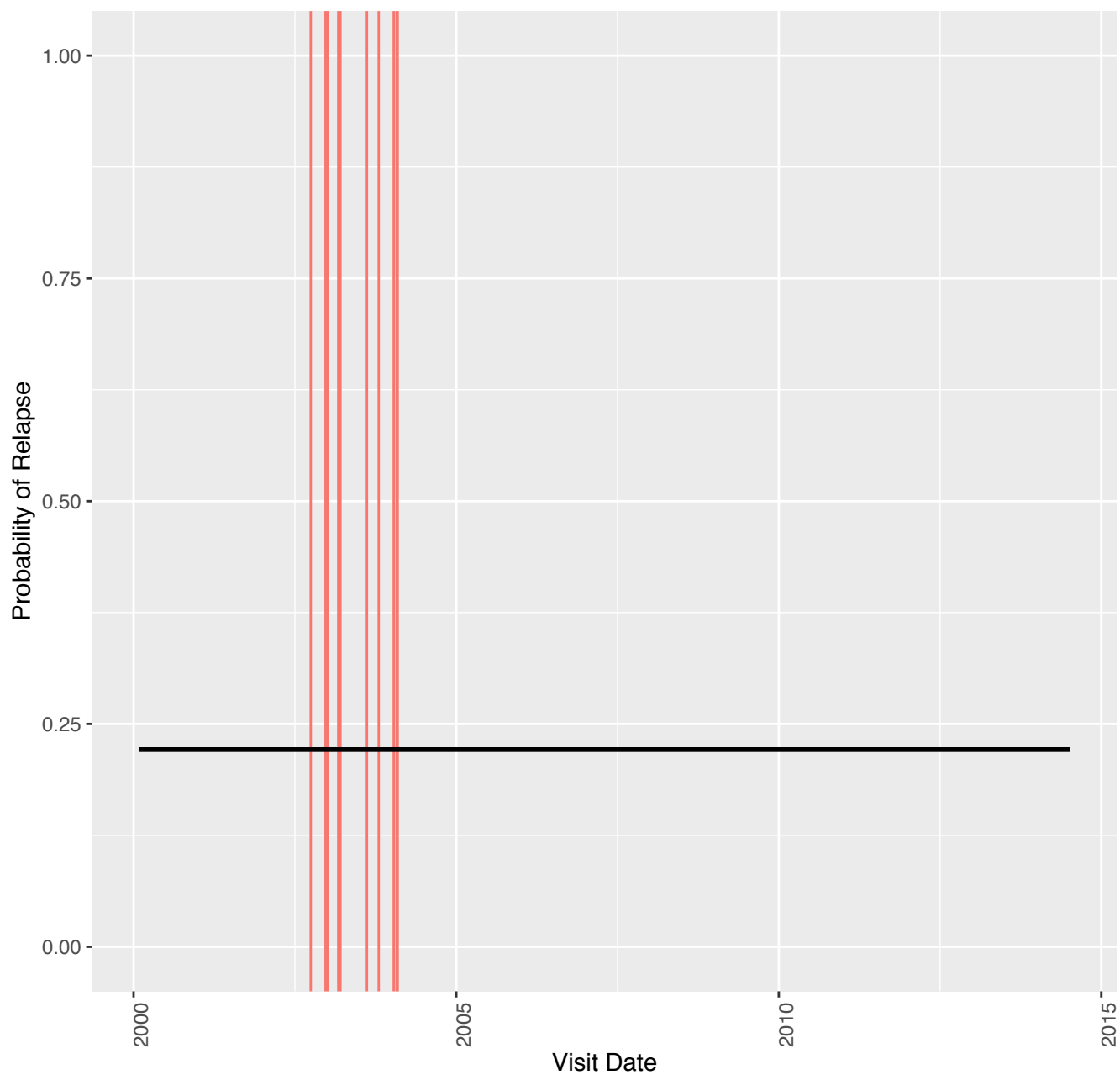

Patient ID: BWH-487852



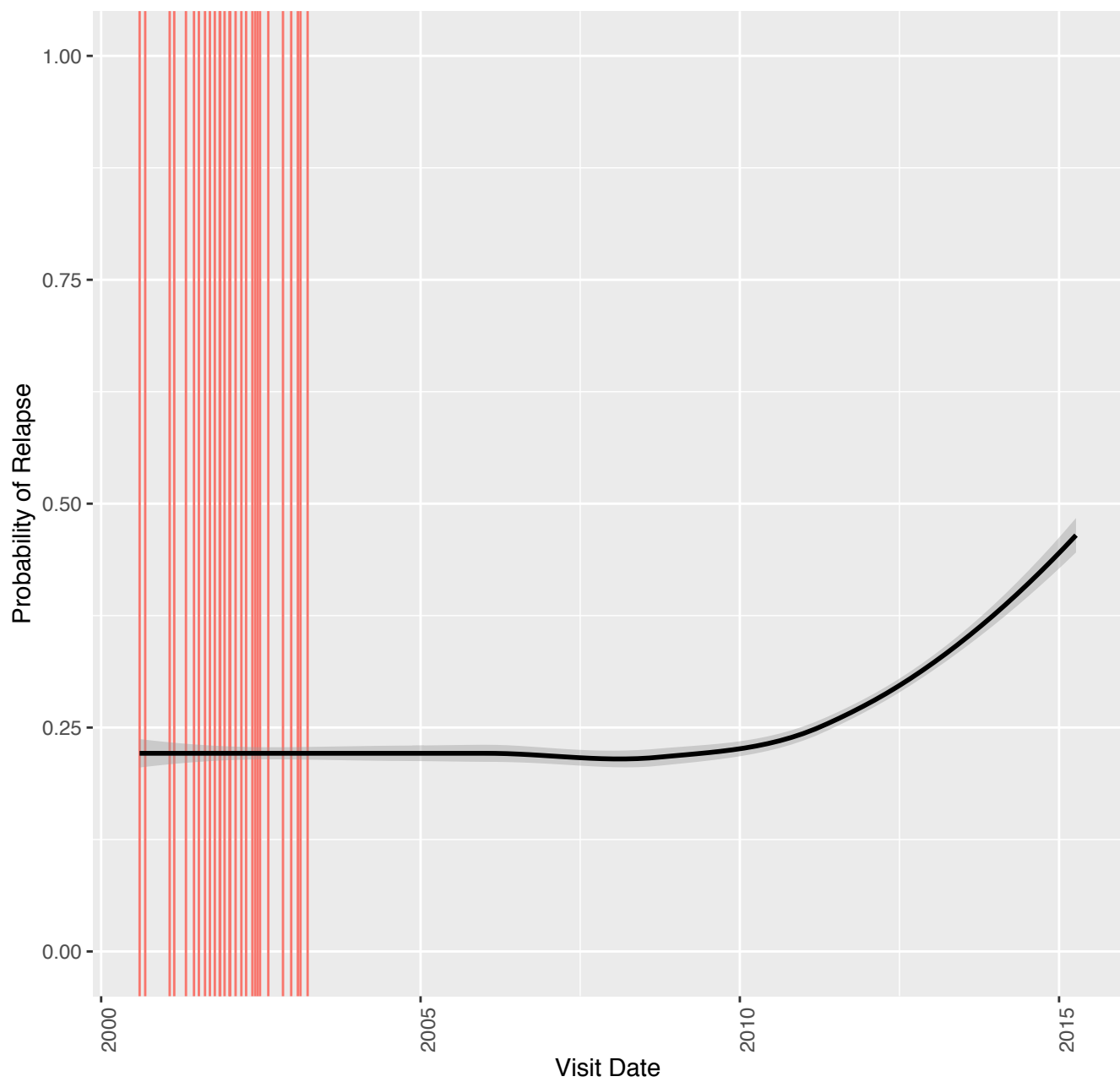

Patient ID: BWH-487893



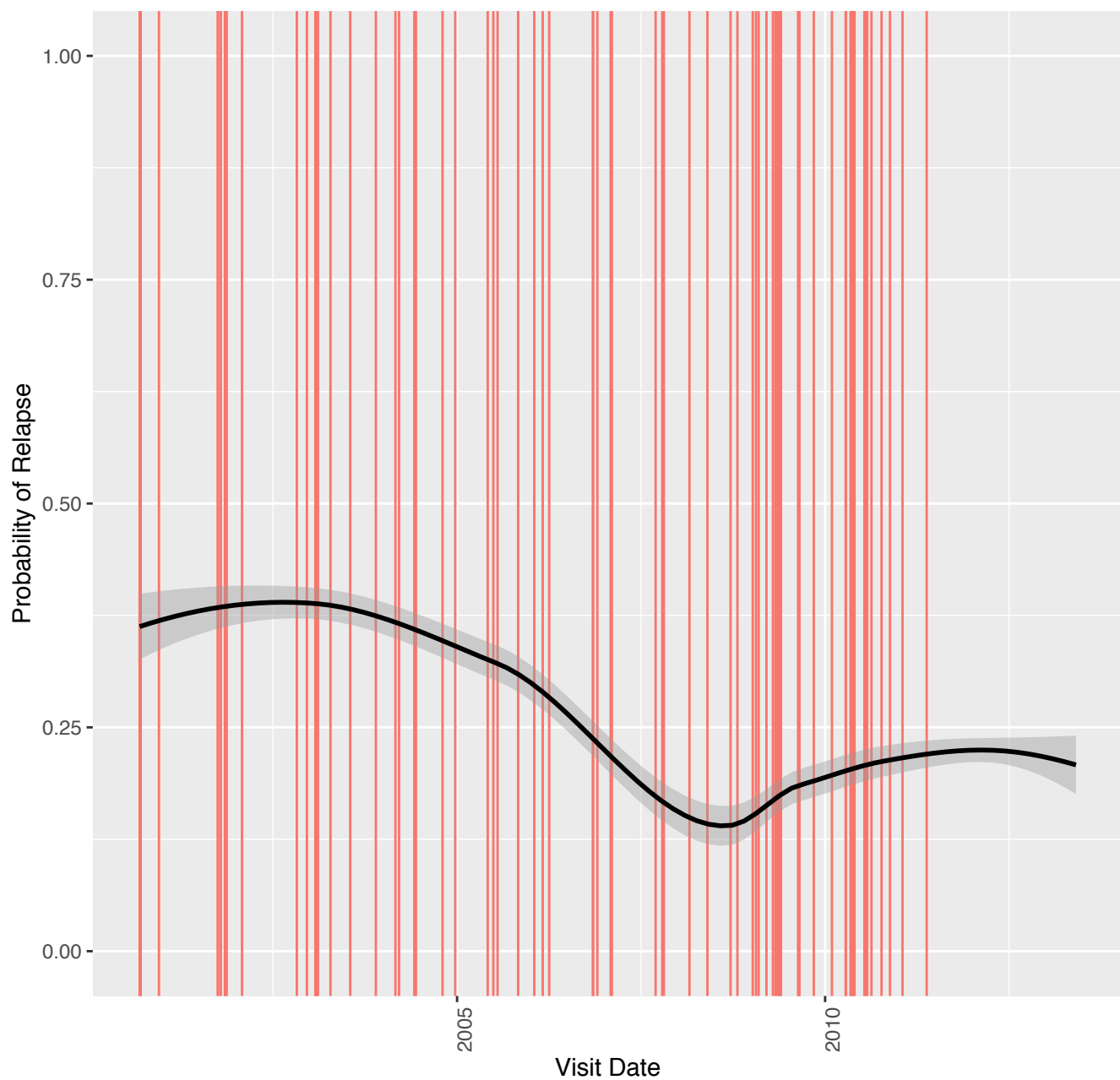

Patient ID: BWH-488092



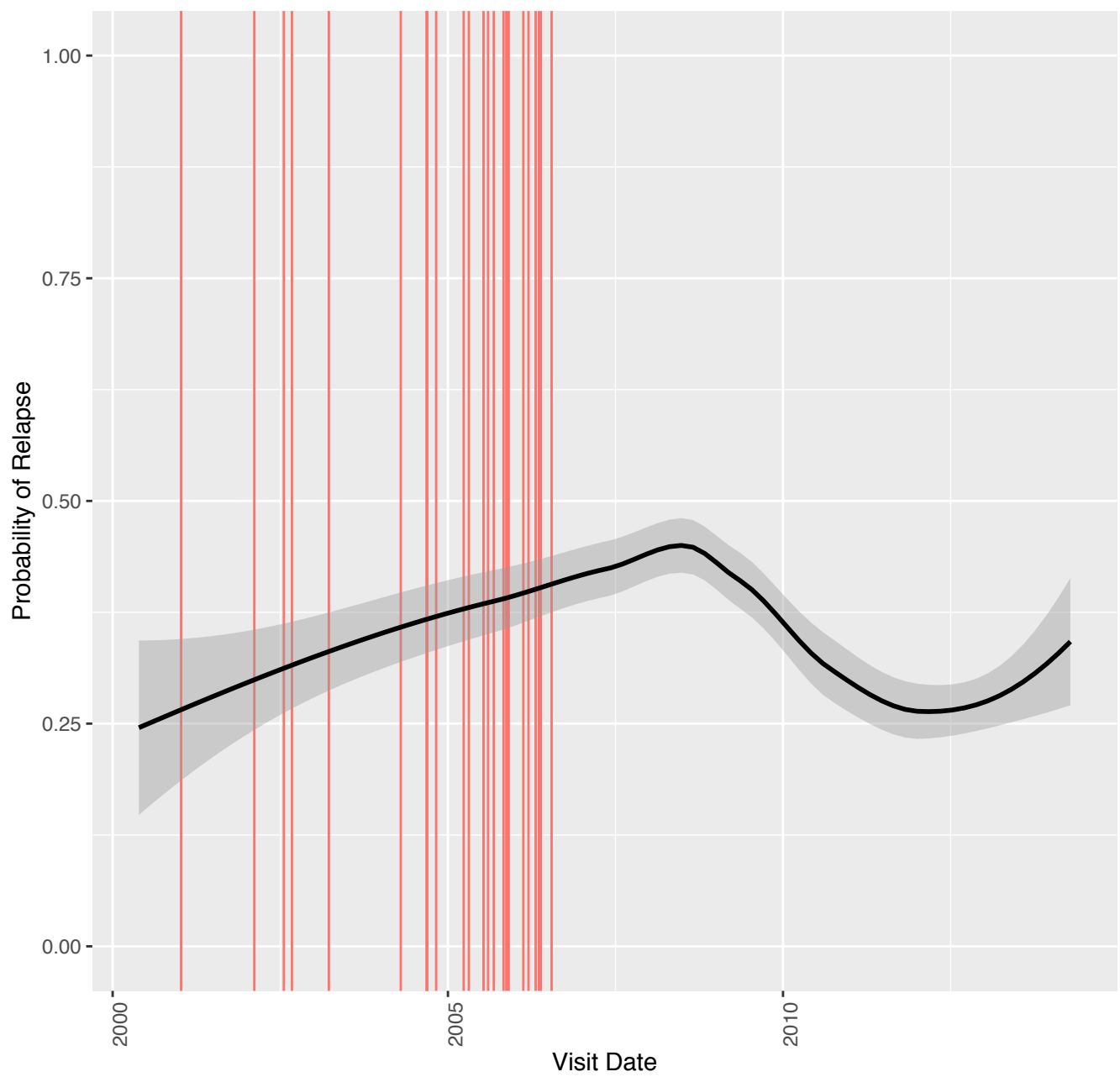

Patient ID: BWH-488224



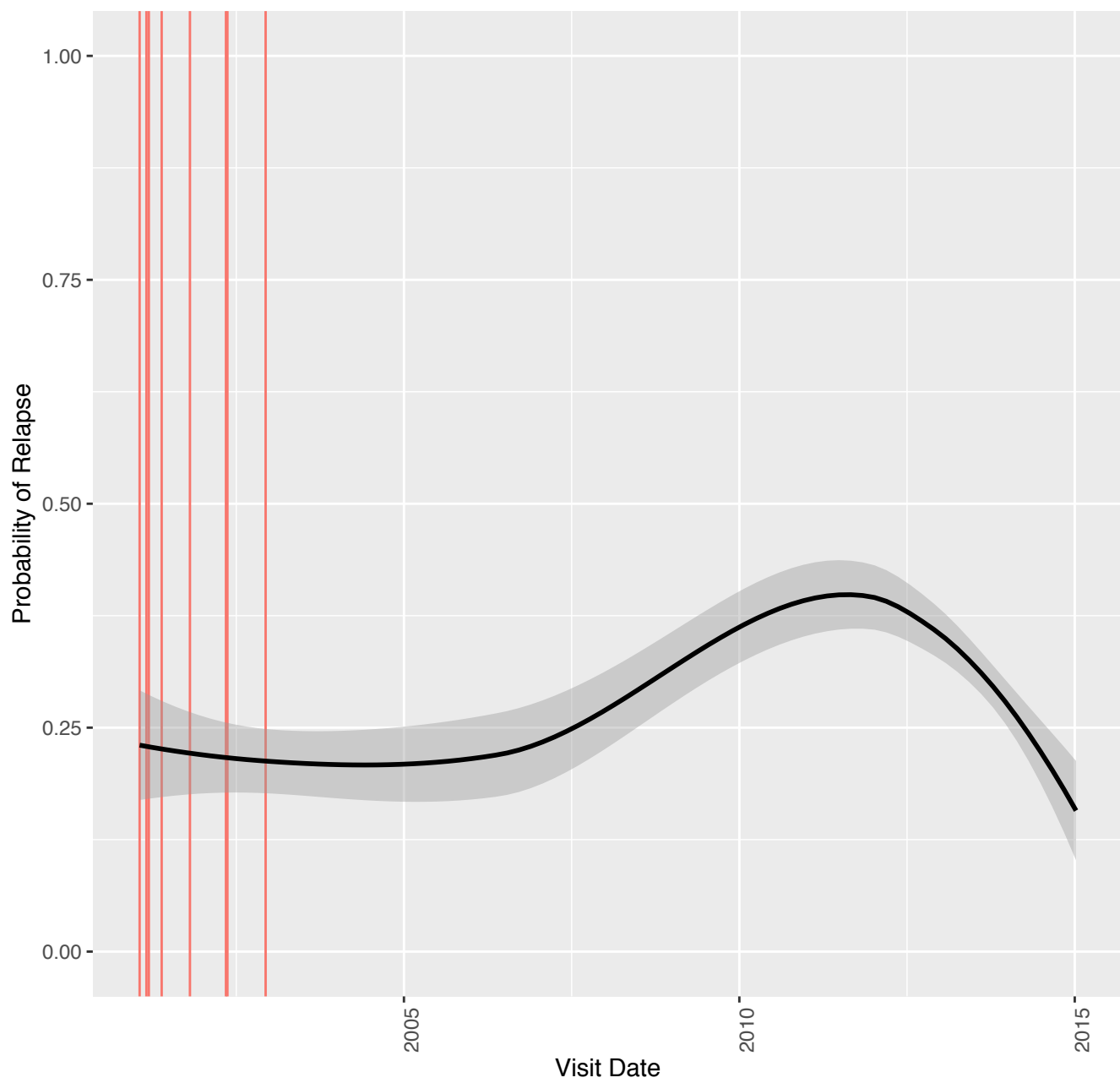

Patient ID: BWH-488227



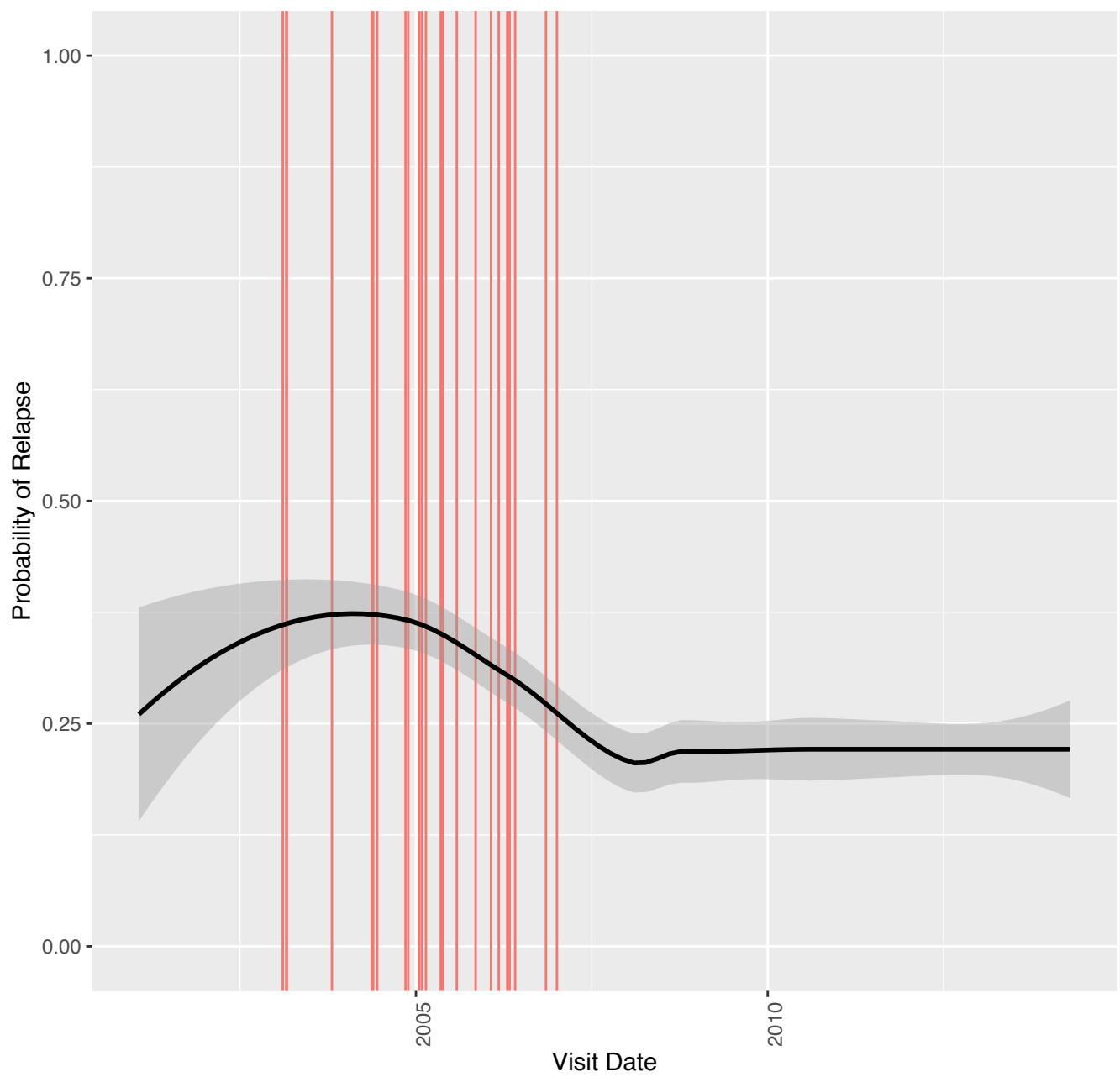

Patient ID: BWH-488266



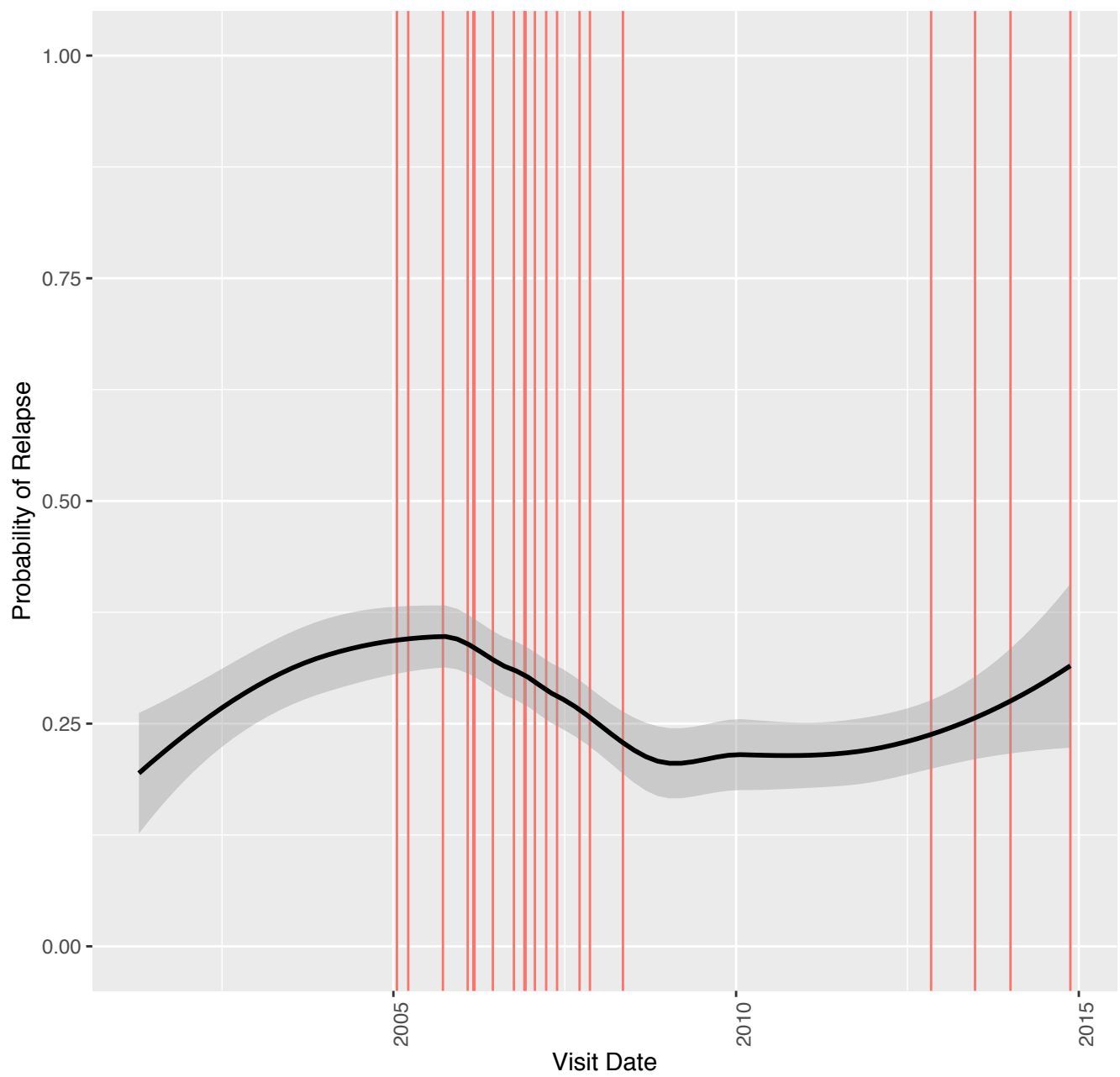

Patient ID: BWH-488423



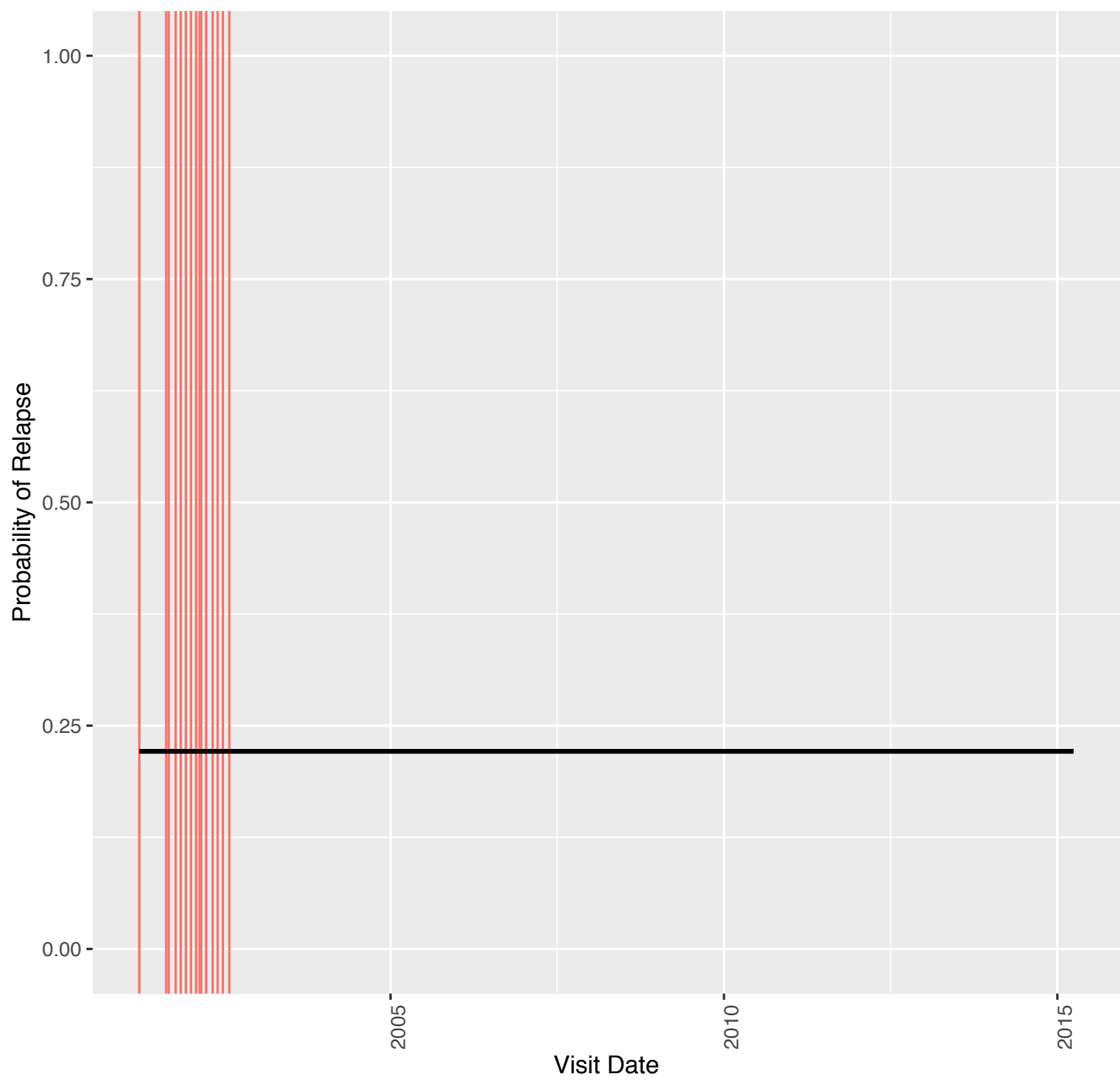

Patient ID: BWH-488467



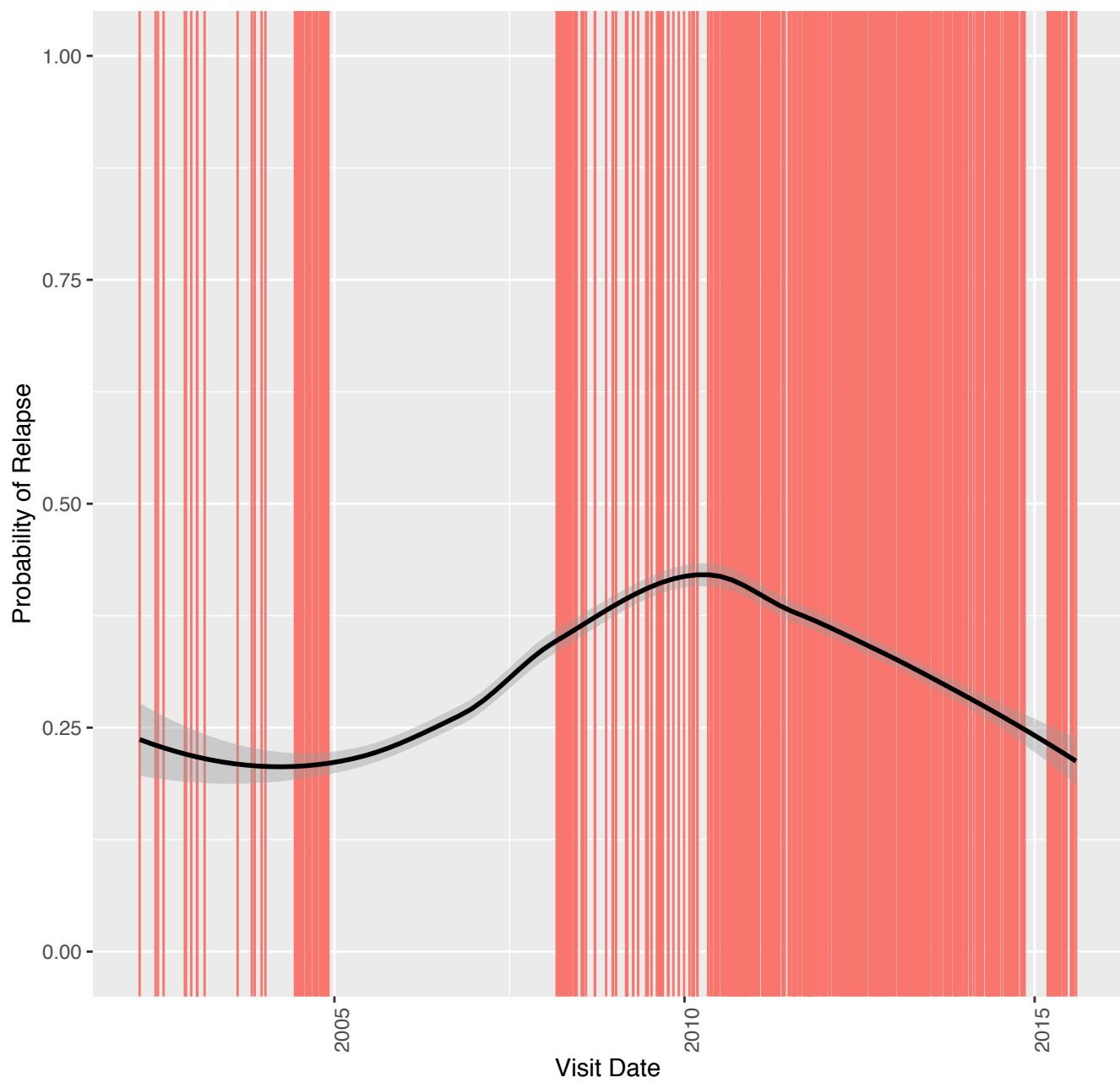

Patient ID: BWH-488637



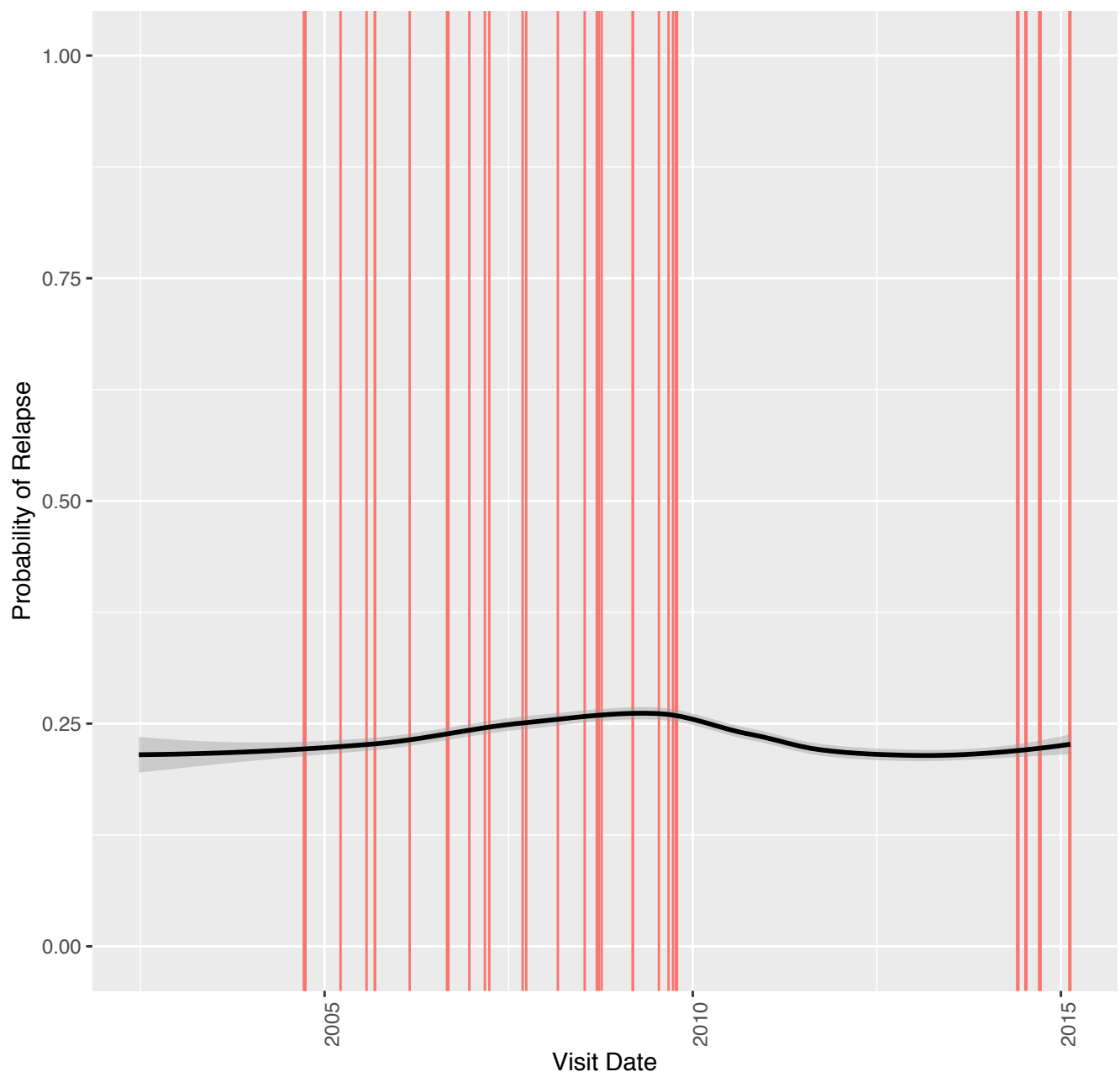

Patient ID: BWH-488643



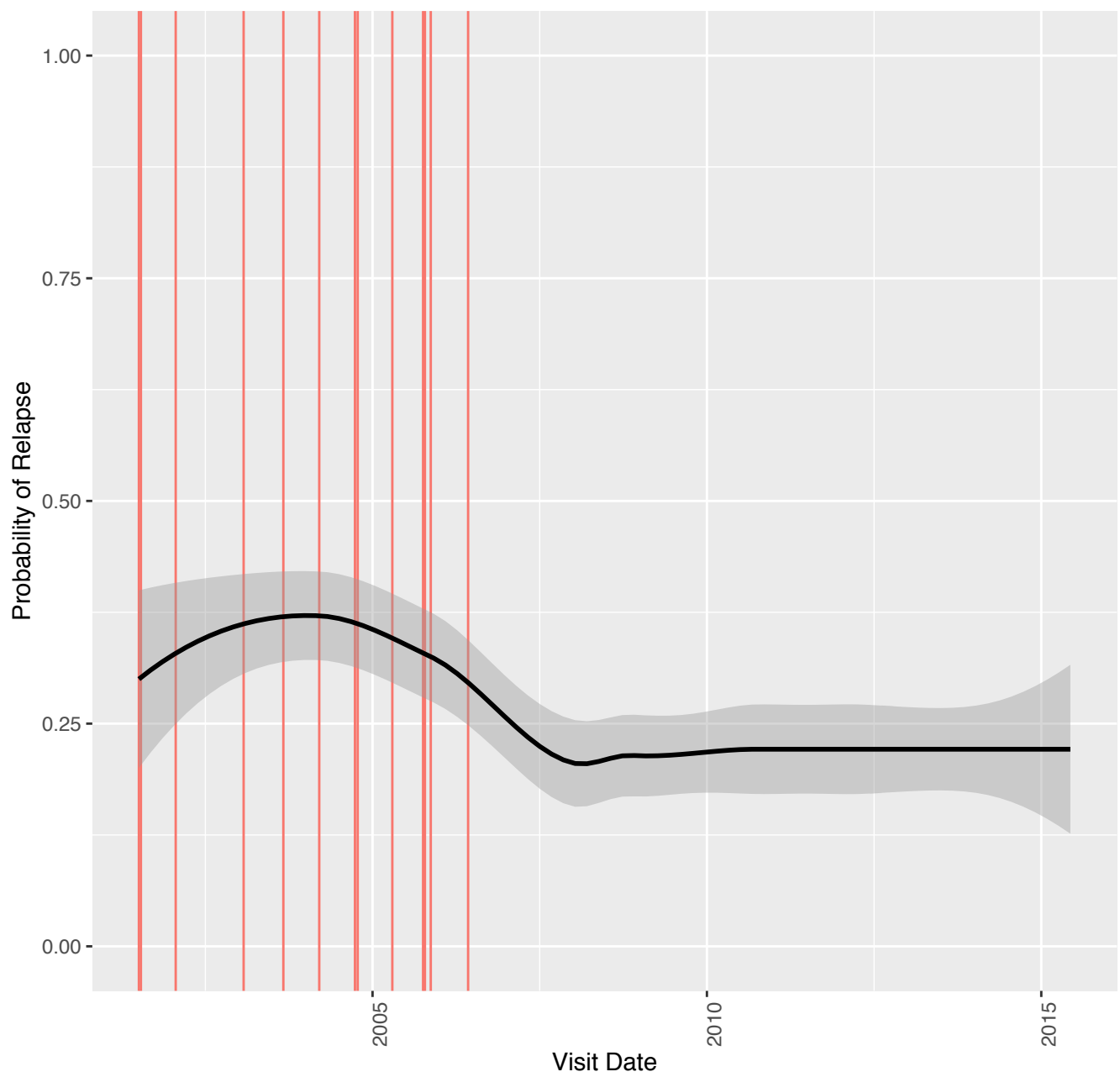

Patient ID: BWH-488695



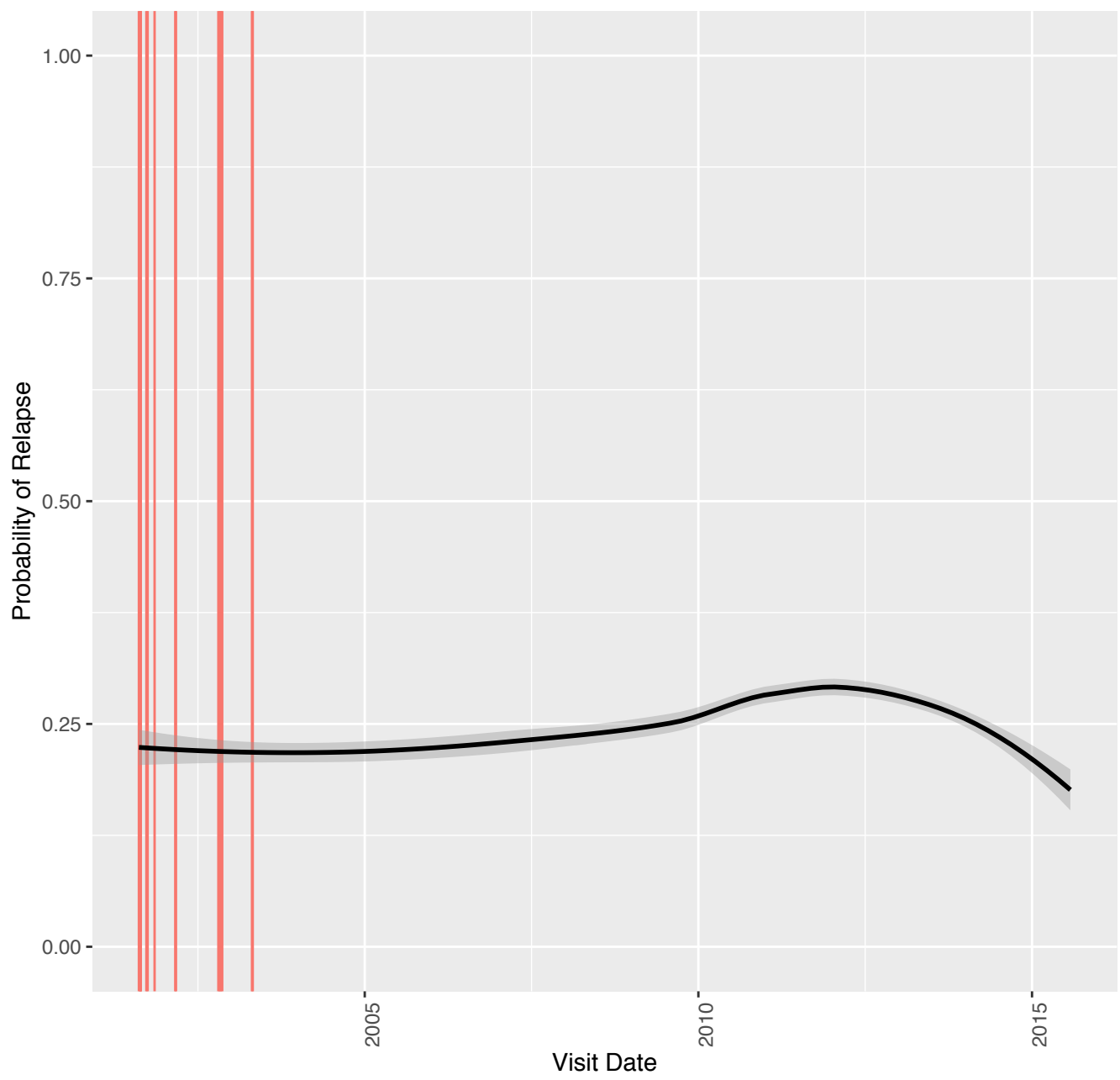

Patient ID: BWH-488850



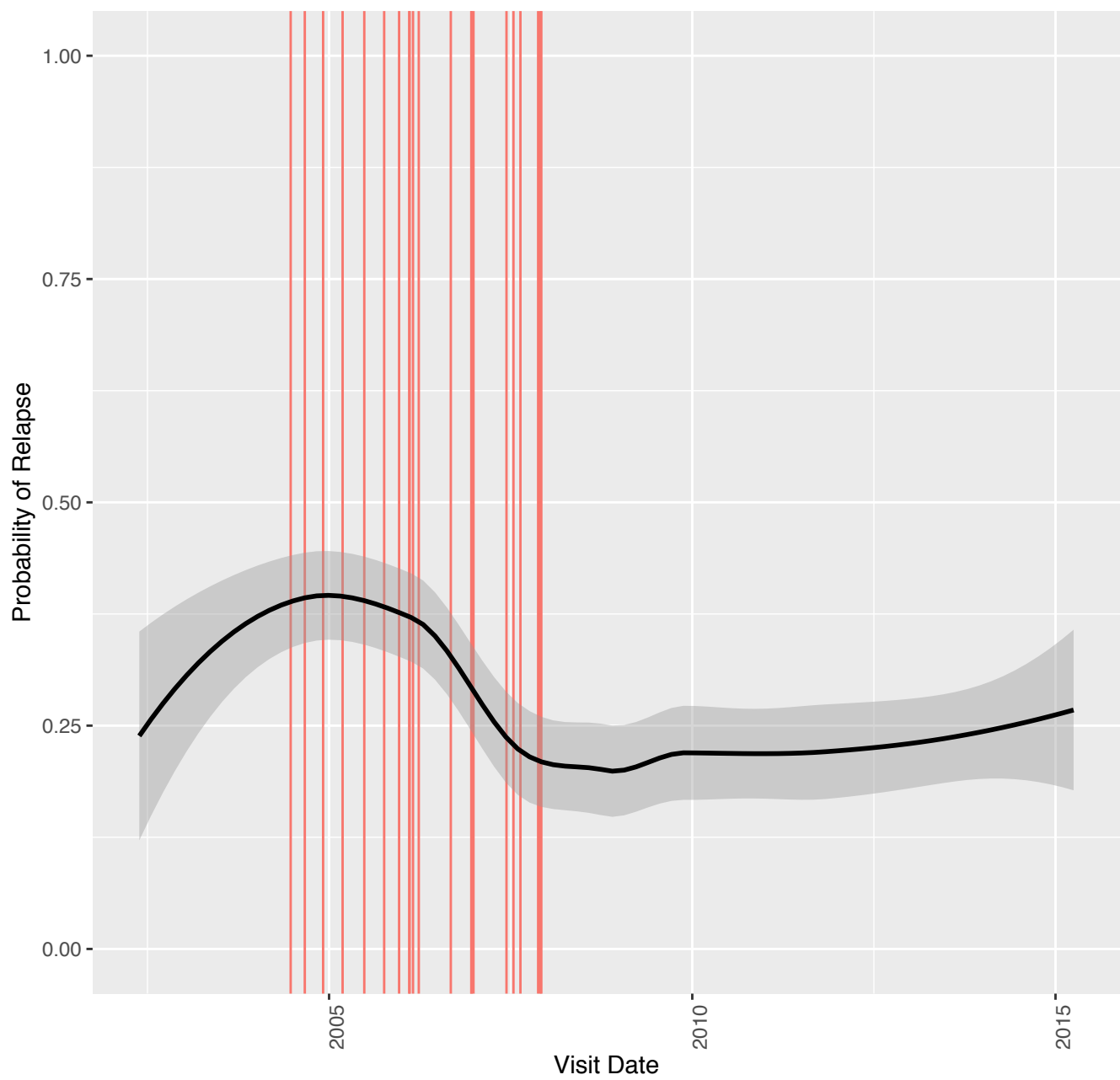

Patient ID: BWH-488947



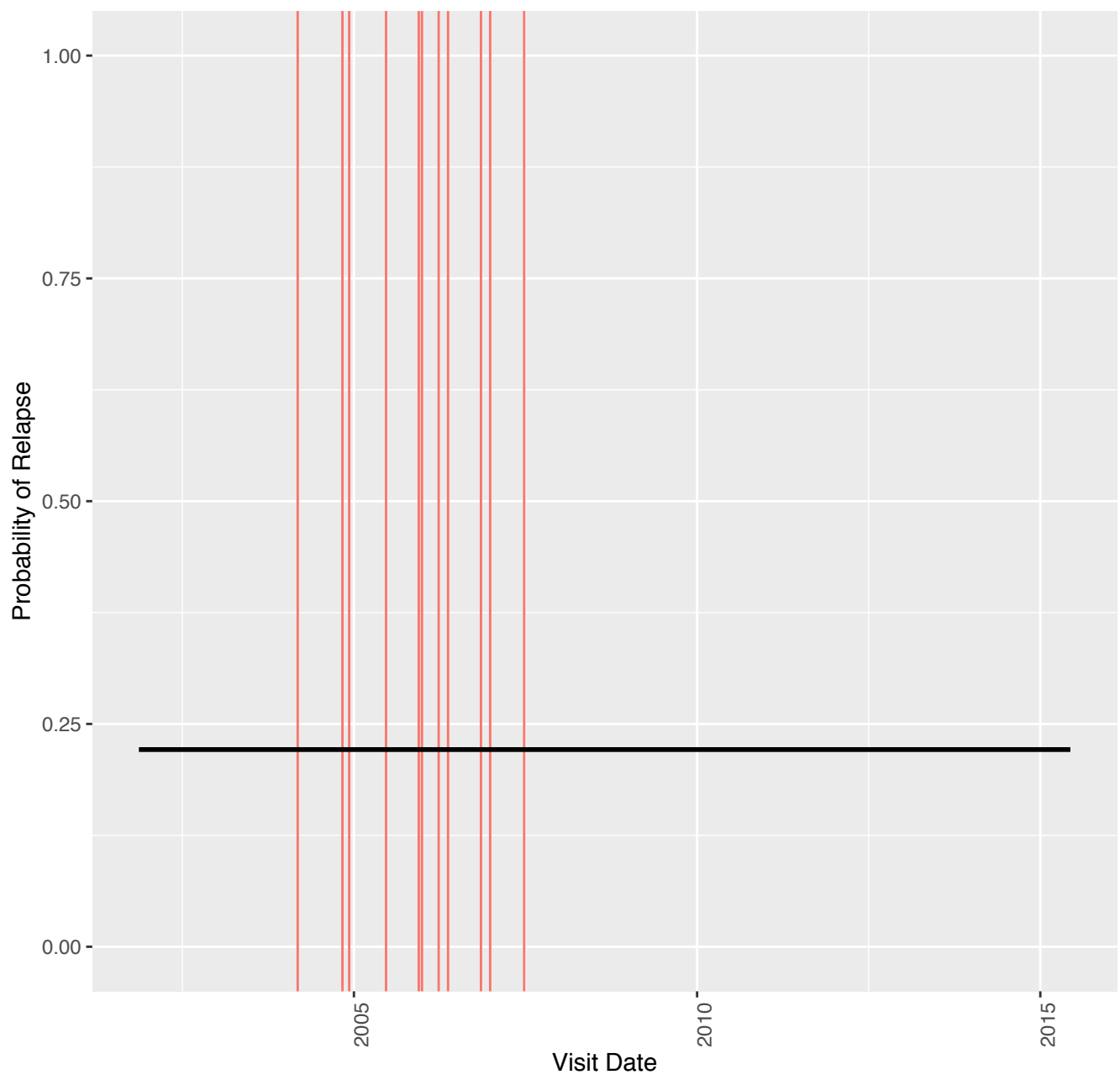

Patient ID: BWH-489066



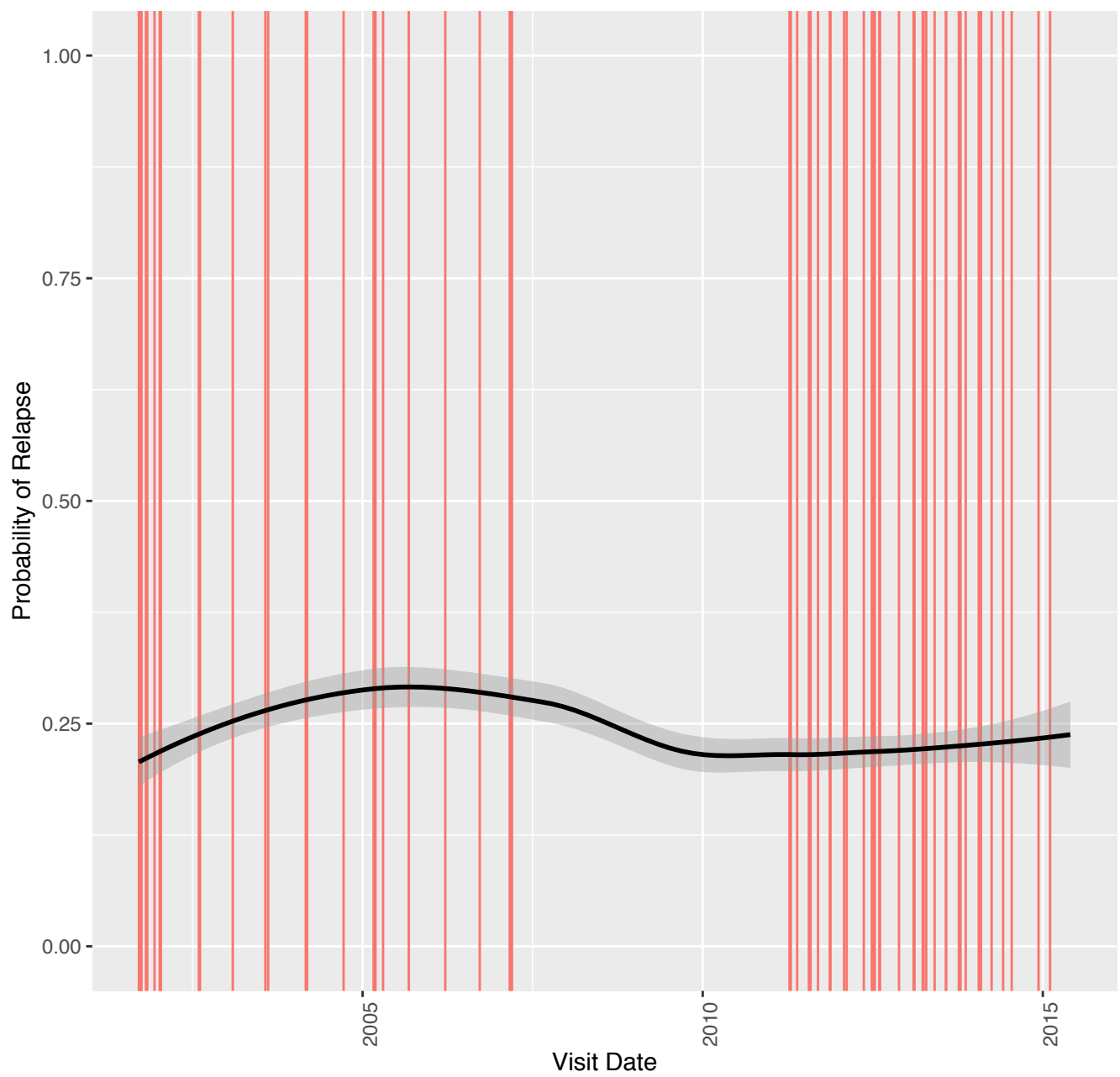

Patient ID: BWH-489069



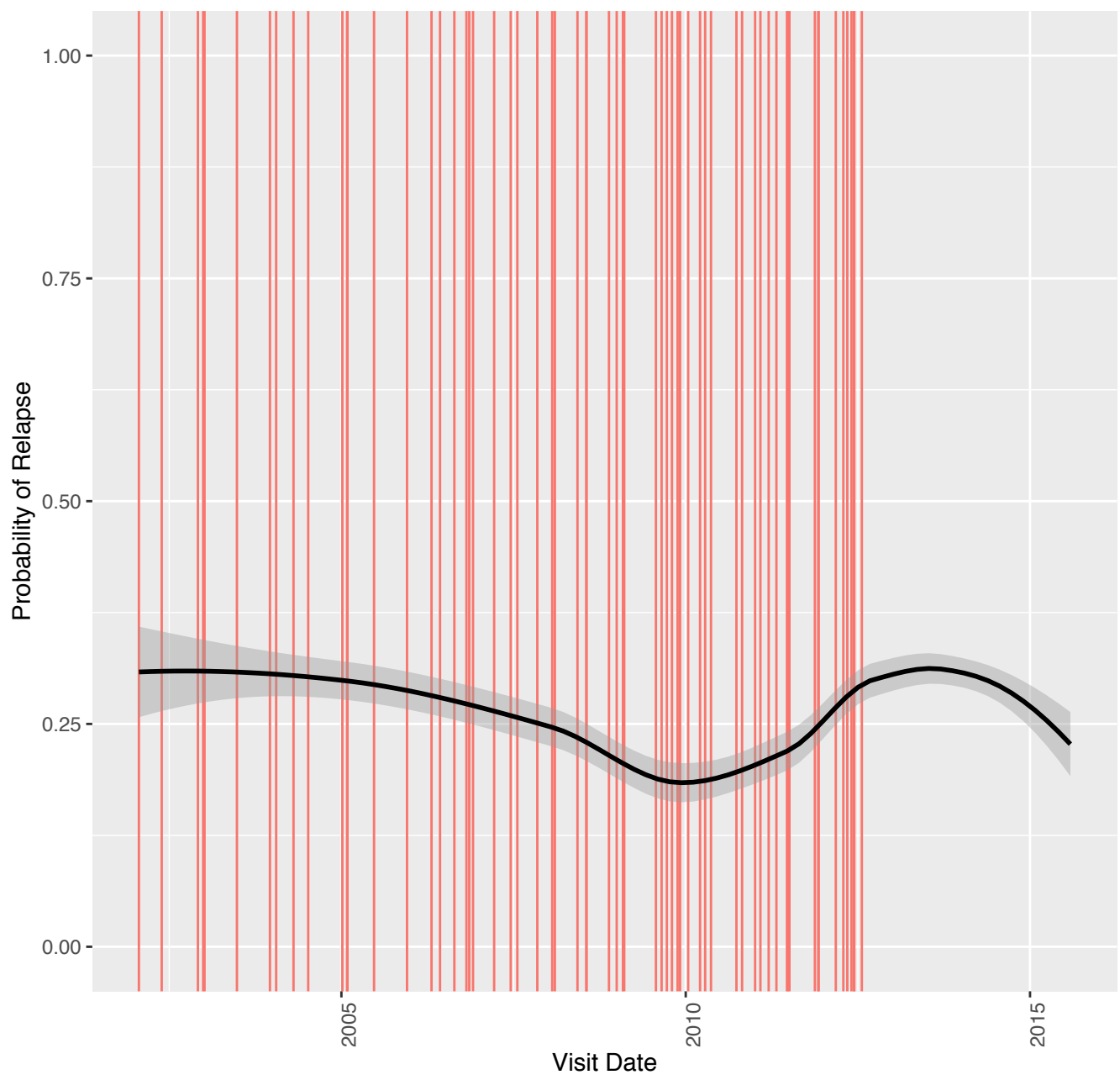

Patient ID: BWH-489090



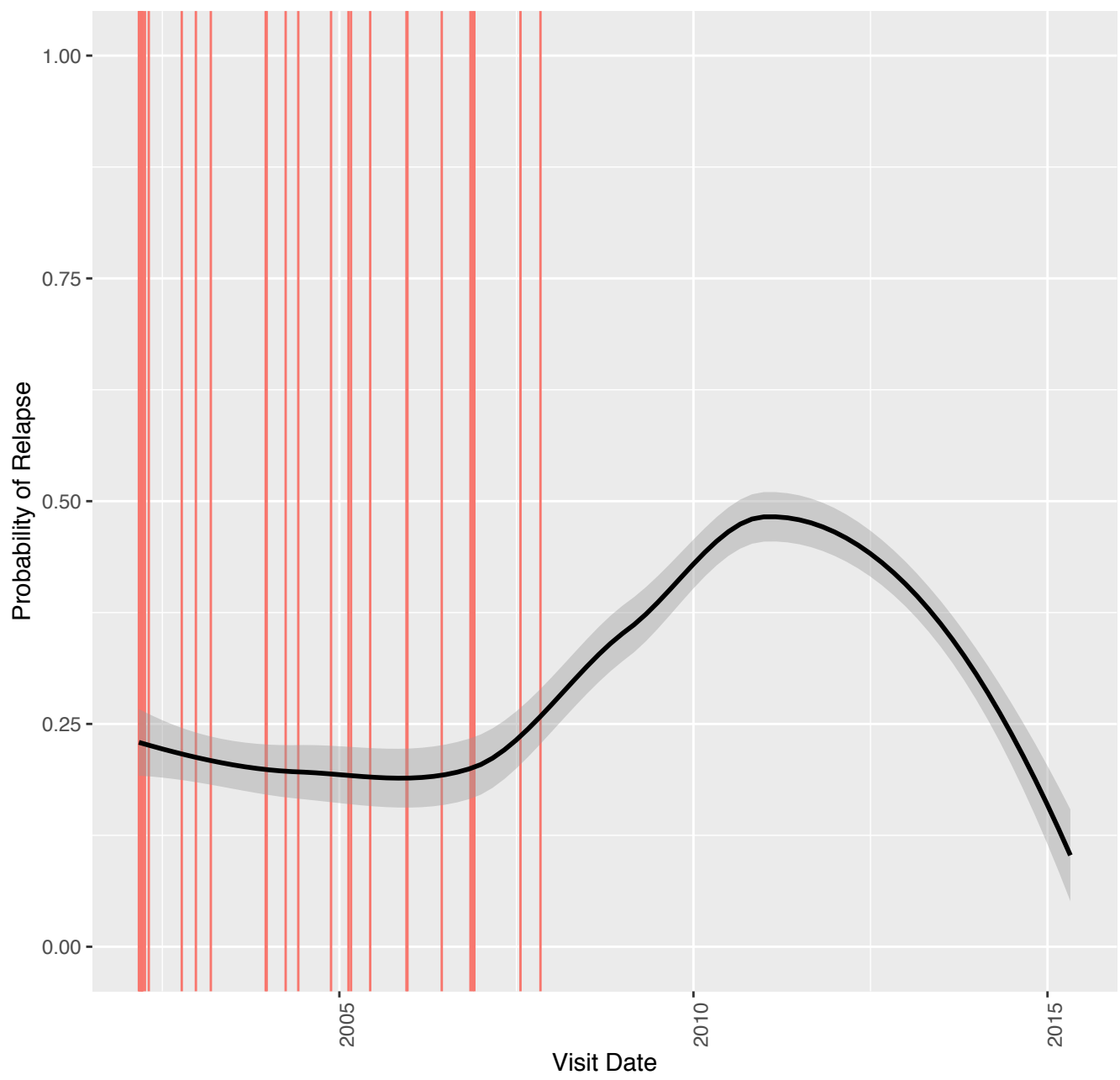

Patient ID: BWH-489173



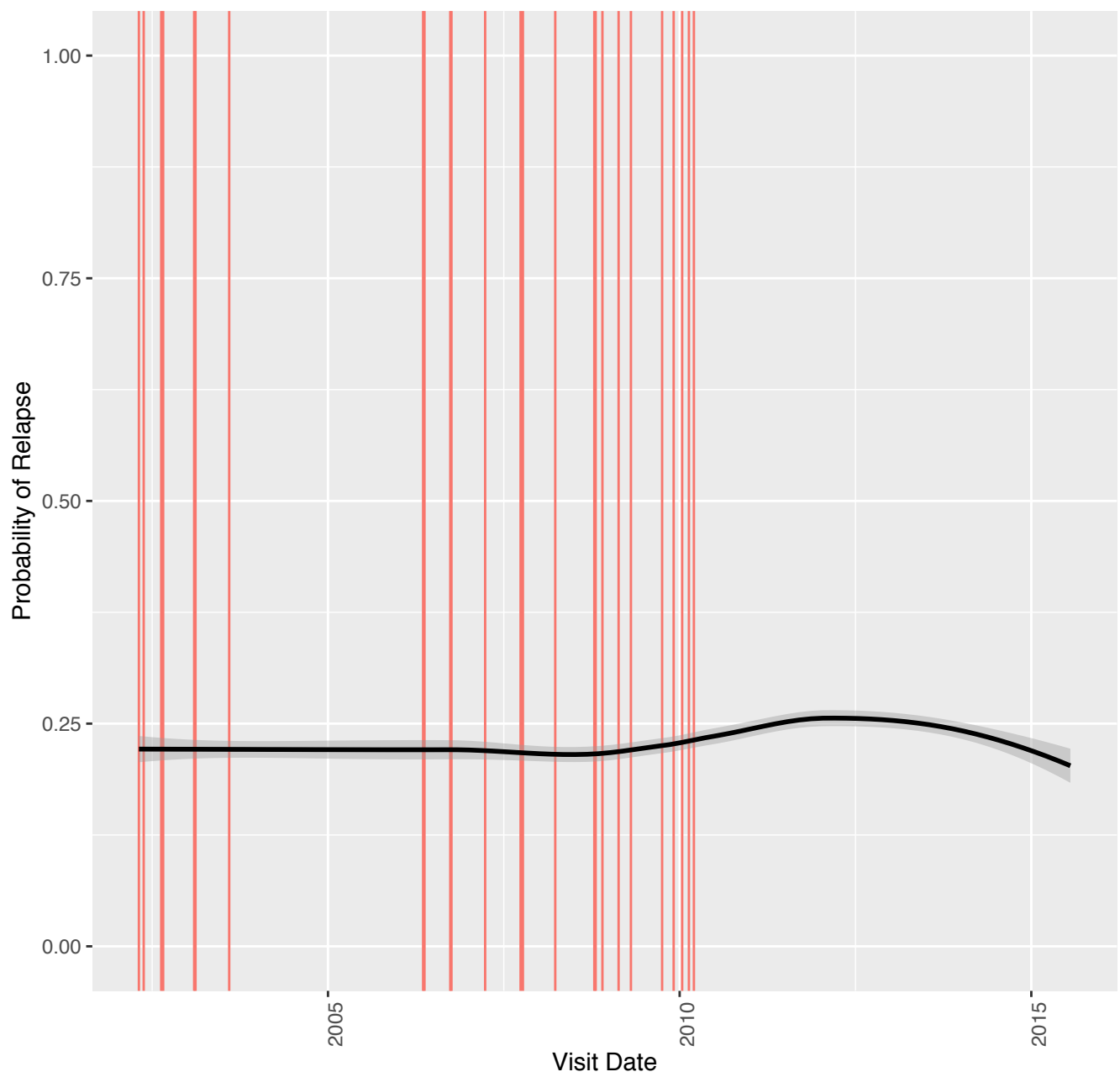

Patient ID: BWH-489225



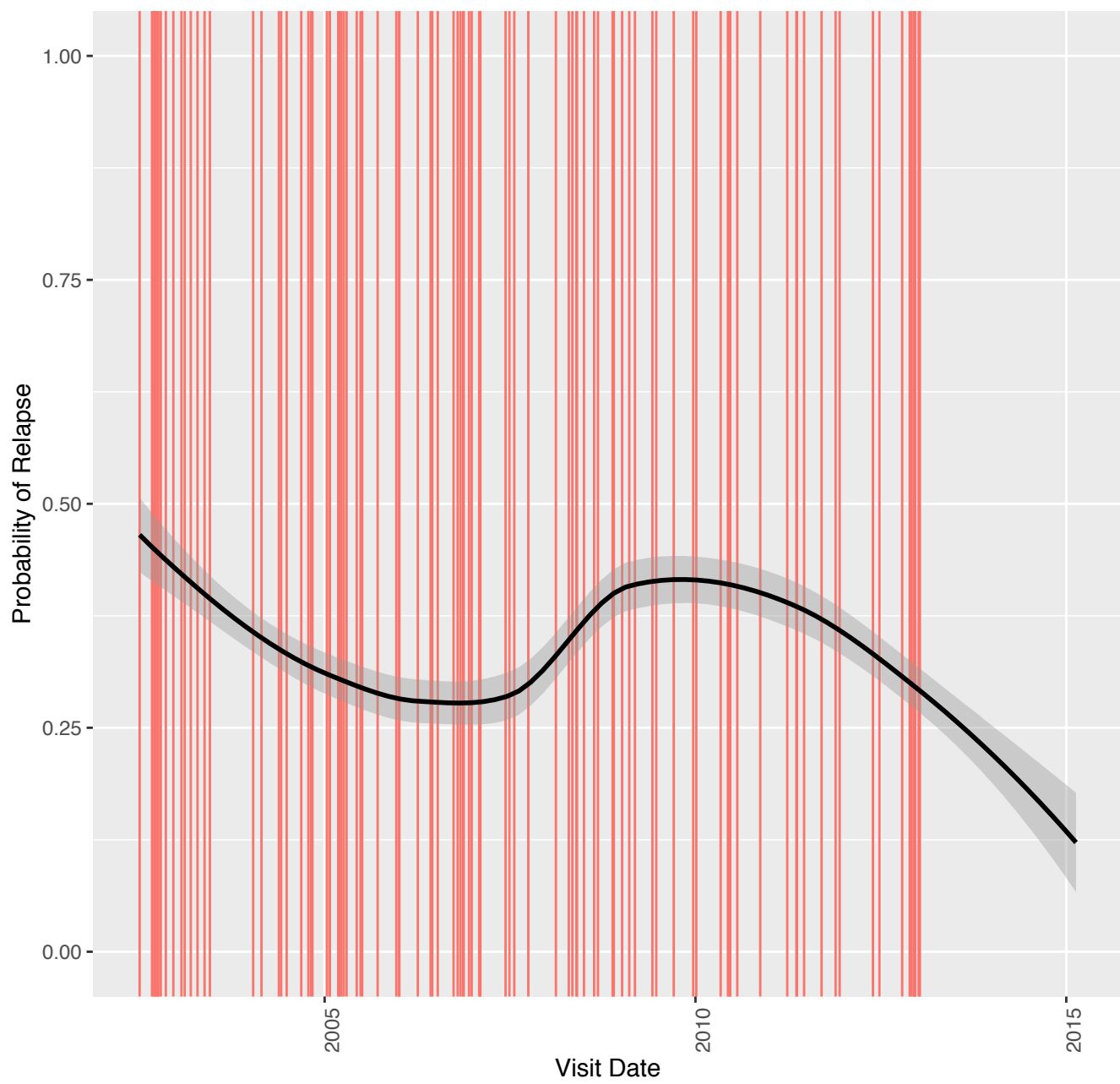

Patient ID: BWH-489347



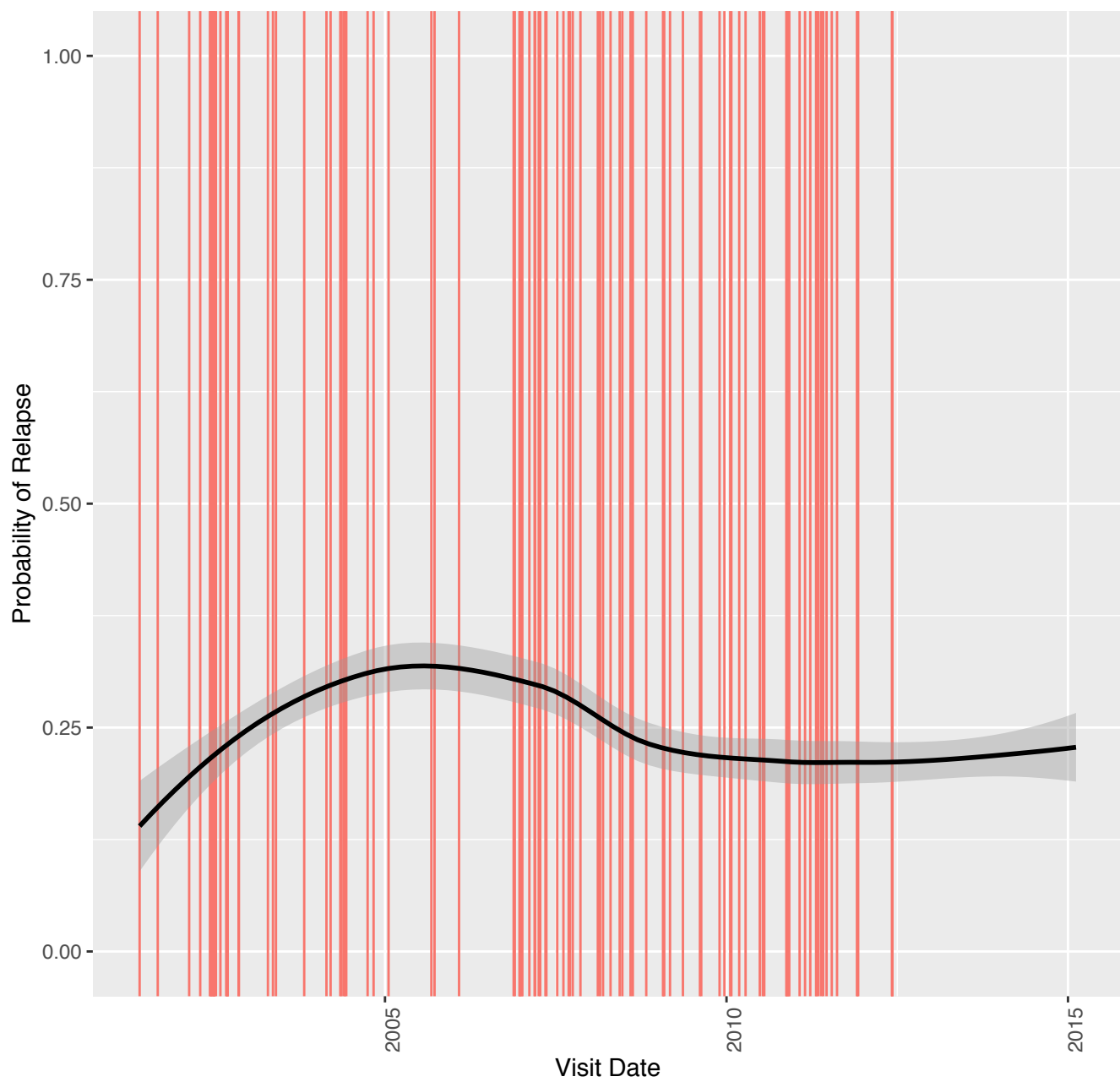

Patient ID: BWH-489381



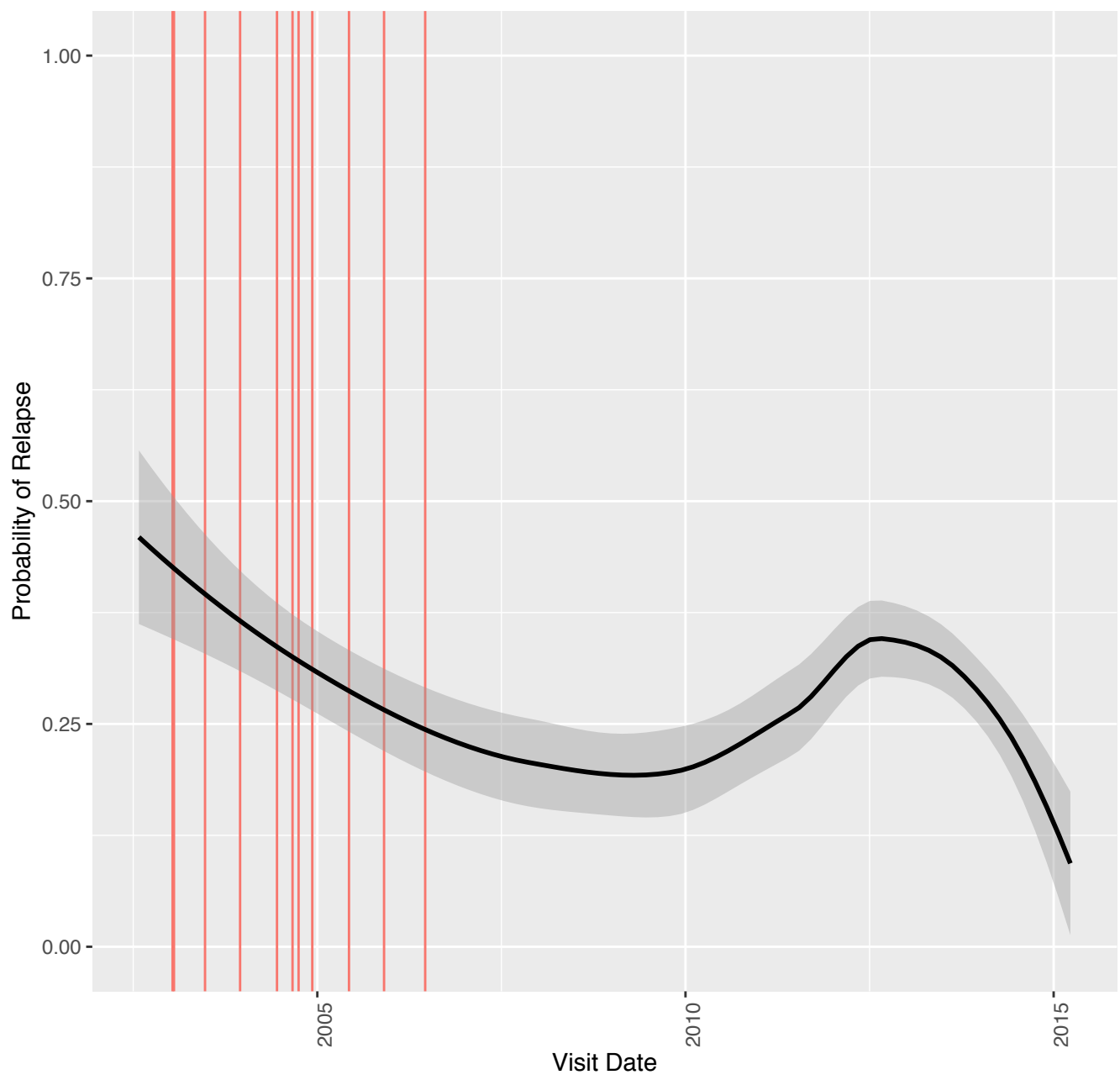

Patient ID: BWH-489557



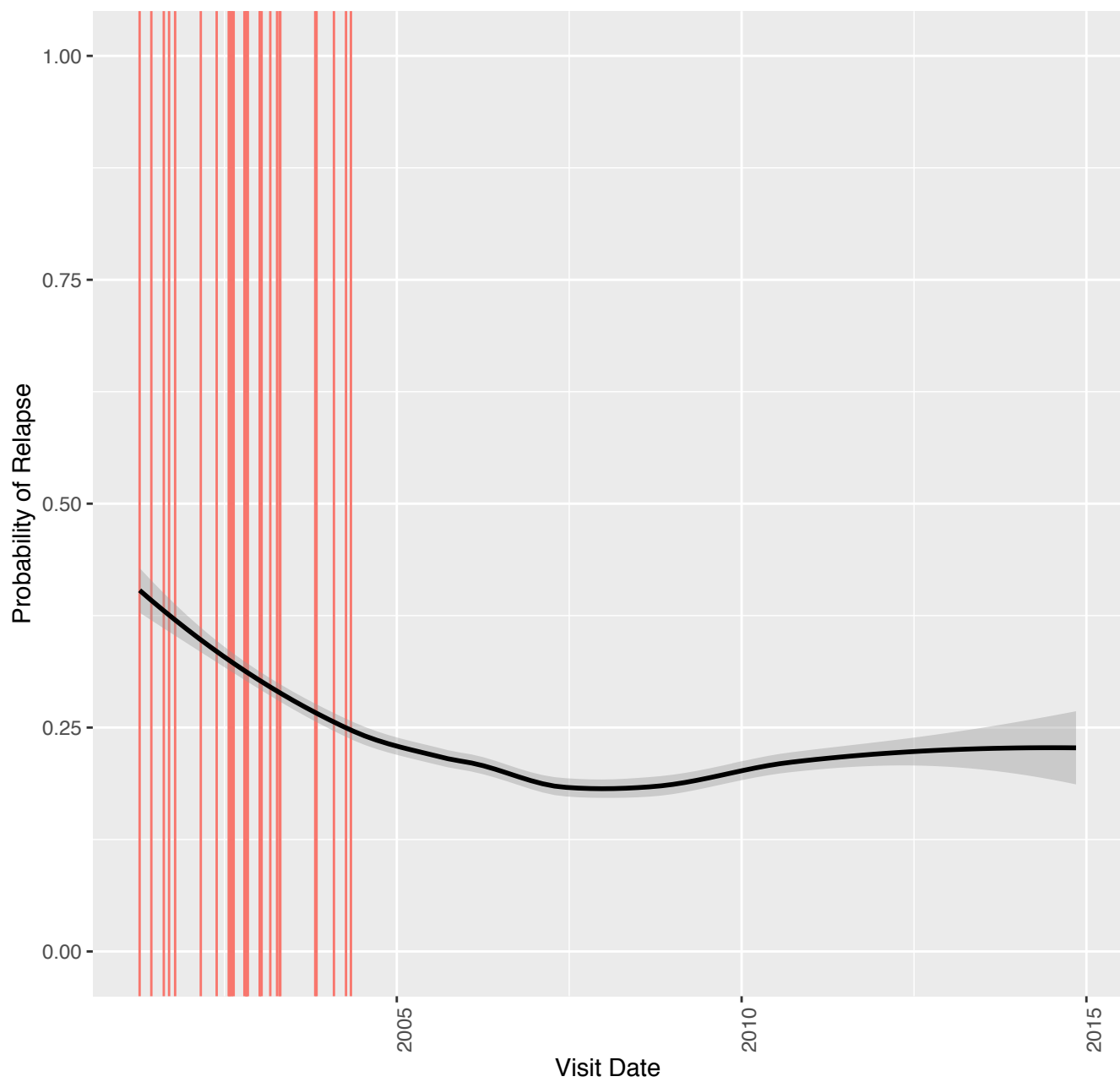

Patient ID: BWH-489627



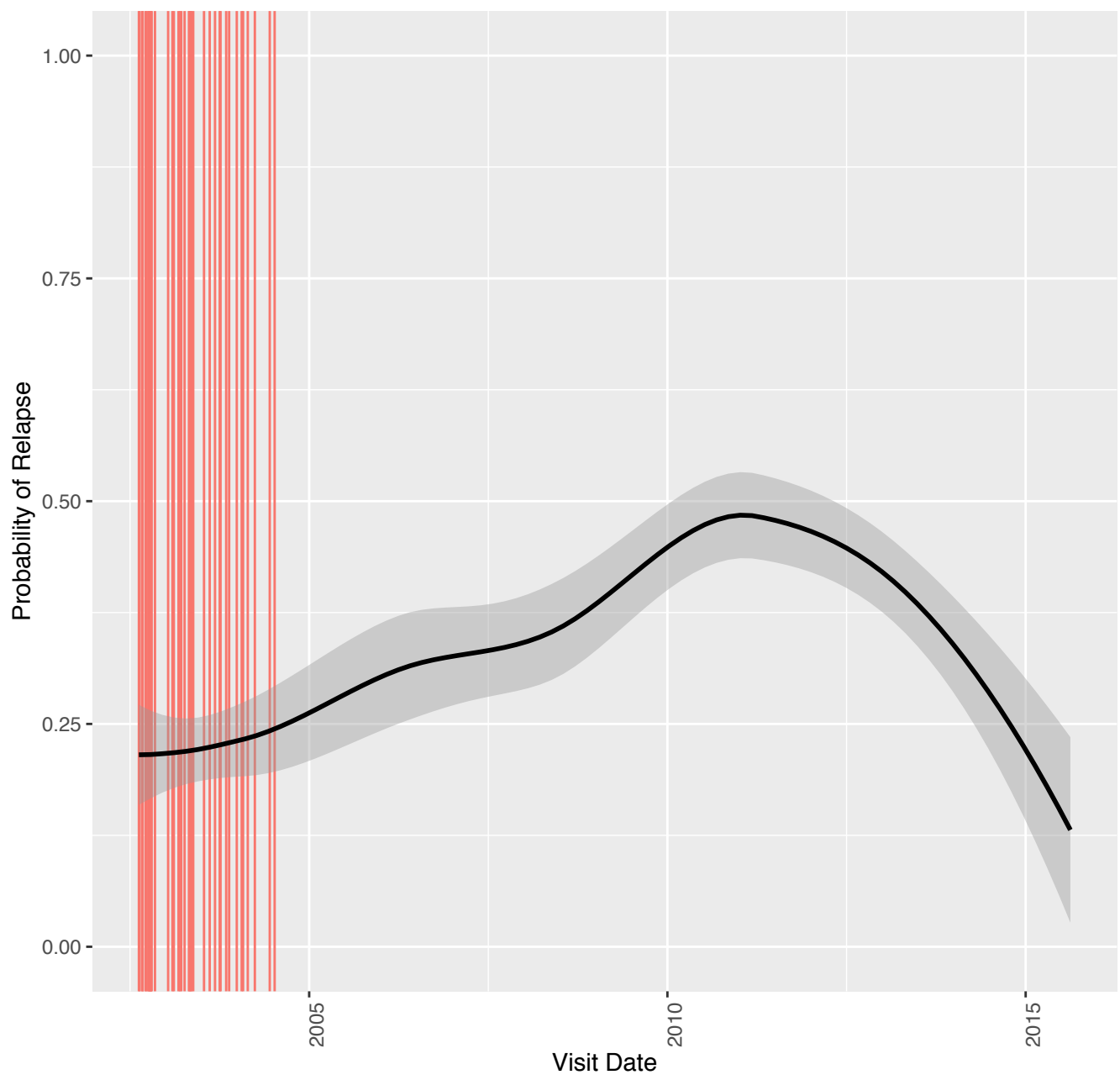

Patient ID: BWH-489808



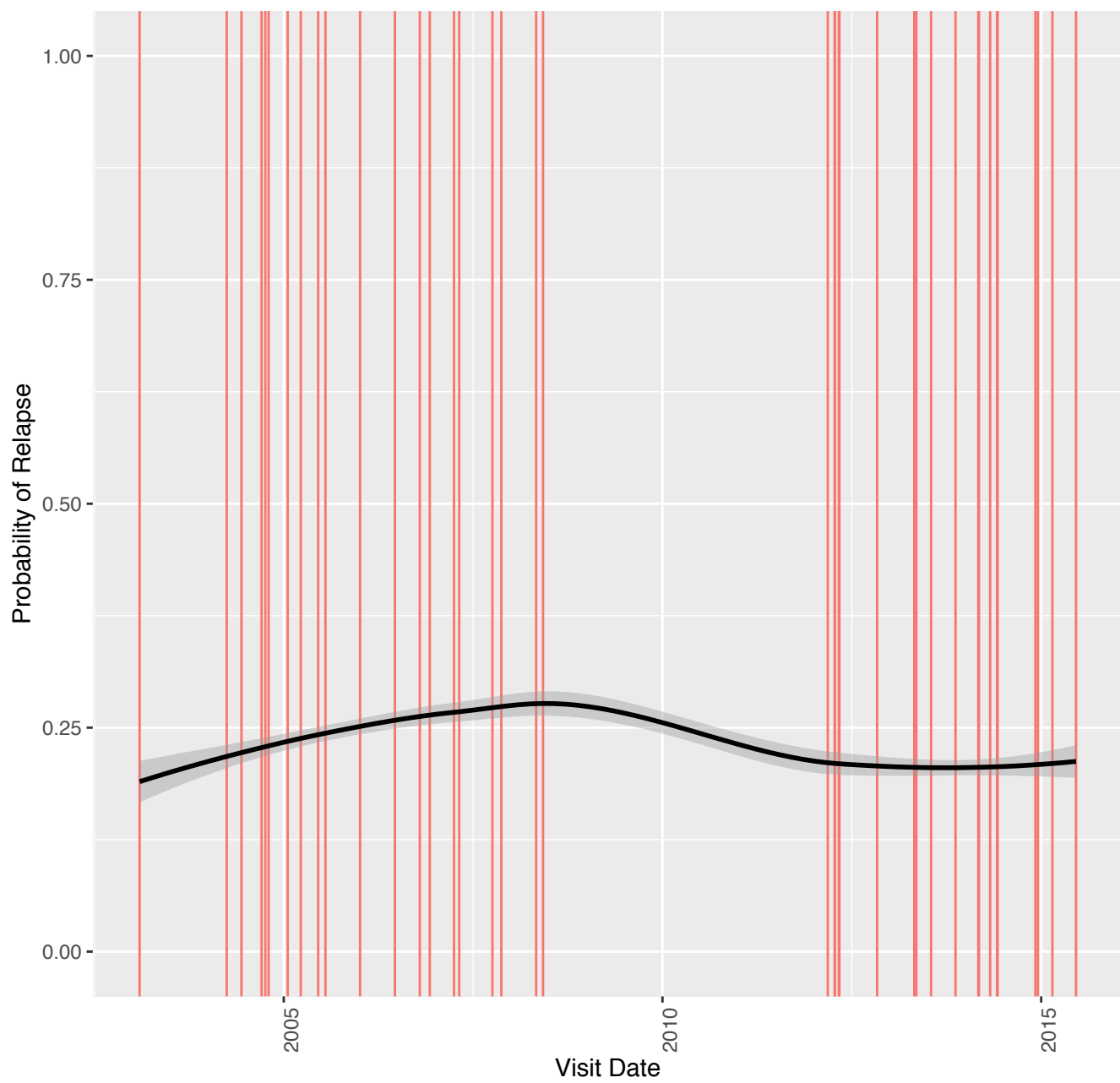

Patient ID: BWH-489934



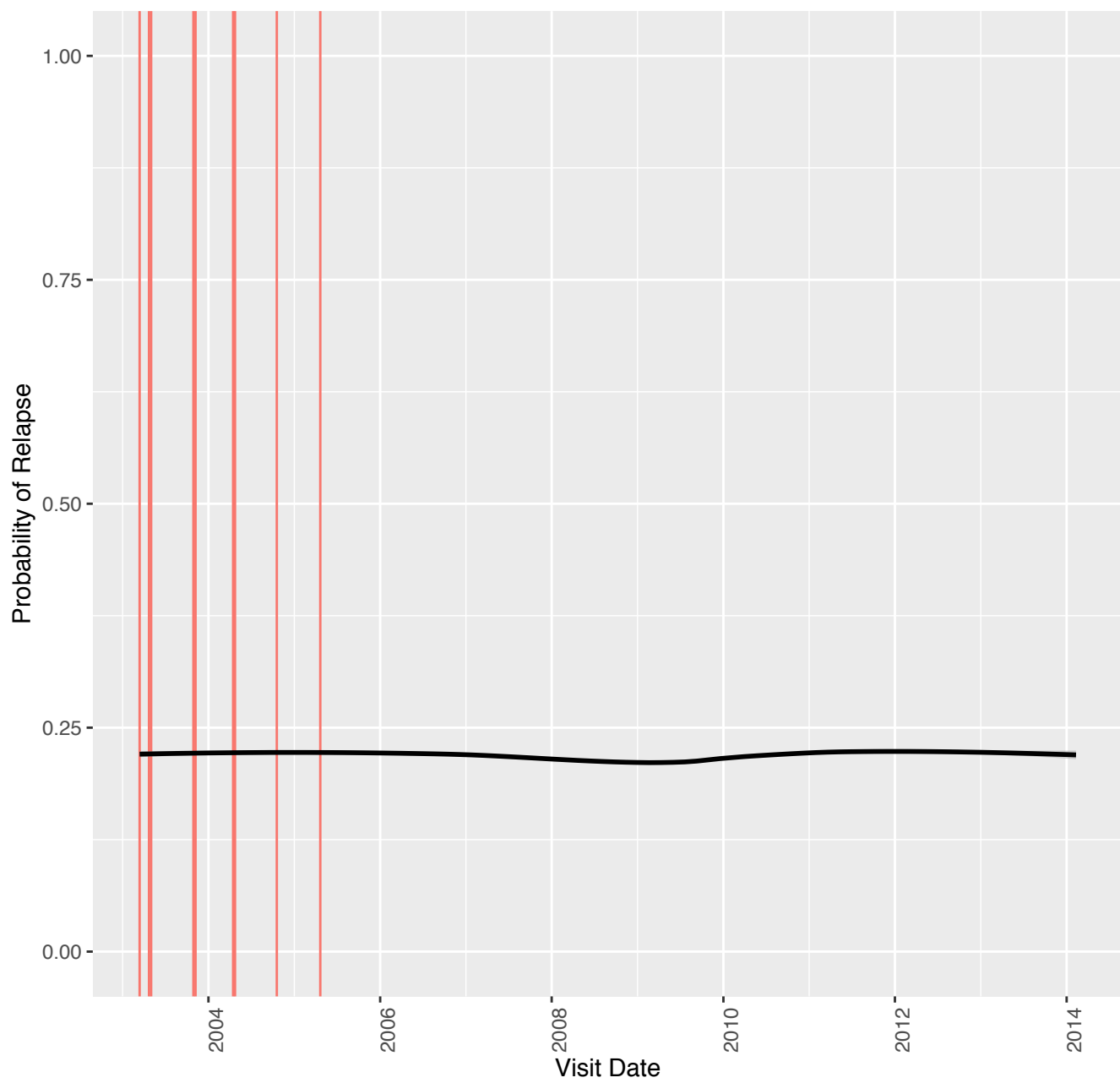

Patient ID: BWH-489941



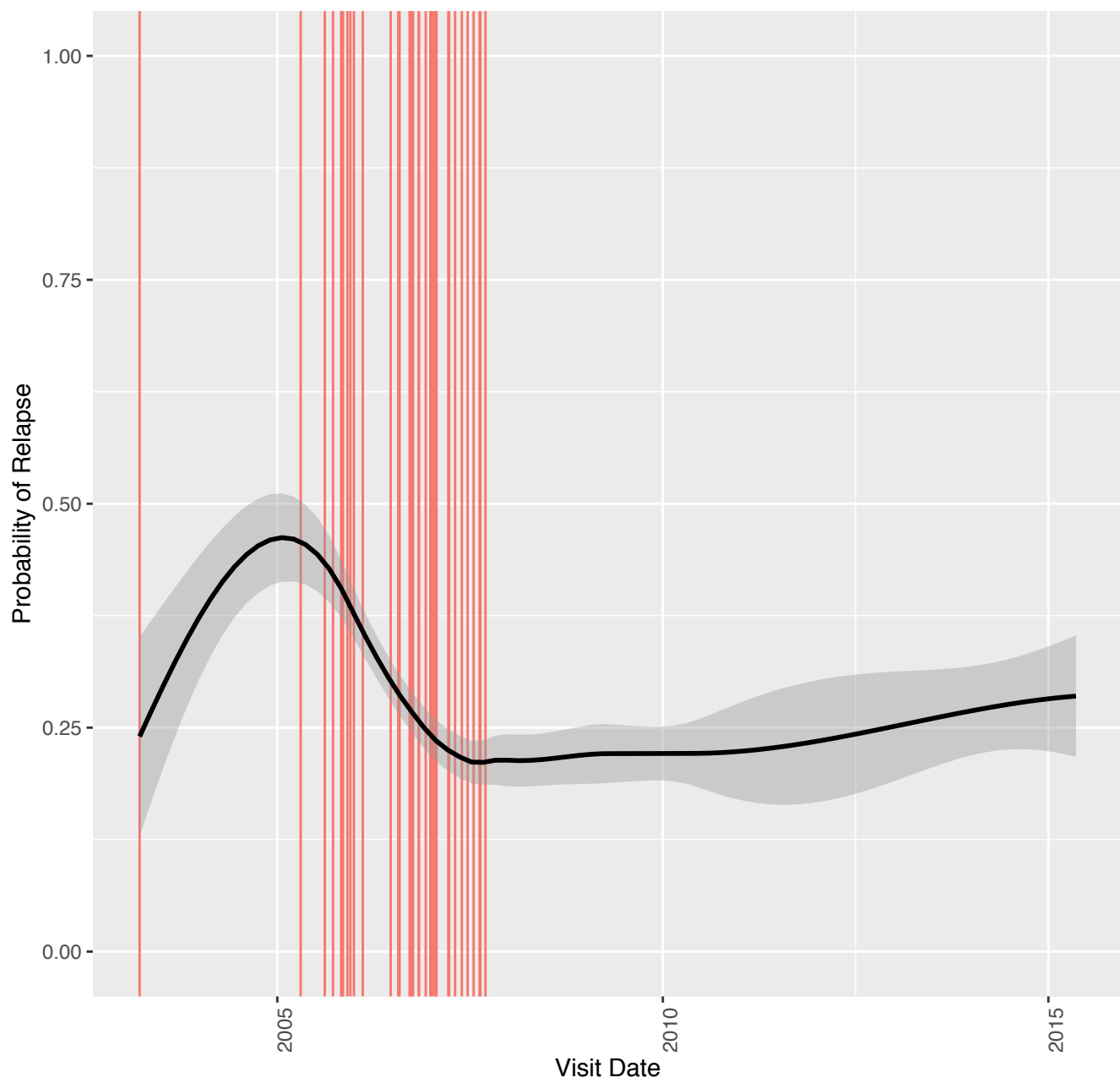

Patient ID: BWH-489968



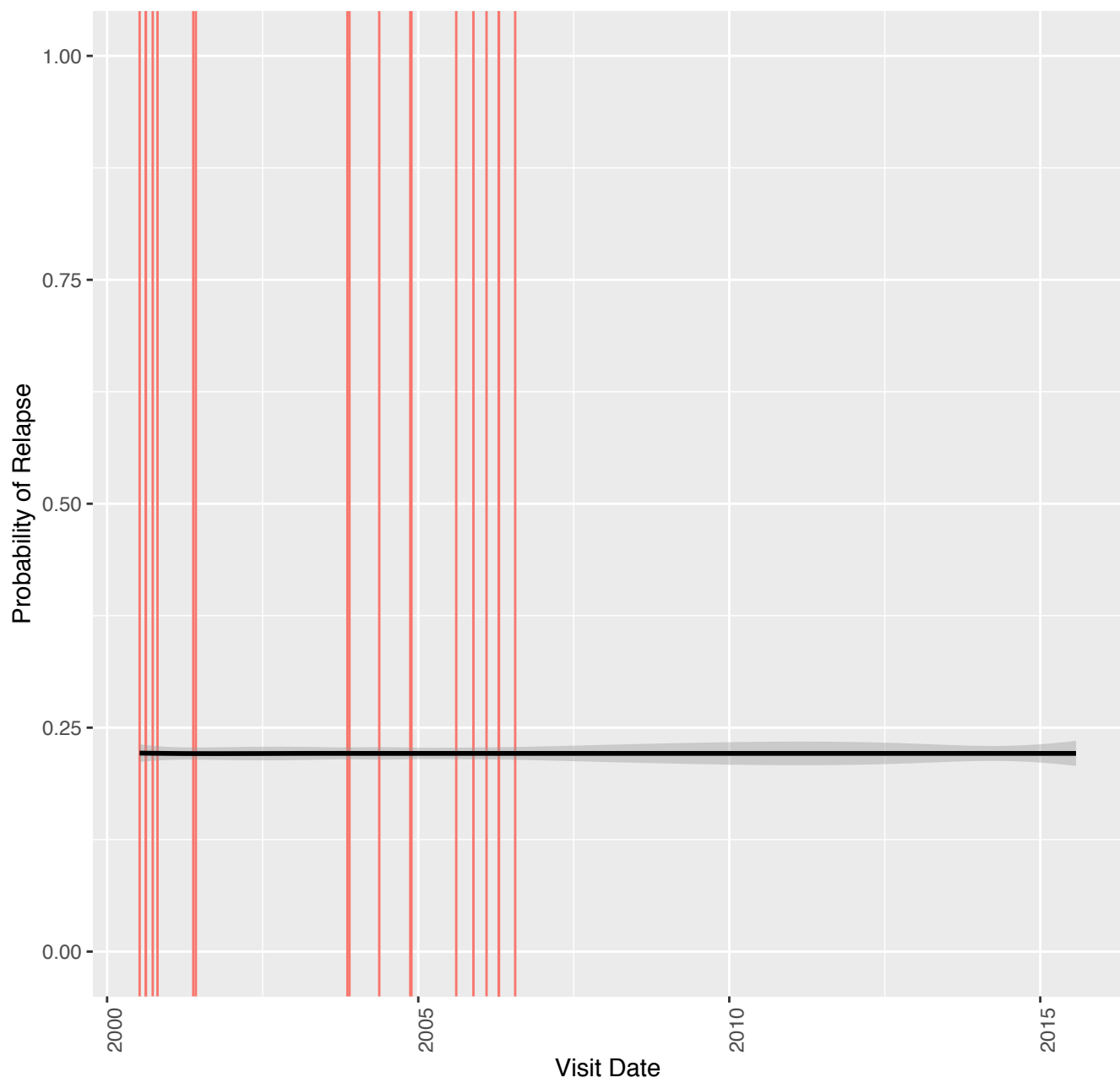

Patient ID: BWH-489969



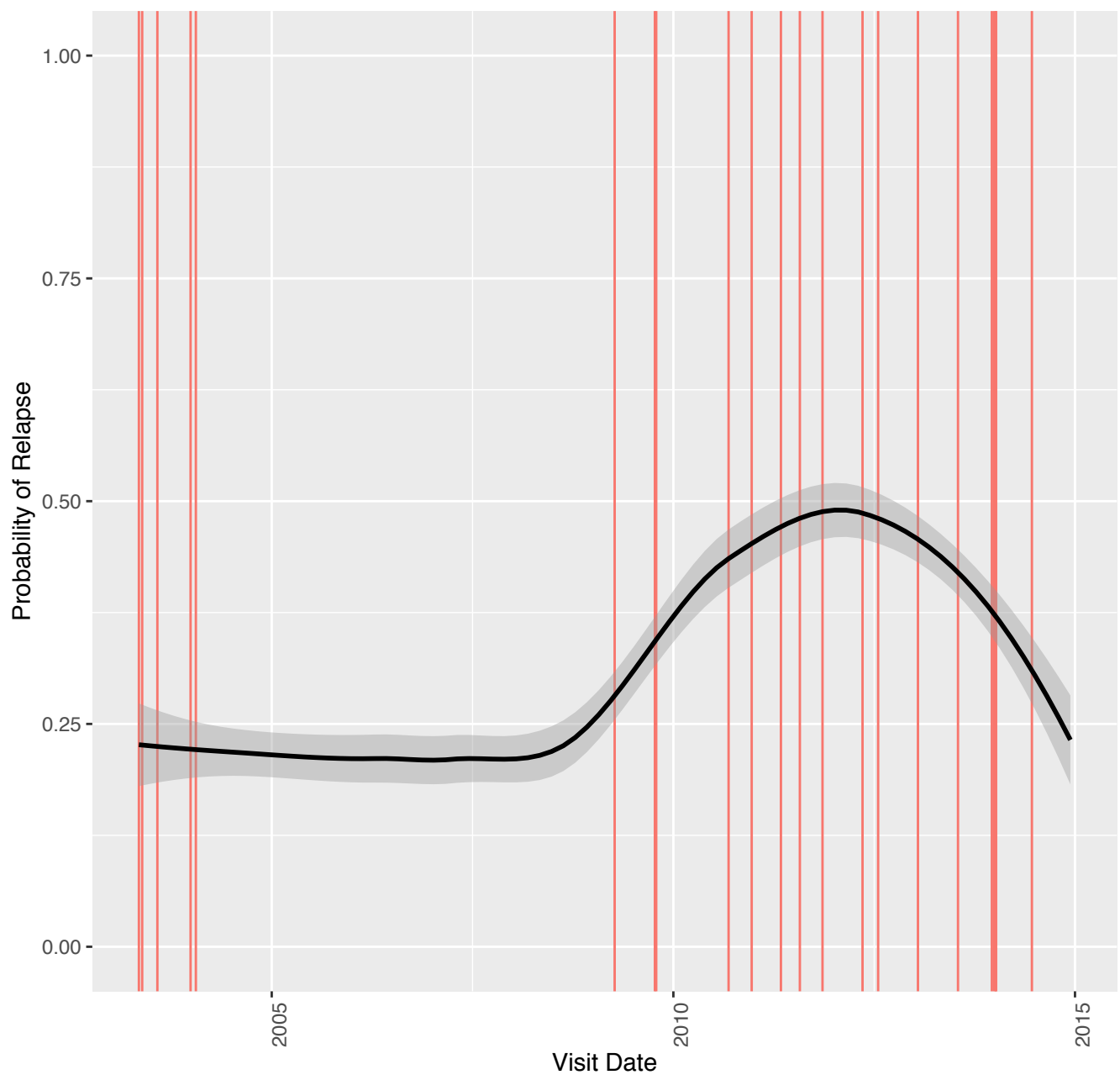

Patient ID: BWH-489994



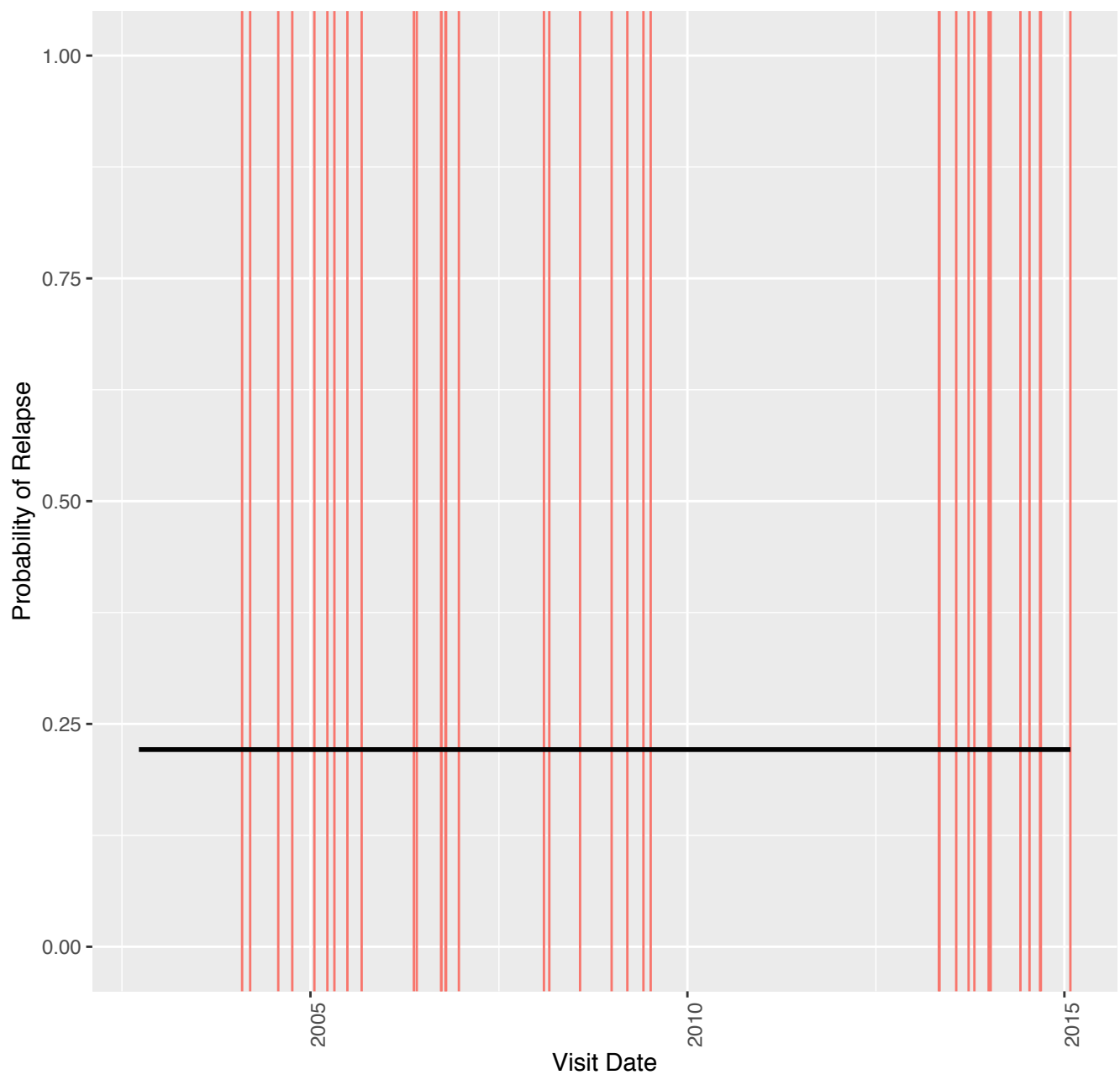

Patient ID: BWH-490084



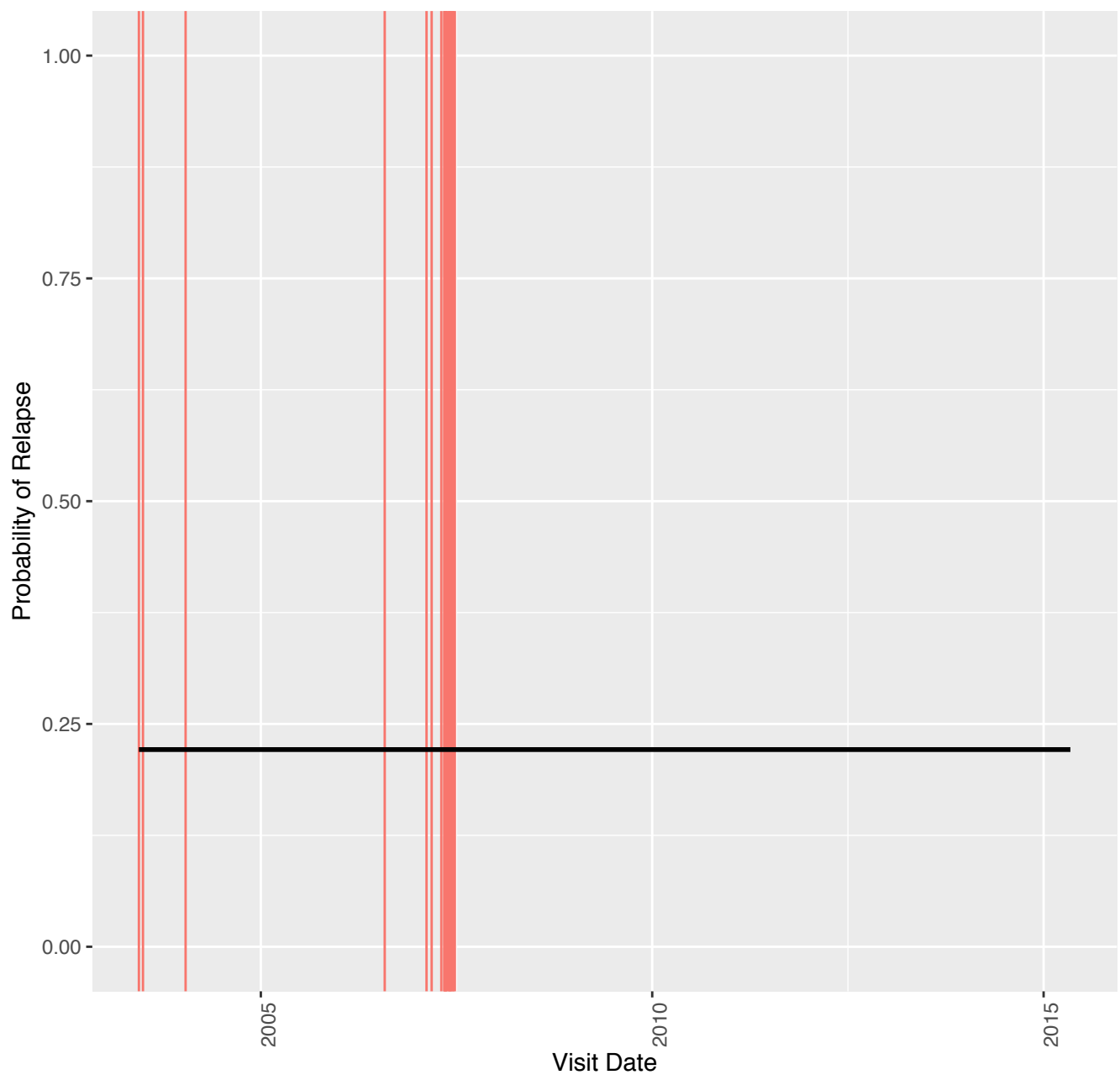

Patient ID: BWH-490113



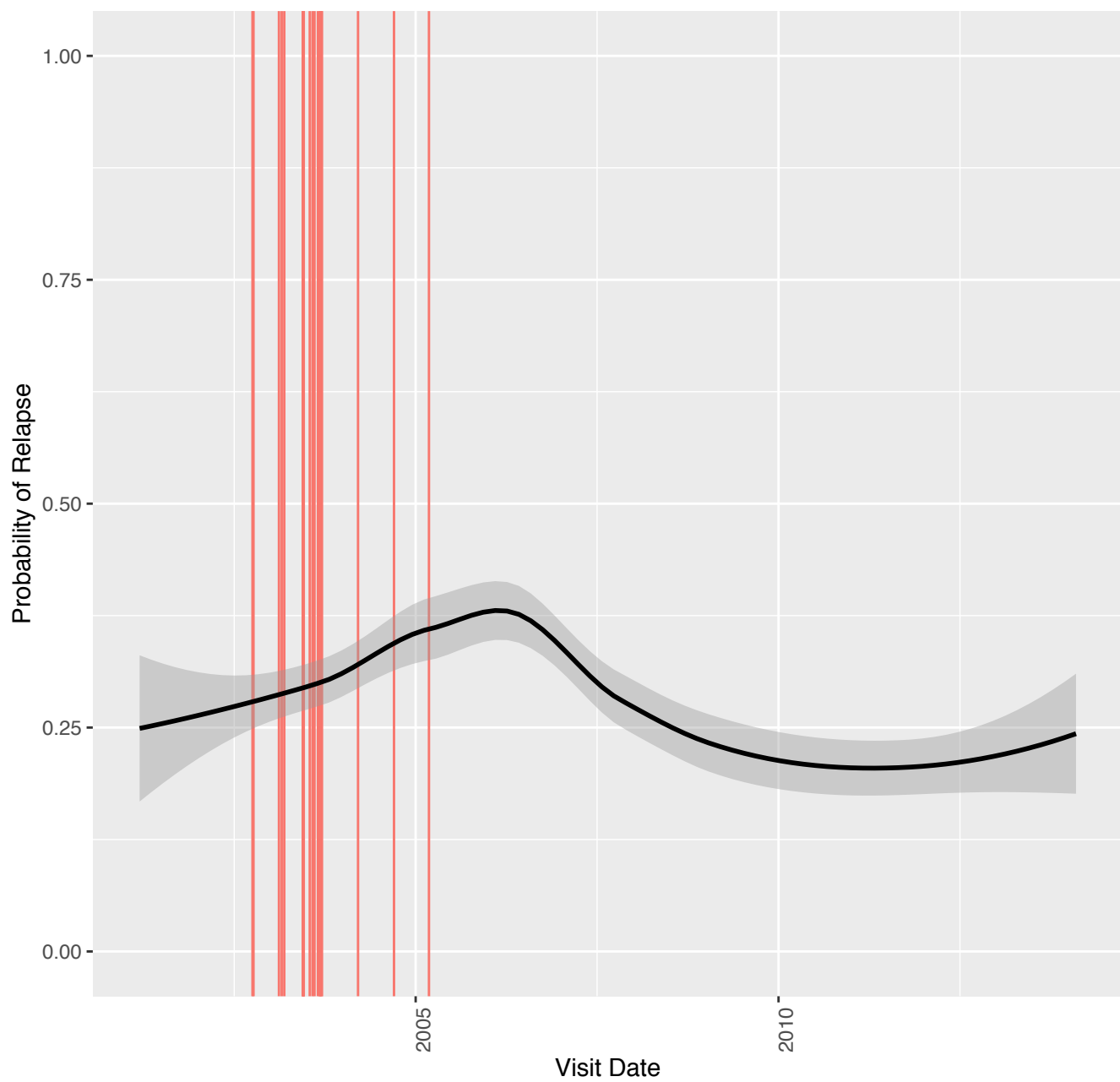

Patient ID: BWH-490238



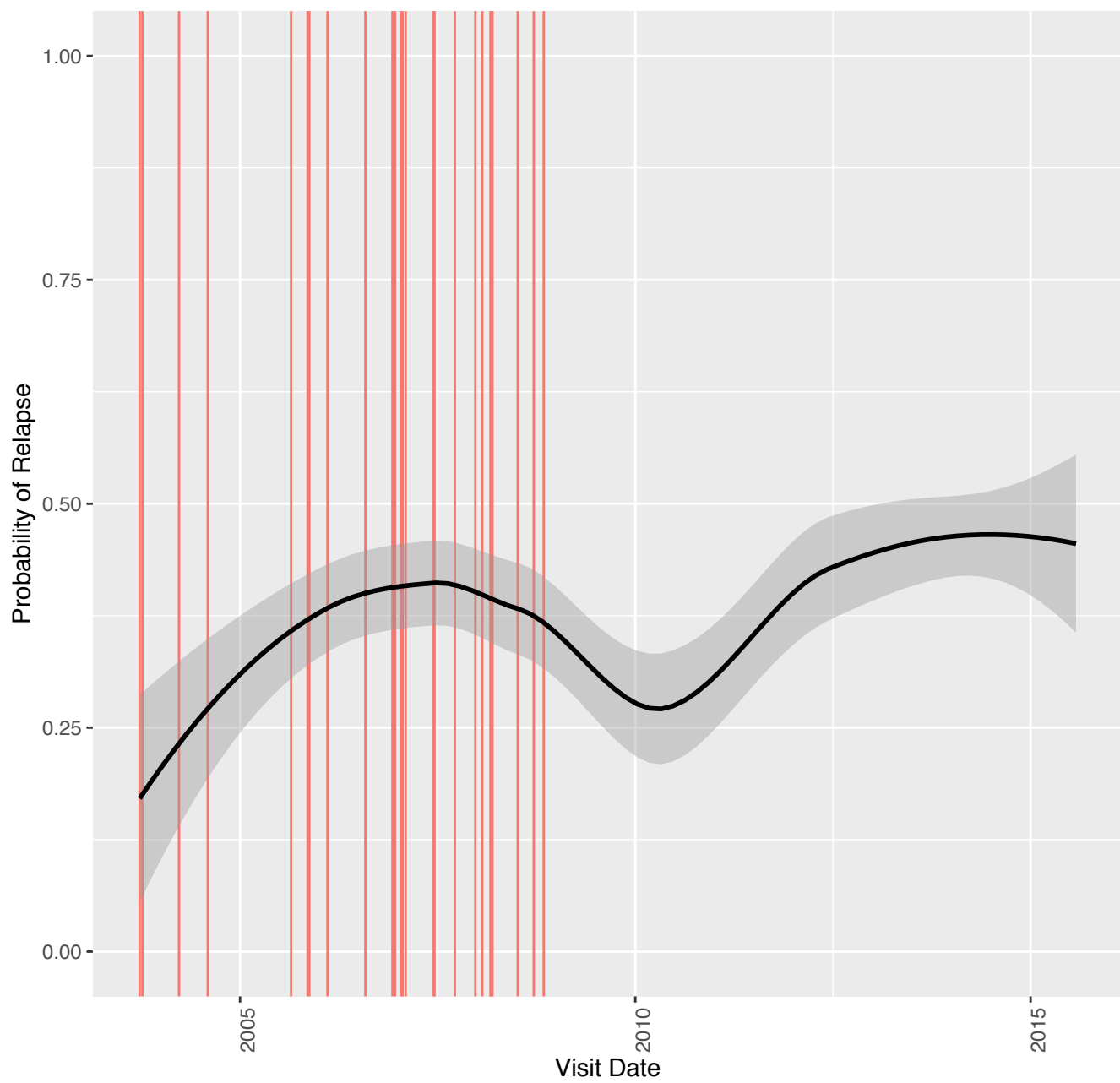

Patient ID: BWH-490320



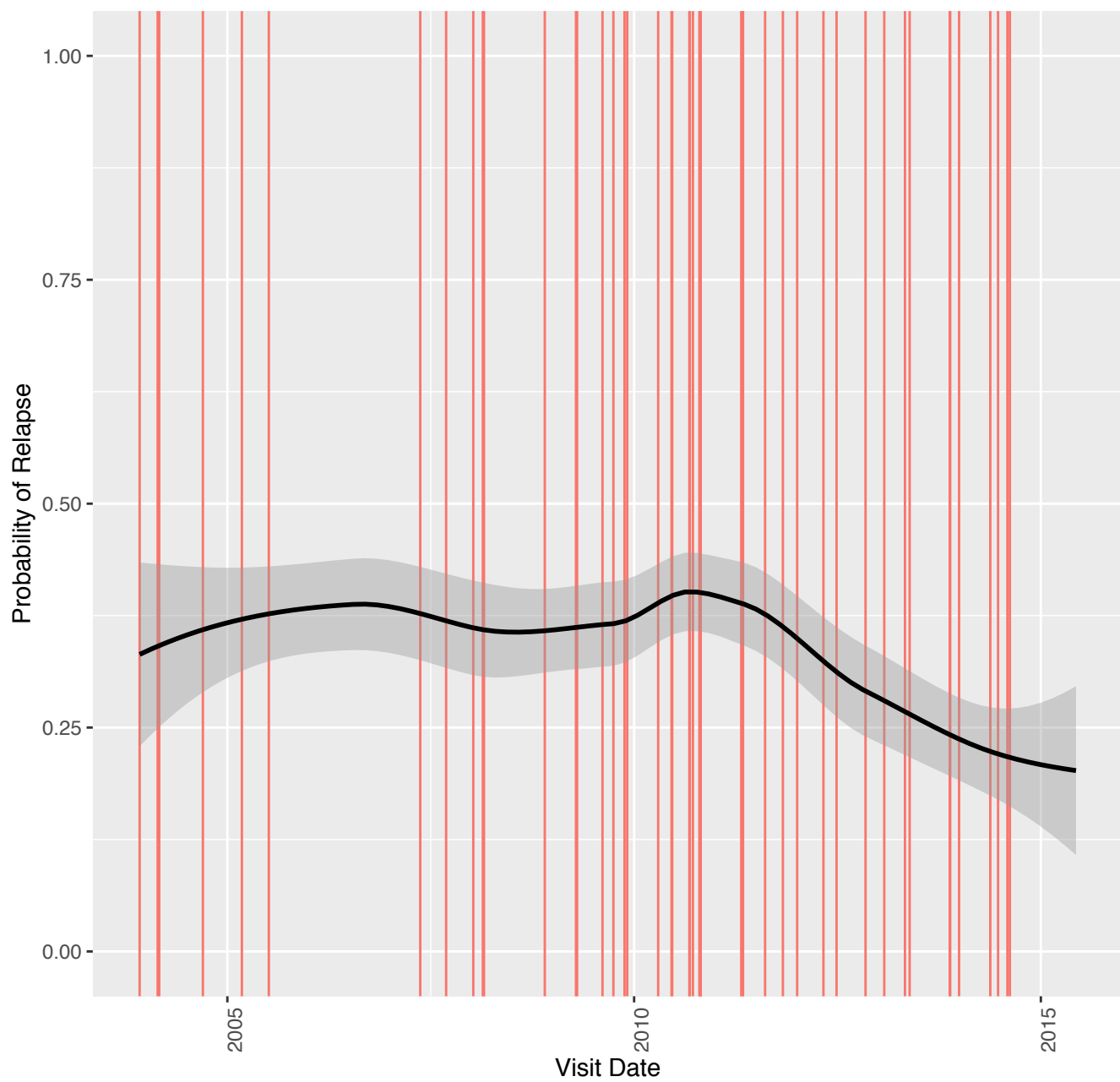

Patient ID: BWH-490370



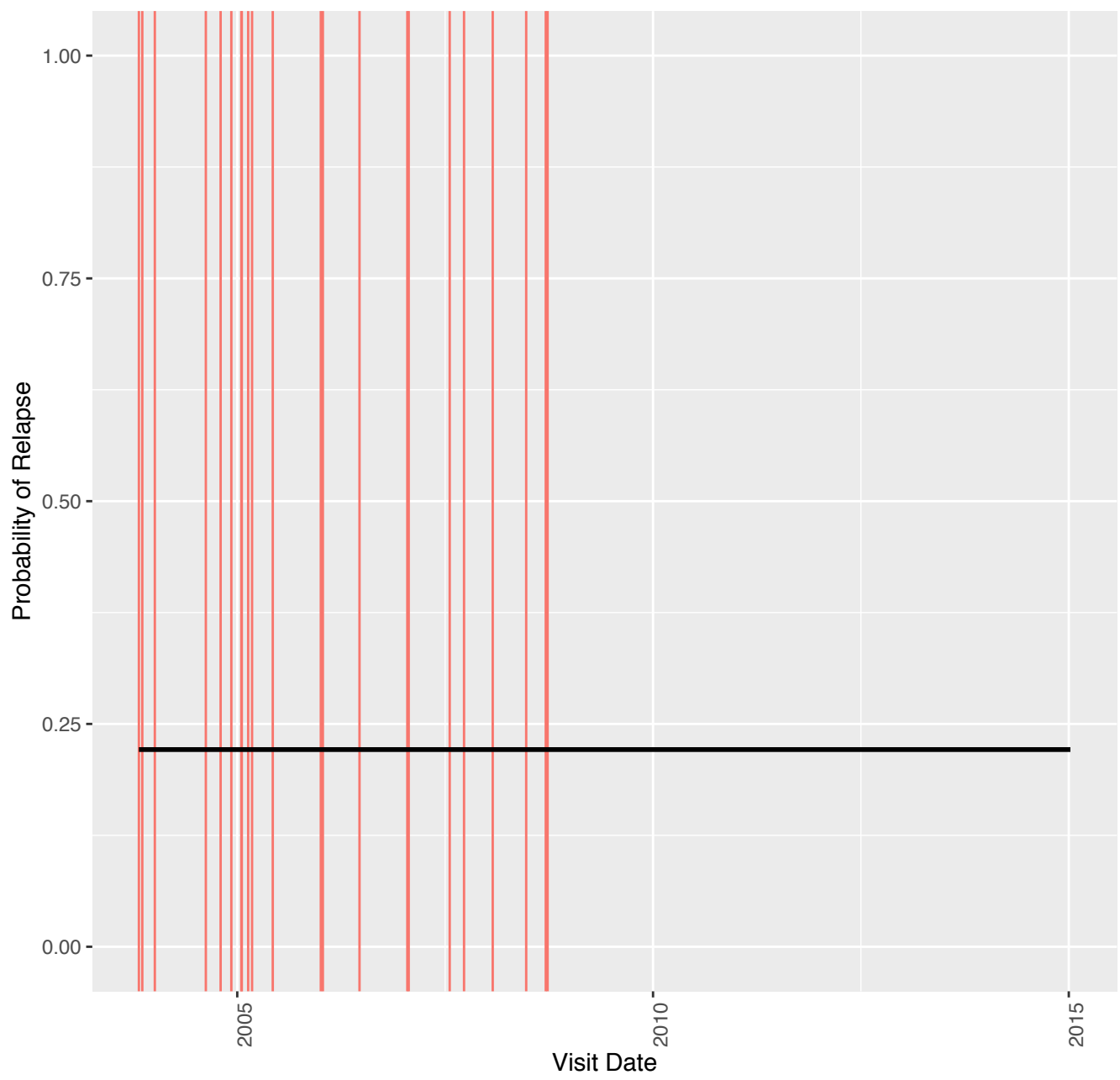

Patient ID: BWH-490374



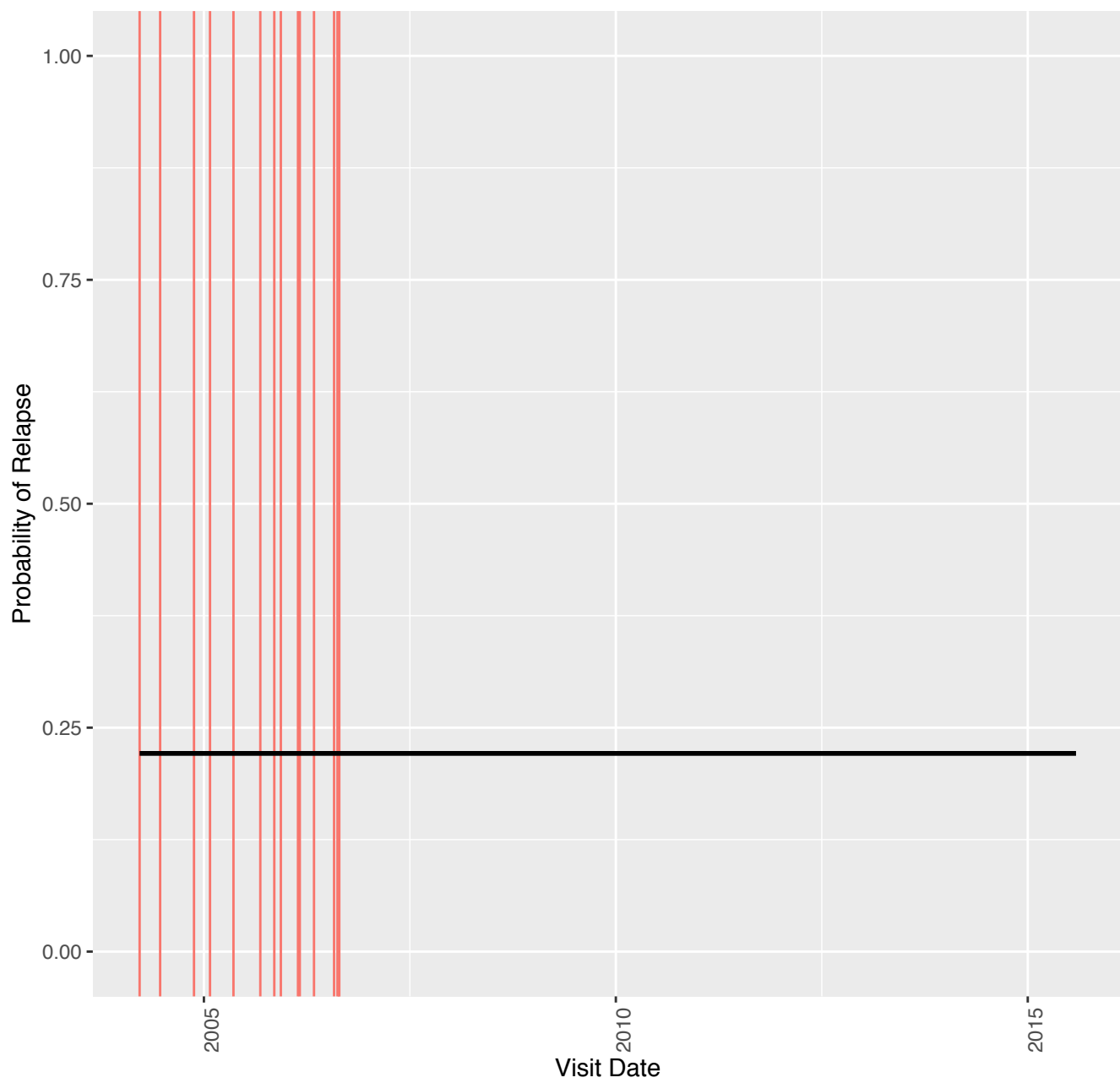

Patient ID: BWH-490393



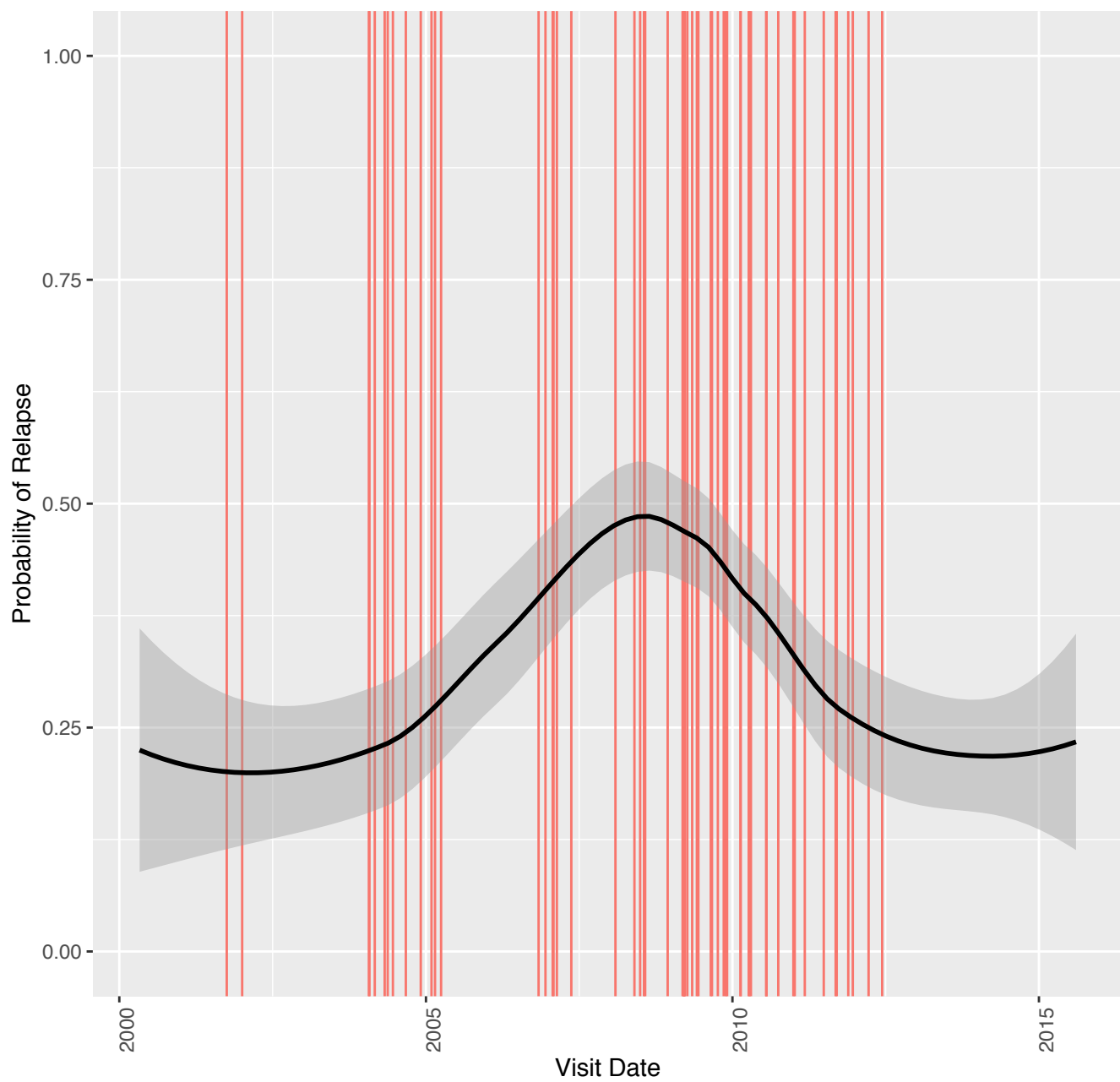

Patient ID: BWH-490501



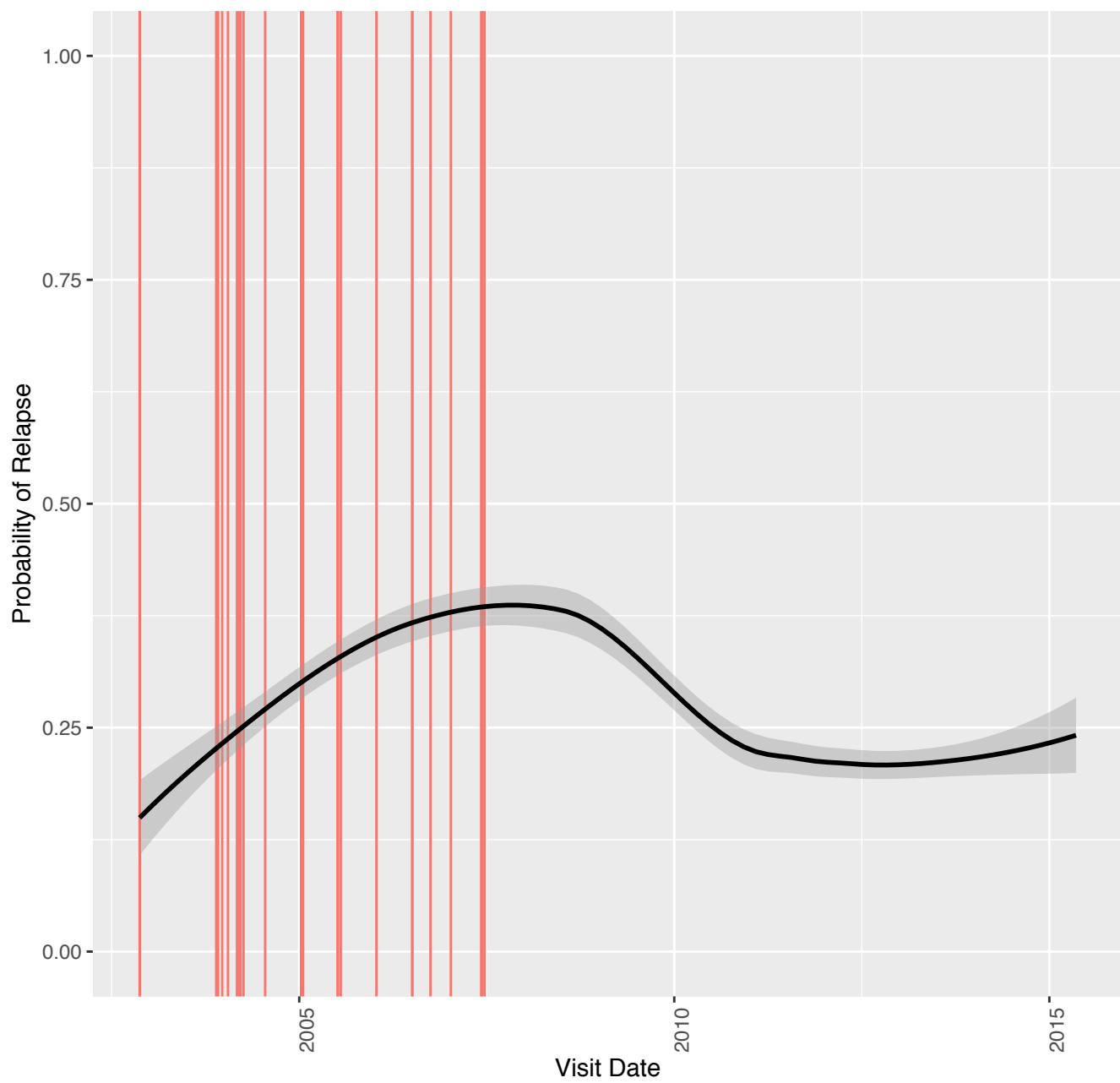

Patient ID: BWH-490654



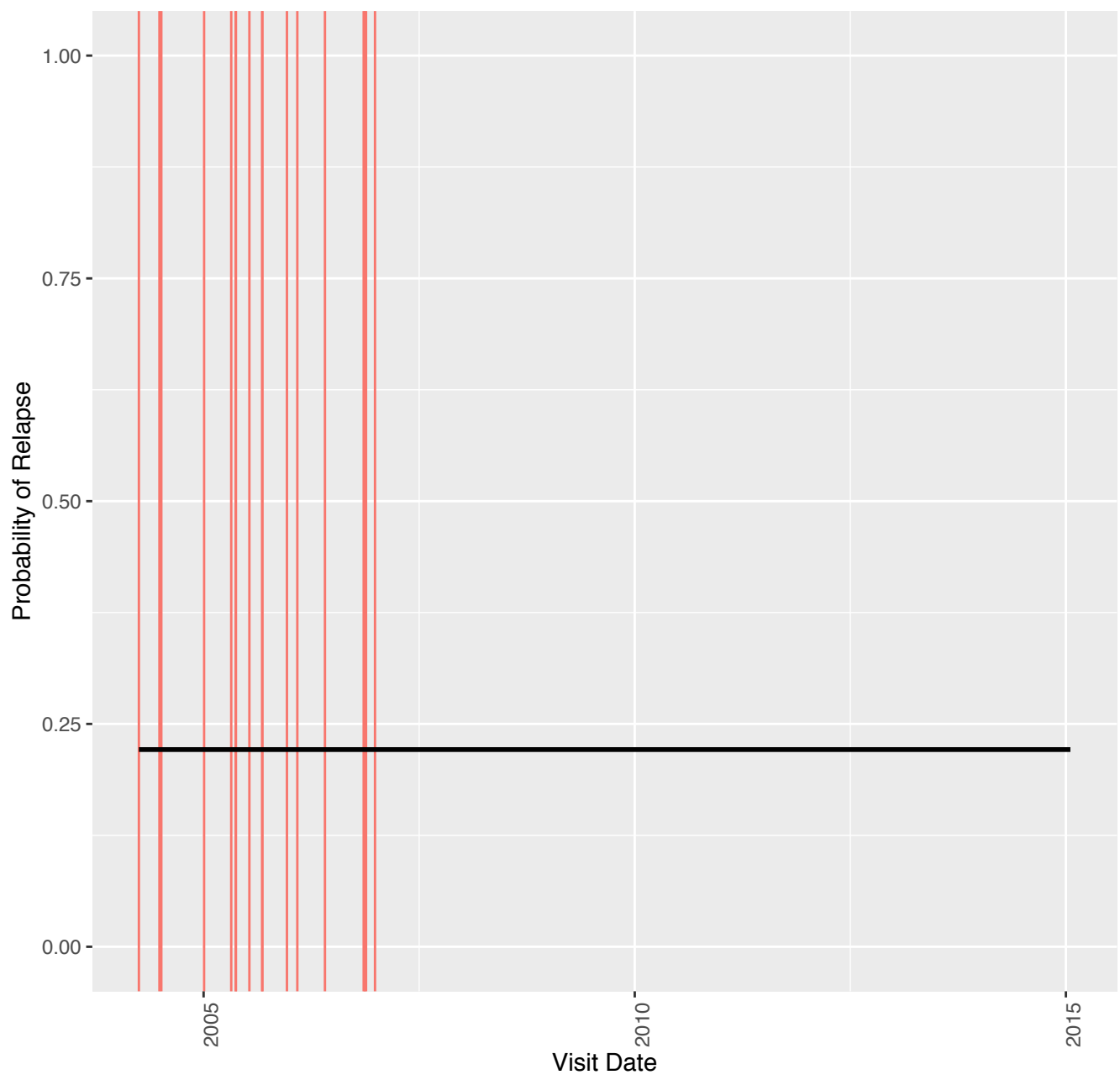

Patient ID: BWH-490734



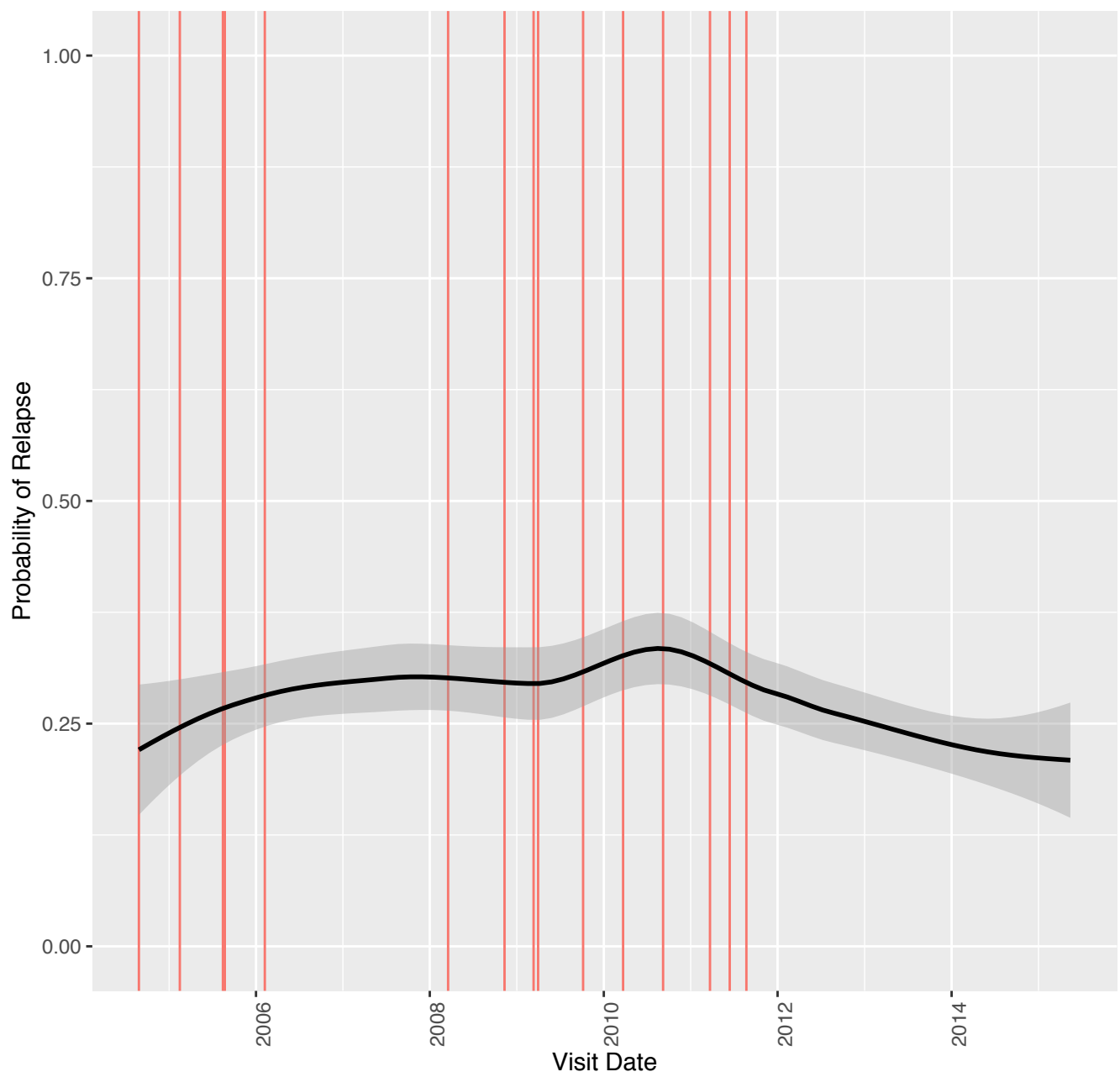

Patient ID: BWH-490775



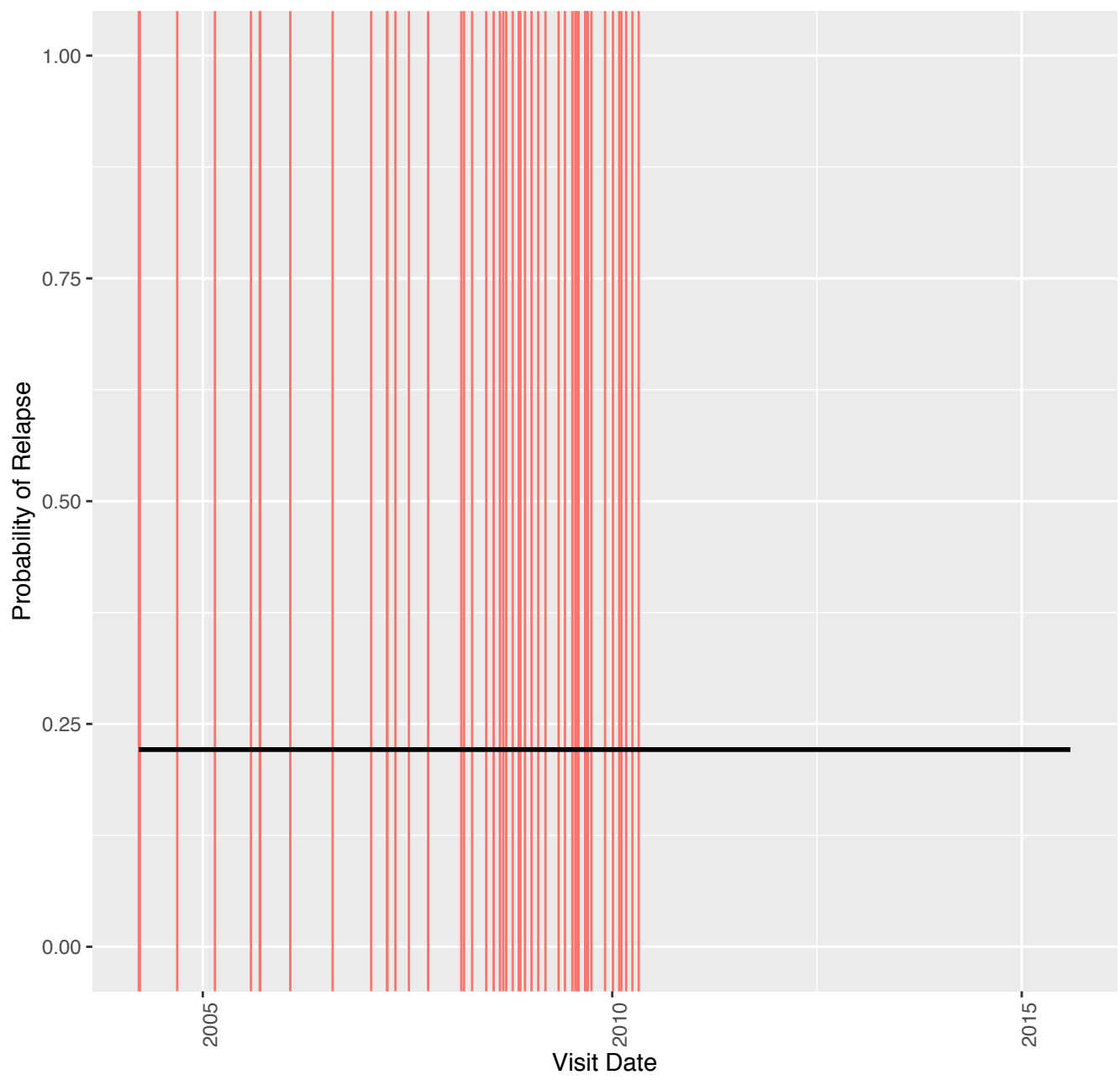

Patient ID: BWH-490830



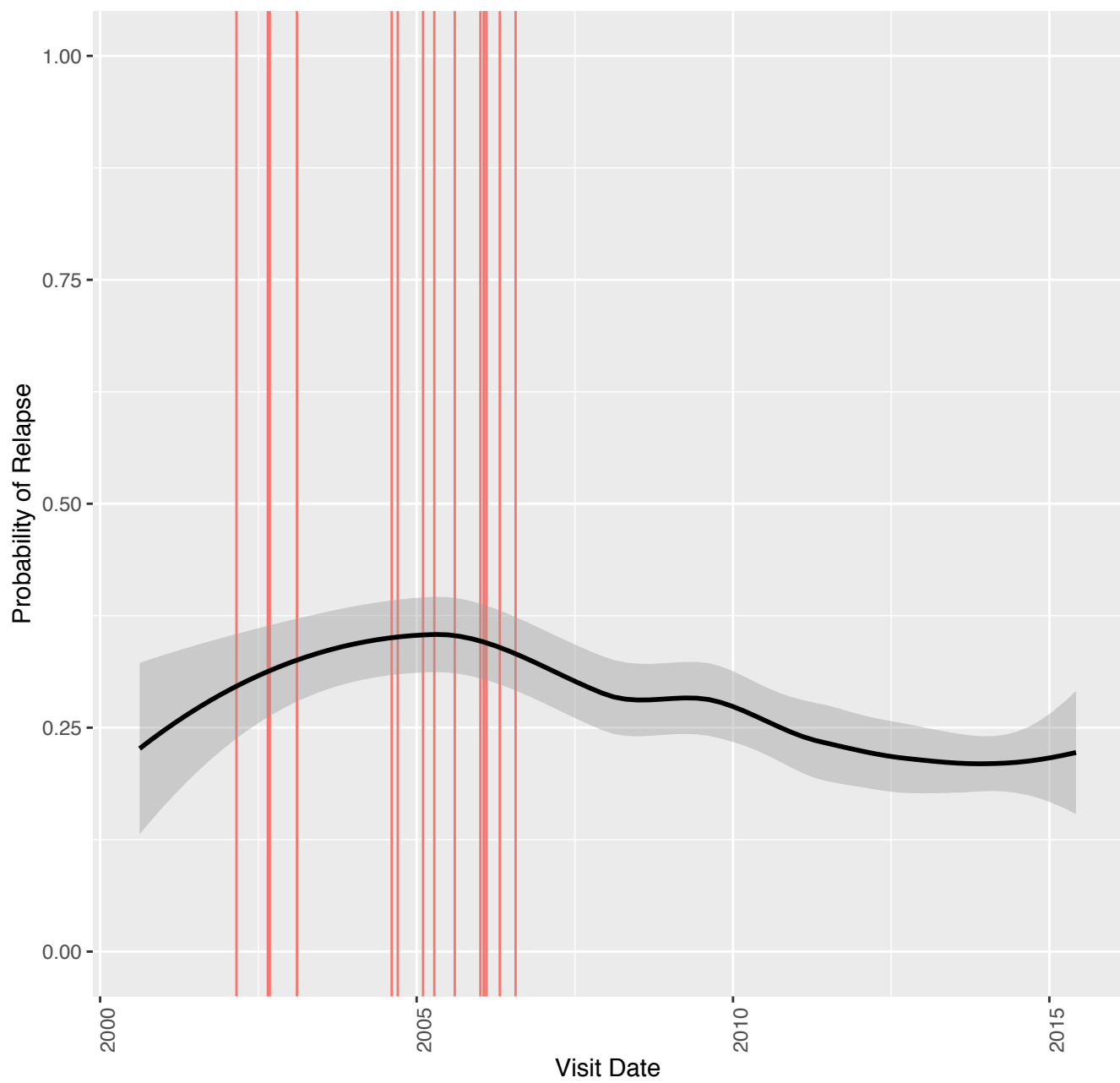

Patient ID: BWH-490932



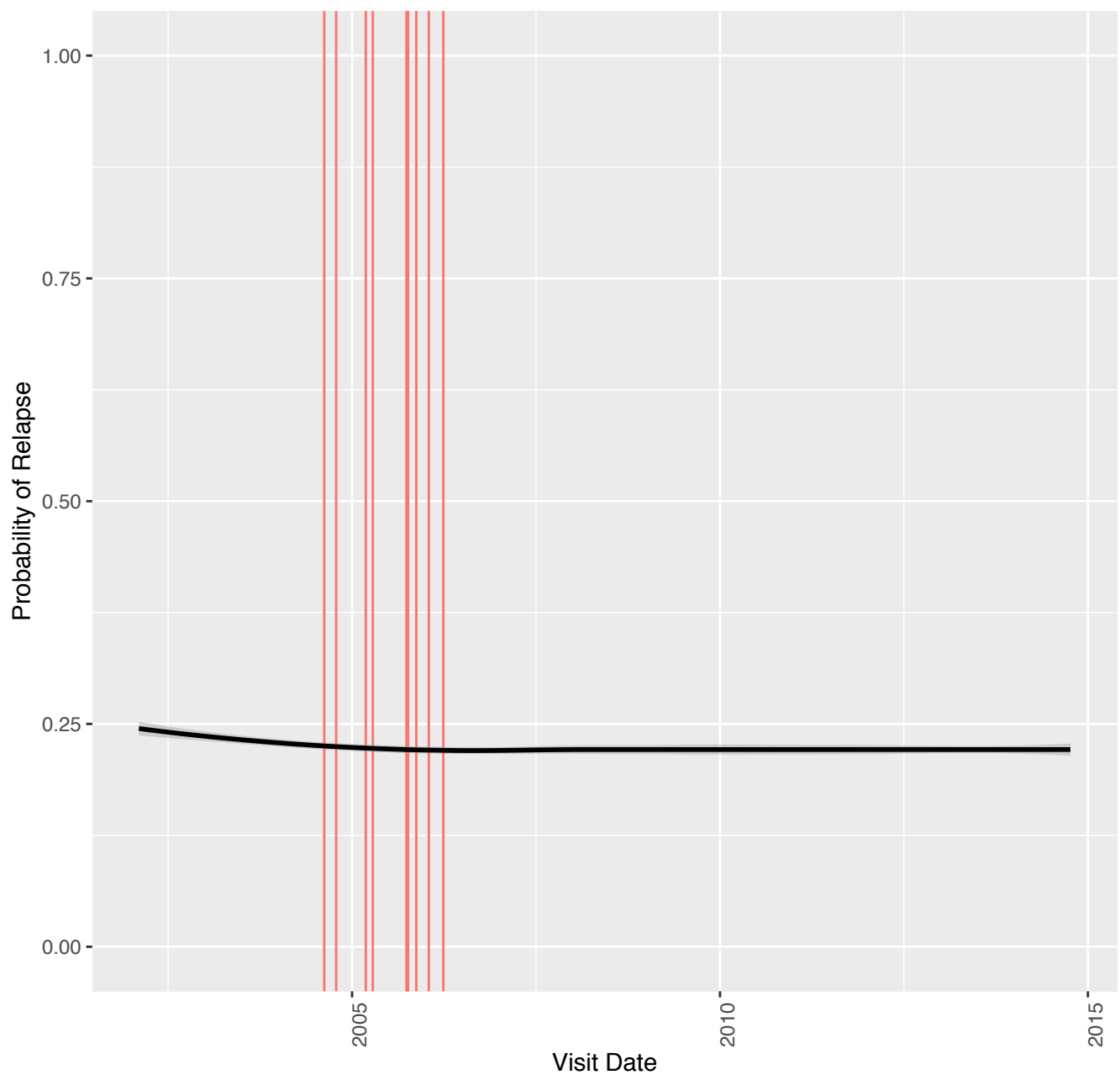

Patient ID: BWH-491072



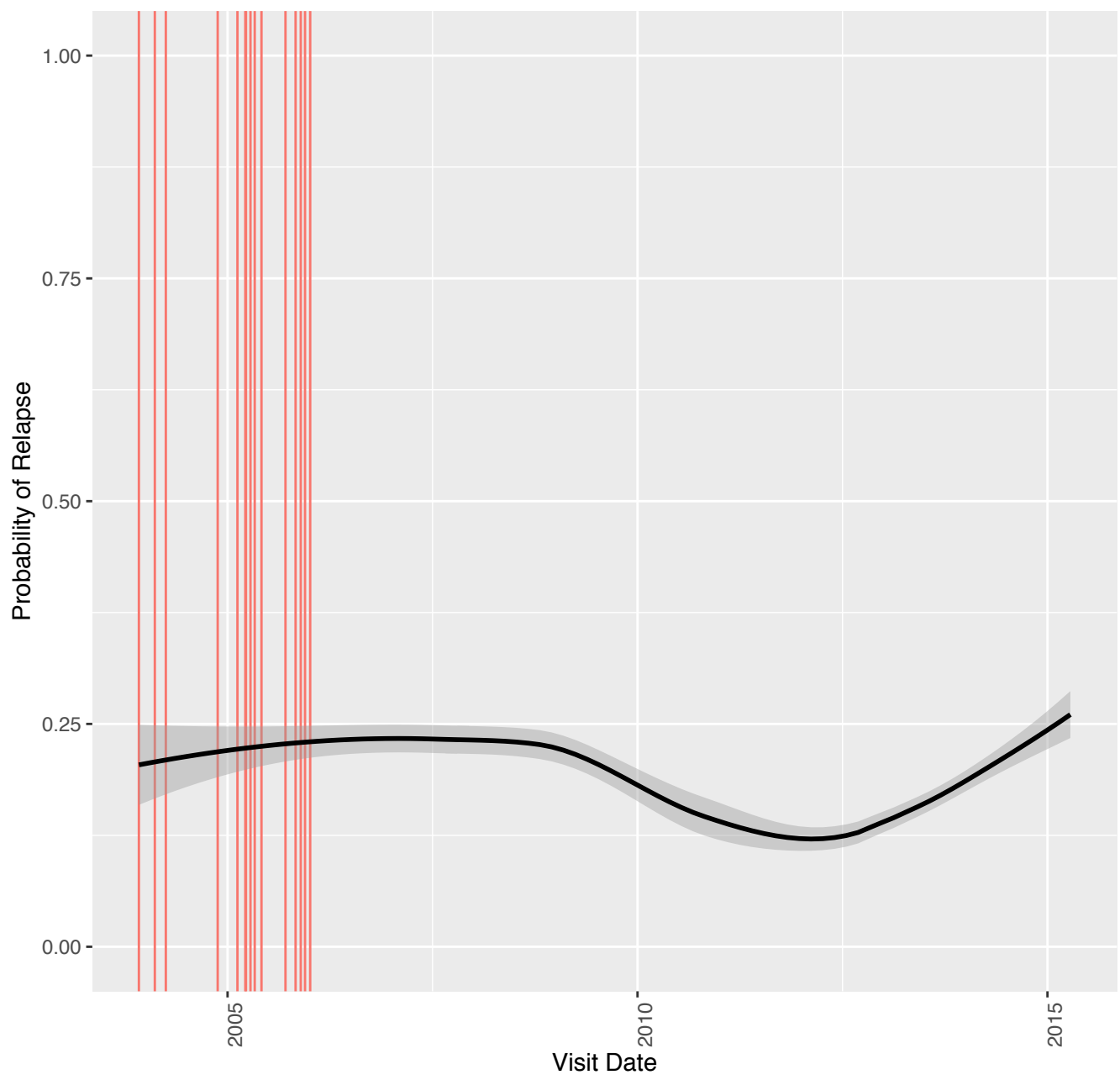

Patient ID: BWH-491133



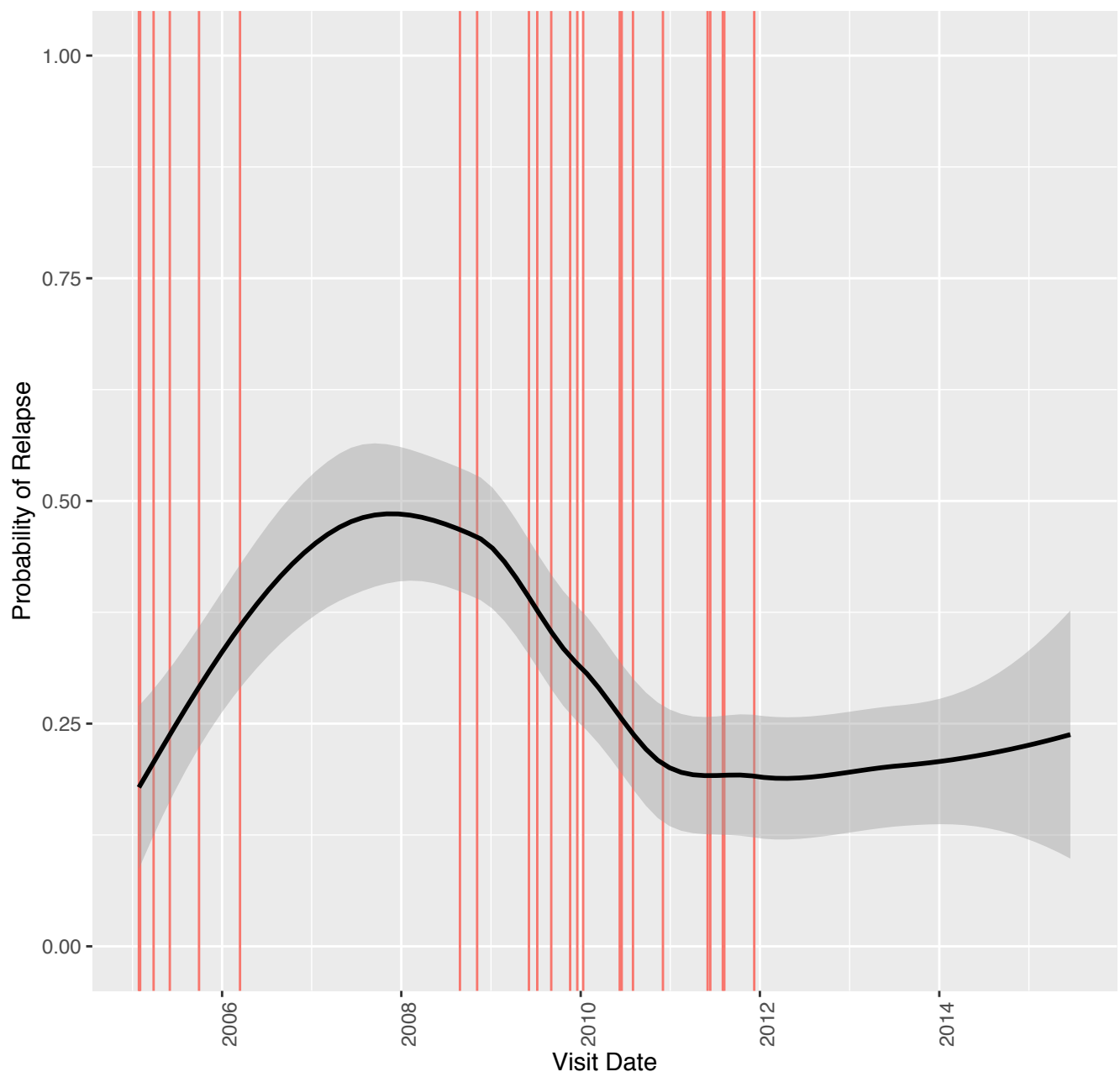

Patient ID: BWH-491190



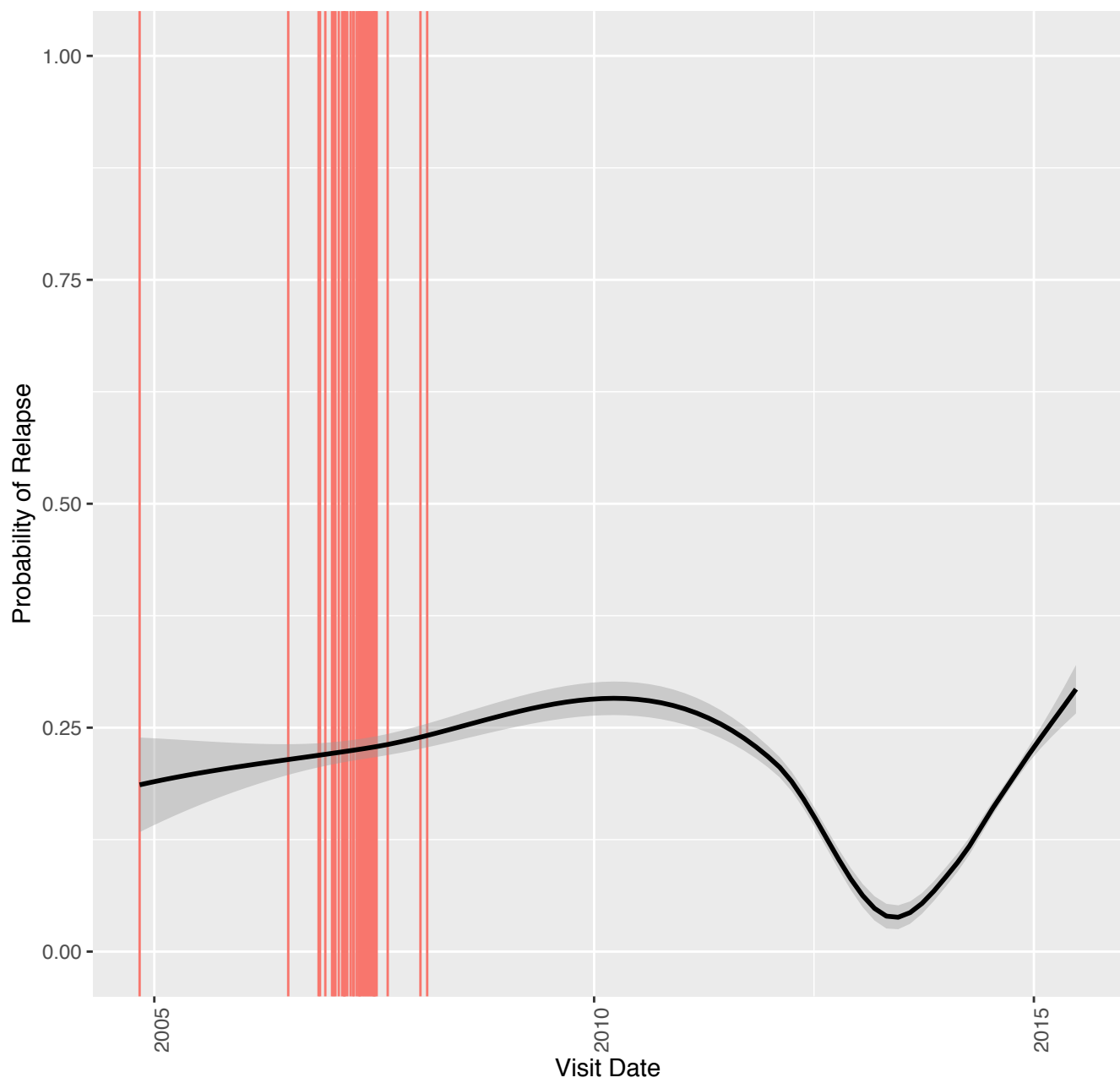

Patient ID: BWH-491628



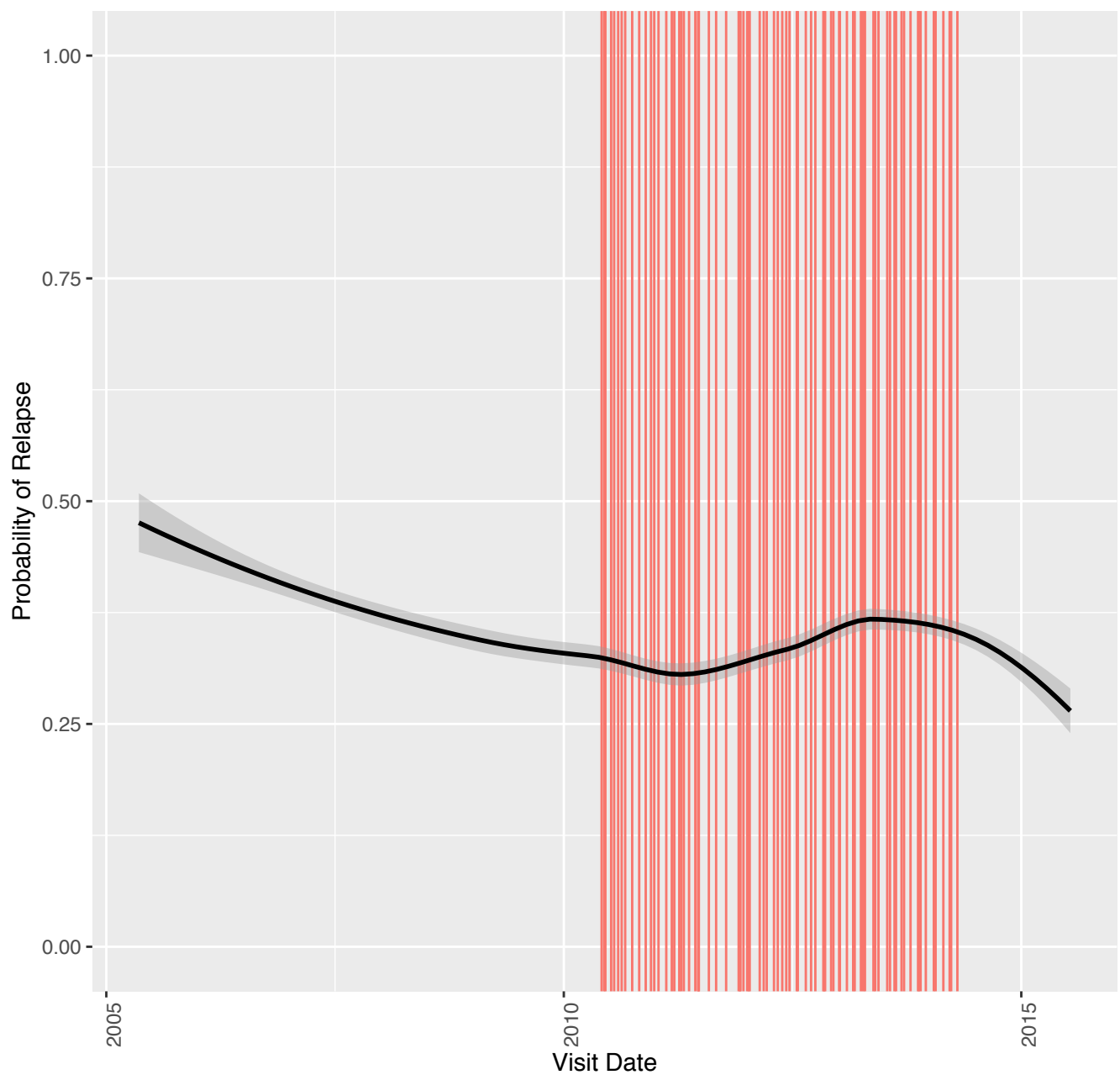

Patient ID: BWH-491631



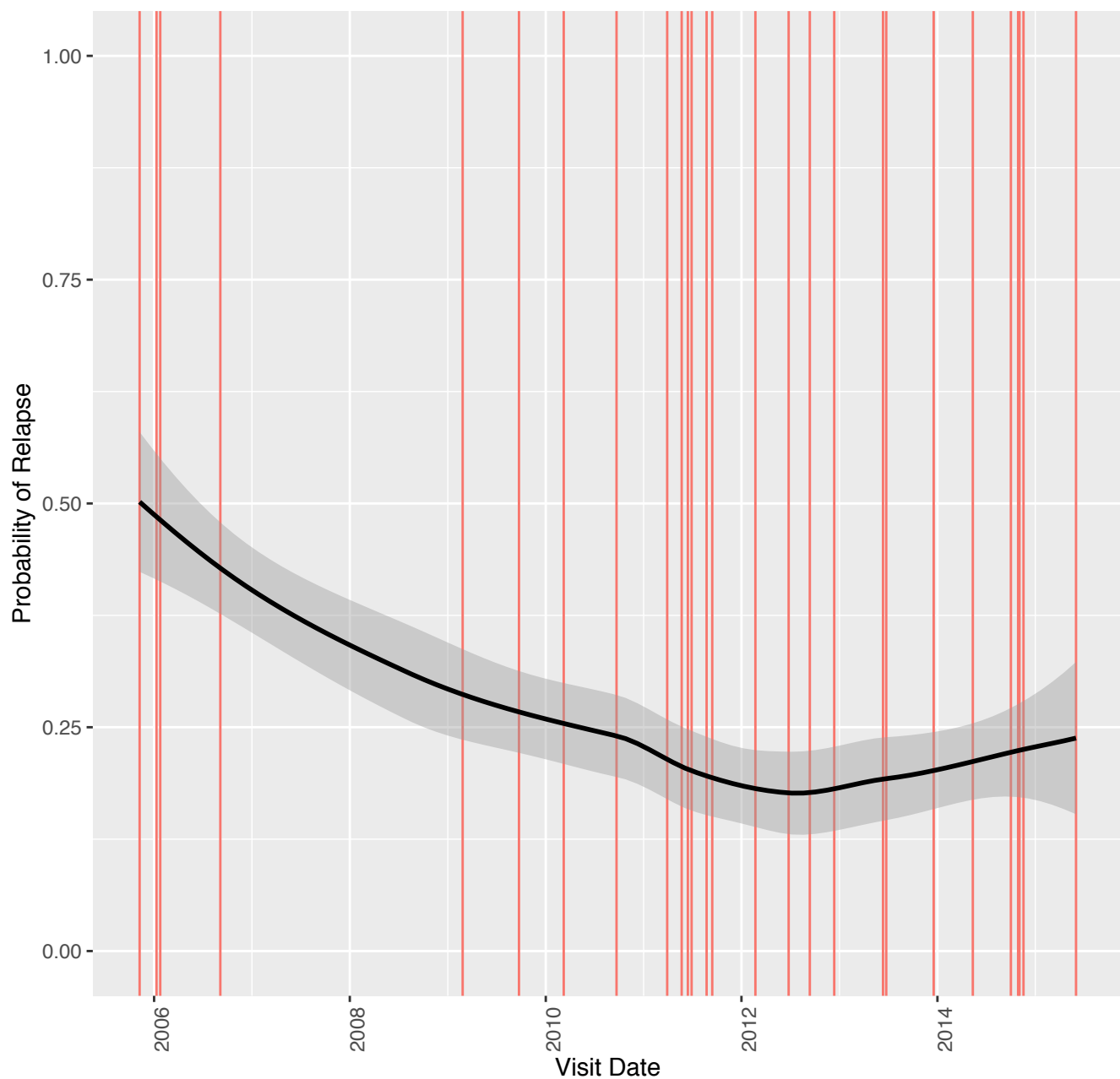

Patient ID: BWH-491668



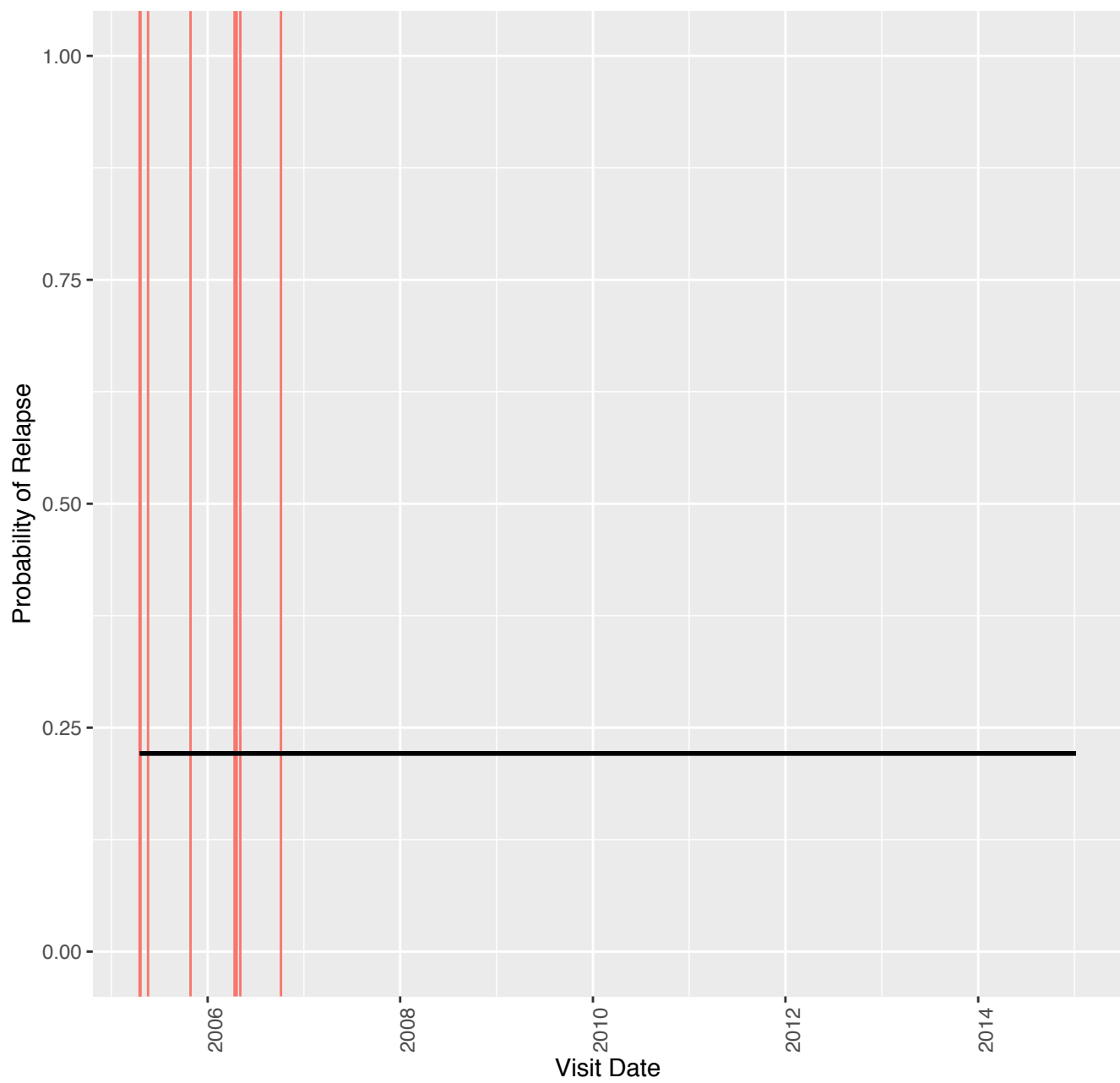

Patient ID: BWH-491868



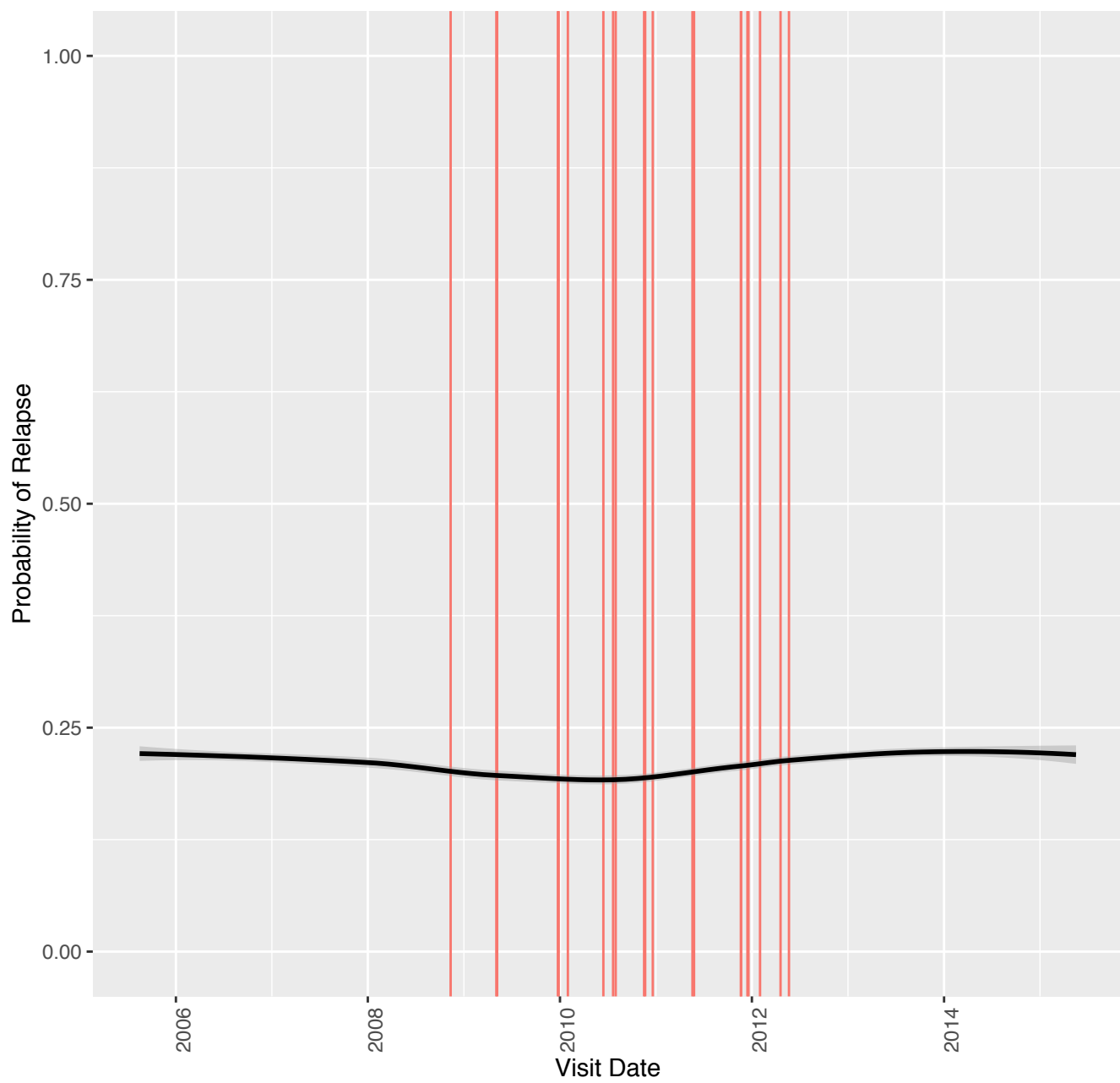

Patient ID: BWH-492236



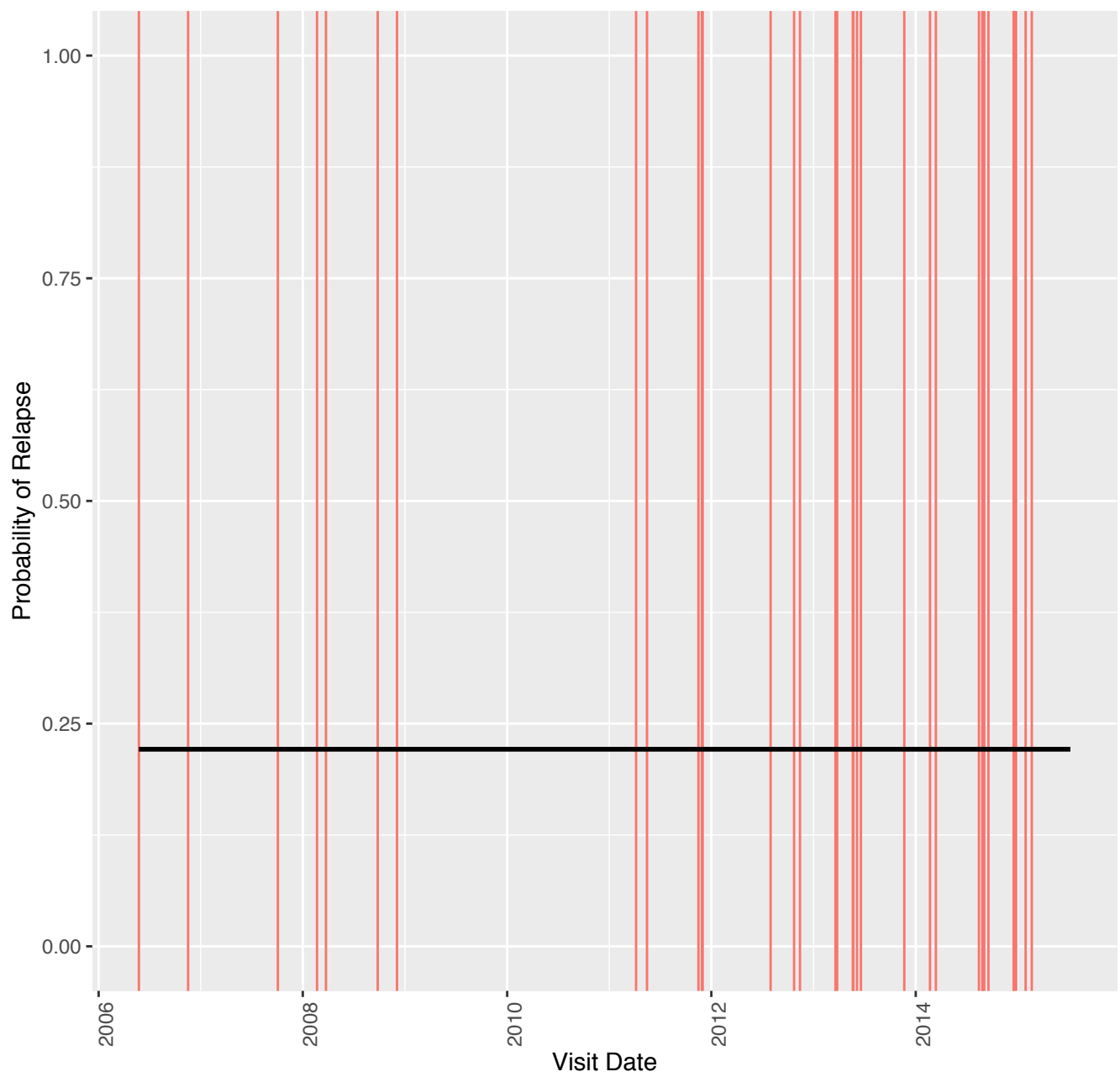

Patient ID: BWH-492251



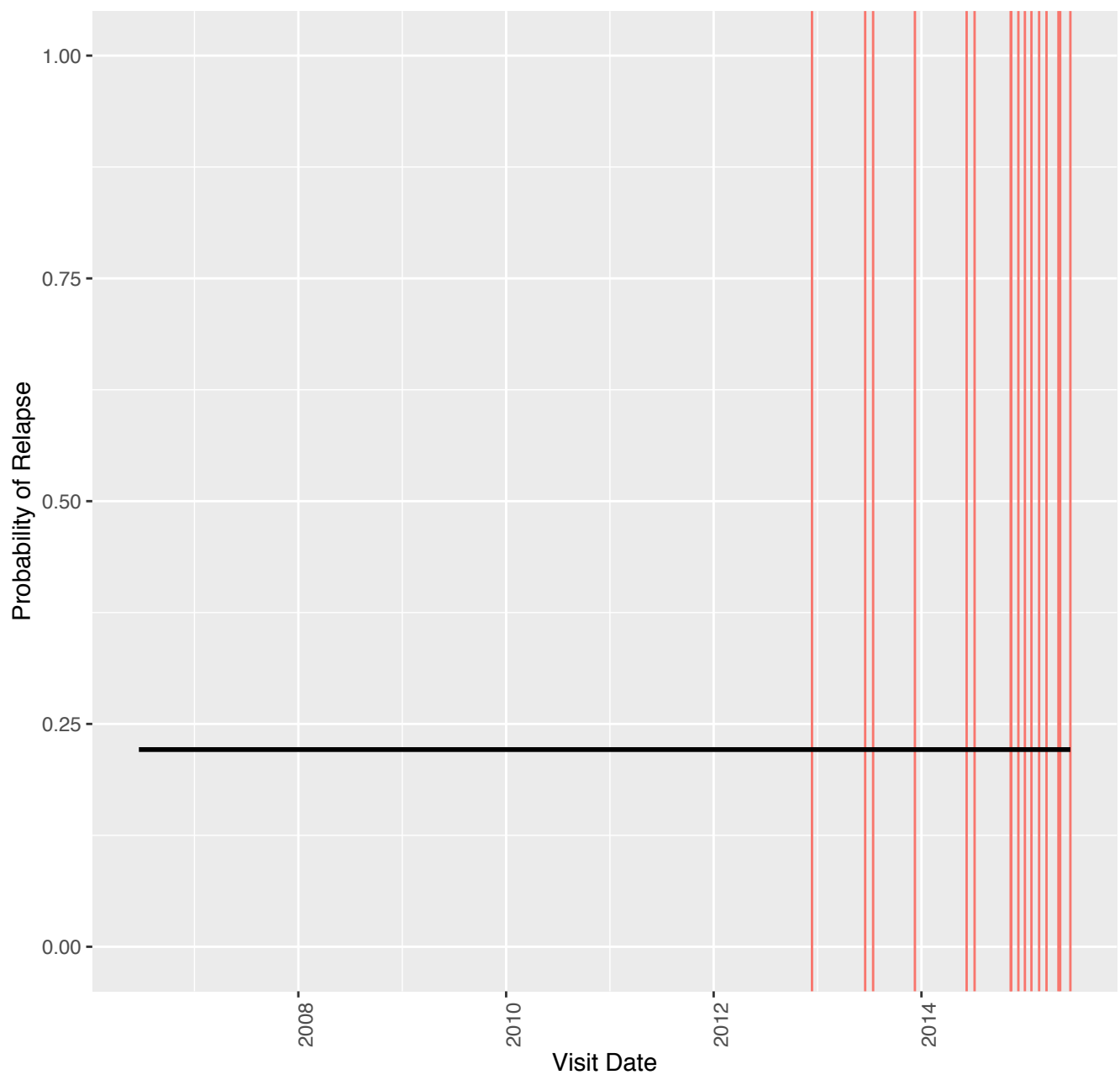

Patient ID: BWH-492431



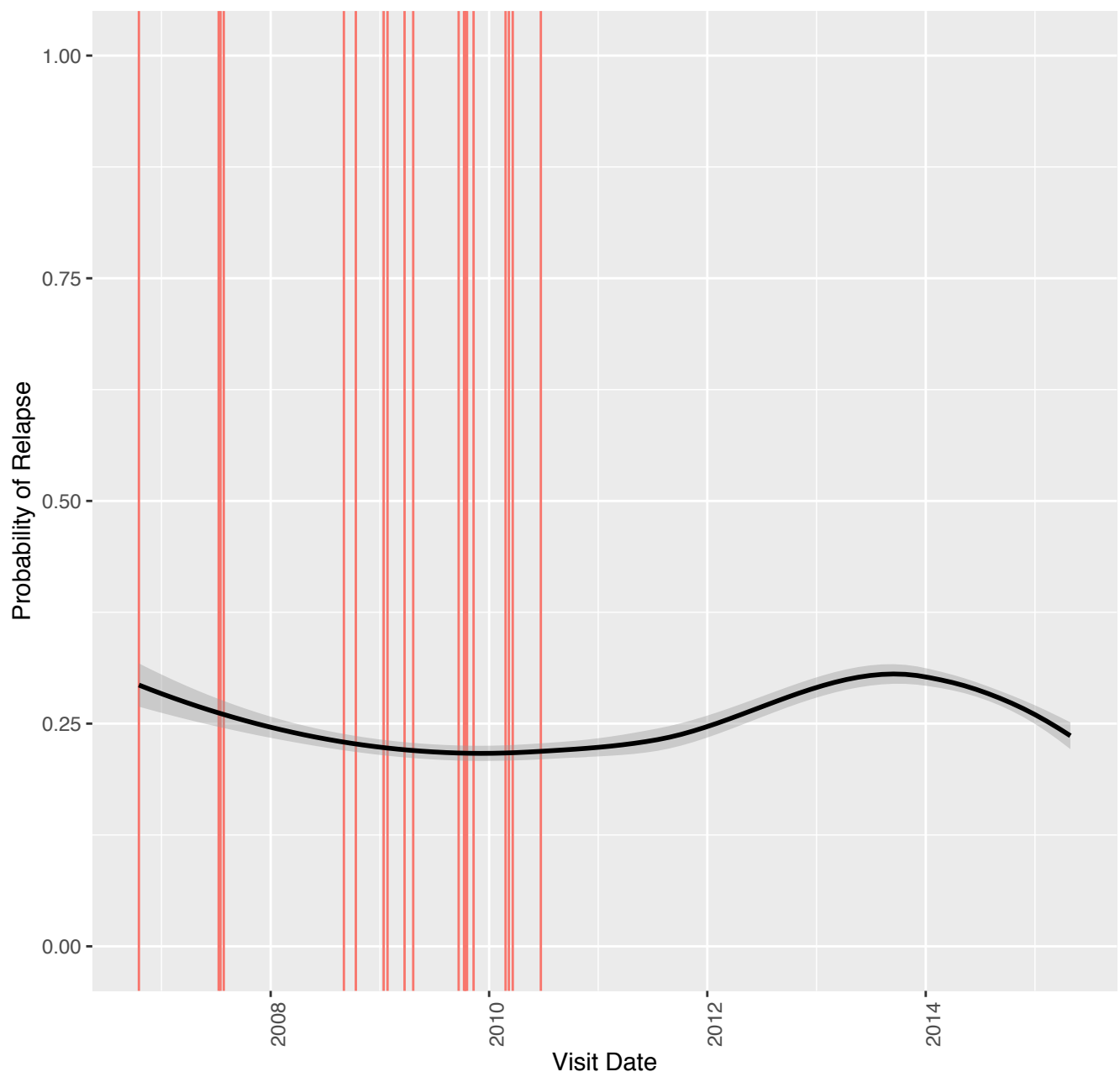

Patient ID: BWH-492448



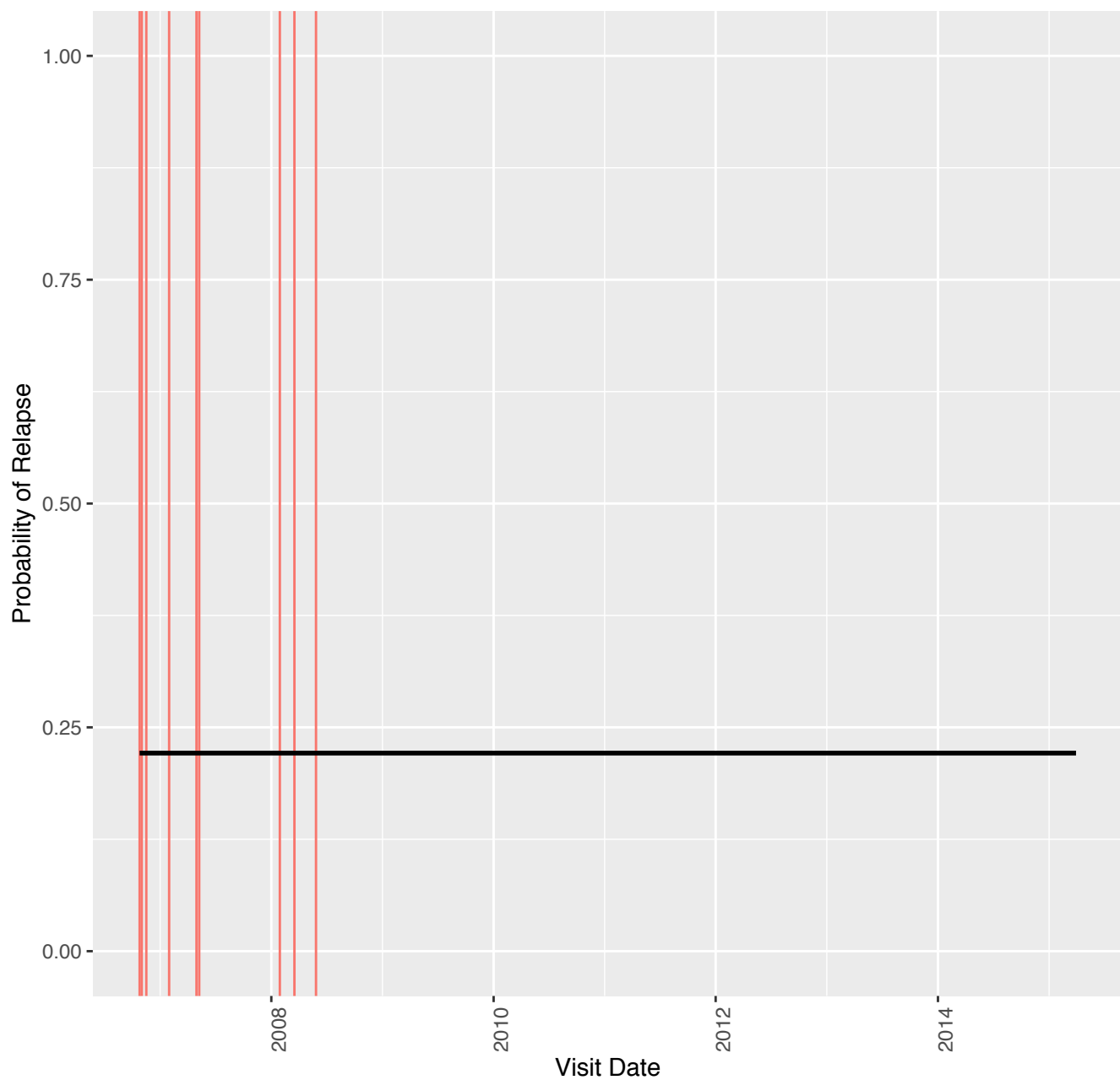

Patient ID: BWH-492533



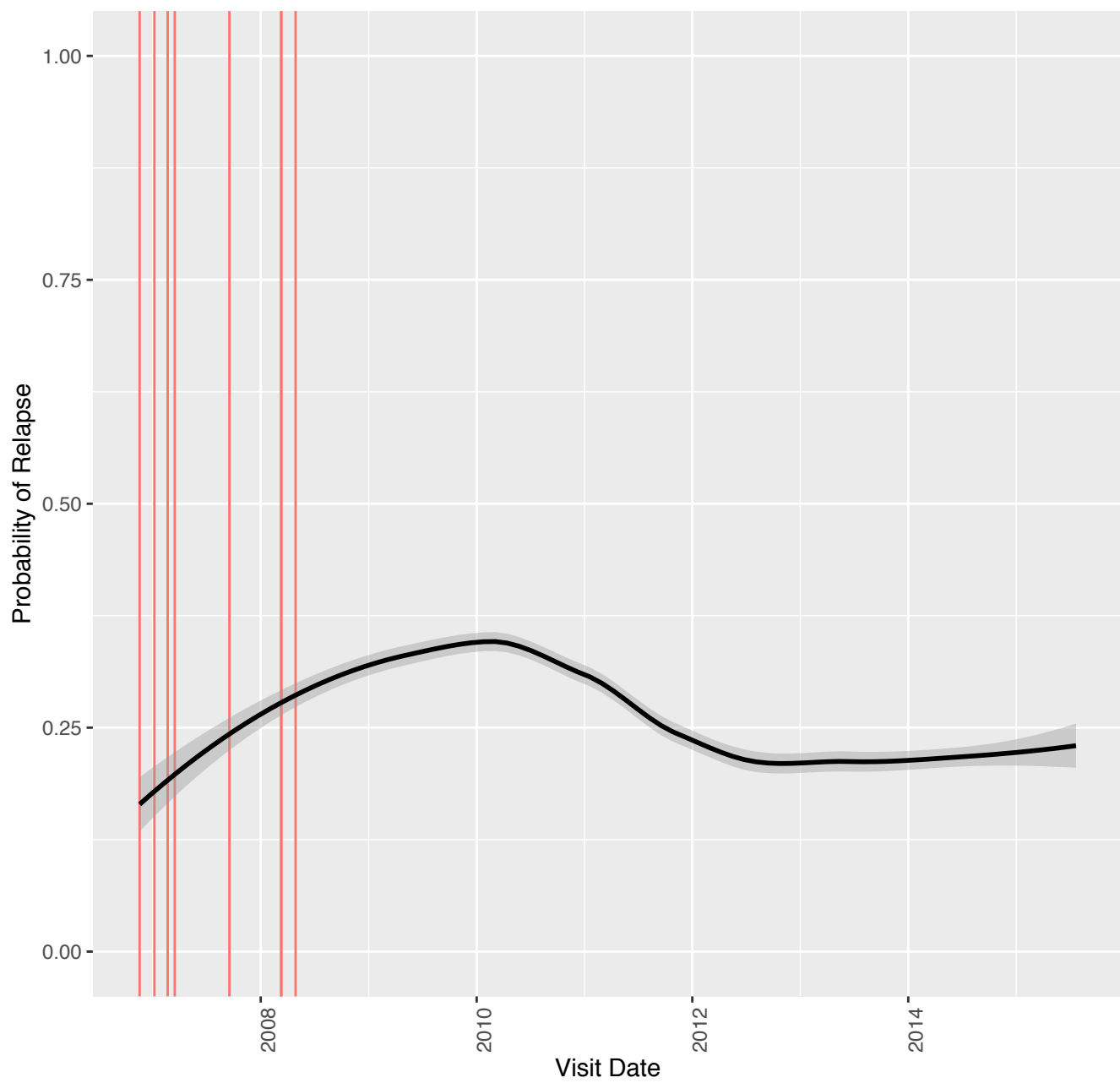

Patient ID: BWH-492788



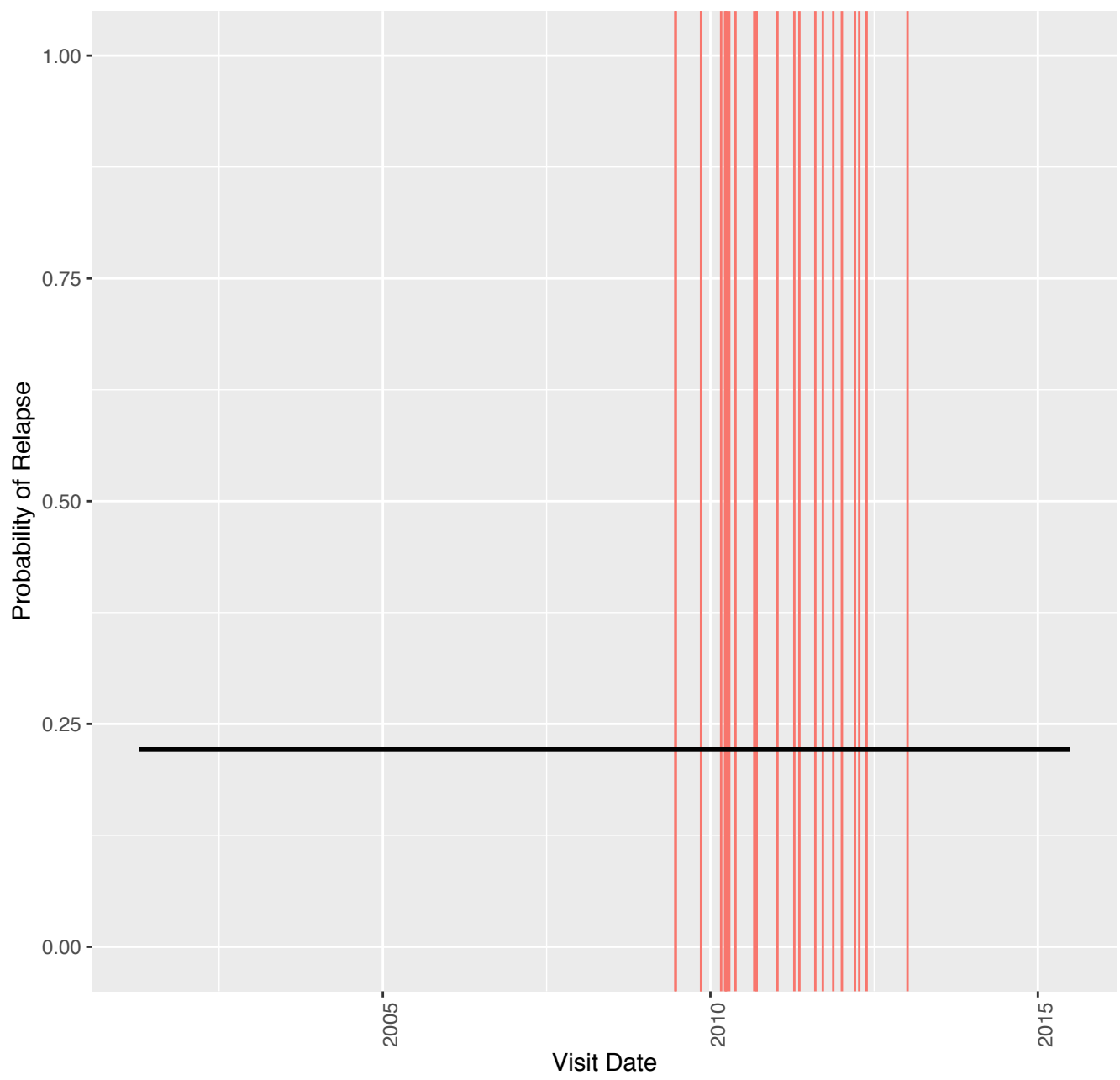

Patient ID: BWH-493053



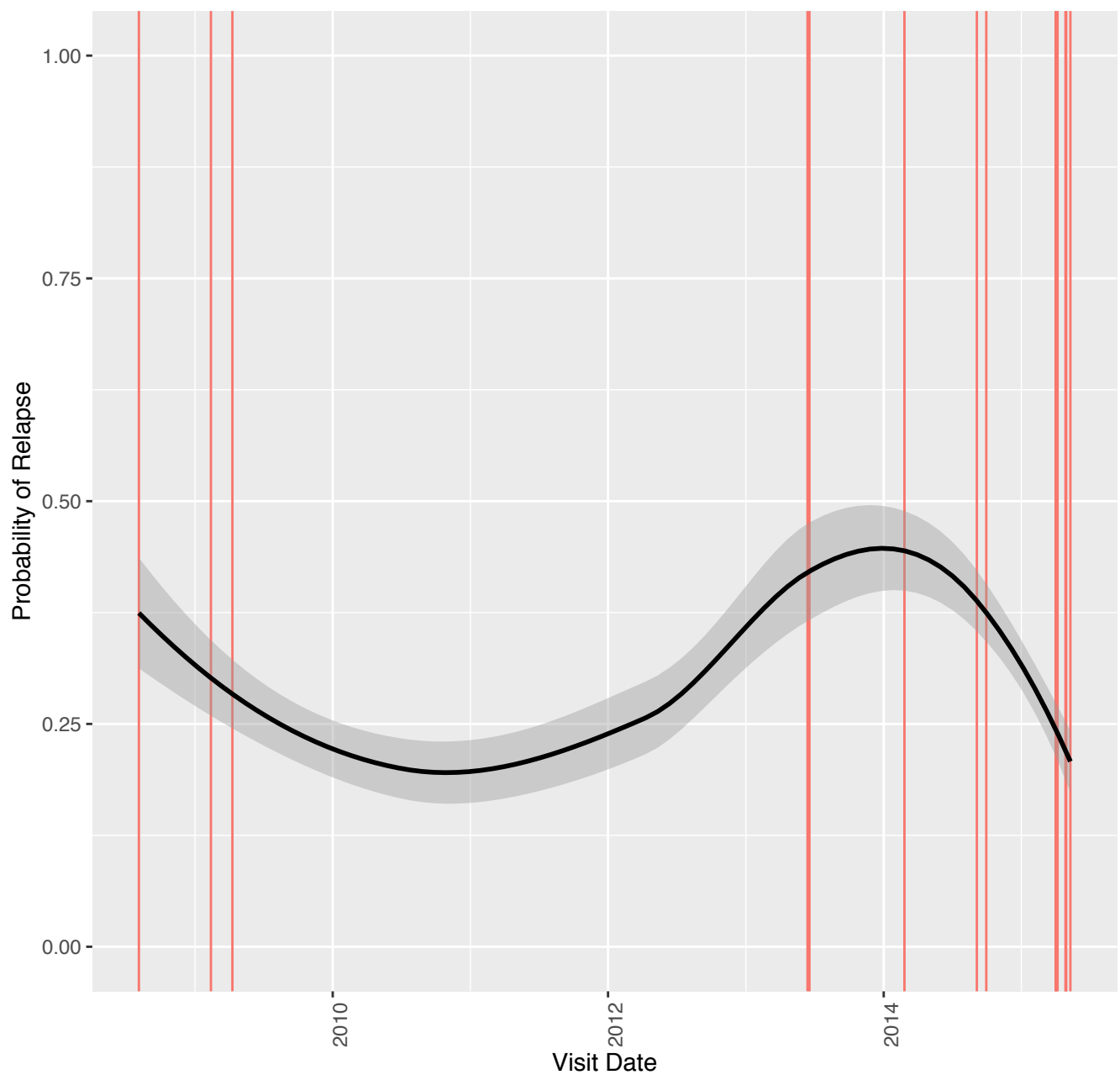

Patient ID: BWH-493116



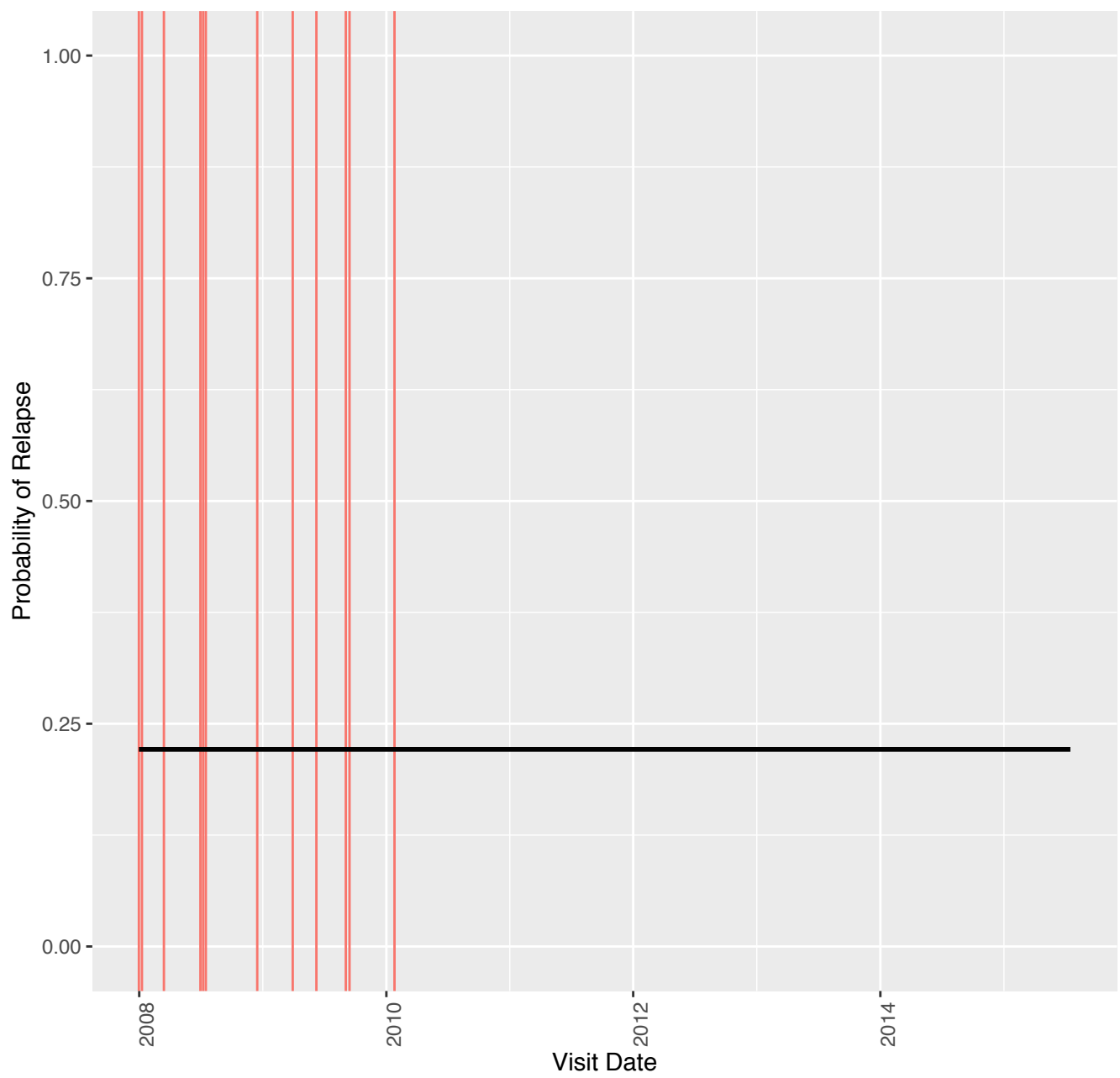

Patient ID: BWH-493127



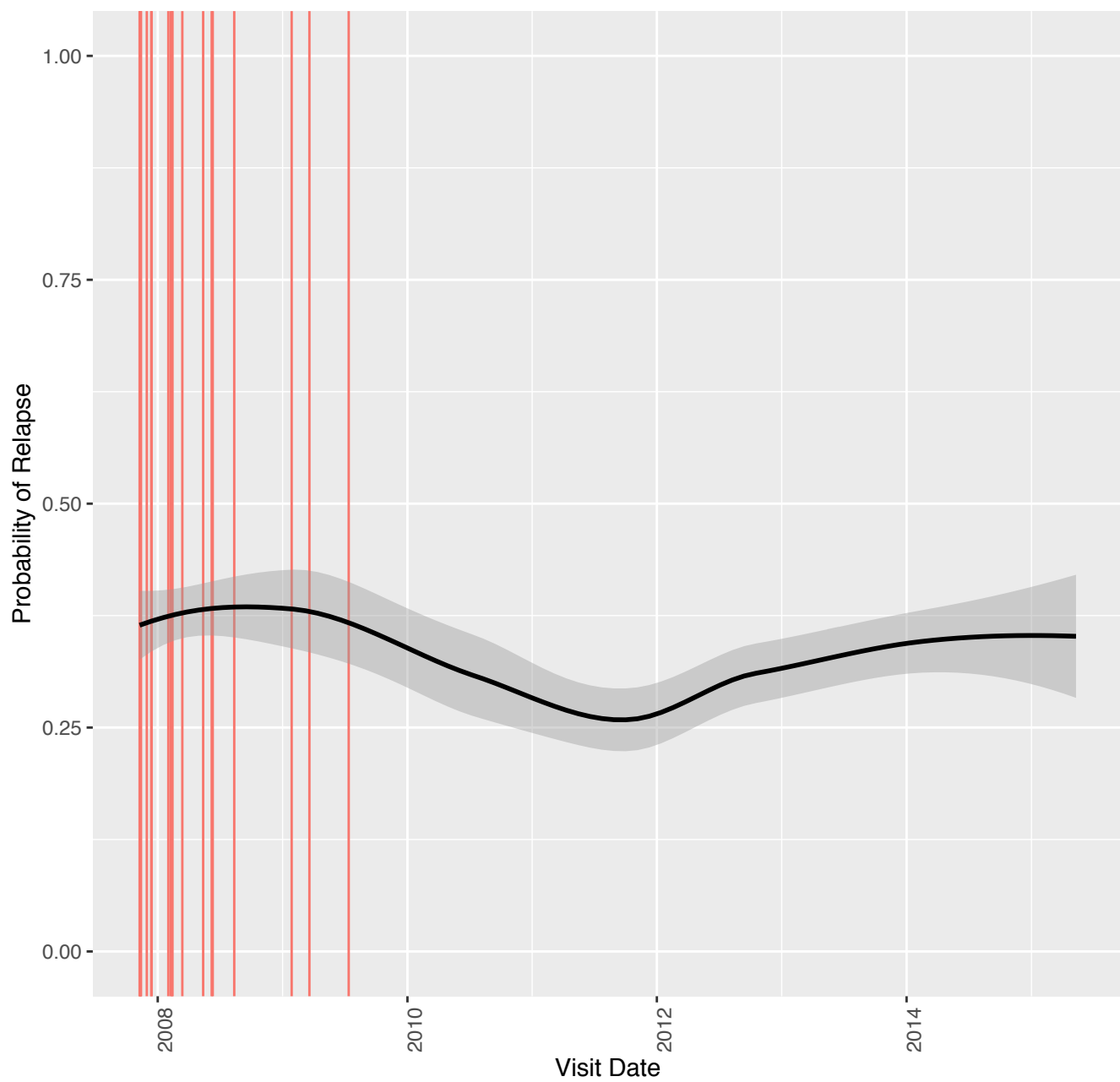

Patient ID: BWH-493208



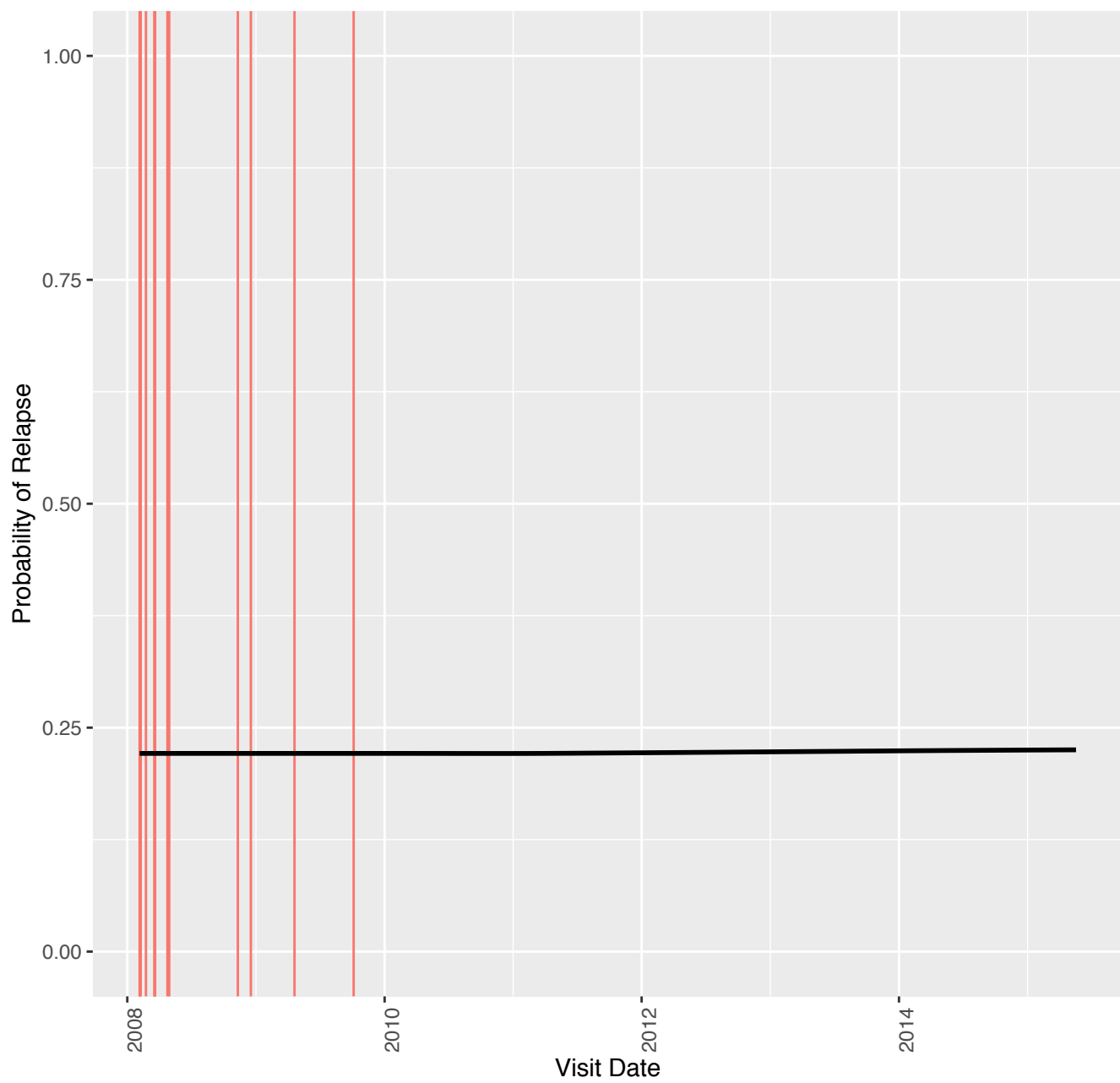

Patient ID: BWH-493234



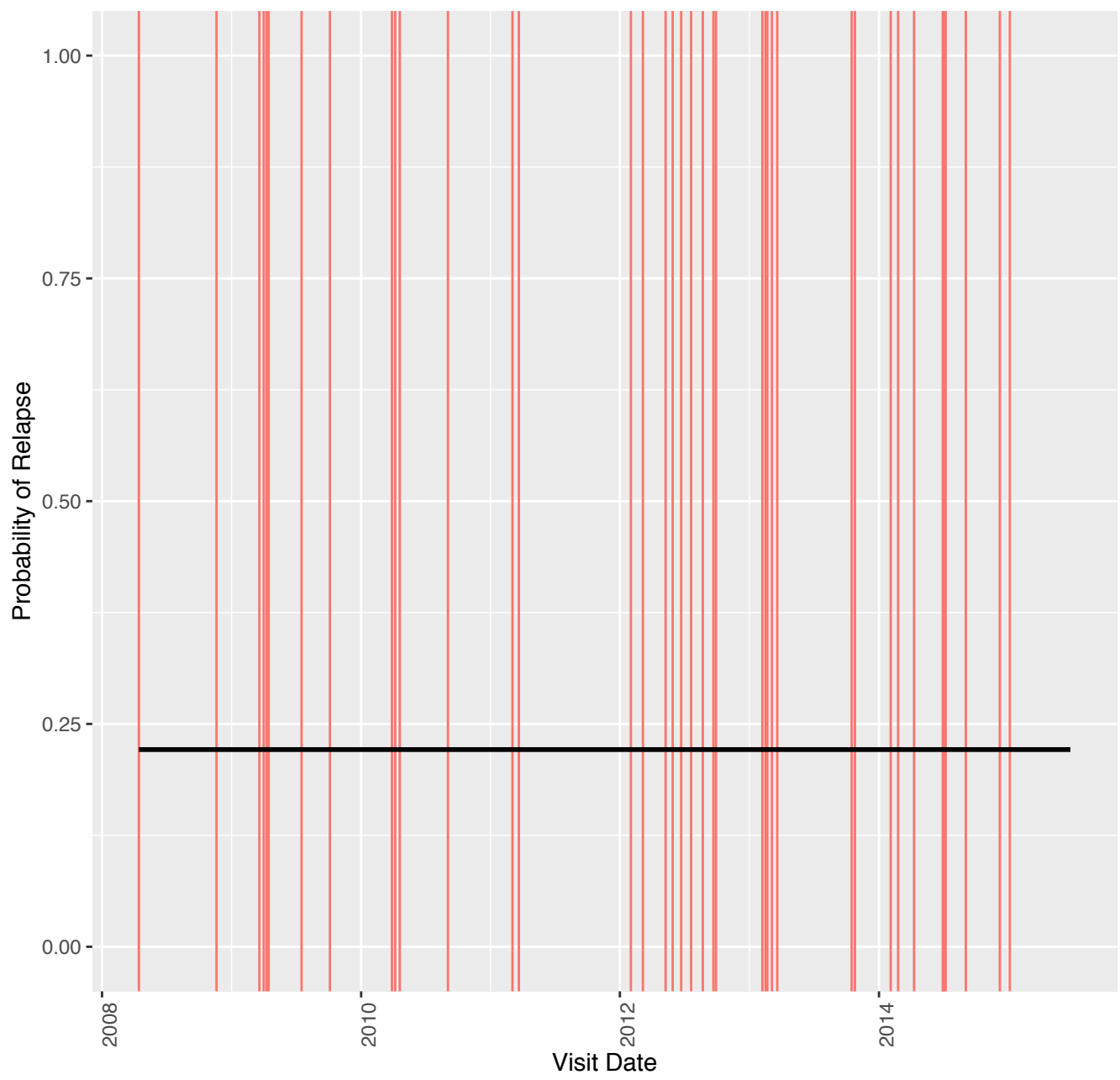

Patient ID: BWH-493269



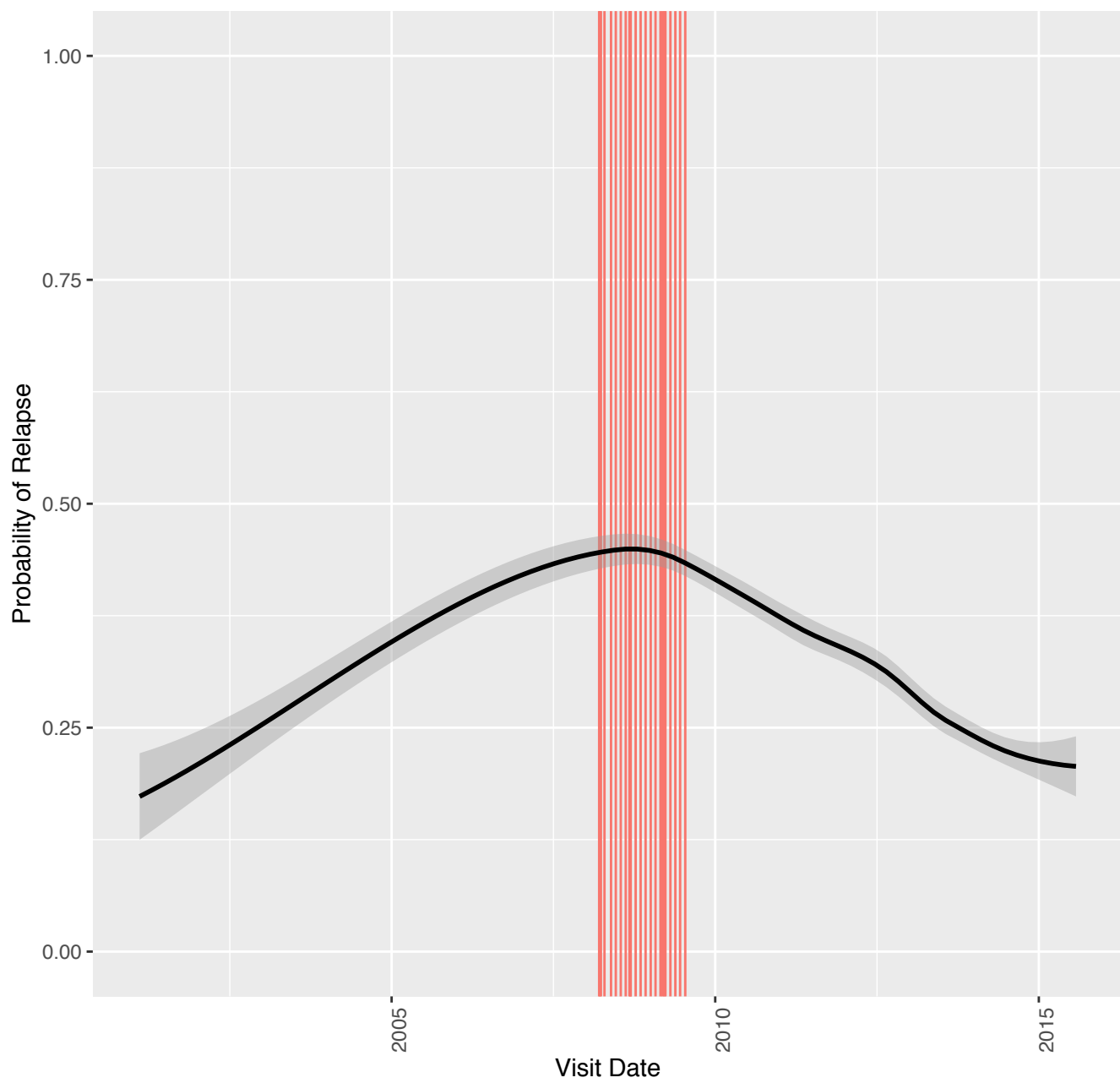

Patient ID: BWH-493271



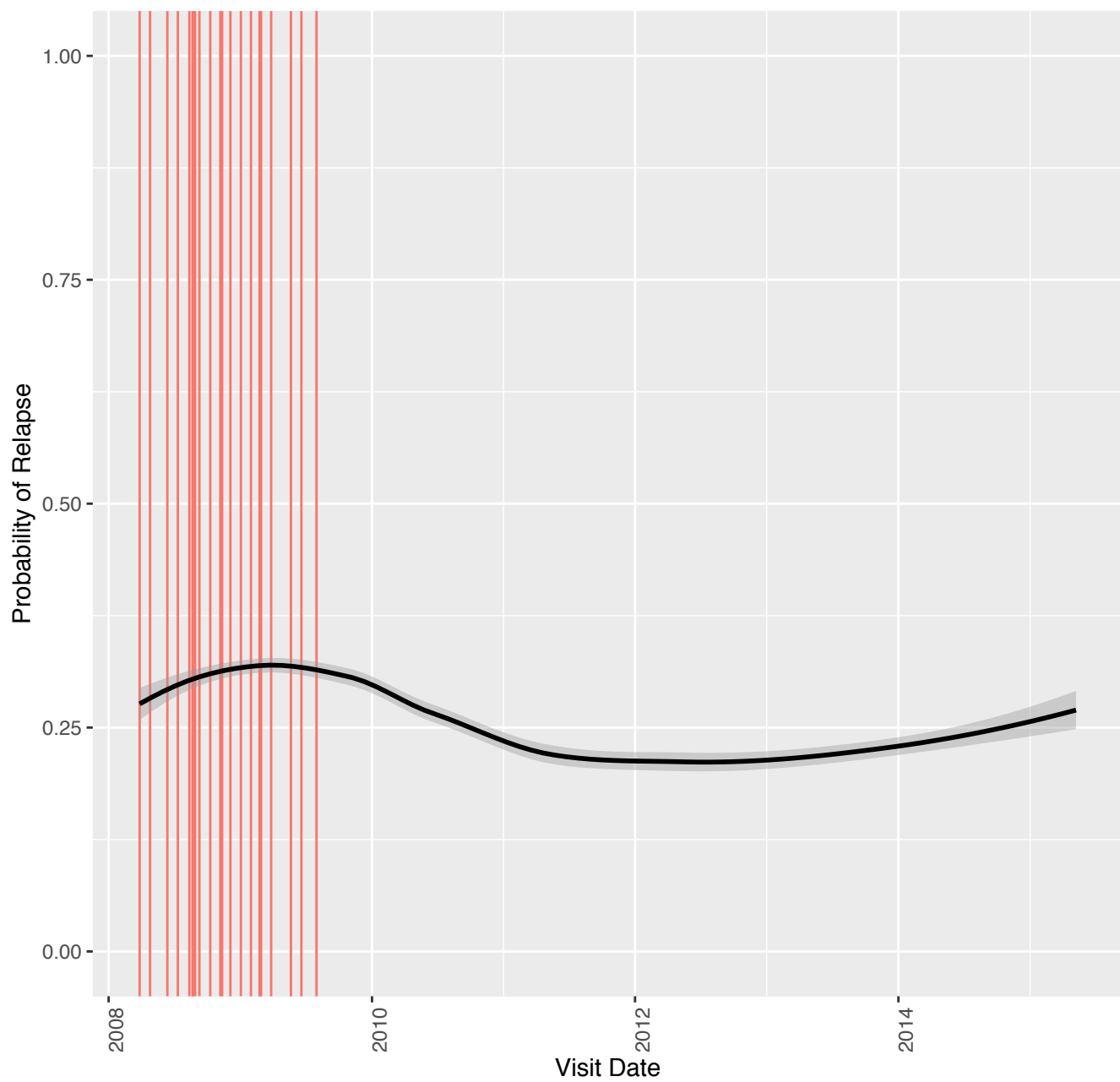

Patient ID: BWH-493301



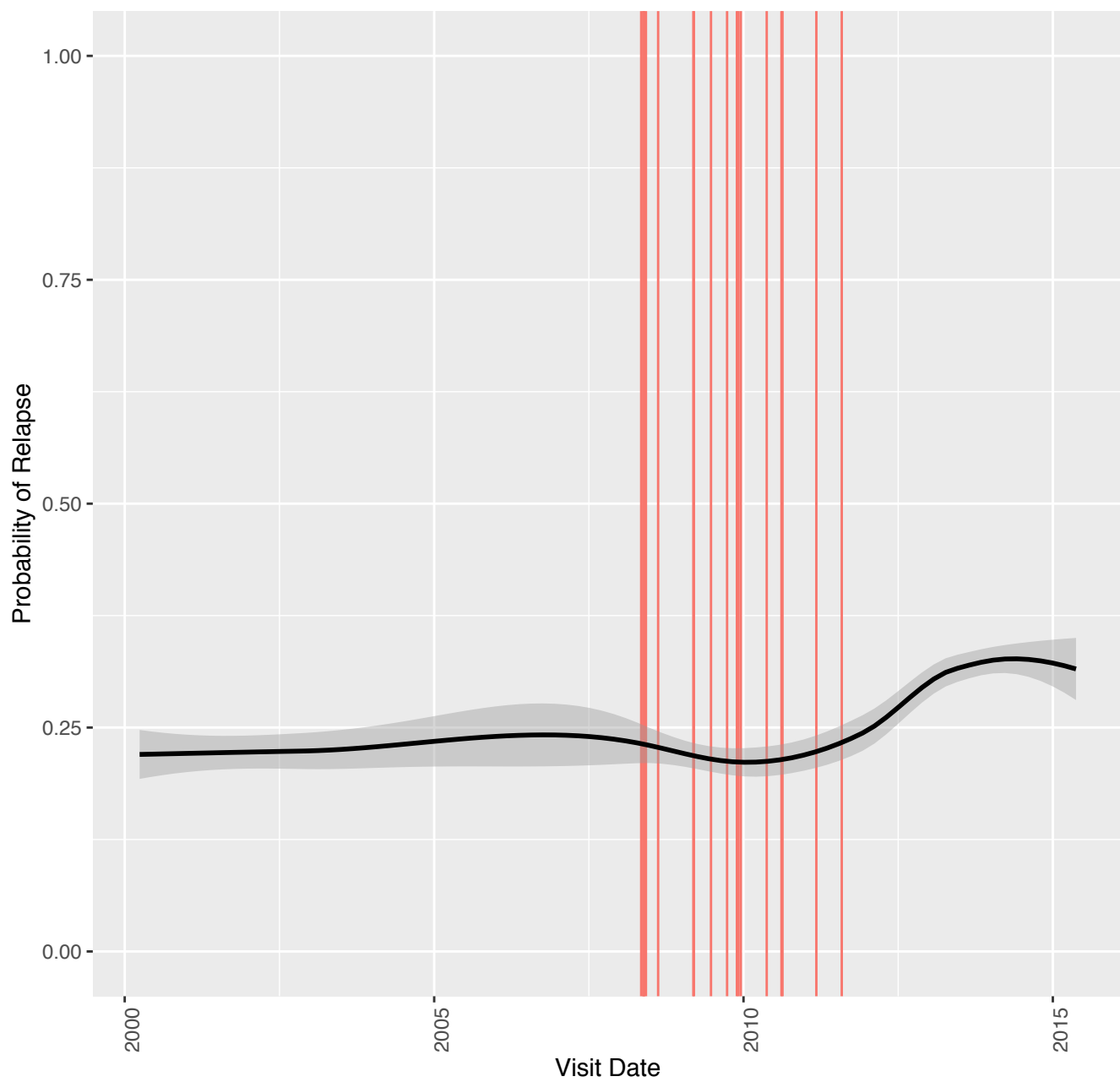

Patient ID: BWH-493318



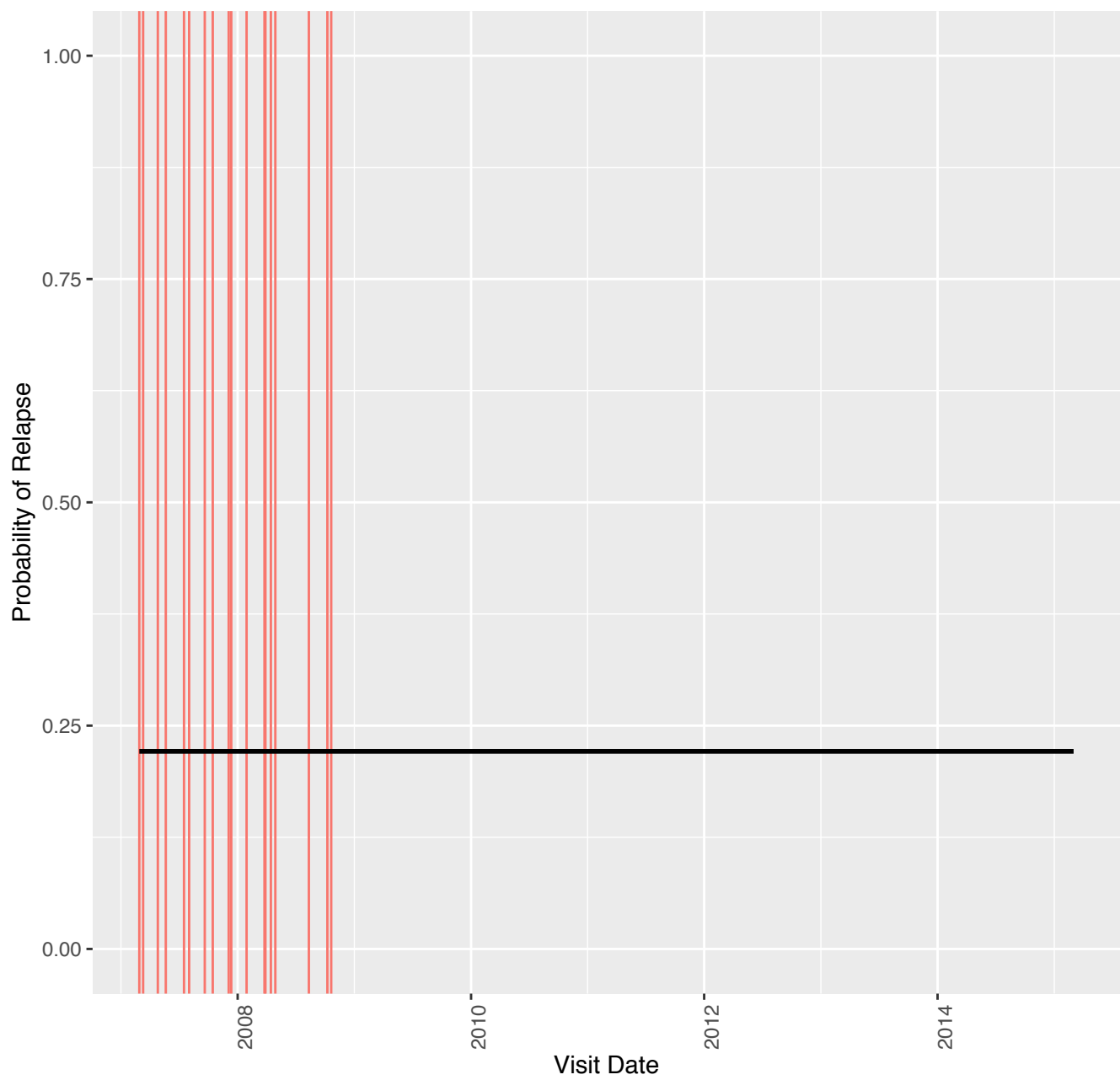

Patient ID: BWH-493350



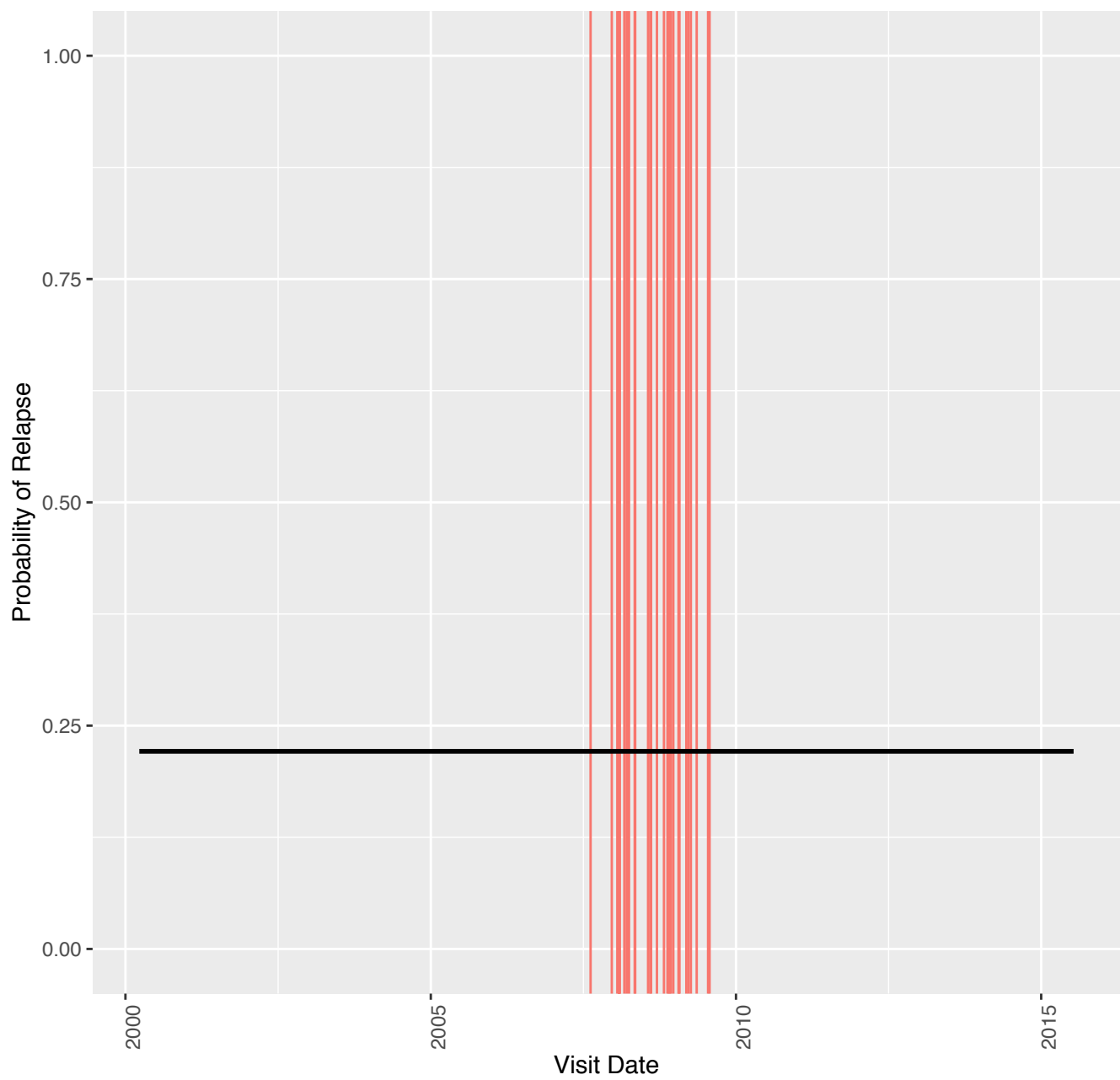

Patient ID: BWH-493352



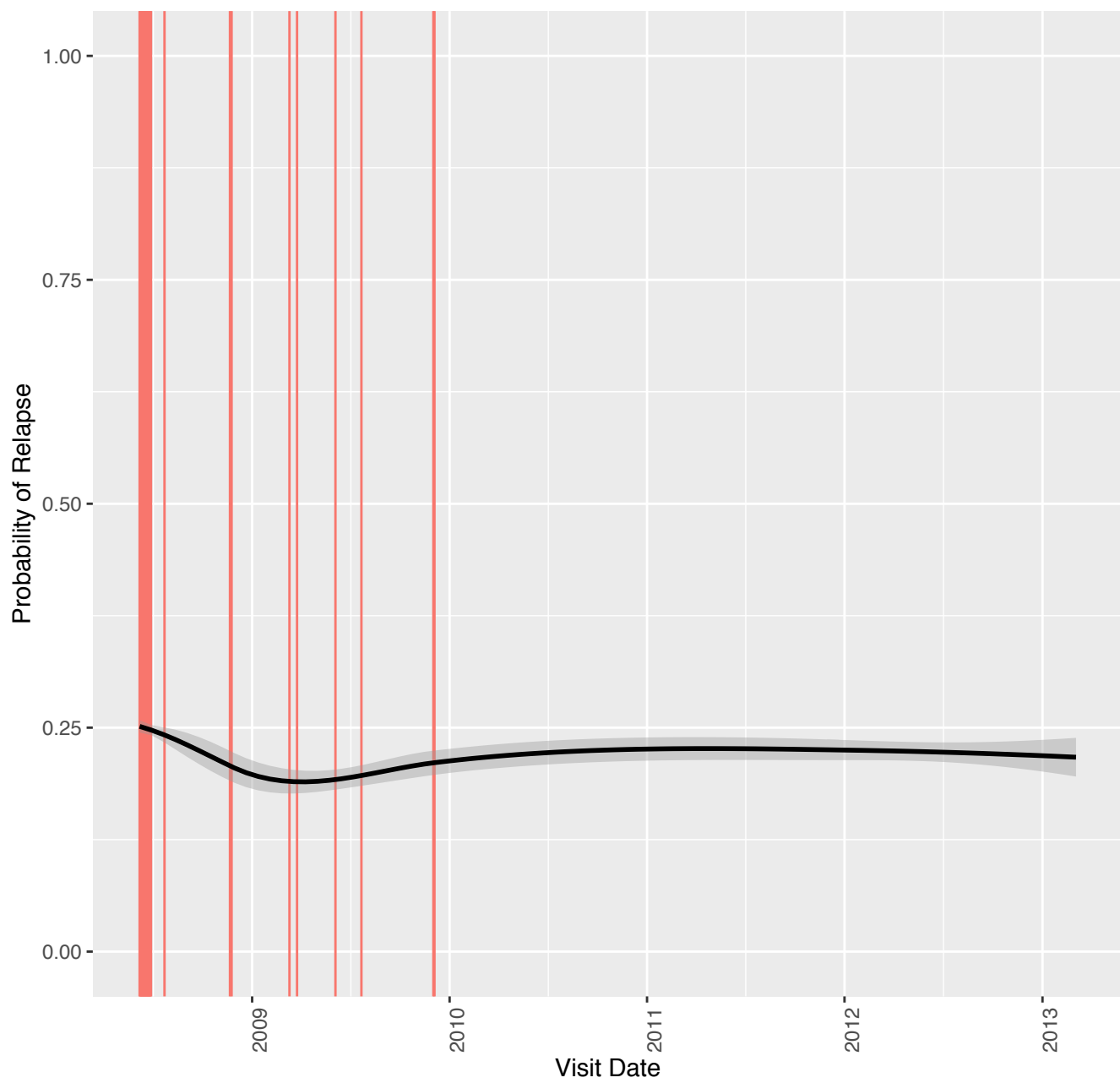

Patient ID: BWH-493541



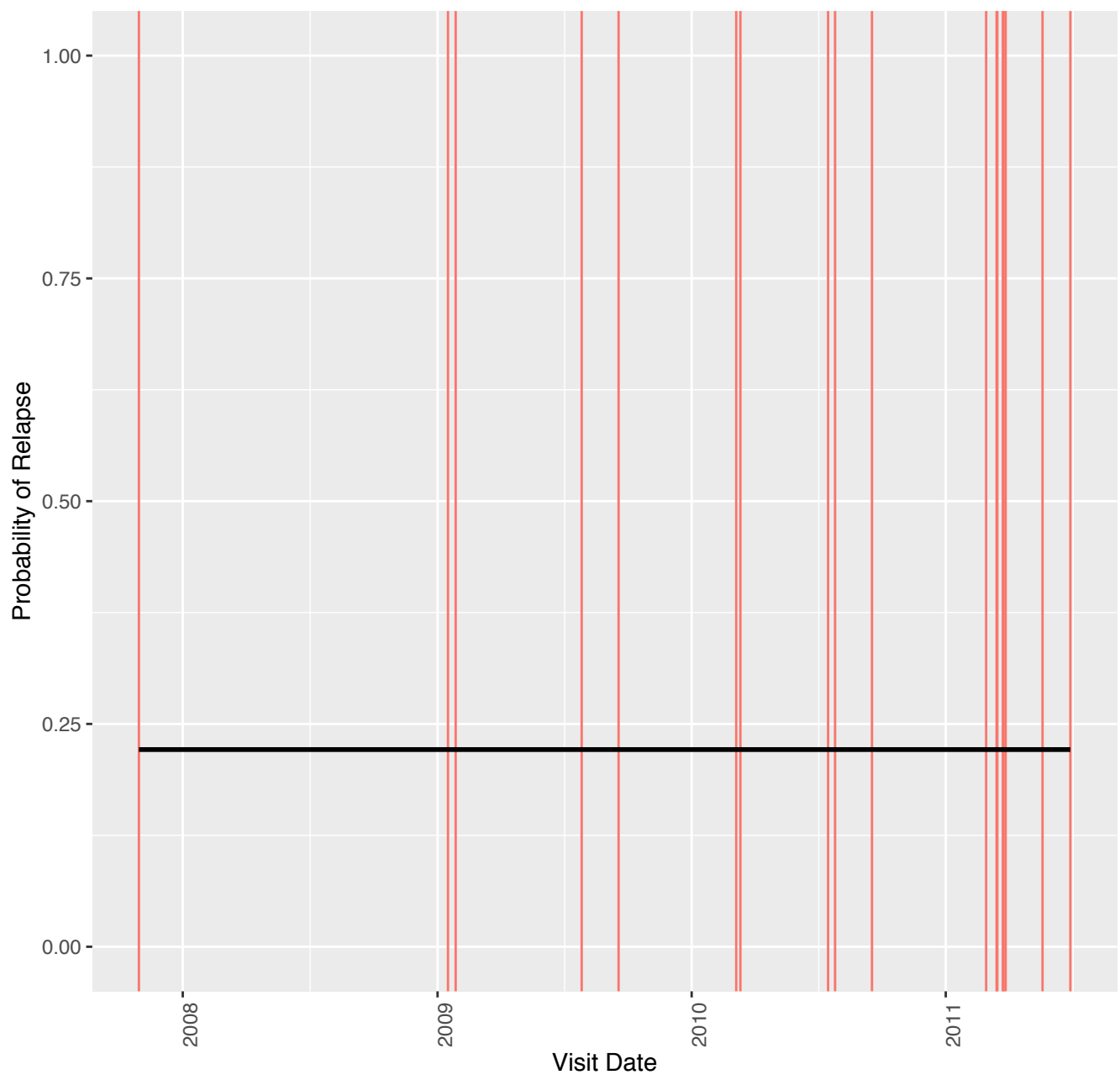

Patient ID: BWH-493558



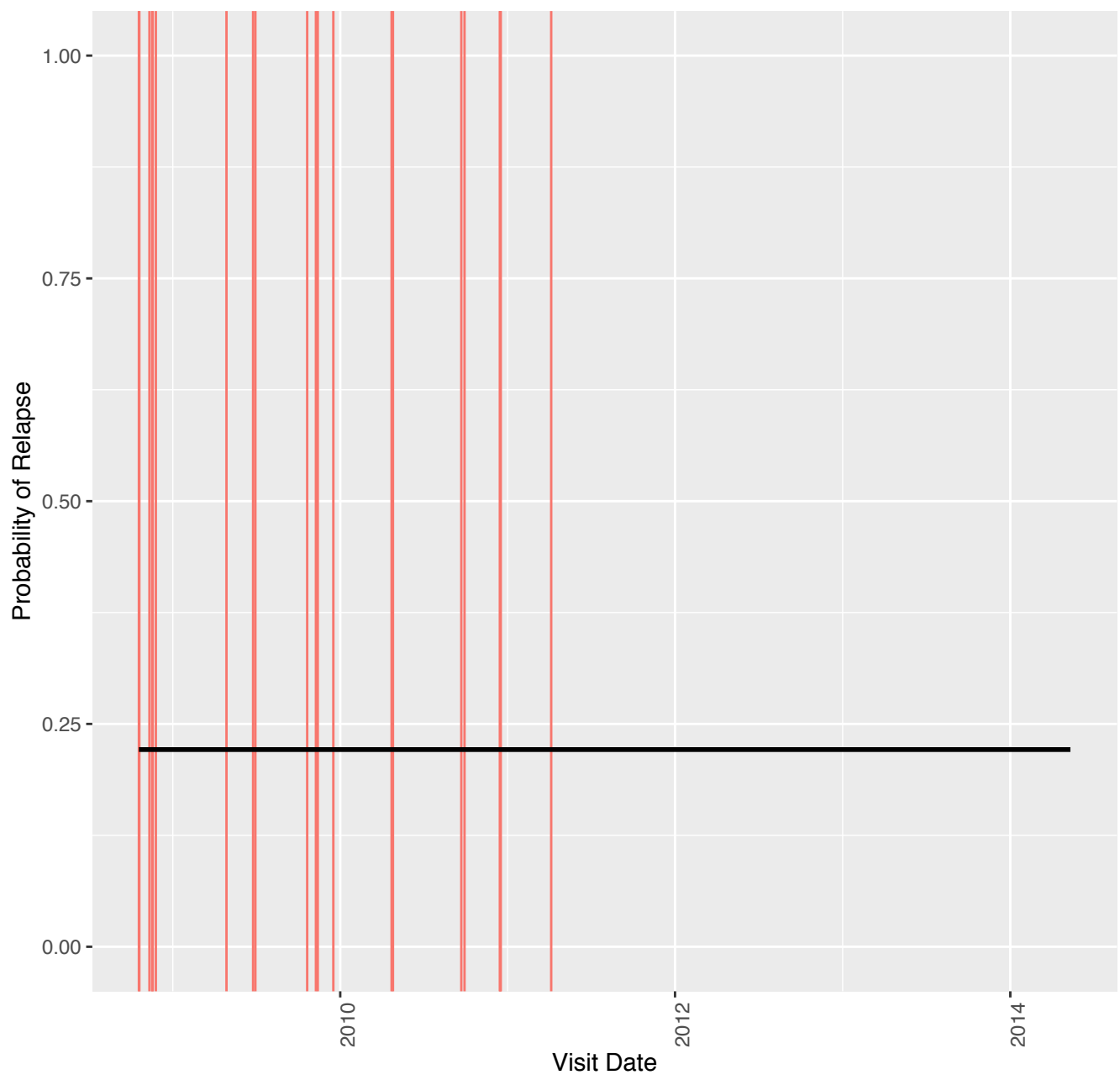

Patient ID: BWH-493676



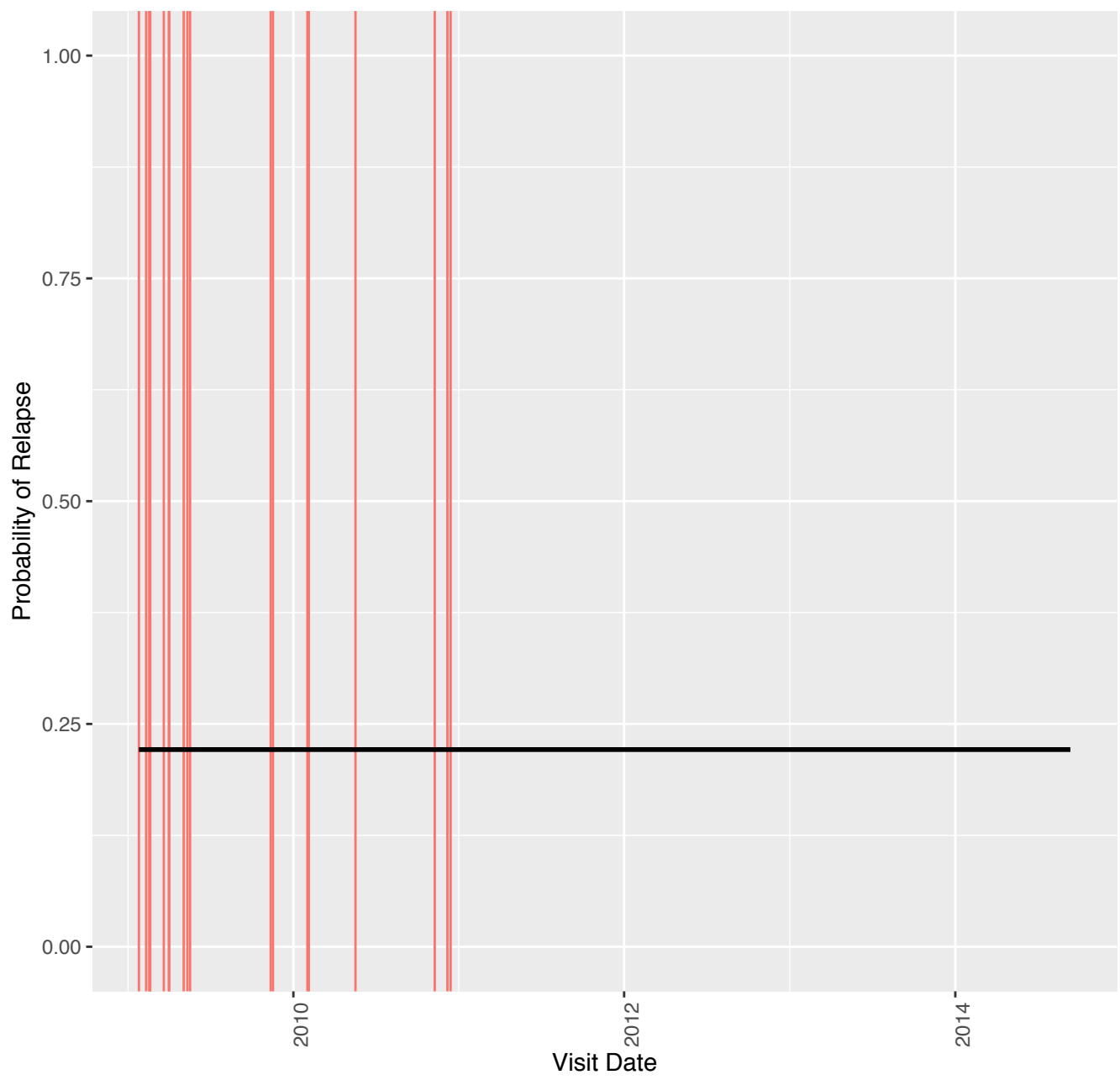

Patient ID: BWH-494832



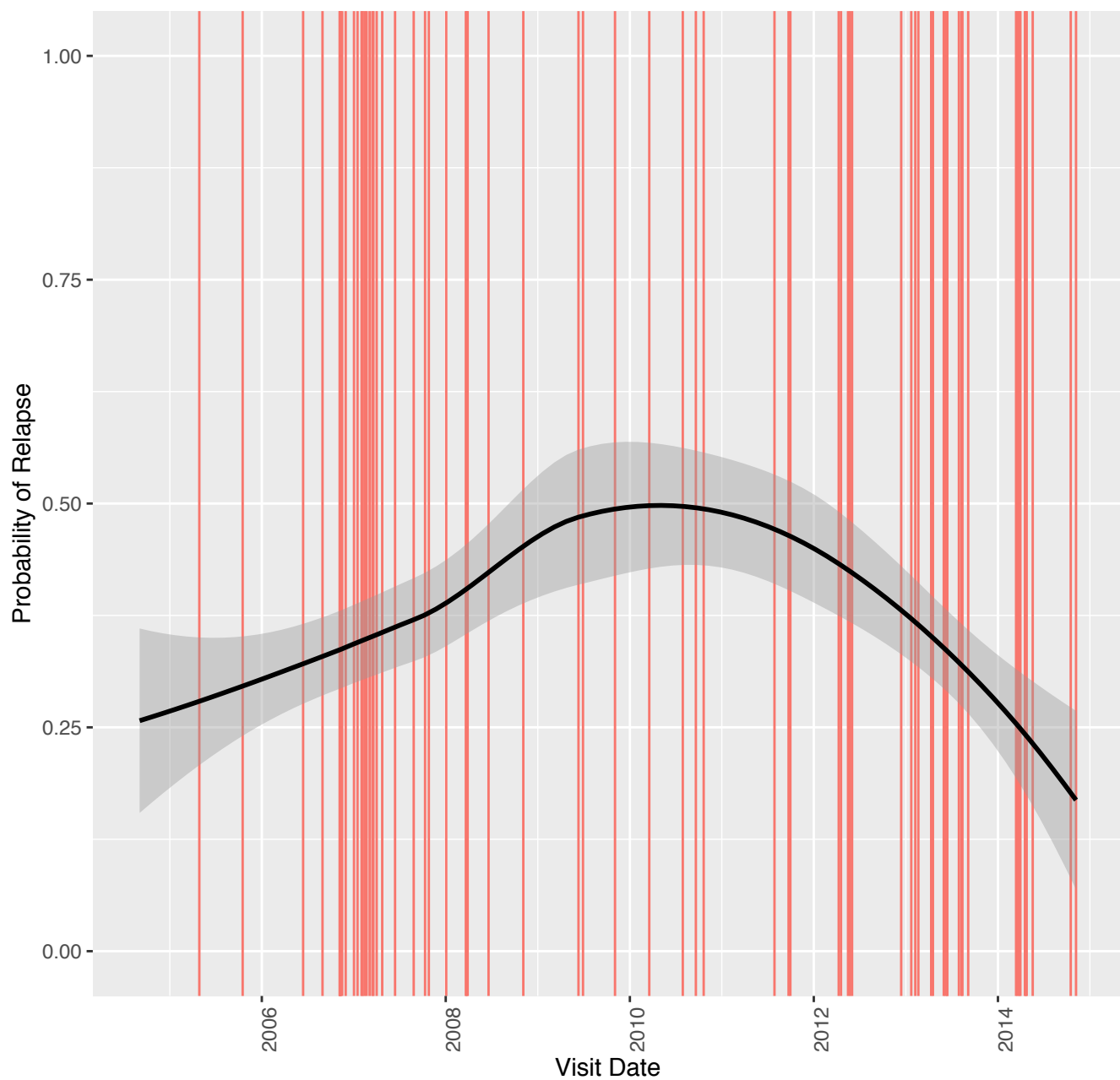

Patient ID: BWH-494917



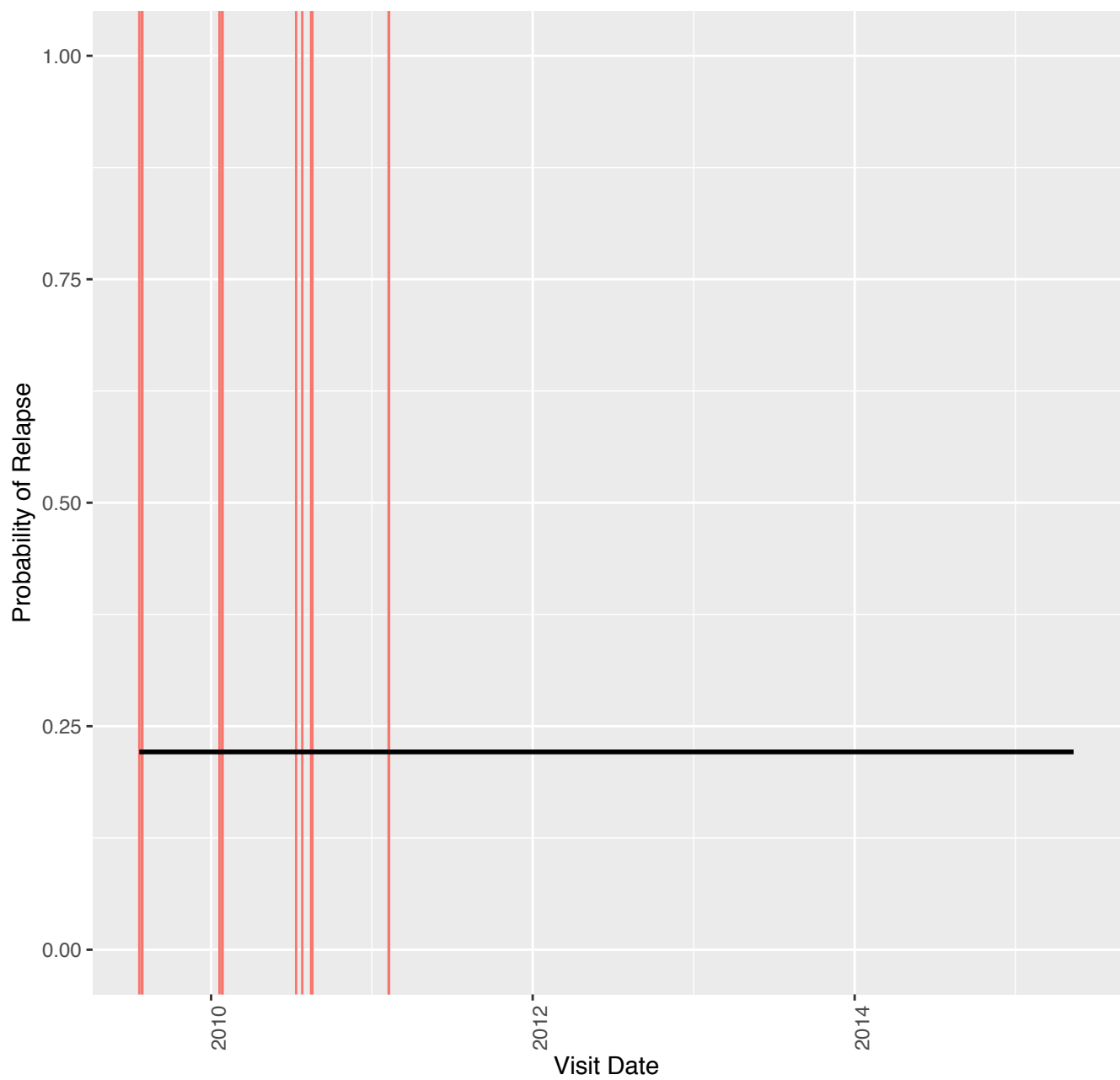

Patient ID: BWH-512762



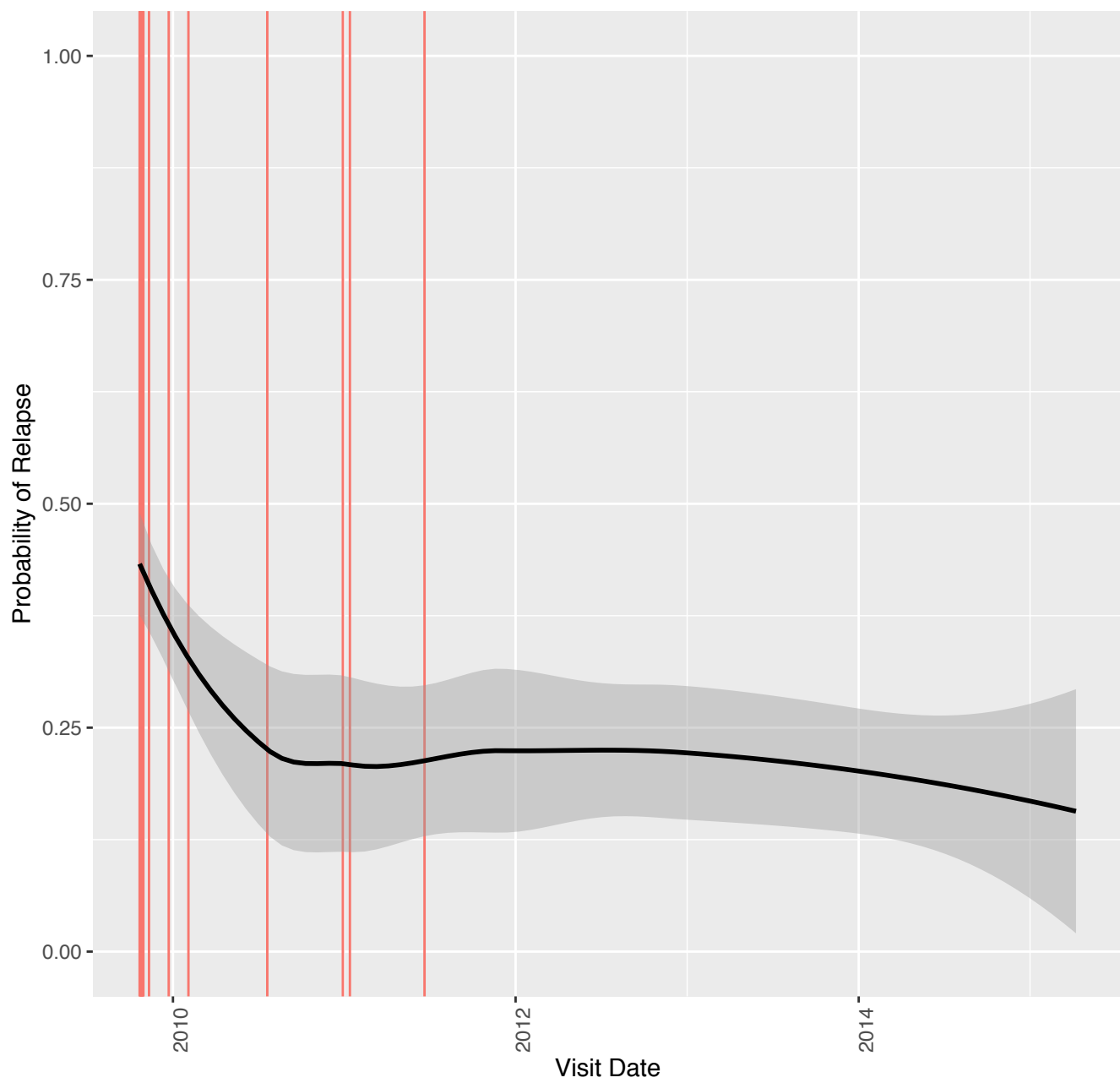

Patient ID: BWH-512869



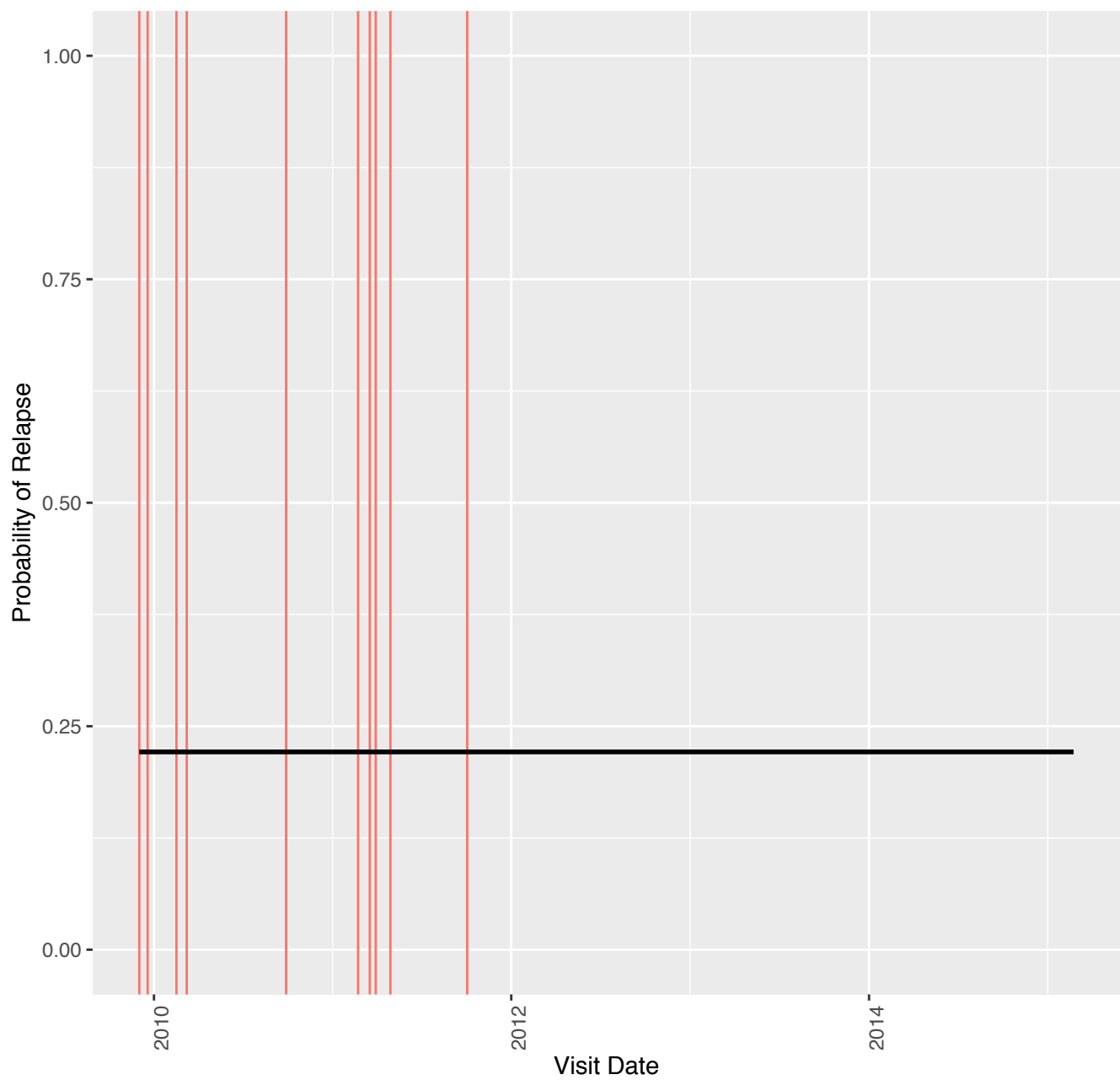

Patient ID: BWH-513357



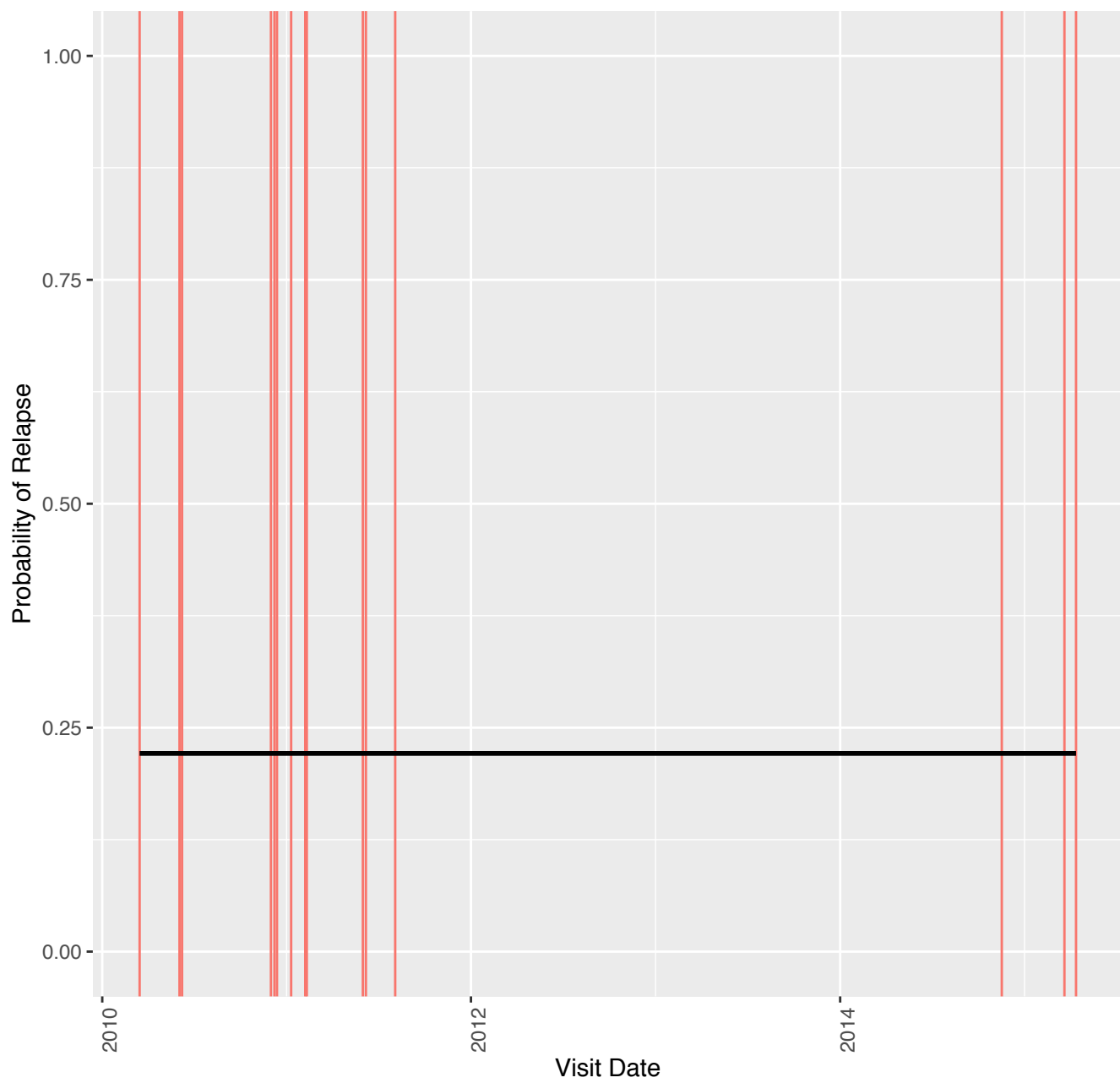

Patient ID: BWH-513556



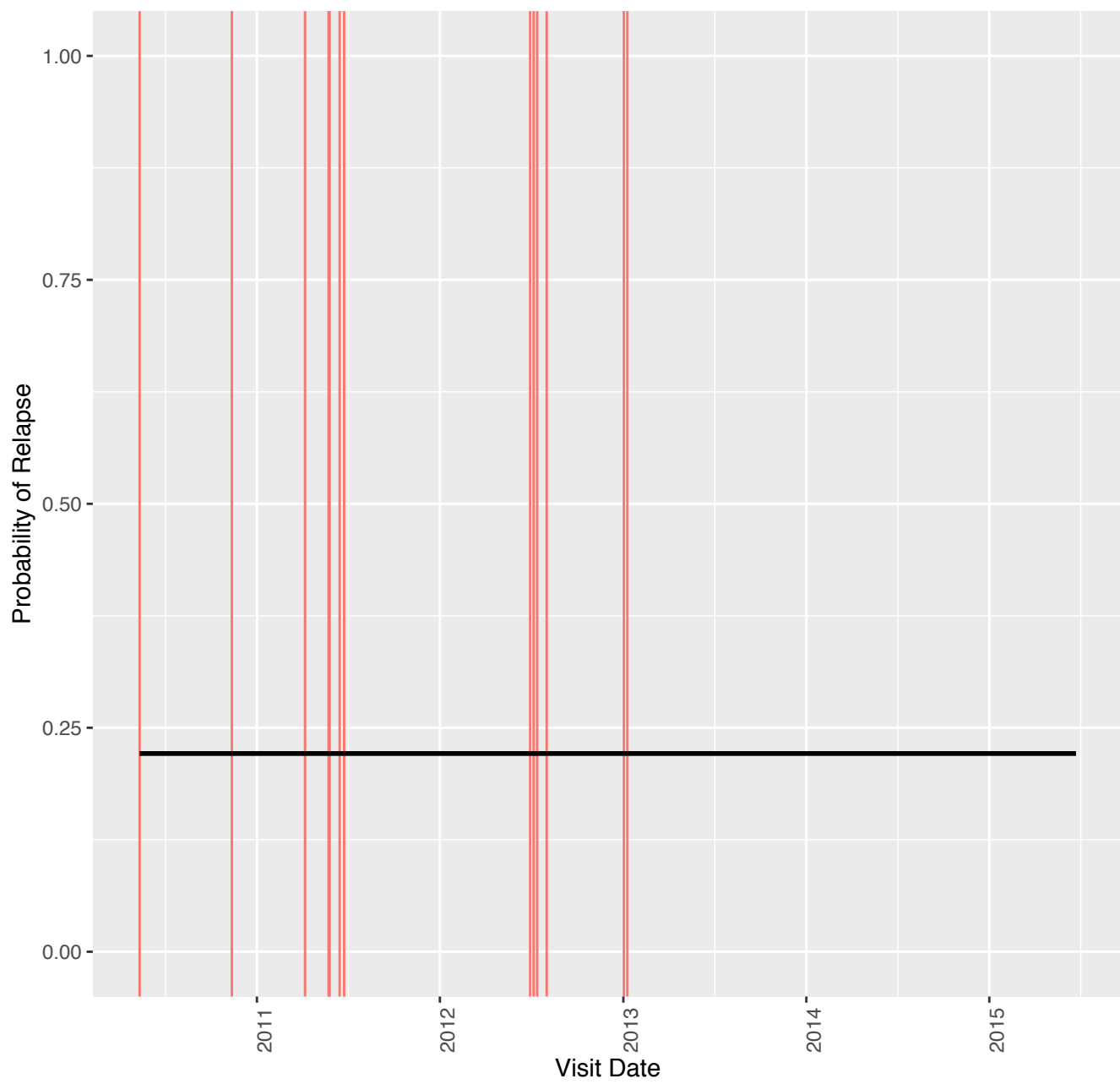

Patient ID: BWH-513558



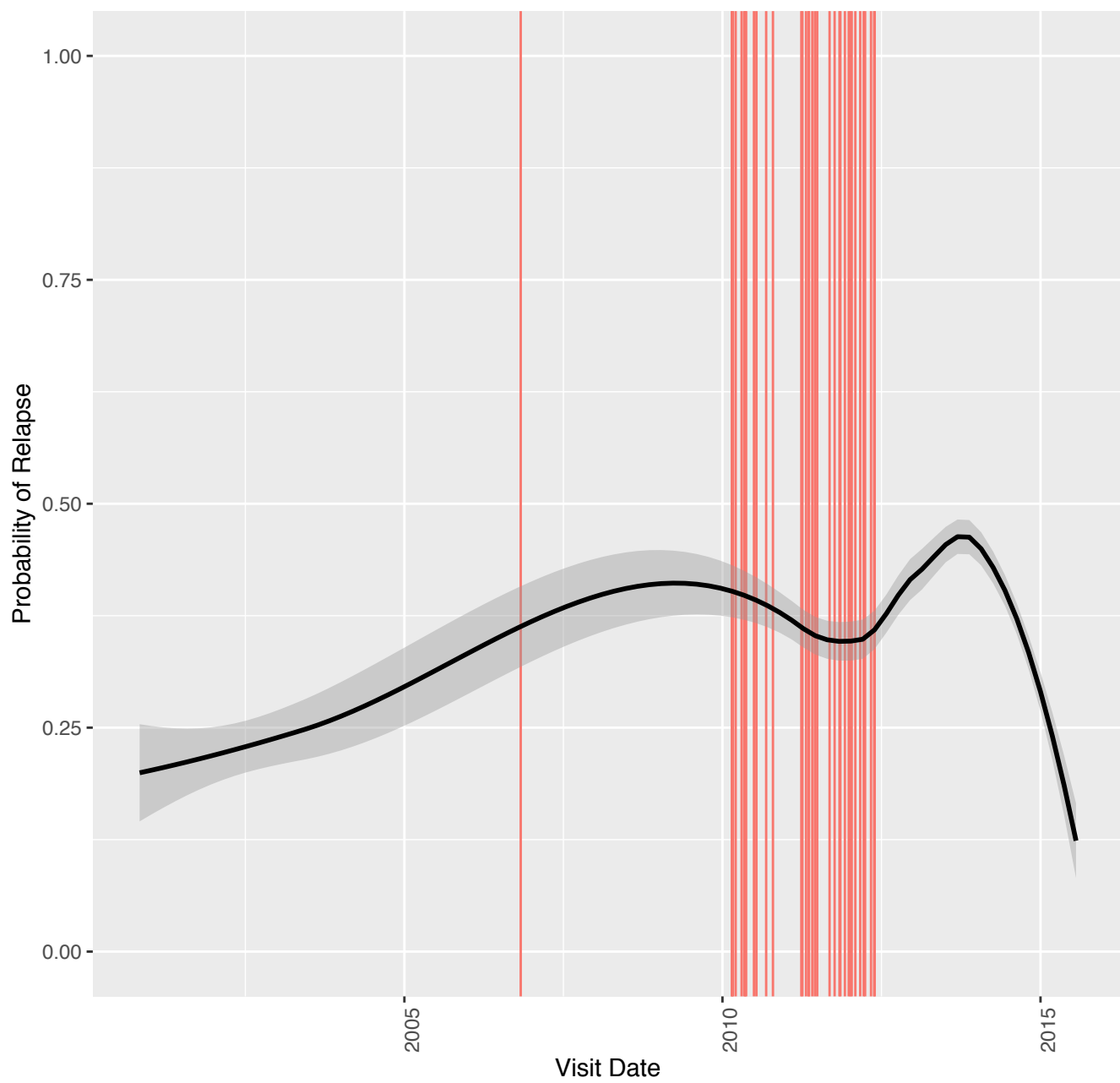

Patient ID: BWH-513624



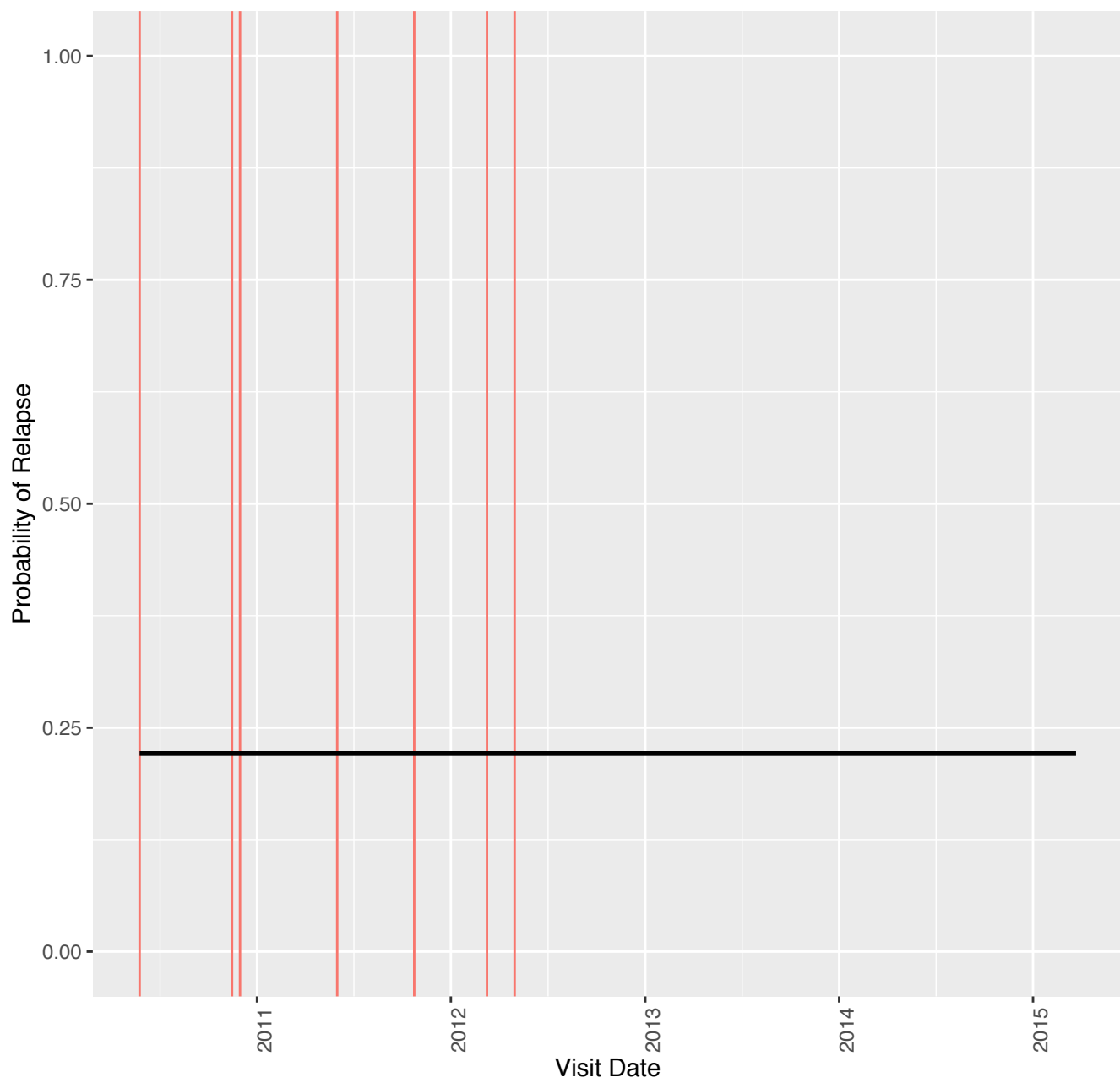

Patient ID: BWH-513781



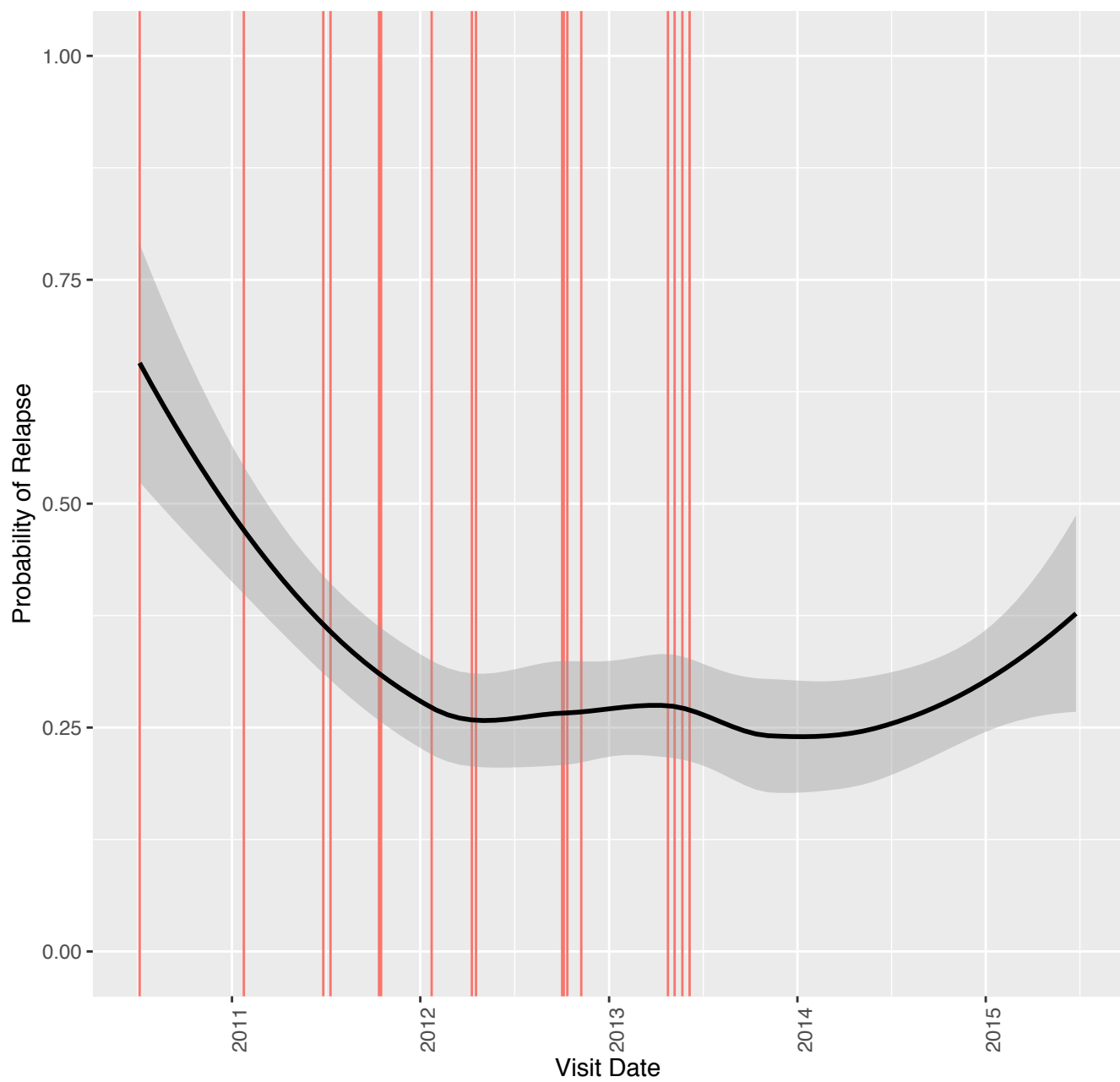

Patient ID: BWH-513856



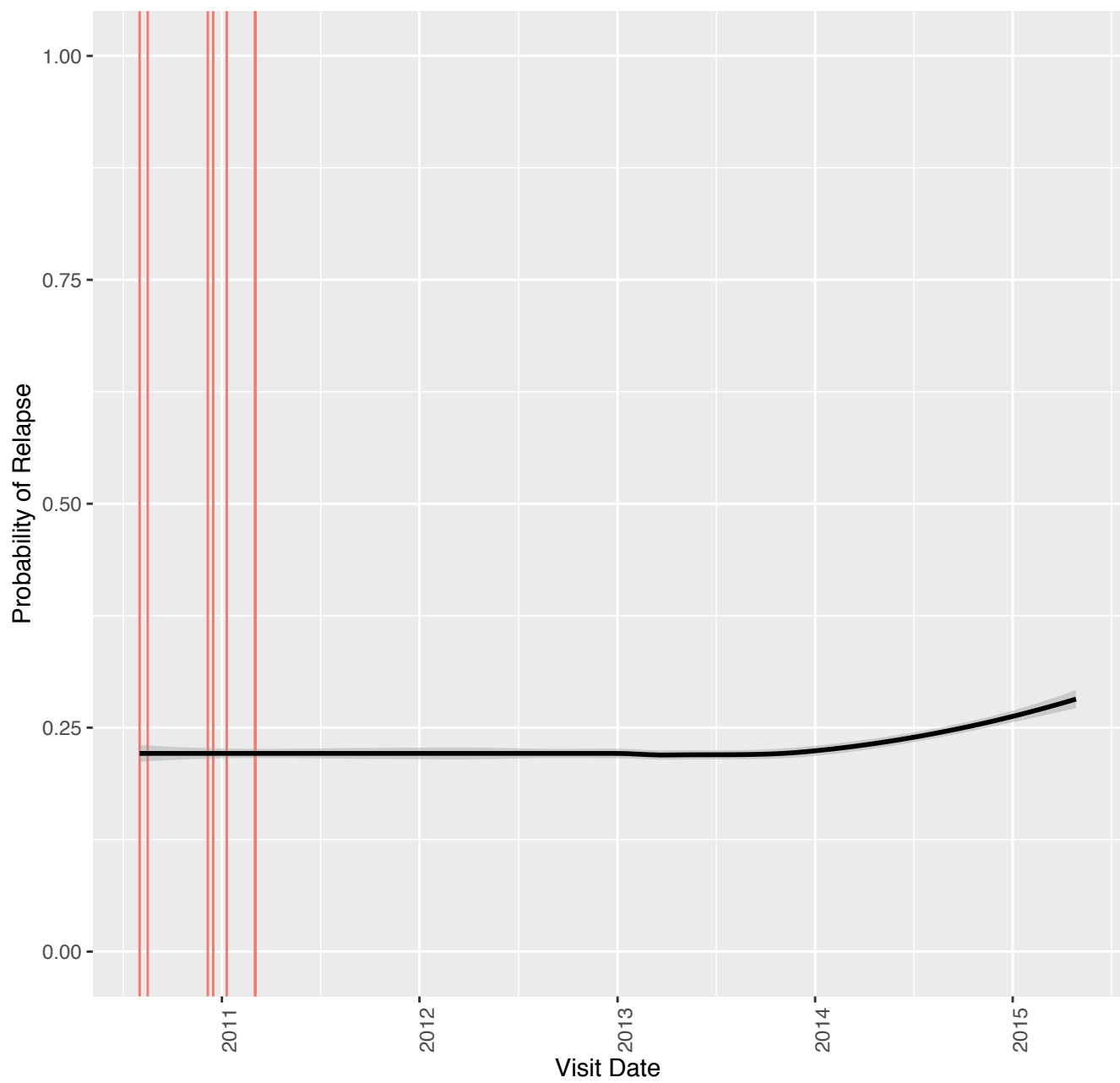

Patient ID: BWH-514018



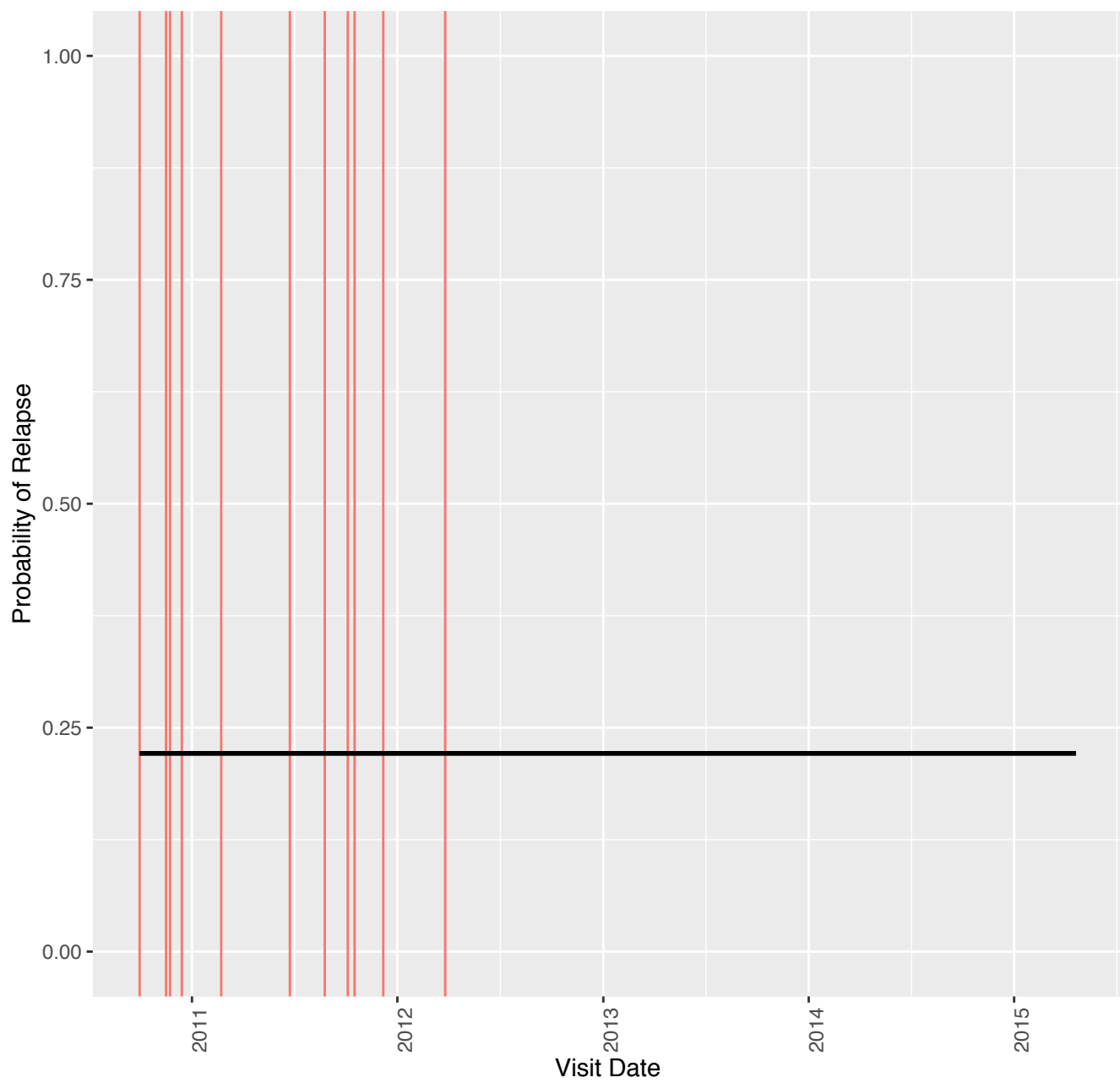

Patient ID: BWH-522746

