

Patient ID: BWH-481450

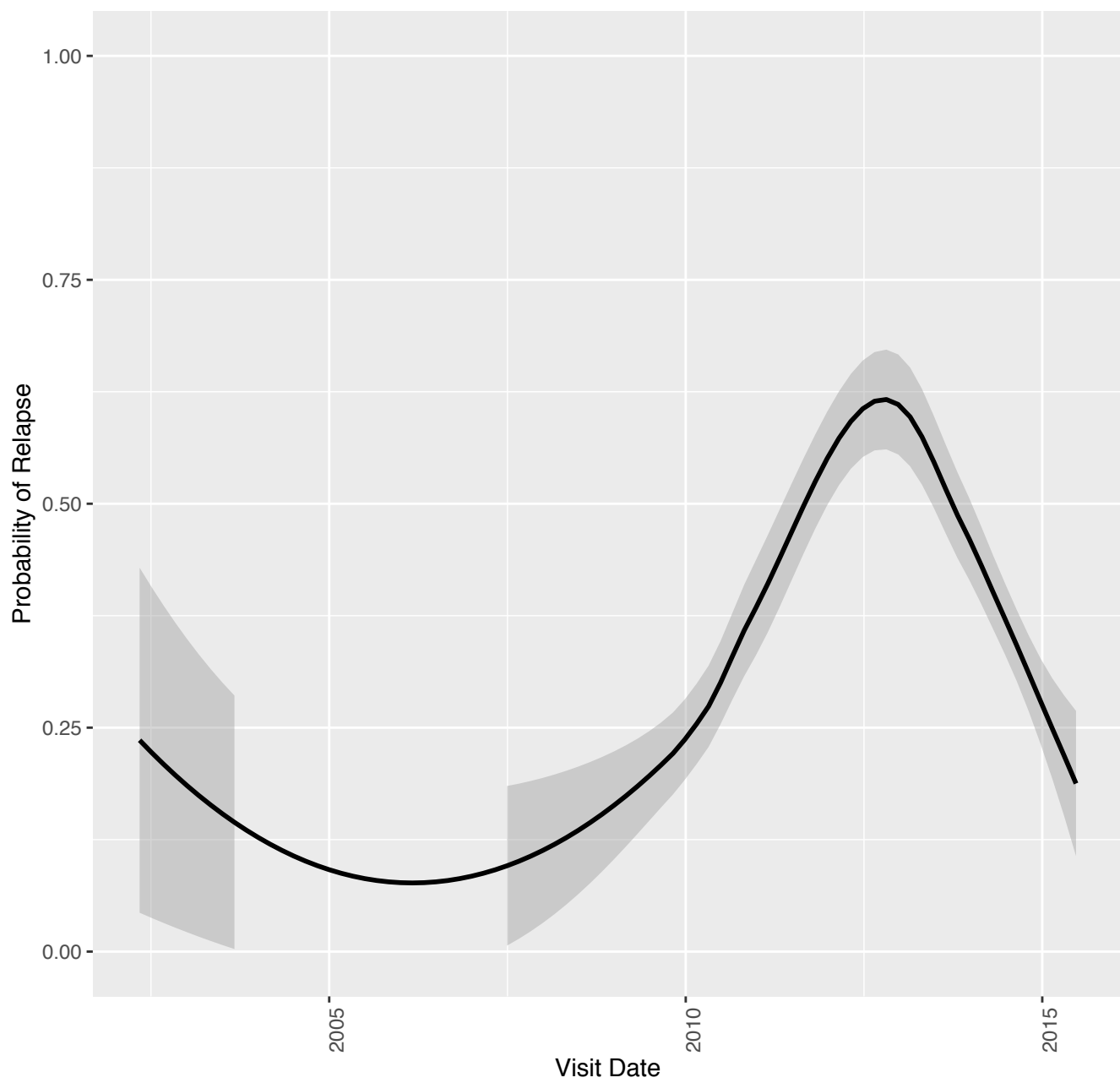

Patient ID: BWH-481665

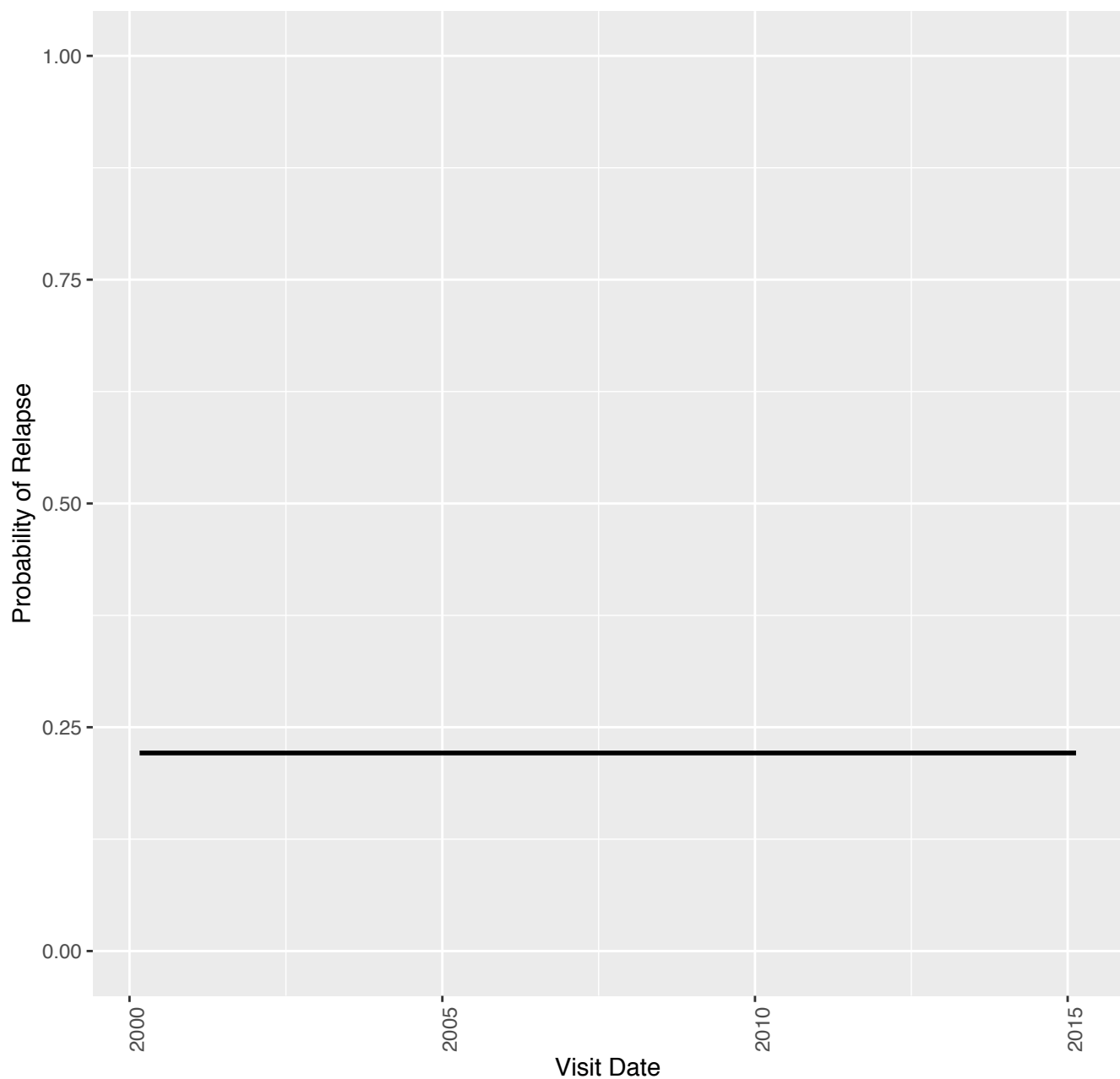

Patient ID: BWH-482293

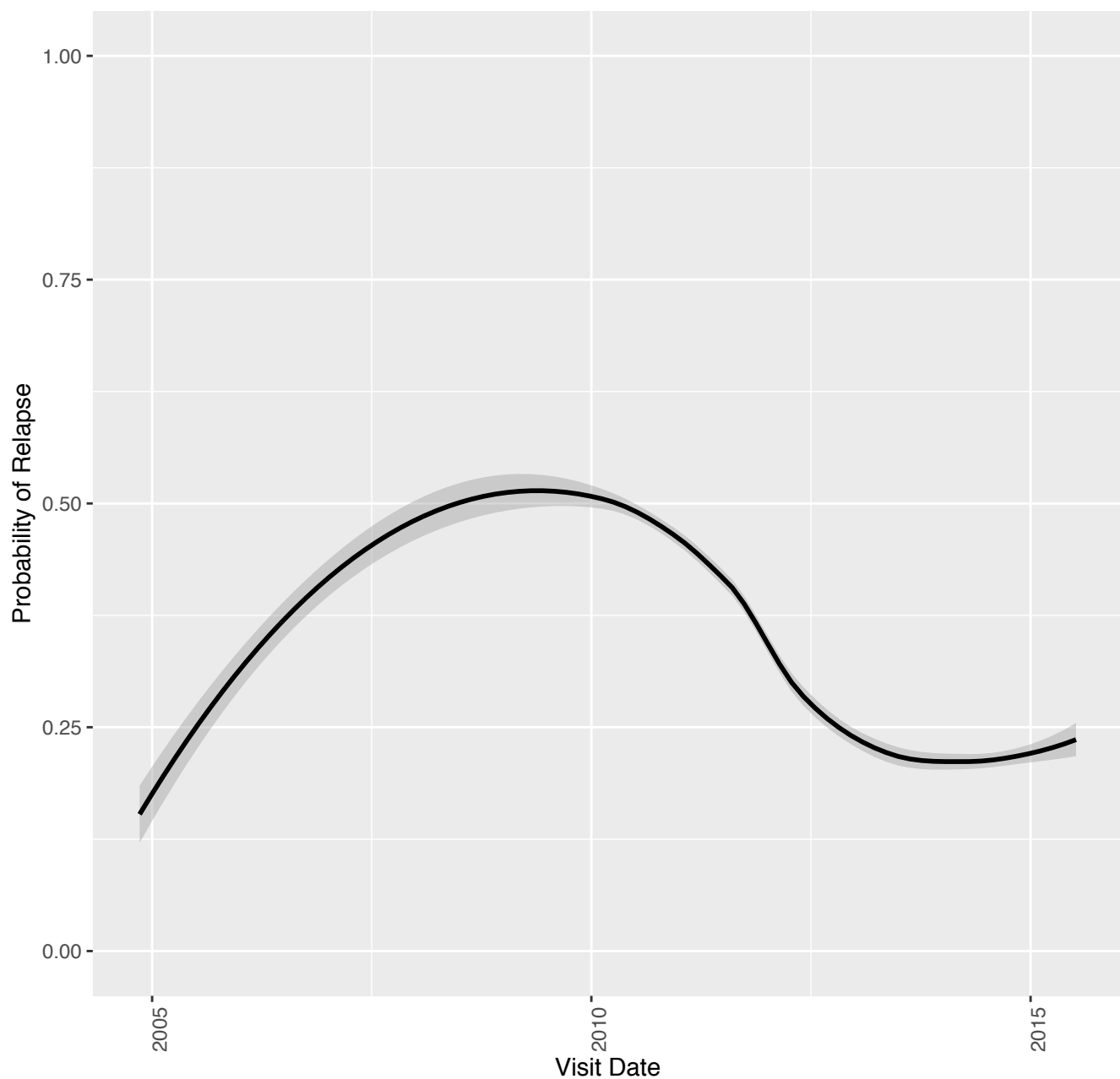

Patient ID: BWH-483407

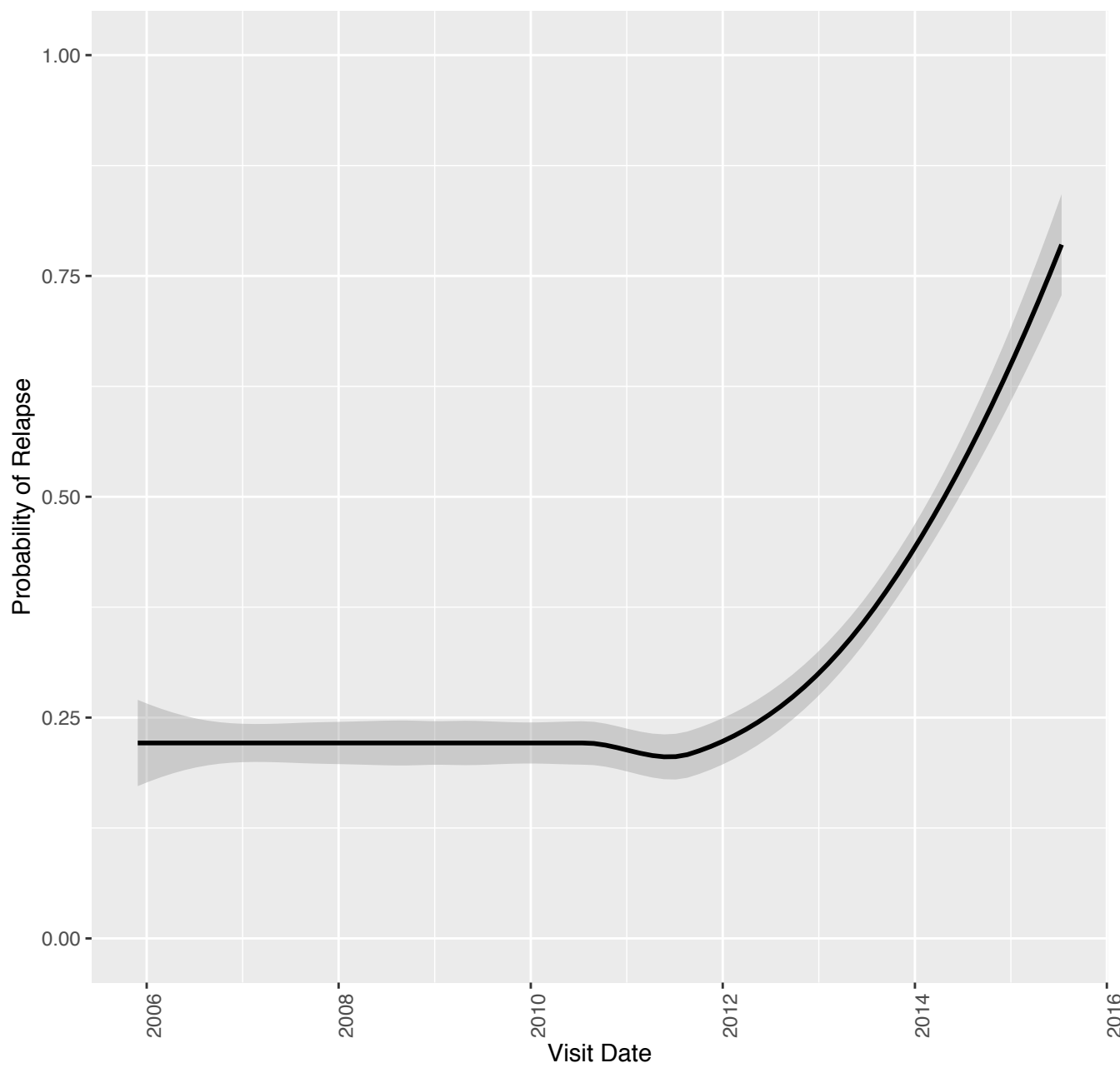

Patient ID: BWH-483527

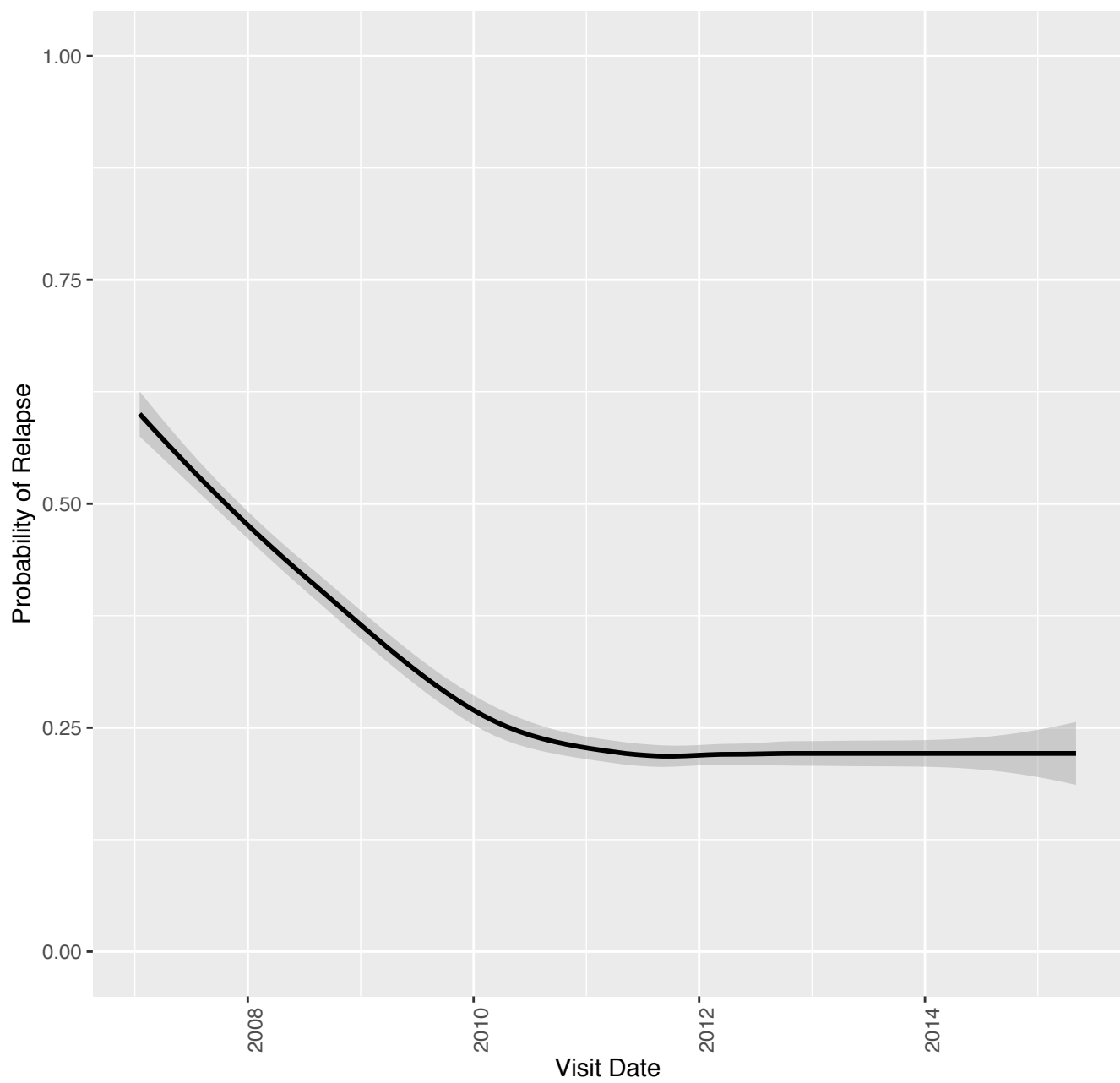

Patient ID: BWH-484315

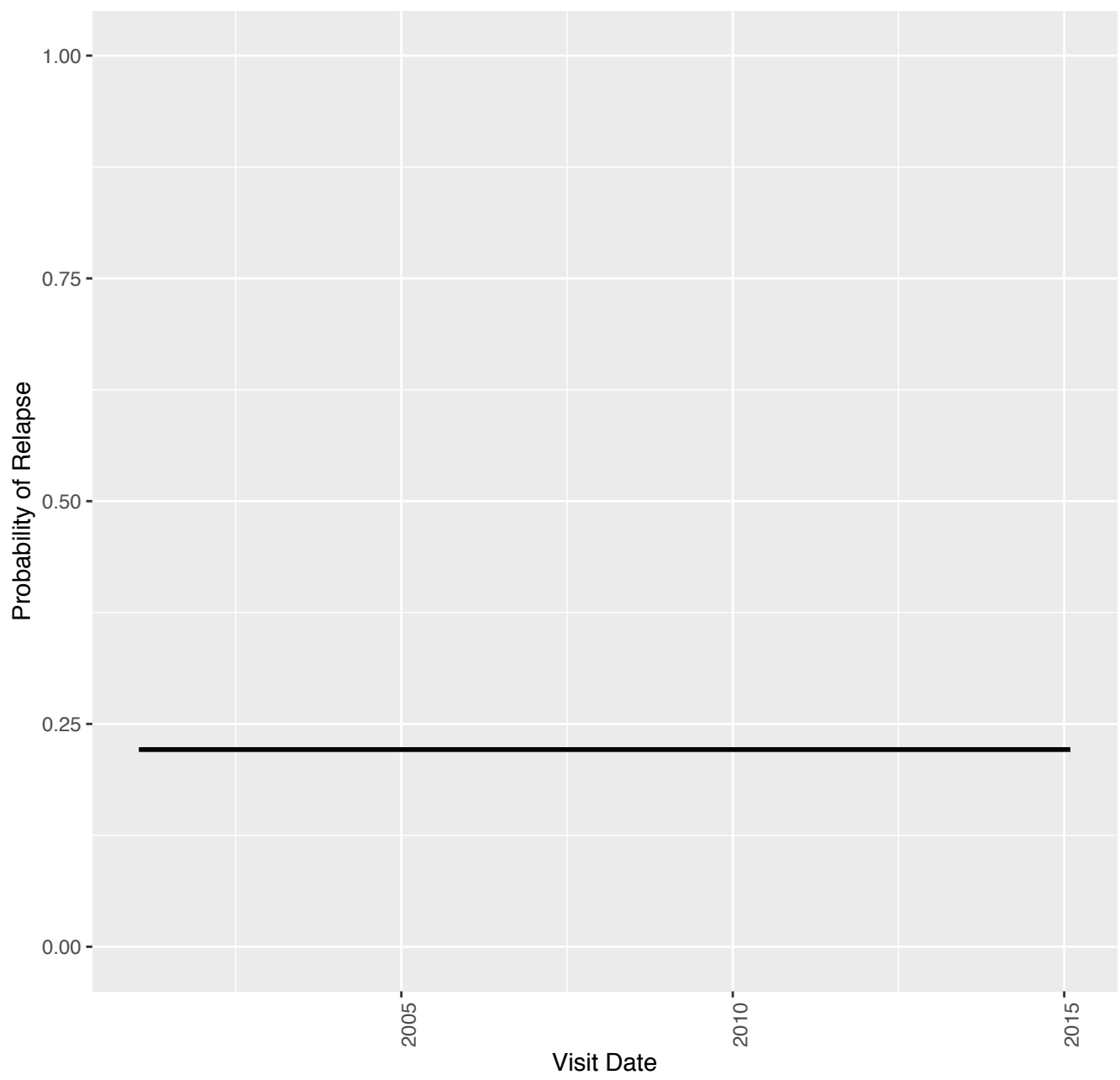

Patient ID: BWH-484835

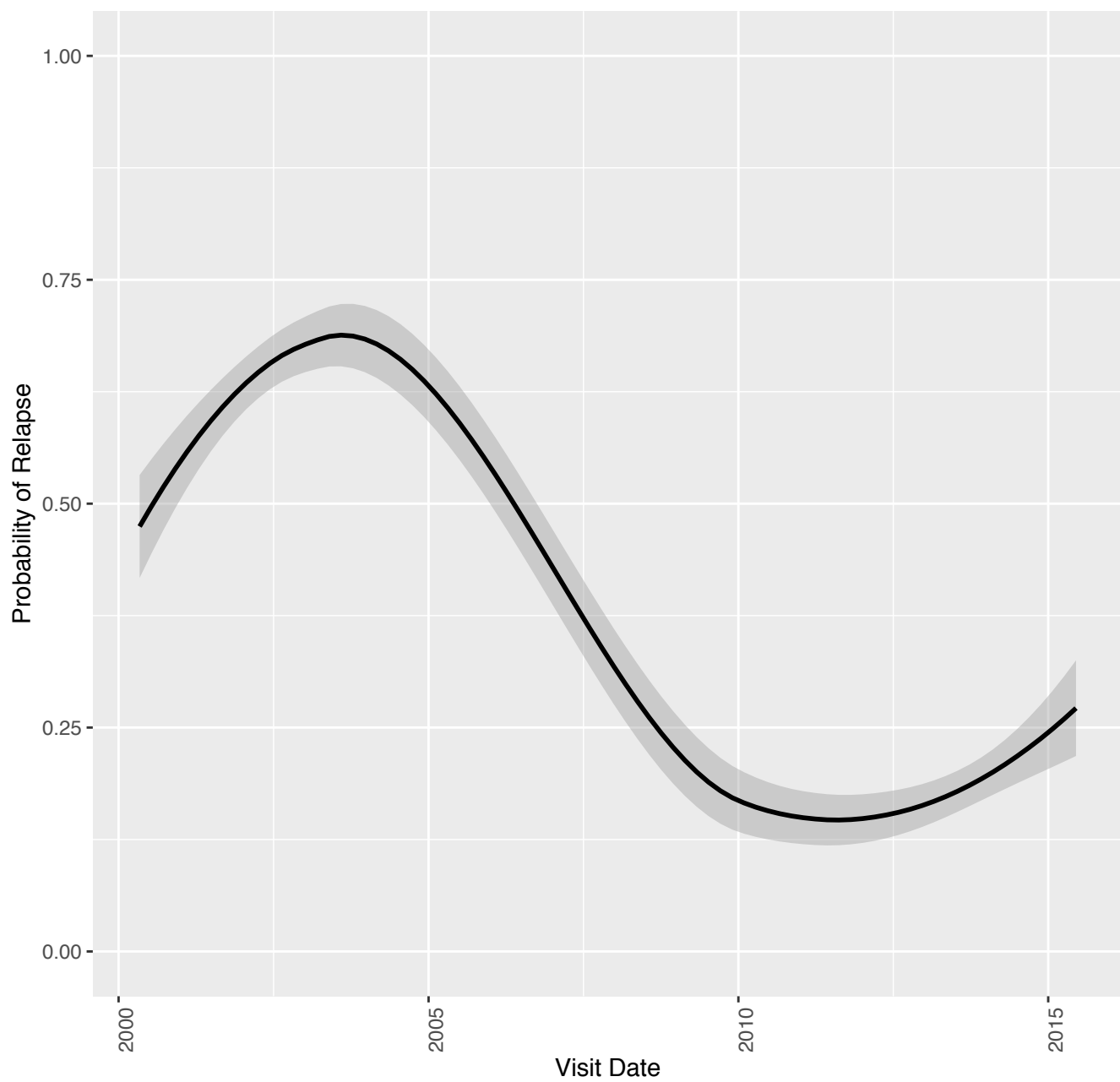

Patient ID: BWH-485506

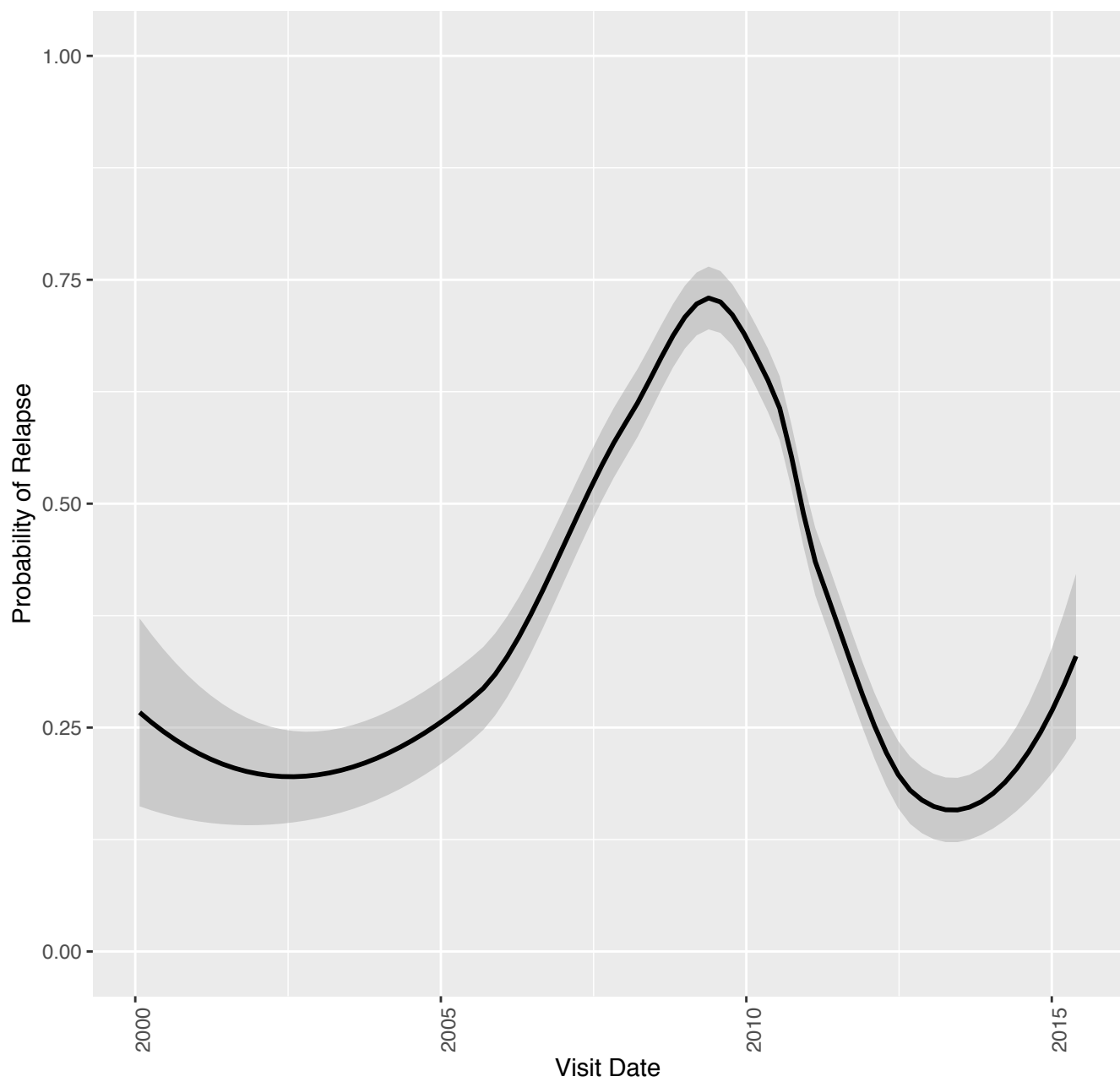



Patient ID: BWH-485804

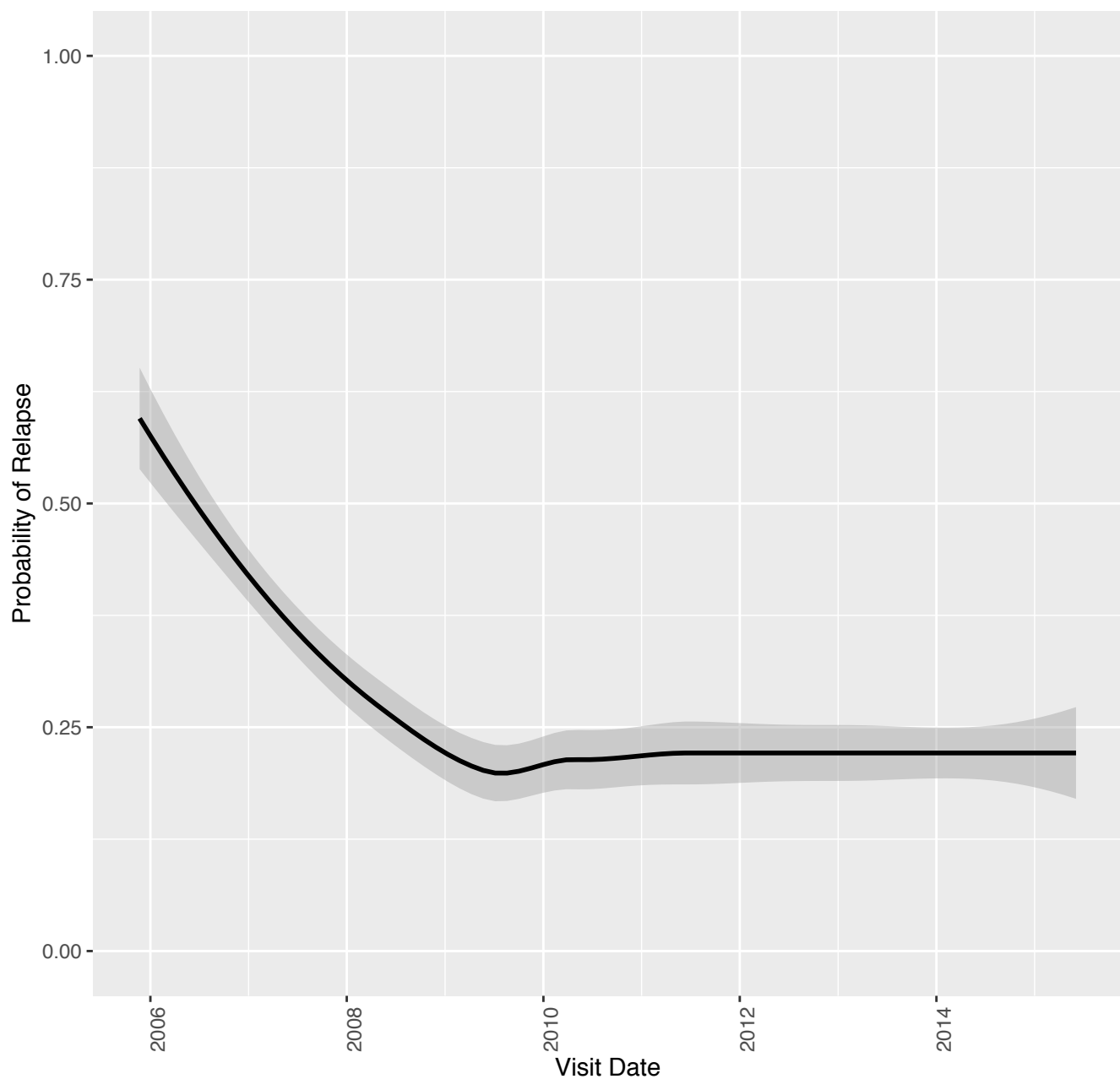

Patient ID: BWH-486461

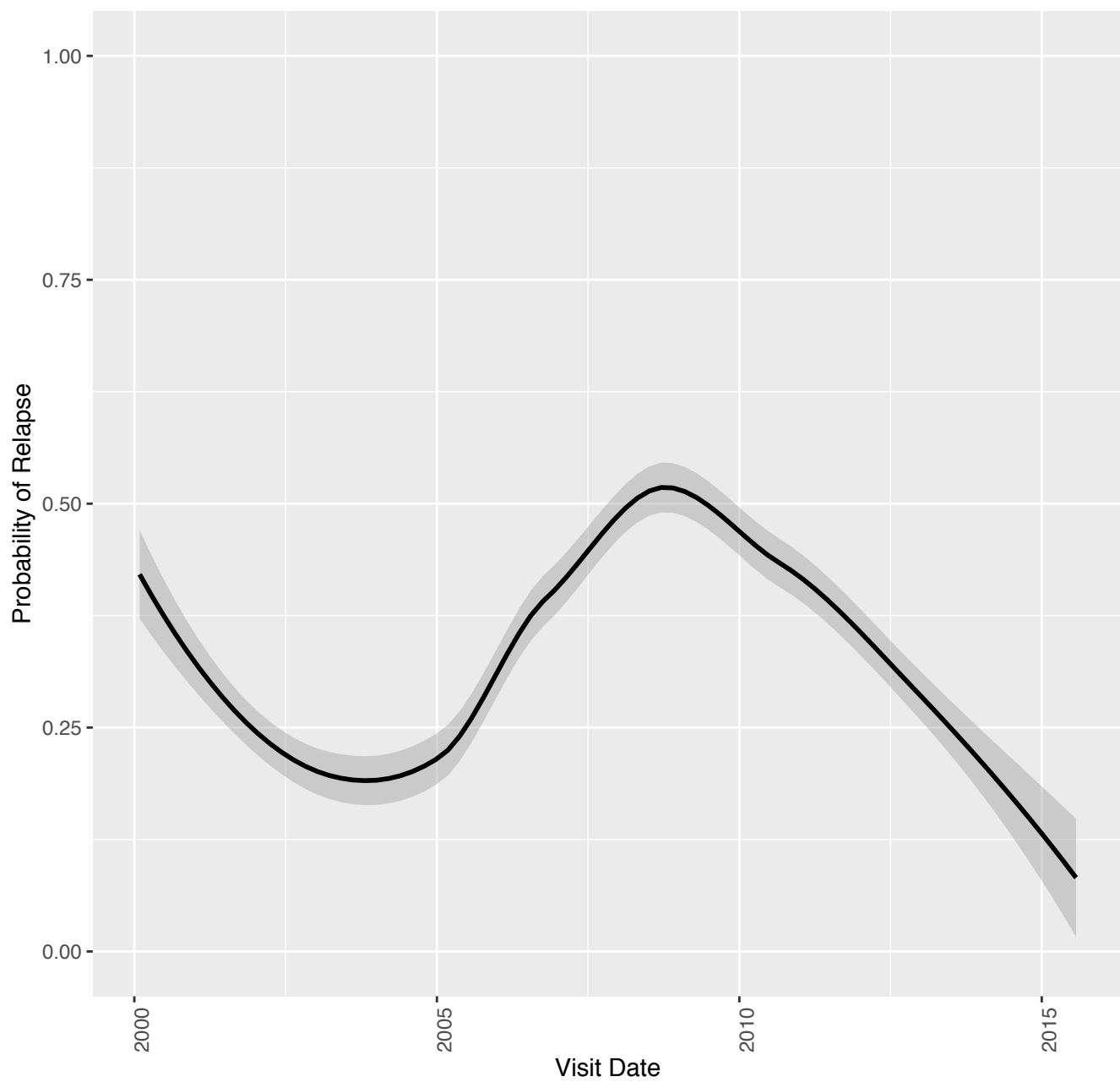

Patient ID: BWH-487063

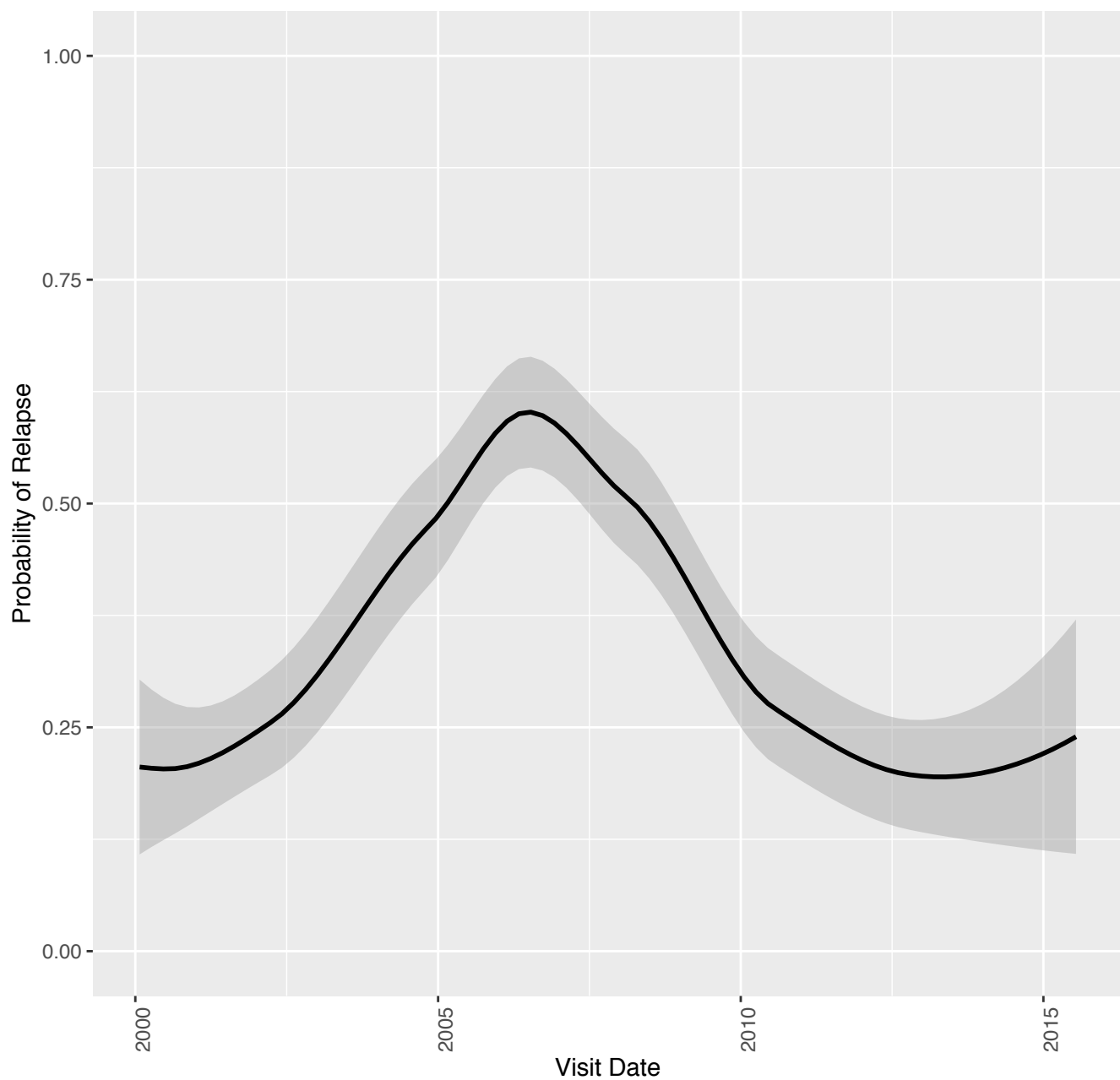

Patient ID: BWH-488872

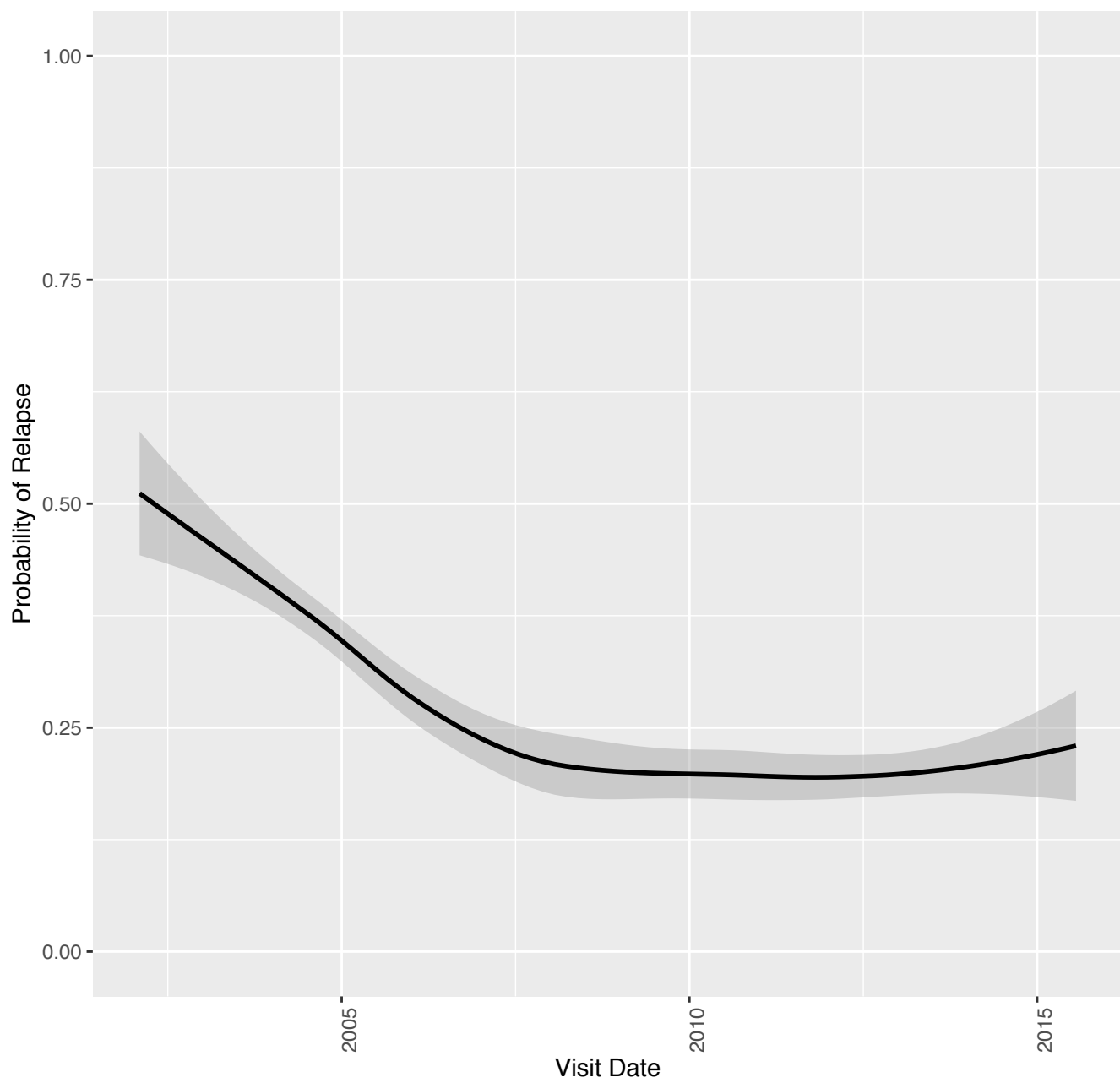

Patient ID: BWH-489054

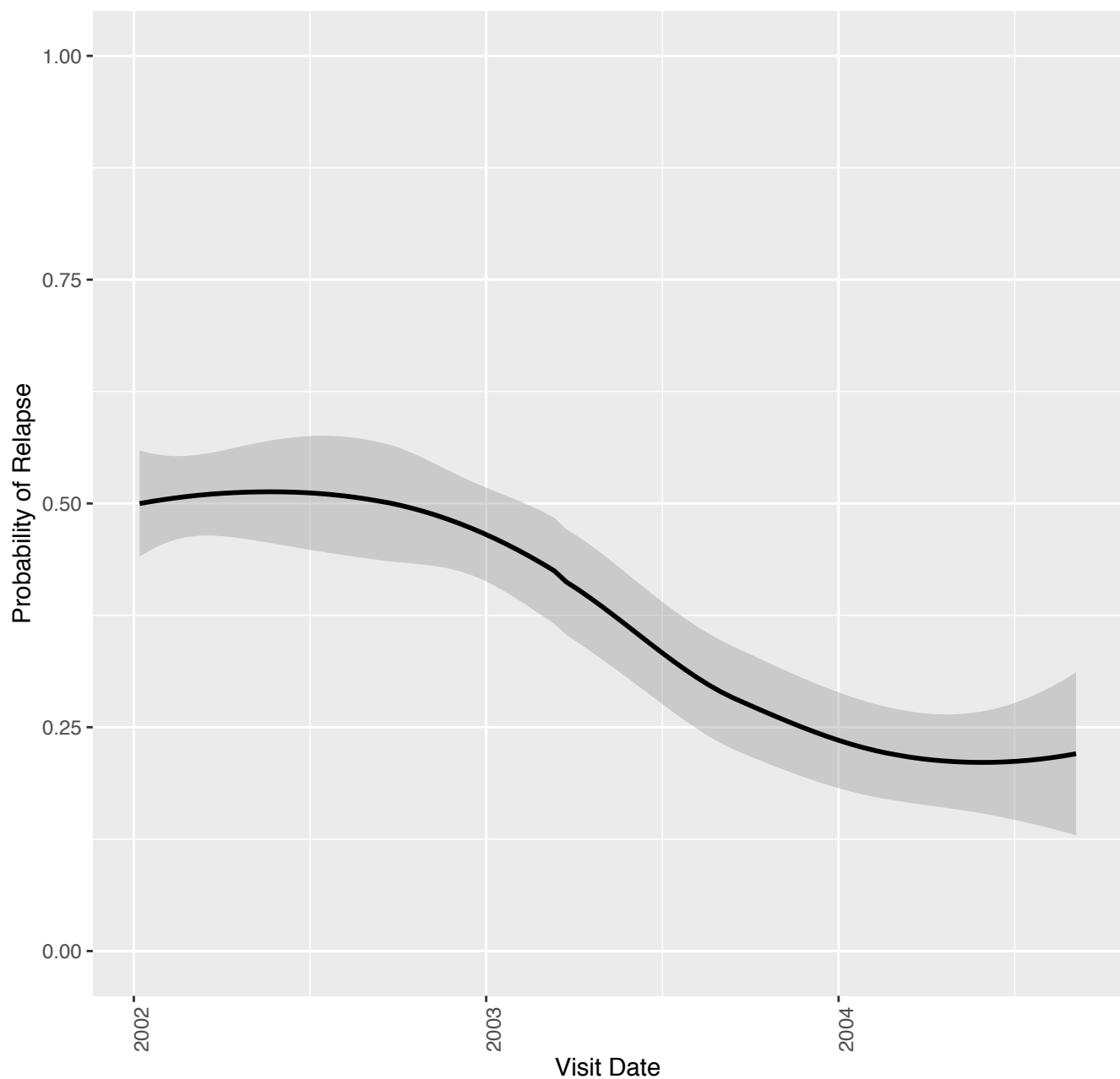

Patient ID: BWH-491106

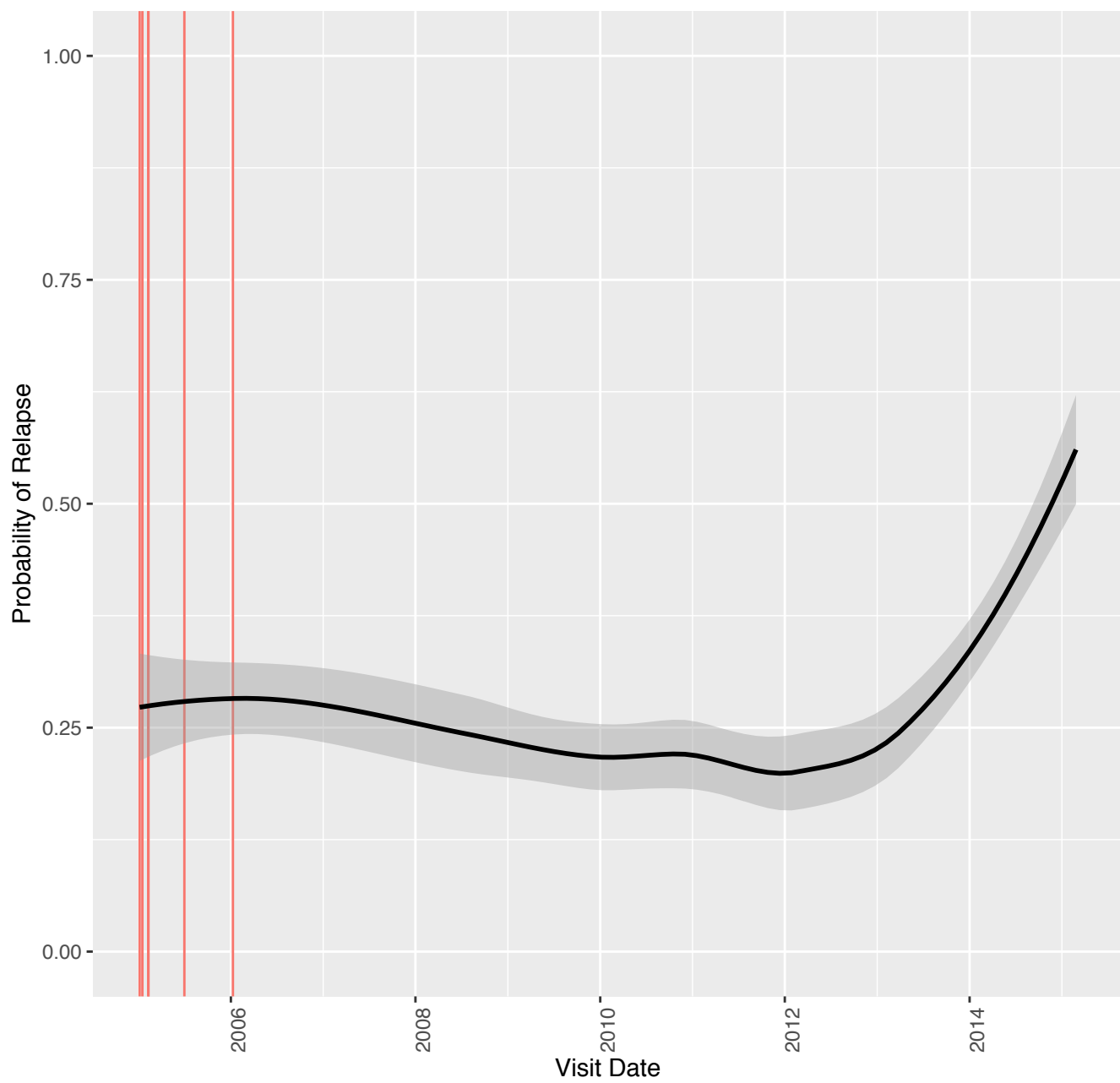

Patient ID: BWH-492416

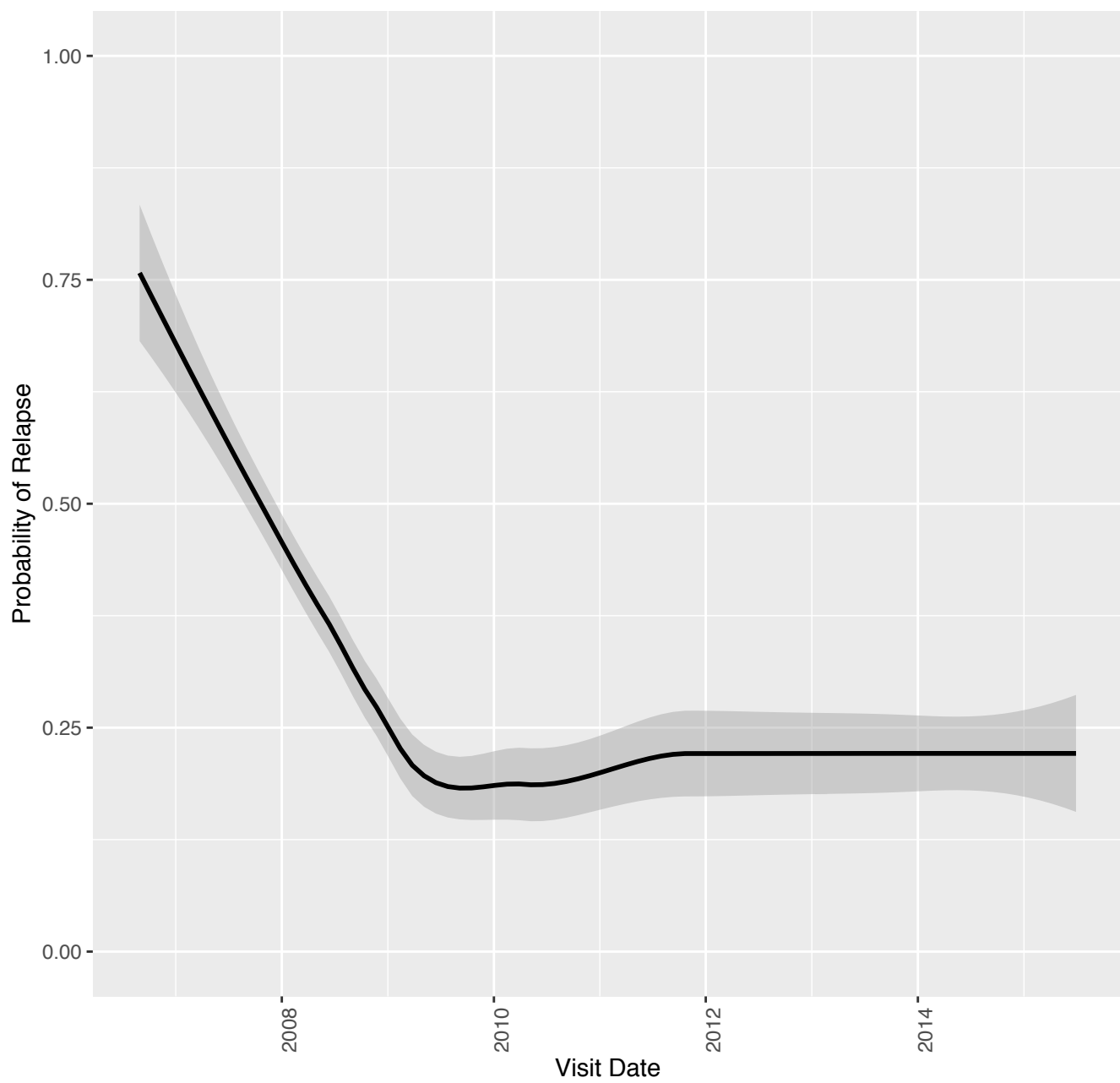

Patient ID: BWH-493354

