



Jim Halpert

Age : 44

Sex : Male



PID : 555
Apt ID : 2025252
Ref. By : **Dr. Hiren Shah**

Registered on:
02:31 PM 02 Dec, 2X
Reported on:
04:35 PM 02 Dec, 2X

X-RAY CHEST

X-Ray Chest - PA View

- Bronchovascular markings are prominent in bilateral lung fields.
- Rest of the visualised lung fields are normal.
- Bilateral hilum appears normal.
- Cardiac silhouette is normal.
- Both cp angles are normal.
- Visualised bones & soft tissues appear normal.



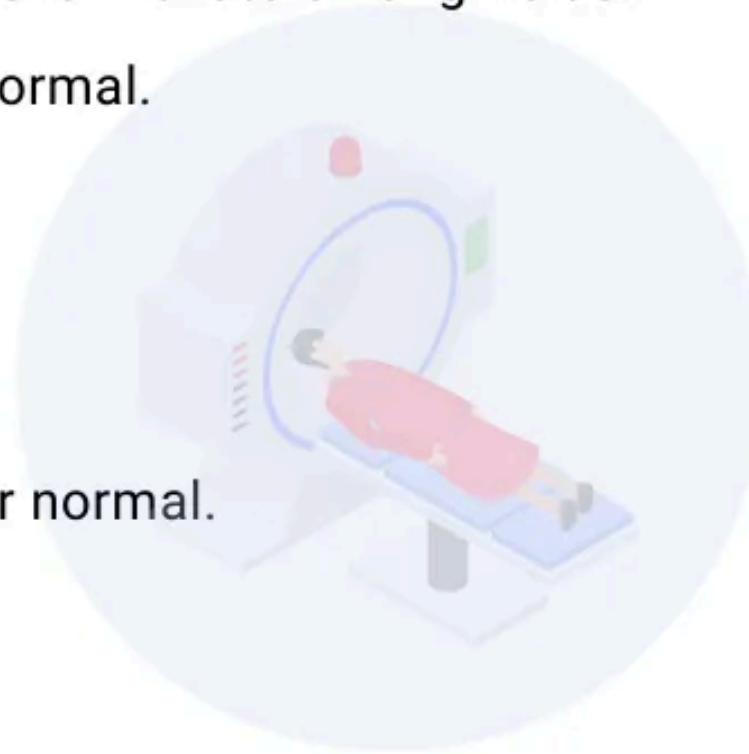

IMPRESSION

Above features are suggestive of bronchitis- likely allergic/infective.

ADVICE

Clinical correlation.



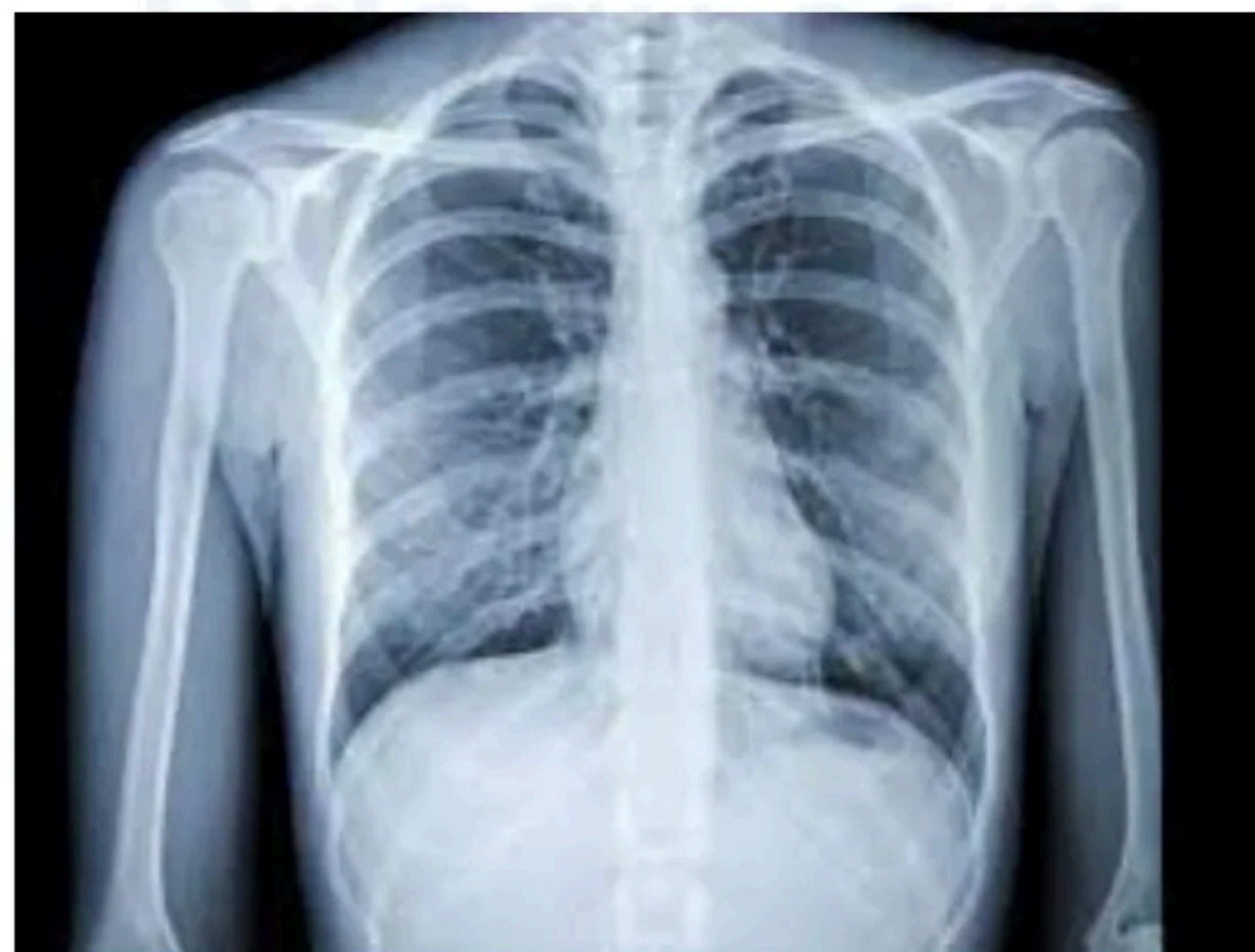

Thanks for Reference

****End of Report****

H. Oshatani

Radiologic Technologists
(MSC, PGDM)

Dr. Payal Shah

Dr. Payal Shah
(MD, Radiologist)

Dr. Vimal Shah

Dr. Vimal Shah
(MD, Radiologist)