Chest X-ray · UniMedCLIP · pooled (6 datasets, n=37,938)

By dataset



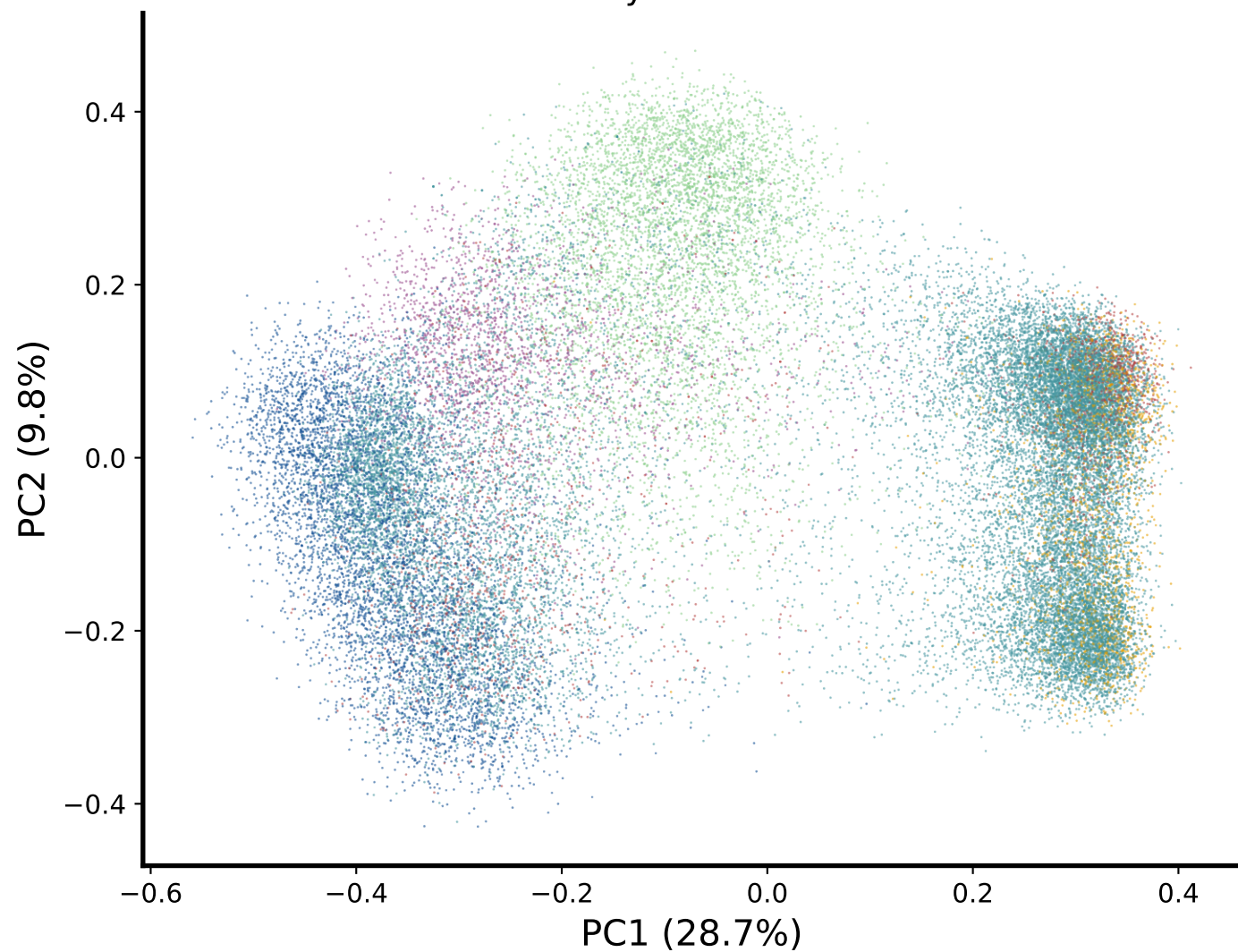

Normal vs anomalous



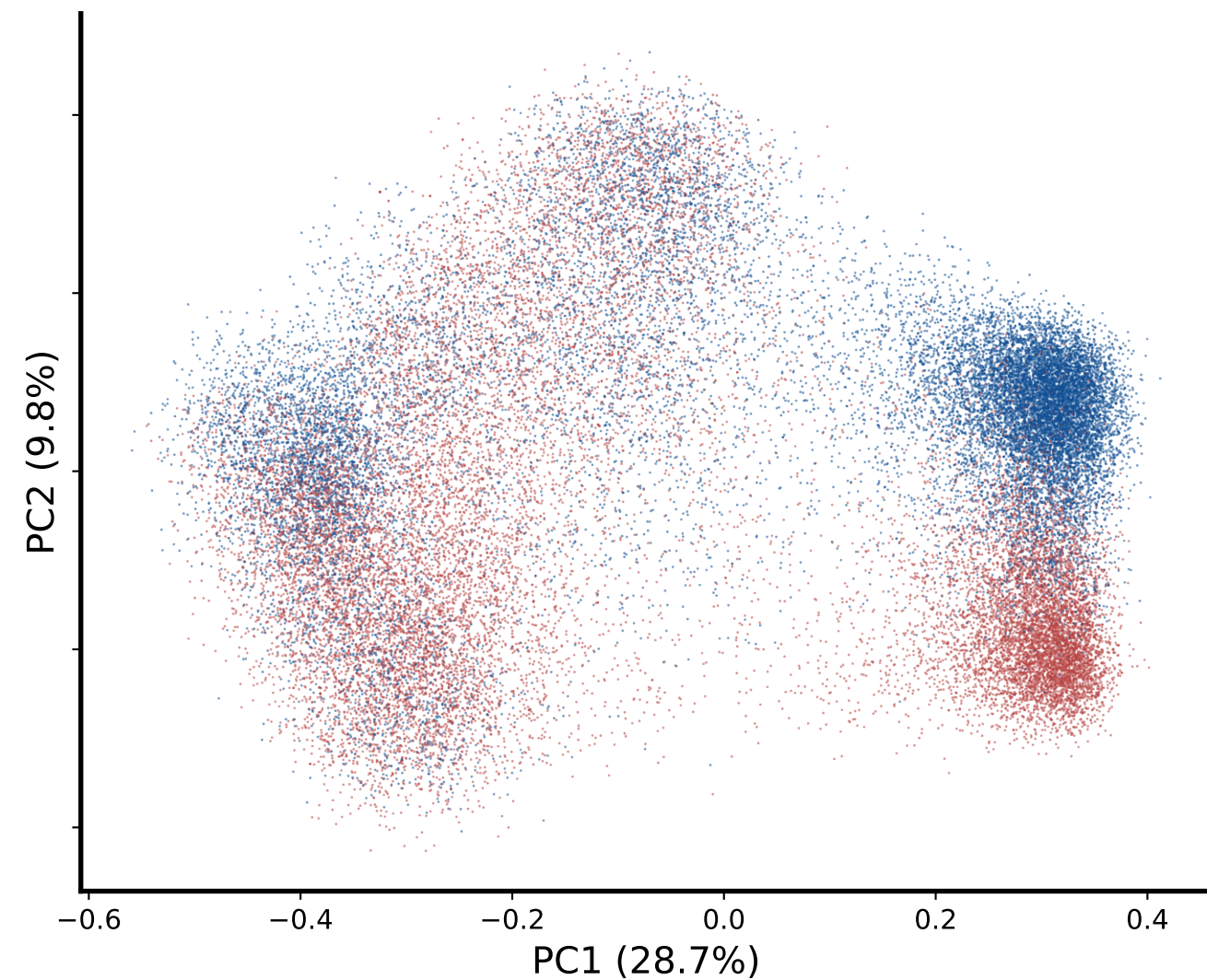

- cardiomegaly_set [train] (n=5,552)
- covid_affected_and_normal [train] (n=1,963)
- emphysema [train] (n=5,320)
- VinCXR [test] (n=2,000)
- RSNA [test] (n=2,000)
- COVID-19_Radiography_Dataset [test] (n=21,103)

- normal, label 0 (n=18,824)
- anomalous, label $\neq$ 0 (n=19,114)

Chest X-ray · UniMedCLIP
cardiomegaly_set [train] (n=5,552)



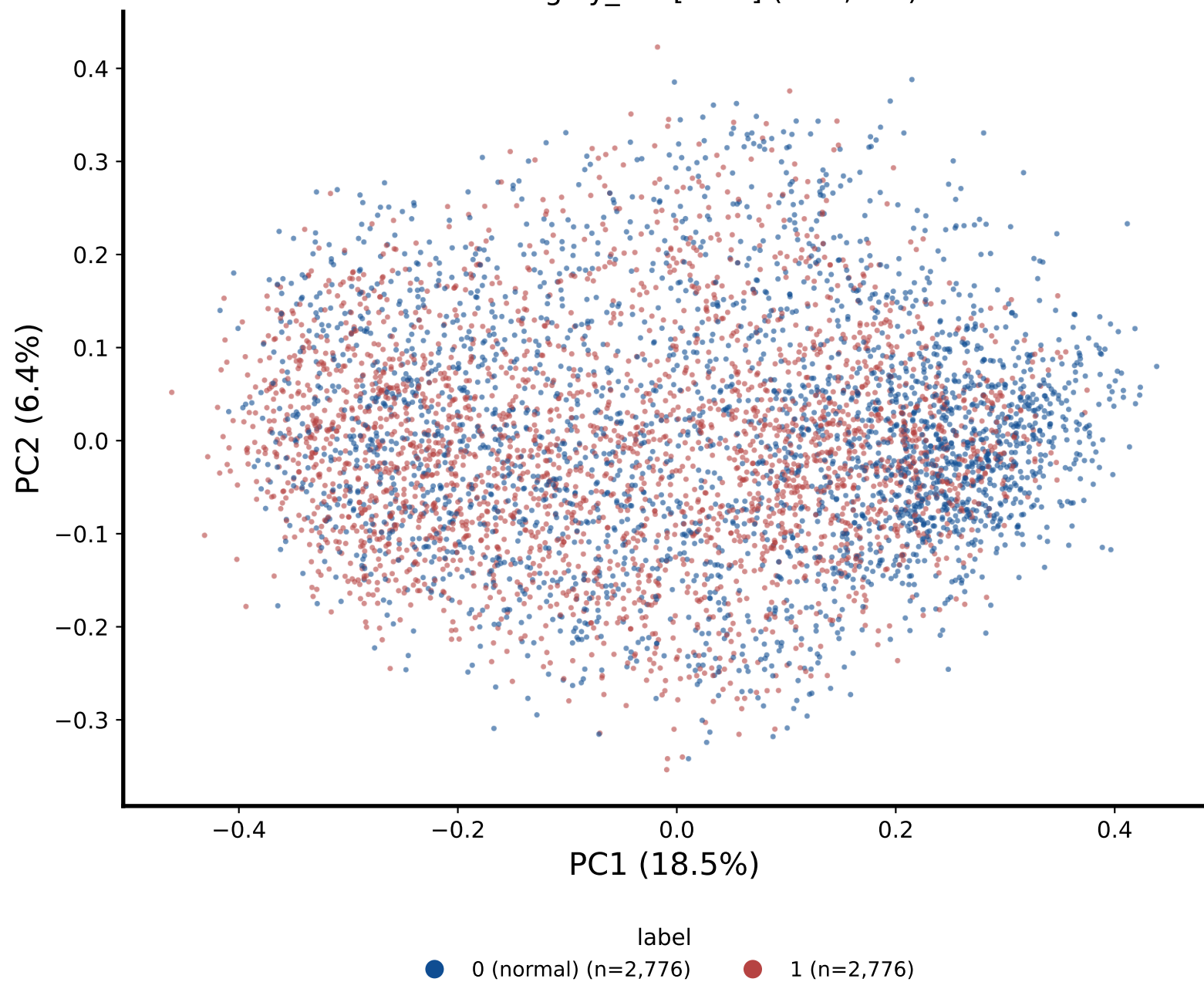

Chest X-ray · UniMedCLIP
covid_affected_and_normal [train] (n=1,963)



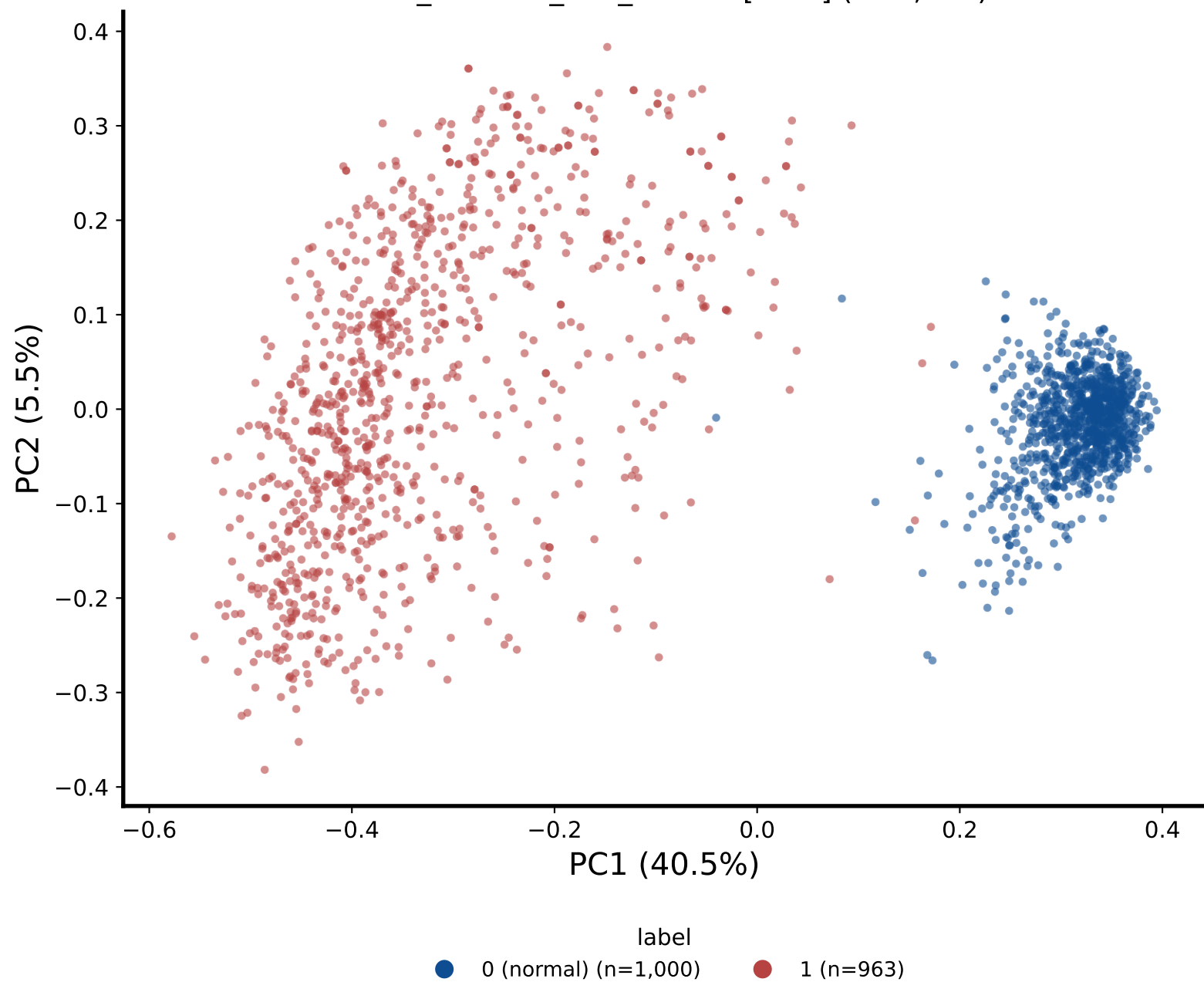

Chest X-ray · UniMedCLIP
emphysema [train] (n=5,320)



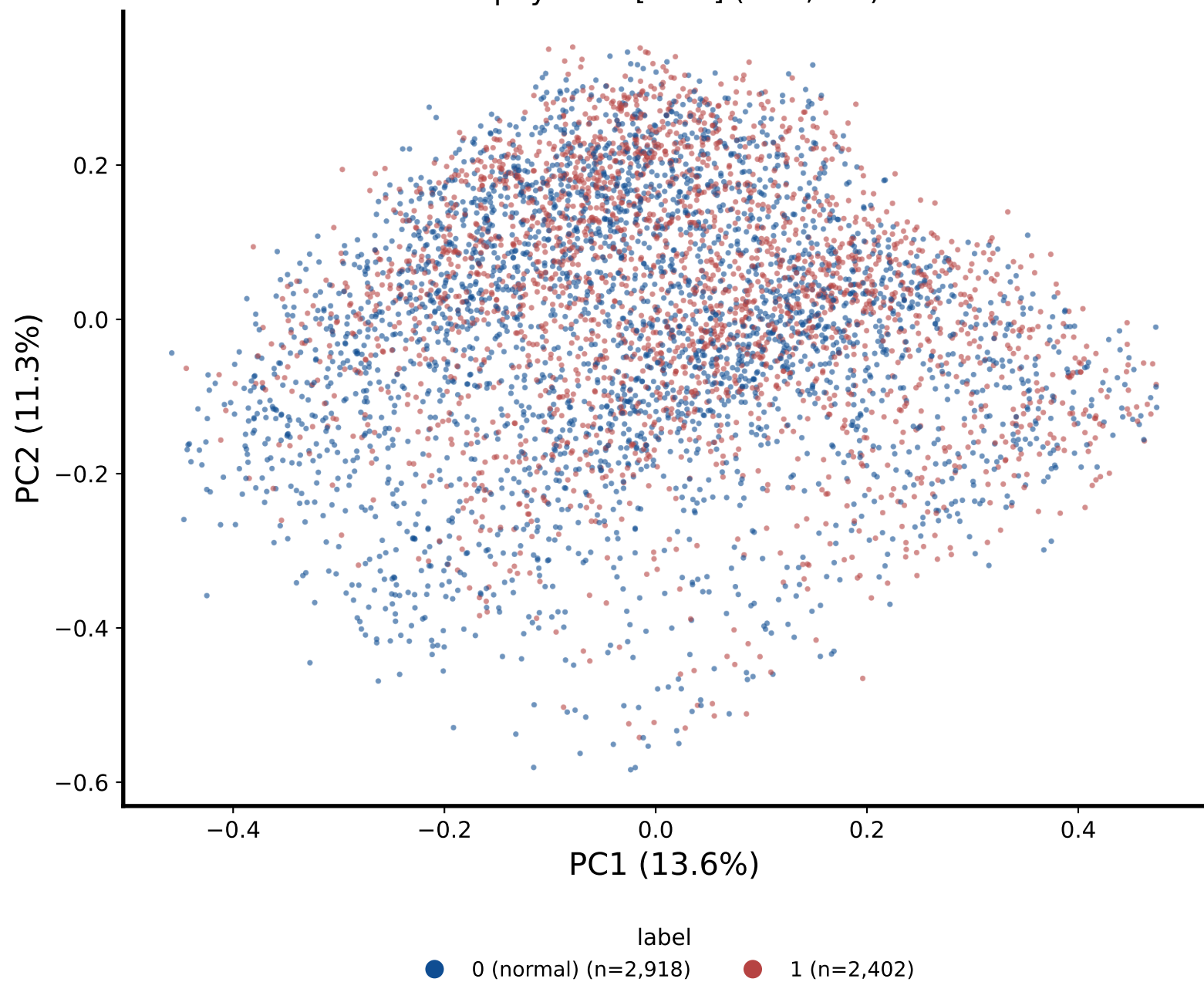

Chest X-ray · UniMedCLIP
VinCXR [test] (n=2,000)



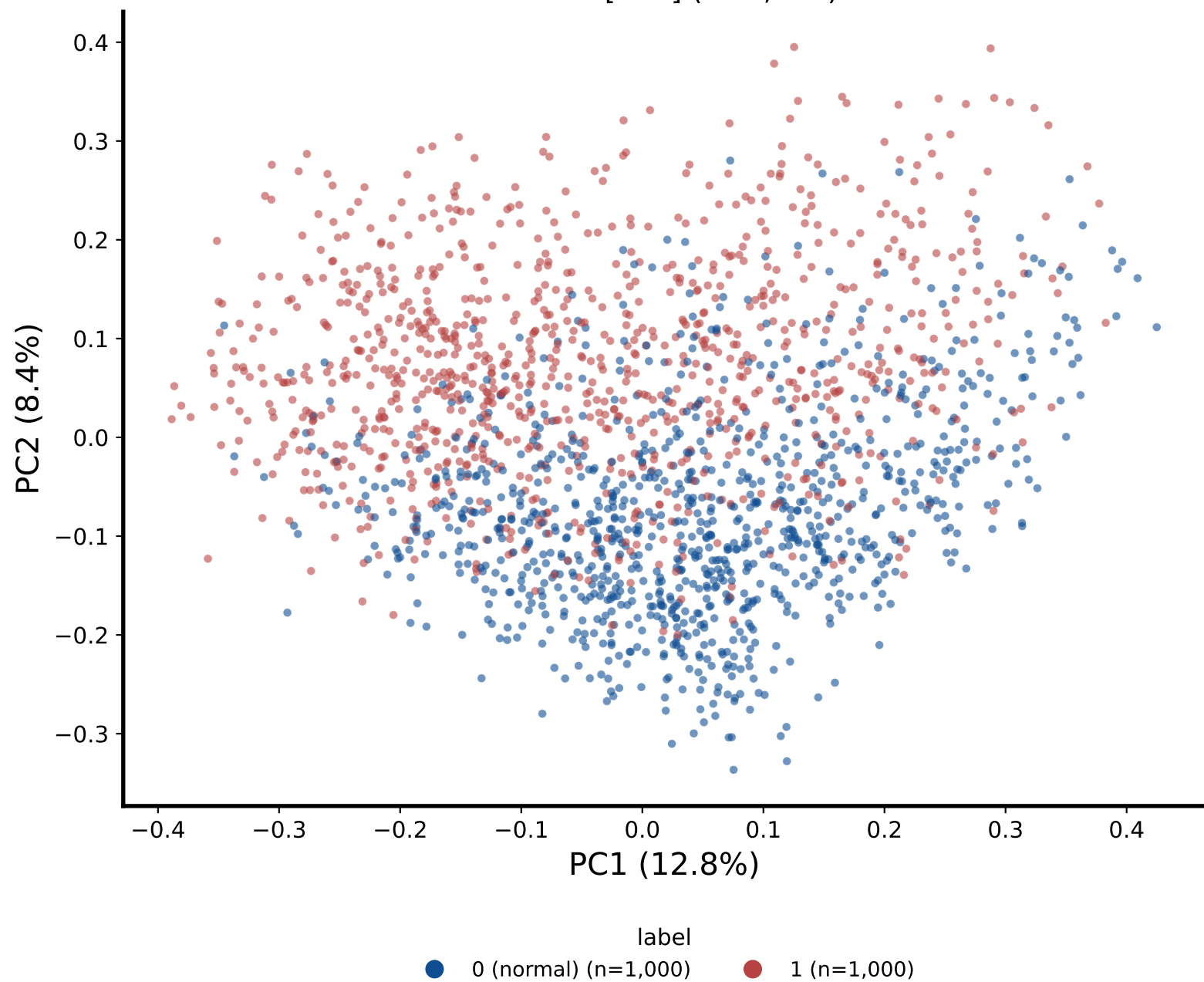

Chest X-ray · UniMedCLIP
RSNA [test] (n=2,000)



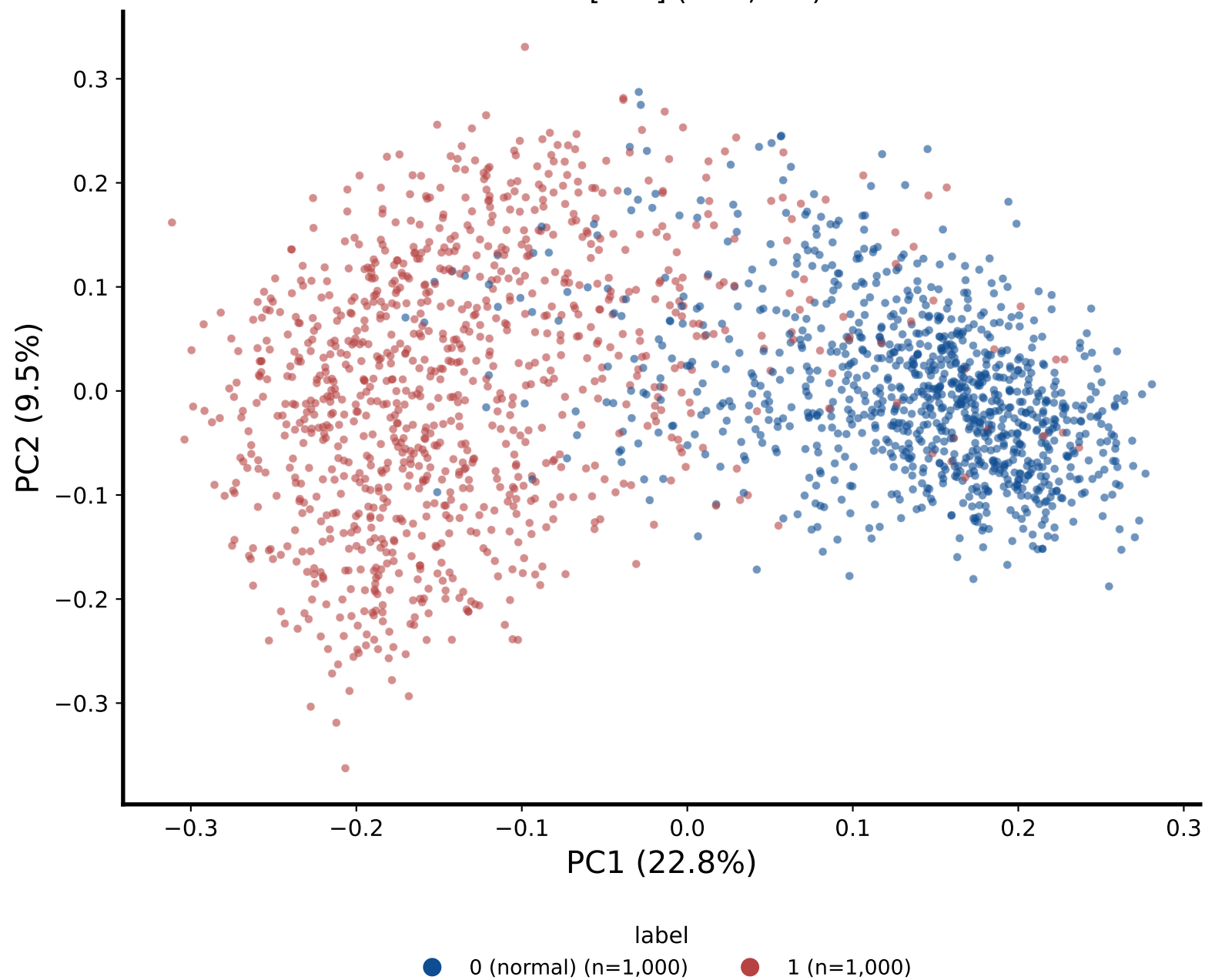

Chest X-ray · UniMedCLIP
COVID-19_Radiography_Dataset [test] (n=21,103)

