Nerve sheath tumor, low grade vs. Spindle and epithelioid tumor, high grade



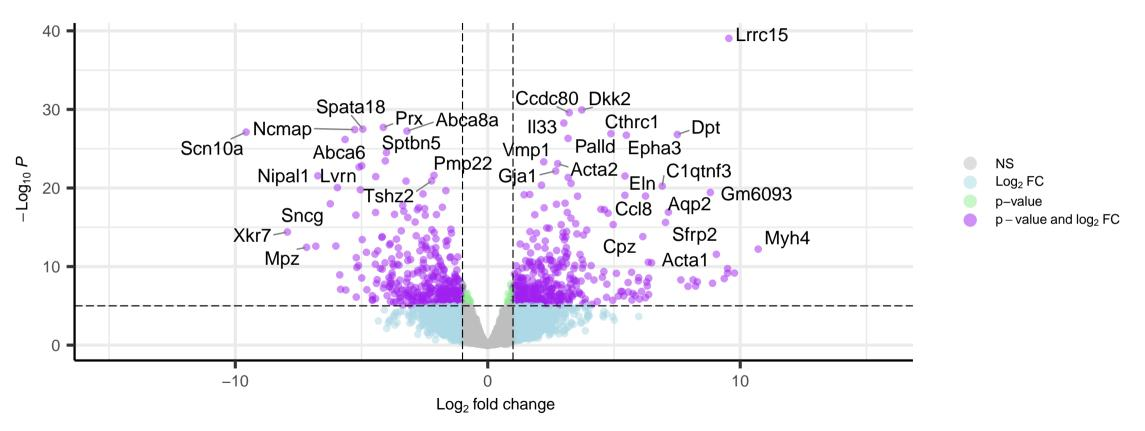

total = 15402 variables