Nerve sheath tumor, low grade vs. Spindle and epithelioid tumor, high grade

Of genotype: 4ko



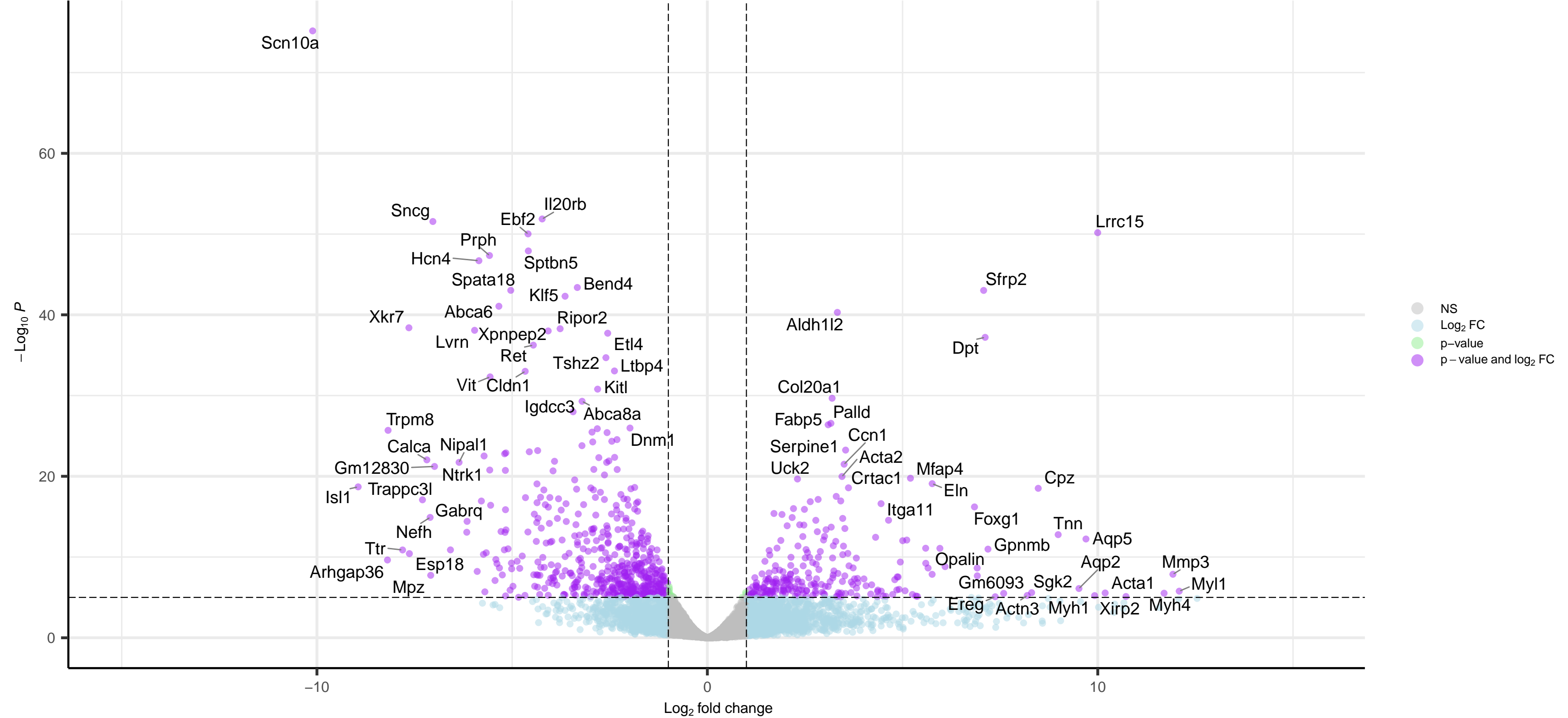

total = 16077 variables