<https://www.nationalgeographic.com/animals/article/photo-in-the-news-python-bursts-after-eating-gator-update> (image quality improved by ChatGPT)



SNAKE ANATOMY: INTERNAL & SKELETAL STRUCTURES



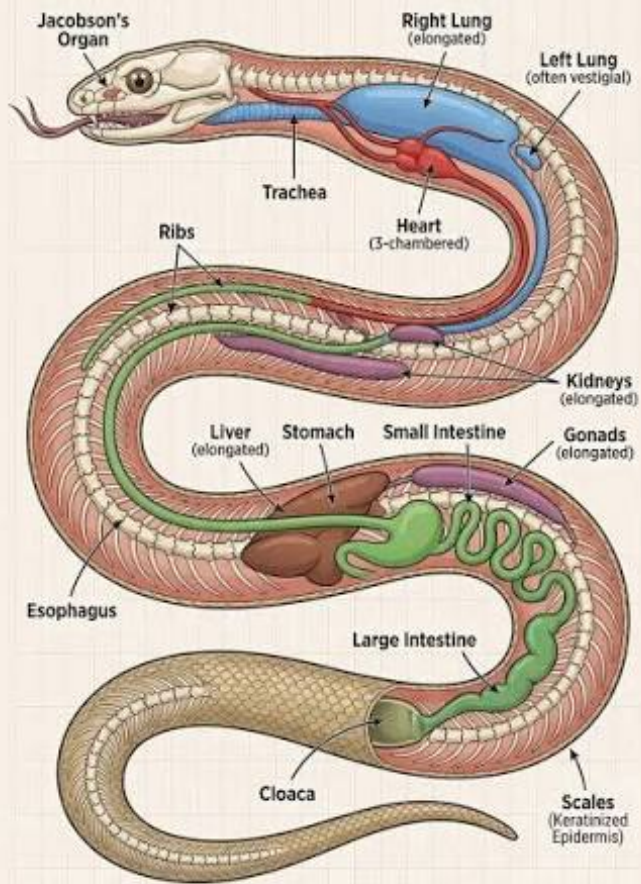

- | | | | | | |
|---------------------------------|-----------------------------------|-----------------------------------|--|---|---|
| 1. SKELETAL
(Bone/Cartilage) | 2. RESPIRATORY
(Lungs/Trachea) | 3. CIRCULATORY
(Heart/Vessels) | 4. DIGESTIVE
(Stomach/
Intestines/Liver) | 5. EXCRETORY/
REPRODUCTIVE
(Kidneys/Gonads) | 6. SENSORY
(Eye/Tongue/
Jacobson's Organ) |
|---------------------------------|-----------------------------------|-----------------------------------|--|---|---|



Snake Poop



cobra
(Elapidae)



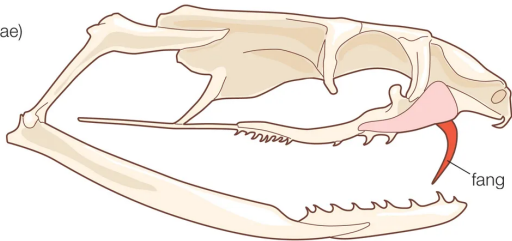

pit viper
(Crotalinae)



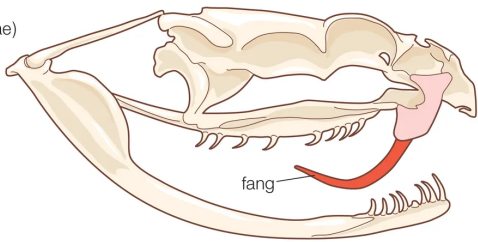

rear-fanged snake
(Colubridae)



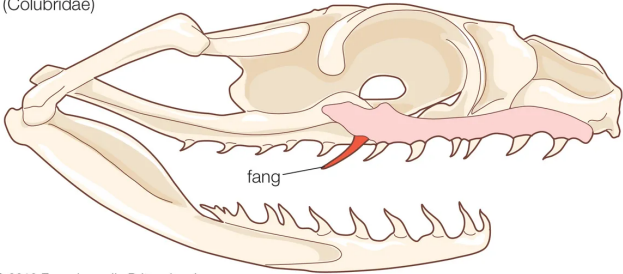

© 2012 Encyclopædia Britannica, Inc.

