

Inflammatory TAM

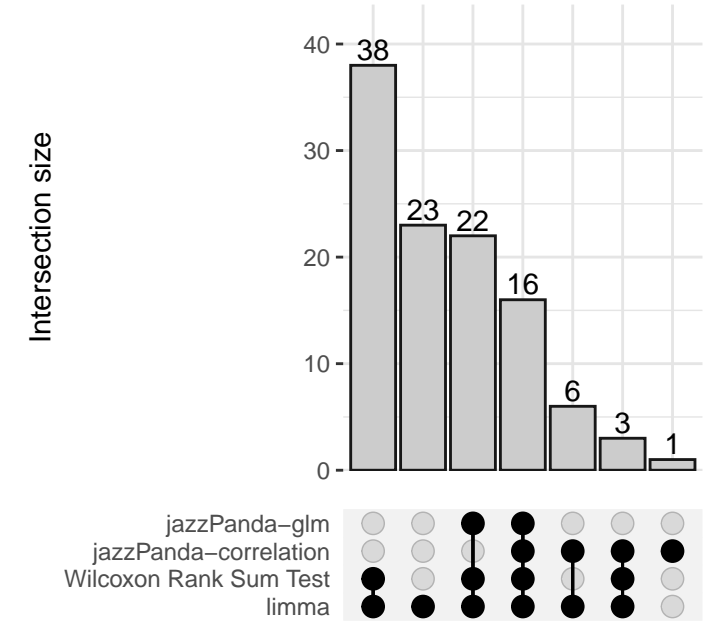

Activated T cell

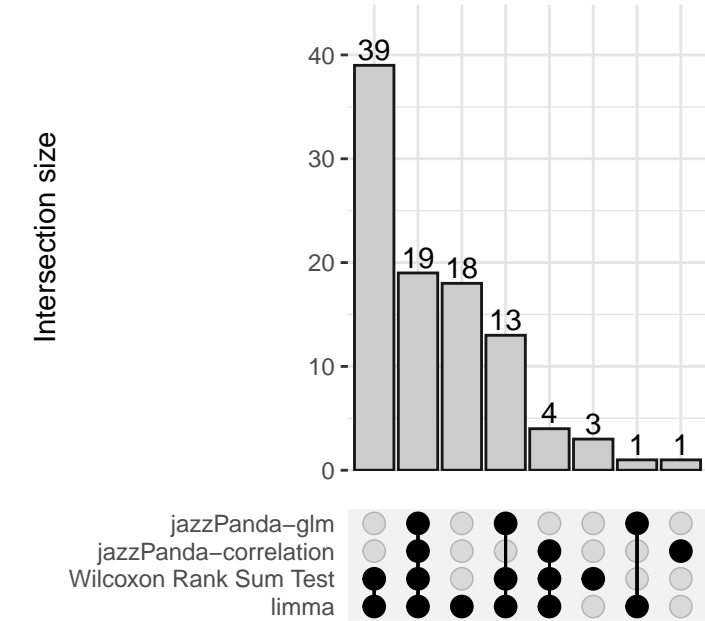

Alveolar macrophage

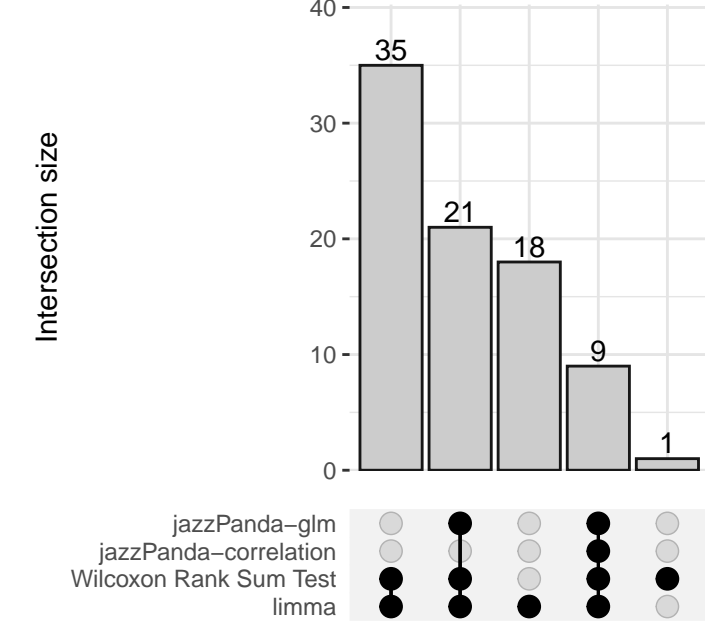

Tumor epithelial

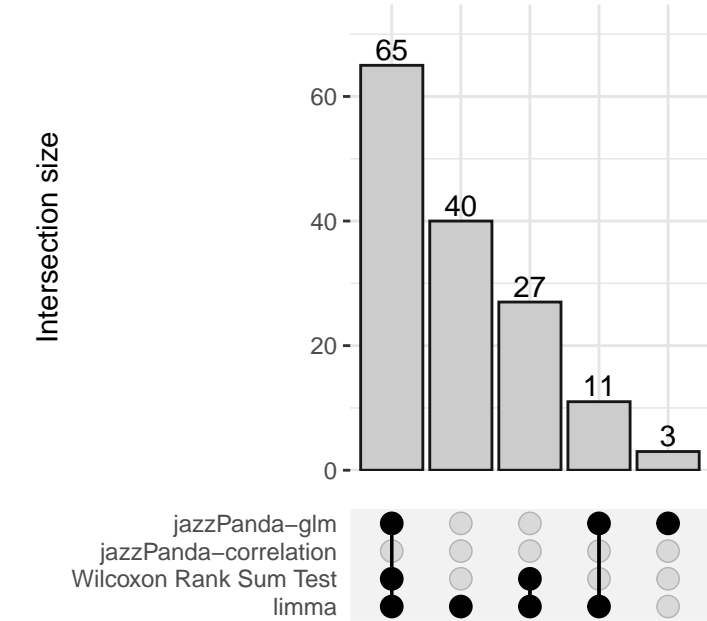

Myofibroblast CAF

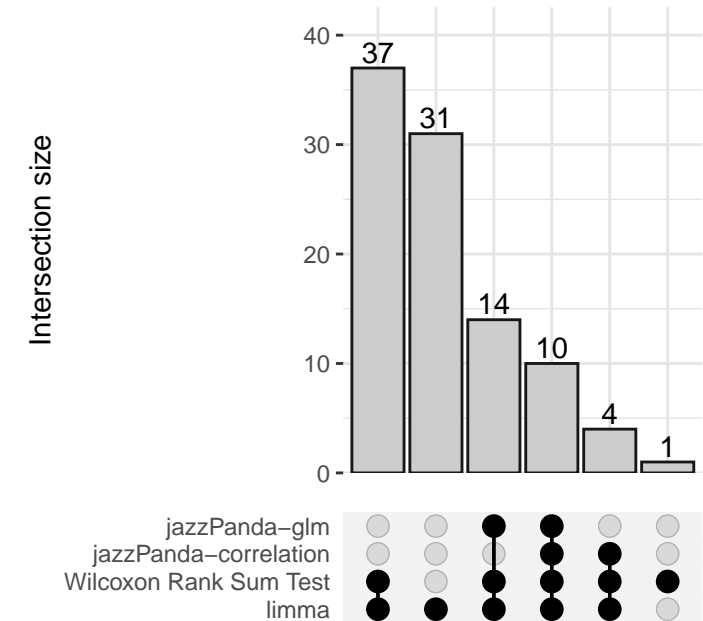

Secretory epithelial

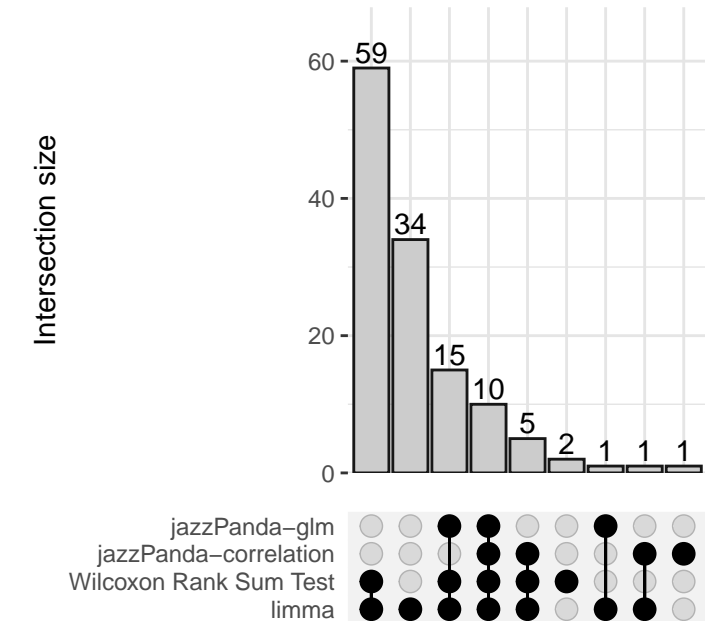

Capillary endothelium

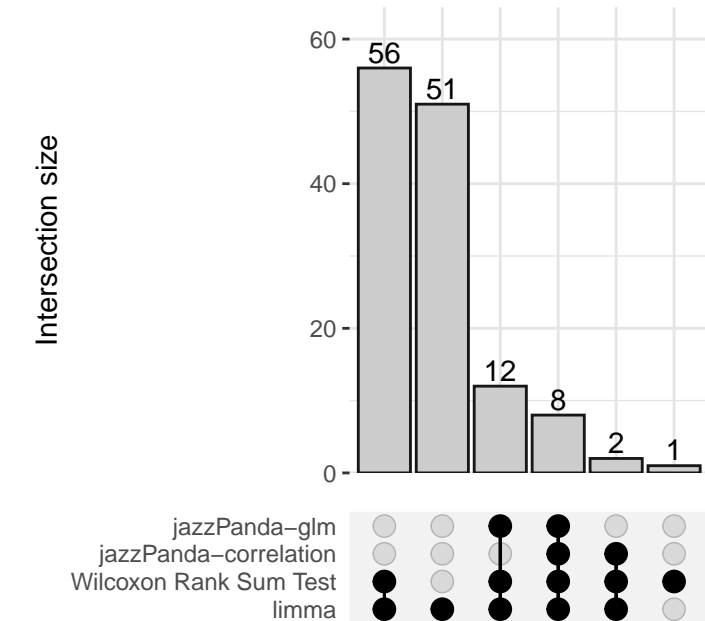

Venous/HEV endothelium

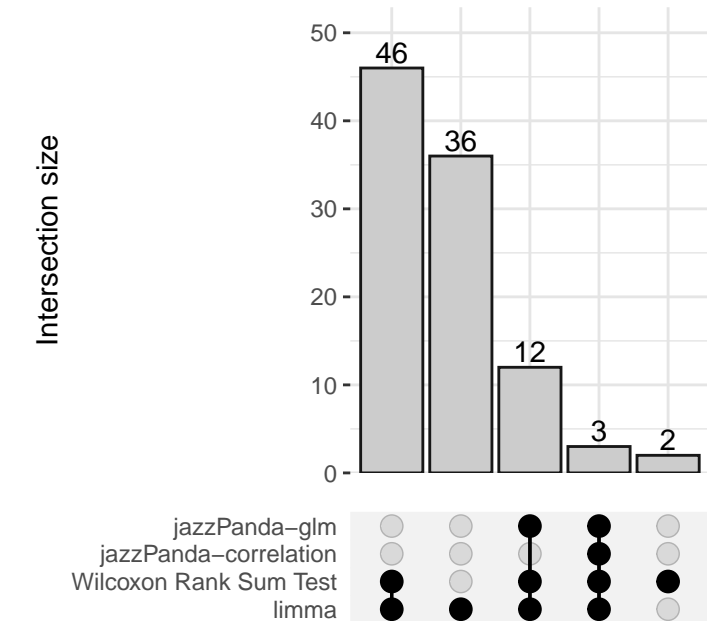

cDC2 / Mono-DC

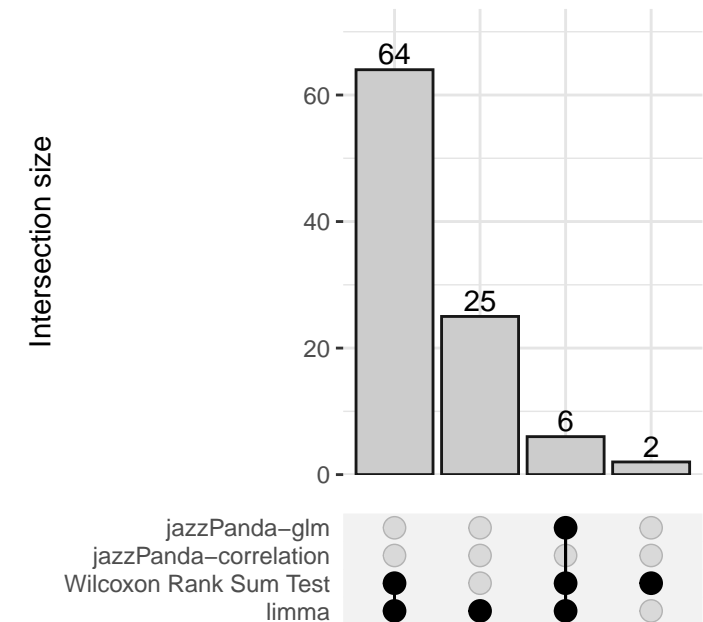

Airway smooth muscle

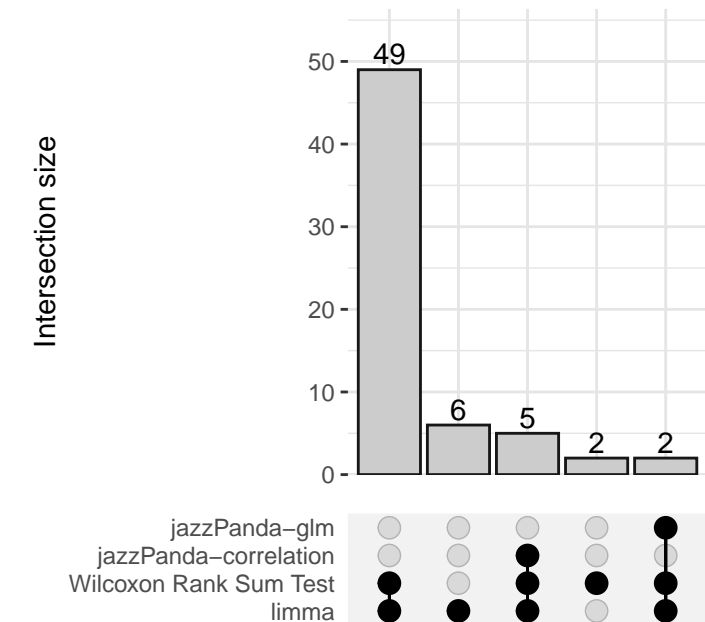

Plasma cell

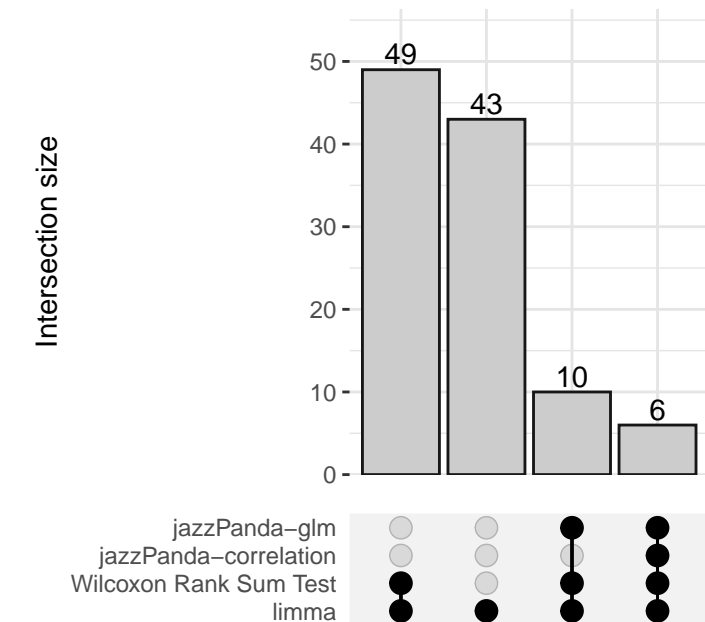

Vascular SMC / Pericyte

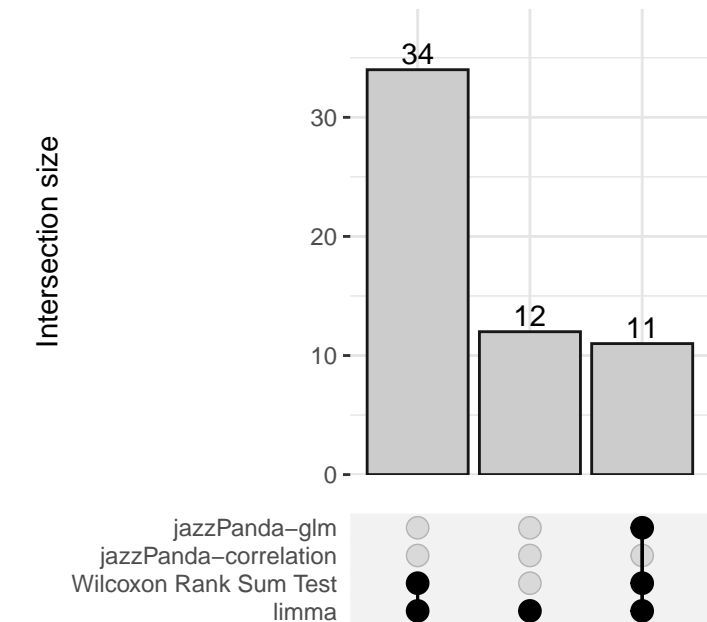

Basal-ciliated epithelium

