

Liver: Hepatocellular carcinoma, IVth segment
07:13 - 09:52 04 Apr 2020

Dr. Jennifer Brown

120mm - Serial No: 00003457

Comments:

2 lissions located near left portal vain bifurcation

2 lissions located near left portal vain bifurcation

Treatment Details

Duration: 26:05 (mm:ss)

Avarage voltage: 60 %

Total volume: 100 mm

Size of plan:

● X: 1 mm

● Y: 2 mm

● Z: 3 mm

Margin: 6.0 mm

Depth of plain:

◇ Center: 4 mm

● Min: 15.0 mm

● Max: 25.0 mm

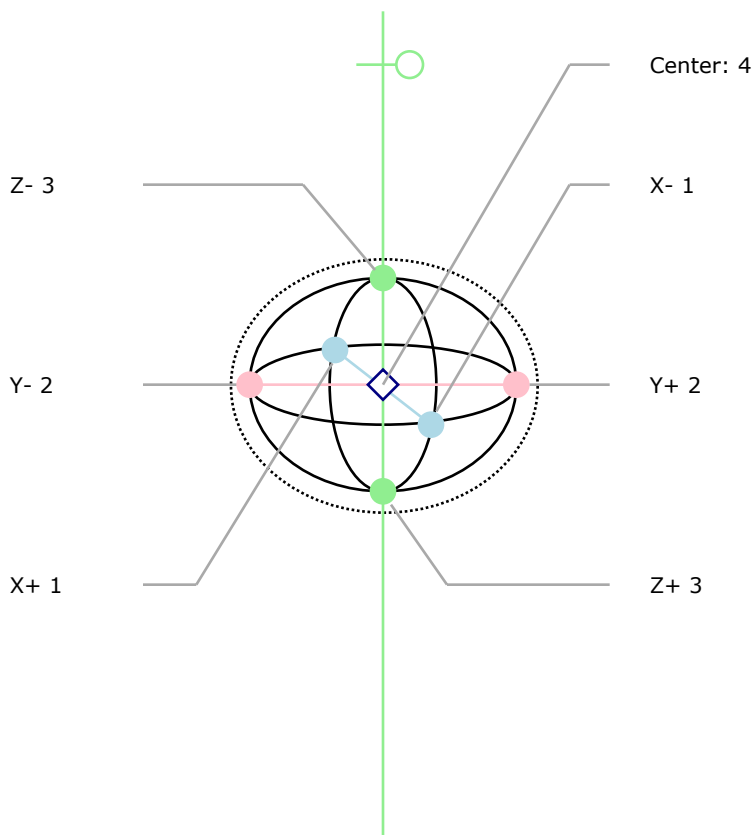

Therapy Session Timeline:

<to do>

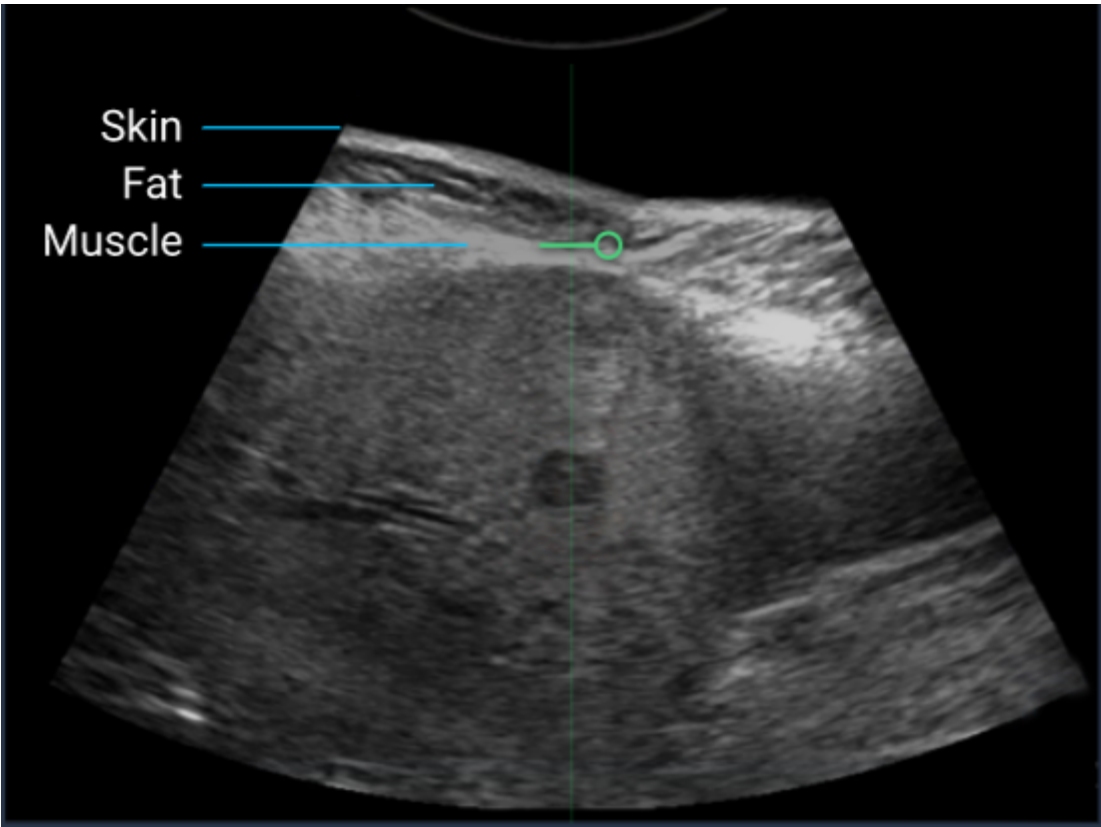

Image 0:	Lesion Measurments 1	Source:	Handheld US Probe
Time Stamp:	11:02 AM - 04 APR 2020		
Step:	Localize - Position Patient	Frequency:	12.00 MHz
		Fr. Rate:	30.00 Hz
Comments:		Fr. Rate (real):	0.00 Hz
image 1 comment 1		Gain:	100%
image 1 comment 2		Dyn Range:	
image 1 comment 3		Depth:	18.00 cm
		Focus:	10.00 cm
		MI:	1.00

Therapy Session Timeline:

<to do>

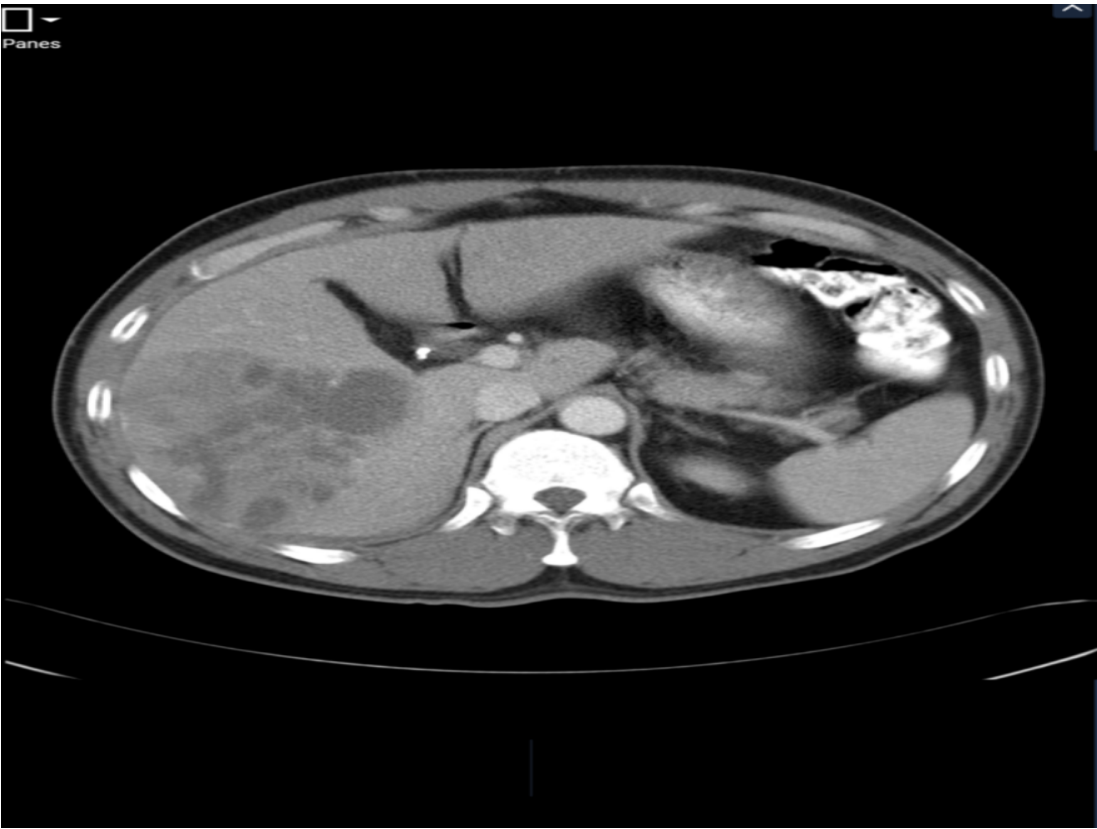

Image 1:	Lesion Measurments 2	Source:	Handheld US Probe
Time Stamp:	13:02 AM - 04 JAN 2020		
Step:	Localize - Position Patient 222	Frequency:	16.00 MHz
		Fr. Rate:	370.00 Hz
Comments:		Fr. Rate (real):	1110.00 Hz
image 2 comment 1		Gain:	99%
image 2 comment 2		Dyn Range:	
image 2 comment 3		Depth:	1.00 cm
		Focus:	1000.00 cm
		MI:	13.00