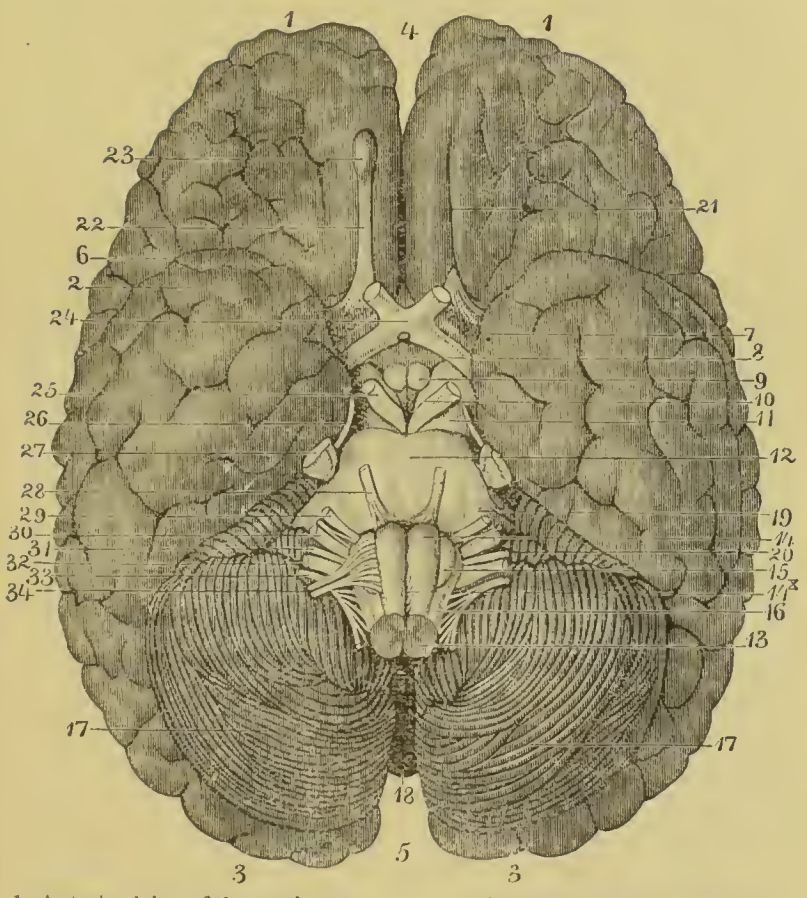
BASE OF BRAIN.

FIG. 1.



1. Anterior lobes of the cerebrum.
2. Middle lobes. 3. Posterior lobes.
4, 5. Anterior and posterior extremities of the great longitudinal fissure.
6. Sylvian fissure.
7. Anterior perforated space.
8. Infundibulum.
9. Mammillary eminences.
10. Posterior perforated space.
11. Crura of the cerebrum.
12. Pons. 13. Medulla oblongata.
14. Pyramidal bodies.
14*. Decussation of the pyramids.
15. Olivary body.
16. Restiform body.
17. Hemispheres of the cerebellum.
18. Vermiform process at the bottom of the fissure separating the latter.
19. Crus of the cerebellum.
20. Pneumogastric lobule of the cerebellum.
21. Fissure which accommodates the olfactory nerve, 22.
23. Bulb of the olfactory nerve.
24. Optic commissure
25. Oculo-motor nerve.
26. Pathetic nerve.
27. Trifacial nerve.
28. Abducent nerve.
29. Facial nerve. 30. Auditory nerve.
31. Glosso-pharyngeal nerve.
32. Pneumogastric nerve.
33. Accessory nerve.
34. Hypoglossal nerve.