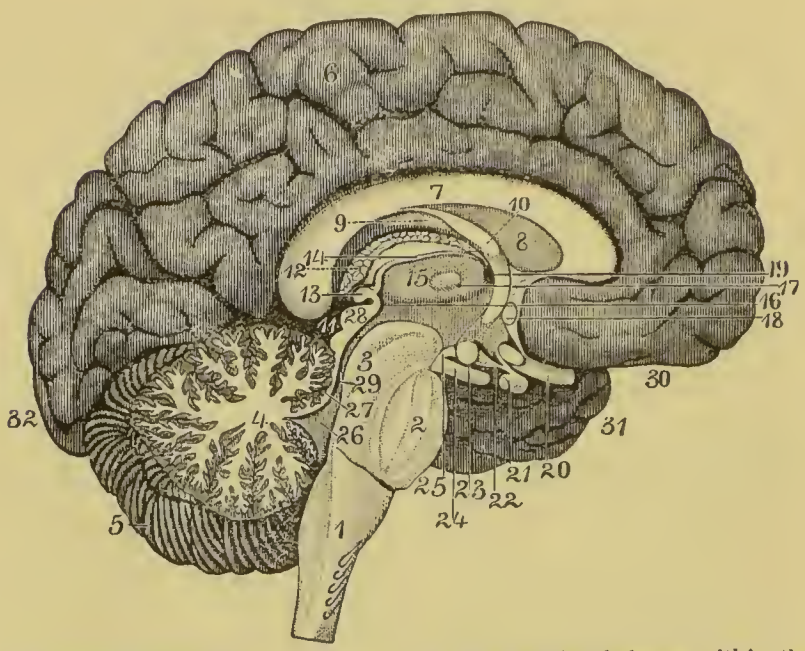
SECTION OF THE BRAIN ALONG THE GREAT LONGITUDINAL FISSURE.

FIG. 2.



1. Medulla oblongata.
2. Pons.
3. Crus of the cerebrum.
4. Arborescent appearance in section of the fundamental portion of the cerebellum.
5. Left hemisphere of the cerebellum.
6. Inner surface of the left hemisphere of the cerebrum.
7. Corpus callosum.
8. Pellucid septum.
9. Fornix.
10. Anterior crus of the fornix descending to join the corresponding mammillary eminence.
11. Fissure through which the interposed velum (12) is introduced into the third ventricle.
13. Pineal gland.
14. Its peduncle.
15. Rests on the thalamus within the third ventricle.
16. Posterior commissure of the latter.
17. Middle commissure.
18. Anterior commissure.
19. Foramen of communication between the third and lateral ventricles.
20. Optic nerve.
21. Pituitary body.
22. Infundibulum.
23. Mammillary eminence.
24. Oculo-motor nerve.
25. Posterior perforated space.
26. Fourth ventricle.
27. Valve of the brain.
28. Quadrigeminal body.
29. Entrance from the third to the fourth ventricle.
30, 31, 32. Anterior, middle, and posterior lobes of the cerebrum.