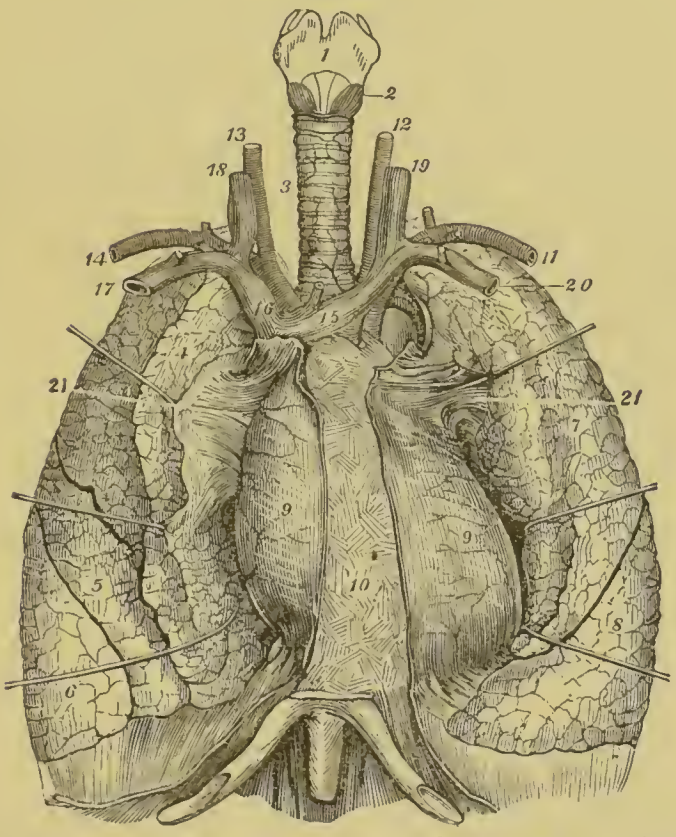
FRONT VIEW OF THE TRACHEA, LUNGS, AND HEART.

FIG. 6.



1. Larynx.
2. Crico-thyroid muscle.
3. Trachea.
4, 5, 6. Upper, middle, and lower lobes of the right lung.
7, 8. Upper and lower lobes of the left lung; the anterior part of both lungs is drawn aside by hooks so as to expose to view (9) the heart contained within its pericardium.
10. Anterior mediastinal space, the line on each side indicating the position at which the pleuræ are reflected from the pericardium to the front wall of the thorax.
11. Left subclavian artery.
12. Left common carotid.
13. Right common carotid.
14. Right subclavian.
15. Left innominate vein.
16. Right innominate vein.
17, 18. Left subclavian and internal jugular veins.
19, 20. Right internal jugular and subclavian veins.
21. Root of the lung.