THE EIGHTH PAIR OF NERVES.

Course of distribution of the eighth pair of nerves, consisting of three nerves,—*i.e.*, glosso-pharyngeal, pneumogastric, and spinal accessory.

FIG. 7.

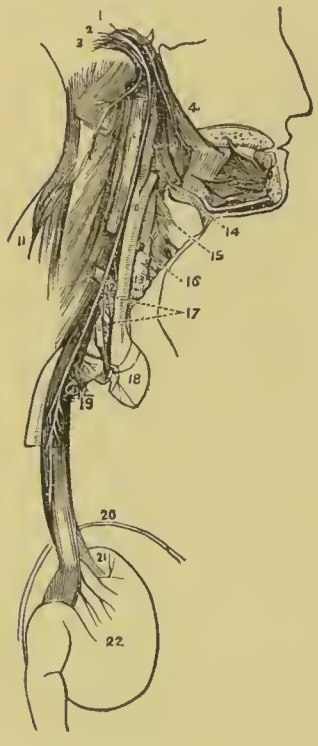

1. Glosso-pharyngeal.
2. Pneumogastric.
3. Spinal accessory.
4. Stylo-glossus.
5. Sterno-mastoid.
6. Jugular vein.
7. Internal carotid.
8. Stylo-pharyngeal.
9. Hyoglossus.
10. Common carotid.
11. Trapezius.
12. Subclavian.
13. Thyroid body.
14. Super-laryngeal.
15. External laryngeal.
16. Inferior laryngeal.
17. Cardiac.
18. Arch of the aorta.
19. Pulmonary branches.
20. Diaphragm.
21. Left pneumogastric.
22. Anterior surface of stomach.