superior intercostal arteries, the right and left venæ innominatæ, and the inferior thyroid veins, the pneumogastric, sympathetic, phrenic, and cardiac nerves, the anterior branch of the first dorsal nerve, and the recurrent laryngeal nerve of the left side. The apex of each lung, covered by the pleura, also projects through this aperture, a little above the margin of the first rib.

The viscera contained in the thorax are: the heart, enclosed in its membranous bag; the pericardium; and the lungs, invested by the pleuræ.

THE REFLECTIONS OF THE PERITONEUM.

1. Upper segment of the sacrum.
2. First lumbar vertebra.
3. Dorsal vertebræ.
4. Diaphragm.
5. Liver.
6. Stomach.
7. Transverse colon.
8. Small intestine.
9. Duodenum.
10. Pancreas.
11. Rectum.
12. Vagina and uterus.
13. Urinary bladder.
14. Pubis.
15. Greater cavity of the peritoneum.
16. Lesser cavity
17. Section of a lateral ligament of the liver.
18. Gastro-hepatic omentum: the arrow indicates the communication, at the right border of the latter, of the great and lesser cavities of the peritoneum.
19. Great omentum.
20. Transverse mesocolon.
21. Mesentery.
22. Recto-uterine pouch.
23. Vesico-uterine pouch.
24. Portion of peritoneum lining the anterior wall of the abdomen.
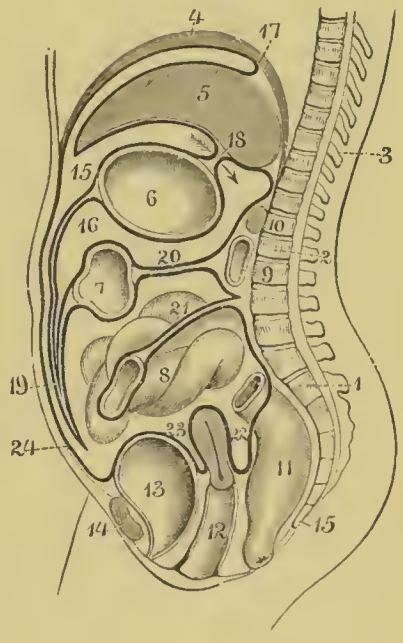
FIG. 9.