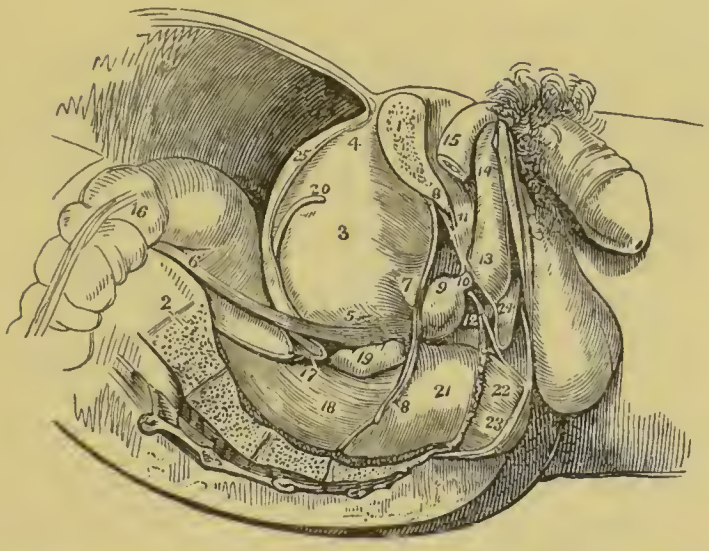
SIDE VIEW OF MALE PELVIS AND ITS CONTENTS.

FIG. 14.



1. The right pubis sawed through.
2. Sacrum.
3. Bladder.
4. Its summit.
5. Its fundus.
6. Right ureter.
7. Neck of the bladder.
8. Attachment of the pelvic fascia.
9. Prostate gland.
10. Membranous portion of the urethra.
11. Triangular ligament.
12. Suburethral gland between the two layers of the latter
13, 14. Spongy body.
15. Right cavernous body.
16. Sigmoid flexure of colon.
17. Recto-vesical fold of peritoneum.
18. Rectum, with its muscular coat seen.
19. Right seminal vesicle.
20. Spermatic duct.
21. Pelvic fascia descending to the rectum.
22. Anal elevator muscle.
23. Anal sphincter.
24. Union of the superficial perineal fascia with the triangular ligament or deep fascia.
25. Peritoneum passing from the summit of the bladder to the anterior abdominal wall.