LIGAMENTS OF THE PELVIS AND HIP-JOINT.

FIG. 15.

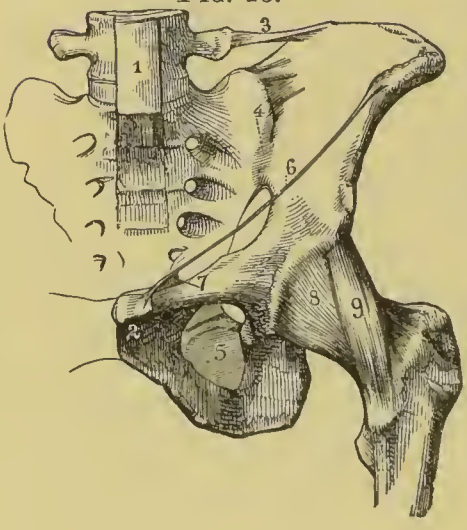

1. Lower part of the anterior vertebral ligament.
2. Pubic symphysis.
3. Ilio-lumbar ligament.
4. Sacro-iliac symphysis, with the anterior sacro-iliac ligament.
5. Obturator membrane.
6. Edge of the tendon of the external oblique muscle of the abdomen, technically named Poupart's ligament.
7. Extension of the latter along the pectineal line named Gimbernat's ligament.
8. Capsular ligament of the hip-joint.
9. A strong accessory band of the latter ligament.