FRONT VIEW OF A FEMALE PELVIS.

FIG. 16.

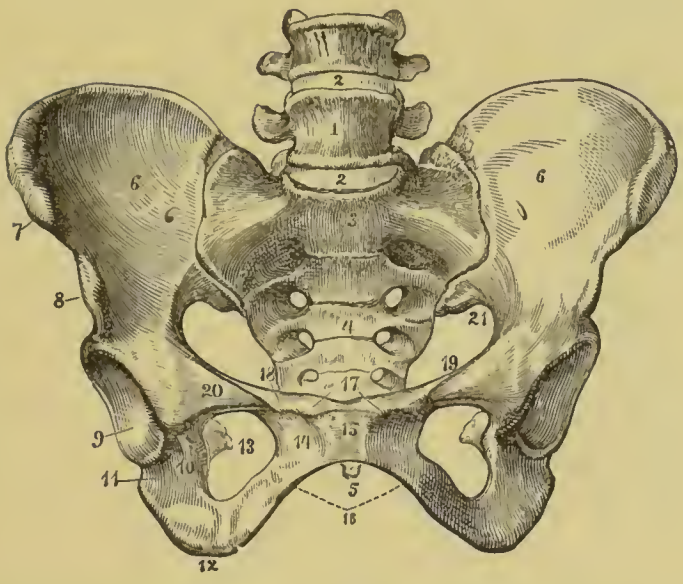

1. Last lumbar vertebra.
2. Intervertebral ligaments.
3. Sacrum, the figure being placed on its promontory.
4. Transverse lines indicating the original separation of the sacrum into five vertebral segments.
5. End of the coccyx.
6. Iliac fossa.
7, 8. Anterior superior, and inferior spinous processes.
9. Acetabulum.
10. Its notch on the inner side.
11. Body of the ischium.
12. Tuberosity of the ischium.
13. Spine of the ischium, seen through the obturator foramen.
14. Body of the pubis.
15. Symphysis of the pubis.
16. Arch of the pubis.
17. Upper part of the body of the pubis.
18. Spine of the pubis.
19. Pectineal line.
20. Ilio-pubic eminence.
21. Great sacro-sciatic notch.