

Date : 08/06/2021

Name	Rahul Jain
Age	21
Num of lung slices	400
Num of positive slices	200
ResultType	Abnormal
GlobalDiagnosis	Something

front

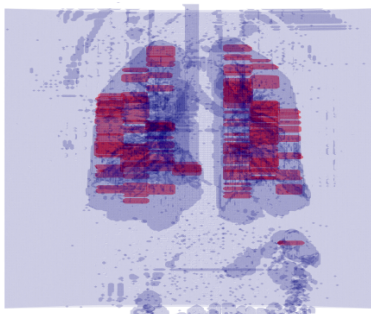

lateral



natural

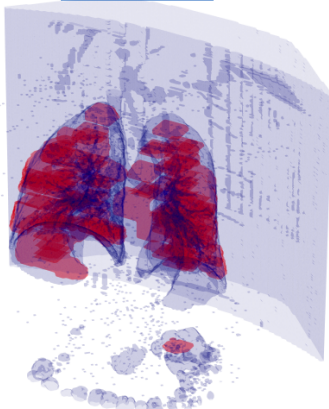

top

