

TEST, TEN

ID:010318100

23-MAY-2005 21:27:32

BRIGHAM & WOMEN'S/FAULKNER HOSP.

05-MAY-1974 (31 yr)
Male

Room:

Vent. rate	80	BPM
PR interval	158	ms
QRS duration	84	ms
QT/QTc	372/429	ms
P-R-T axes	49 49	50

Sinus rhythm with frequent Premature ventricular complexes in a pattern of bigeminy
Right atrial enlargement
Early transition, increased R/S ratio in V1, consider posterior infarct
Abnormal ECG
No previous ECGs available

Technician:
Test ind:41.44

Referred by:

Confirmed By: TEST TEST,M.D.



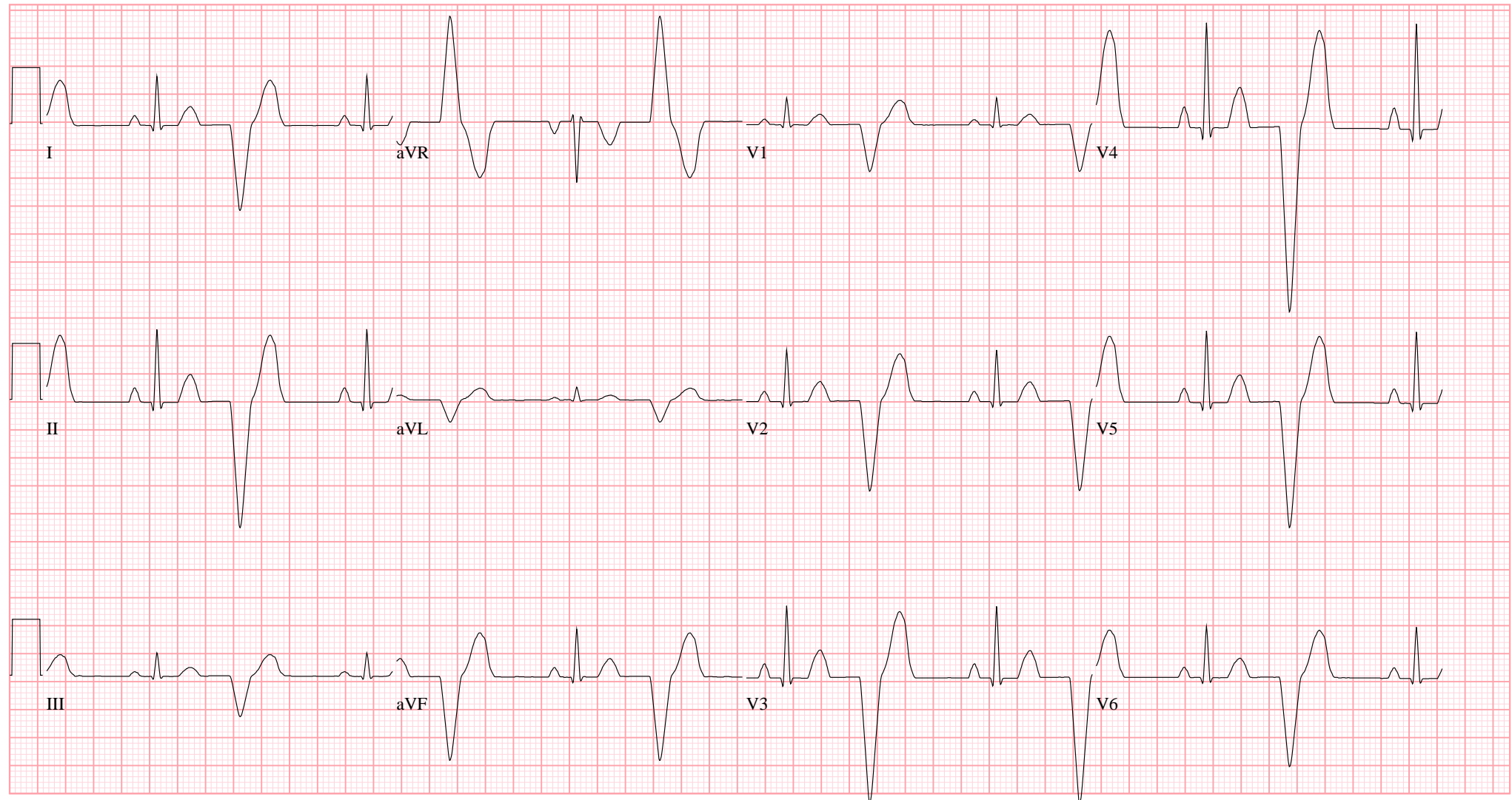

25mm/s 10mm/mV 40Hz 8.0.1 12SL 4 CID: 1

EID:31 EDT: 21:42 23-MAY-2005 ORDER: