

TEST, ELEVEN

ID:010521061

23-MAY-2005 21:28:44

BRIGHAM & WOMEN'S/FAULKNER HOSP.

08-AUG-1935 (69 yr)  
Male

Room:

Vent. rate	84	BPM
PR interval	160	ms
QRS duration	82	ms
QT/QTc	366/432	ms
P-R-T axes	49 49 49	

Sinus rhythm Occasional Premature ventricular complexes  
Right atrial enlargement  
Early transition, increased R/S ratio in V1, consider posterior infarct  
Abnormal ECG  
No previous ECGs available

Technician:  
Test ind:

Referred by:

Confirmed By: TEST TEST,M.D.



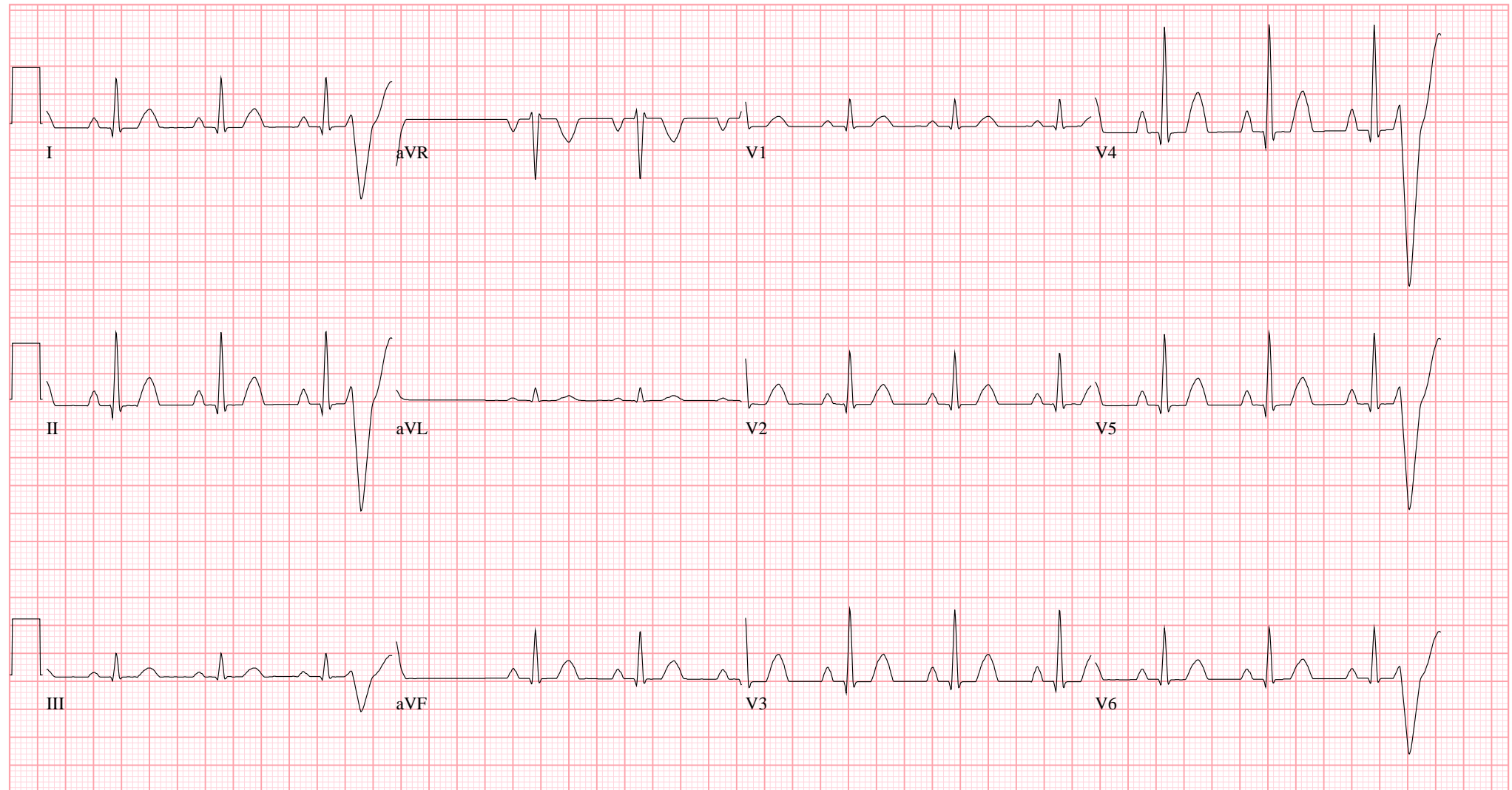

25mm/s 10mm/mV 40Hz 8.0.1 12SL 4 CID: 1

EID:31 EDT: 21:43 23-MAY-2005 ORDER: