

Test, Test

ID:000000000

02-MAR-2010 14:16:59

BRIGHAM & WOMEN'S/FAULKNER HOSP.

01-JAN-1901 (109 yr)

Female Caucasian  
1251b

Room:

Loc:123

Vent. rate	76	BPM
PR interval	144	ms
QRS duration	94	ms
QT/QTc	398/447	ms
P-R-T axes	39 37	4
BP	100/50	

Normal sinus rhythm  
Possible Left atrial enlargement  
Borderline ECG  
When compared with ECG of 11-AUG-2009 10:06, (unconfirmed)  
ST no longer elevated in Inferior leads  
T wave inversion now evident in Inferior leads  
T wave amplitude has decreased in Anterior-lateral leads  
QT has lengthened

Technician:

Test ind:

Referred by: PARENT DR

Confirmed By: CARDIOLOGY NOT CONFIRMED BY



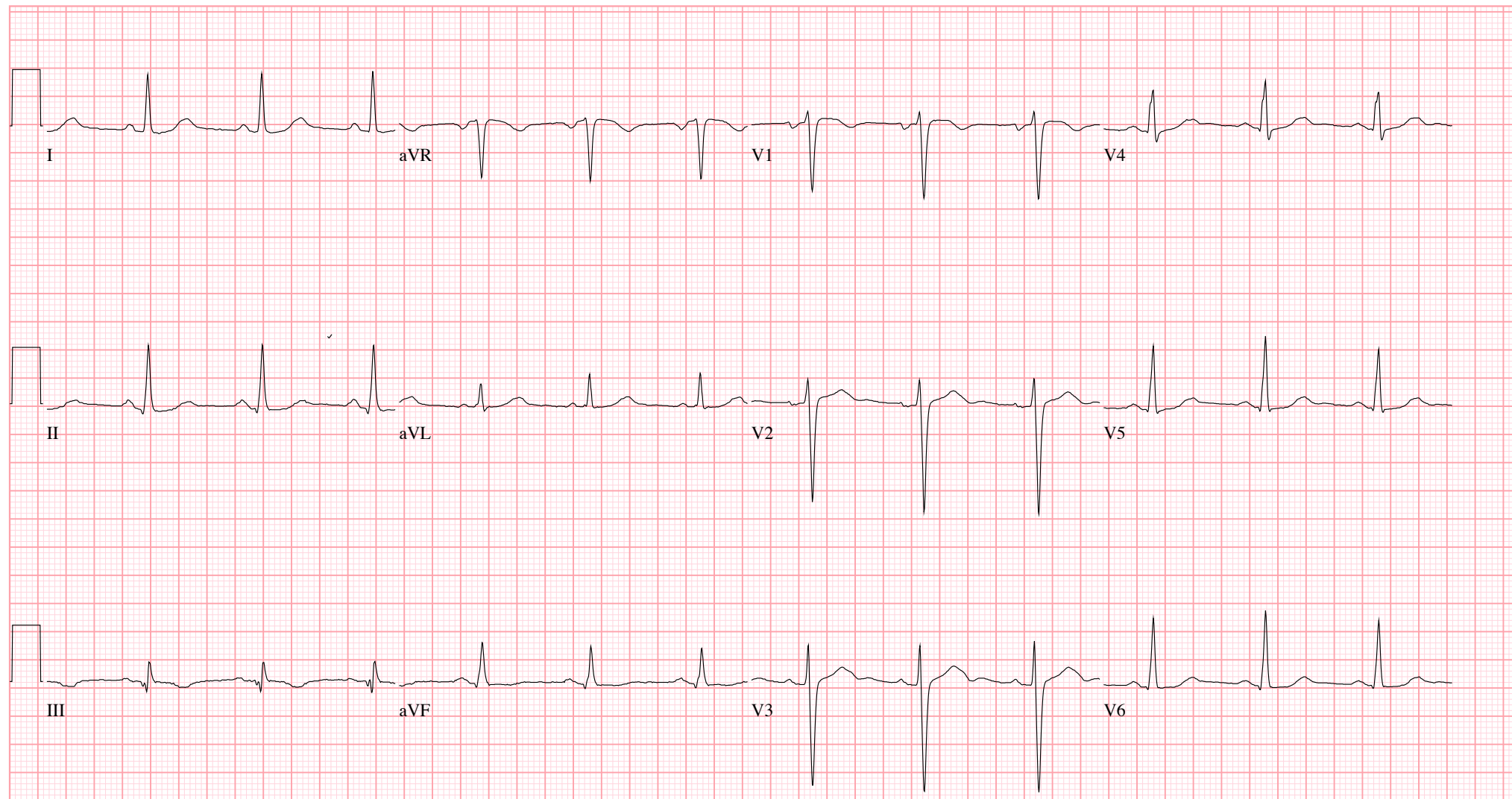

25mm/s 10mm/mV 40Hz 8.0.1 12SL 4 CID: 1

EID:32 EDT: 10:02 07-JAN-2013 ORDER: ACCOUNT: 000000000