

Mild

CONDITION DETECTED

Confidence: 99.79%

Patient Information

Name	sagar khandagake
Age	22 years
Gender	Male
Contact	46545454
Patient ID	3

Analyzed Eye Image



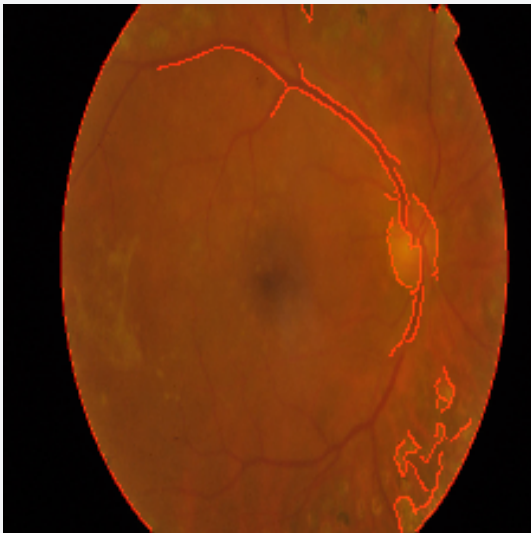

Diagnosis Details

Disease Type	Diabetic Retinopathy
Condition	Mild

Confidence	99.79%
Possible Cause	Early stage with microaneurysms due to high blood sugar damage.
Treatment	Blood sugar control and regular monitoring.

Treatment Approaches

Homeopathy	Phosphorus, Syzygium jambolanum.
Allopathy	Observation, glucose control, lifestyle changes.
Ayurveda	Triphala eye wash, turmeric, amla.

Hospitals & Cost Estimates

India	USA
Aravind Eye Hospital, LV Prasad Eye Institute, AIIMS Delhi	Mayo Clinic, Wills Eye Hospital, Cleveland Clinic
Est. Cost: ₹5,000–20,000	Est. Cost: \$500–2,000

Treatment Success Rate	90–95% (with proper control)
------------------------	------------------------------

IMPORTANT DISCLAIMER: This report is generated by an AI-based screening tool for informational and educational purposes only. It does not constitute a medical diagnosis. Please consult a qualified ophthalmologist or healthcare professional for proper evaluation, diagnosis, and treatment. Early professional consultation is critical for eye diseases.

Generated by EyeCare AI | 2026-05-15 23:55:28 | Powered by EfficientNetB0 Deep Learning