

Lung Disease Detection Report

Name: rohan Age: 26 Gender: Male

Date: 2025-04-17 16:51:34

X-ray Image:



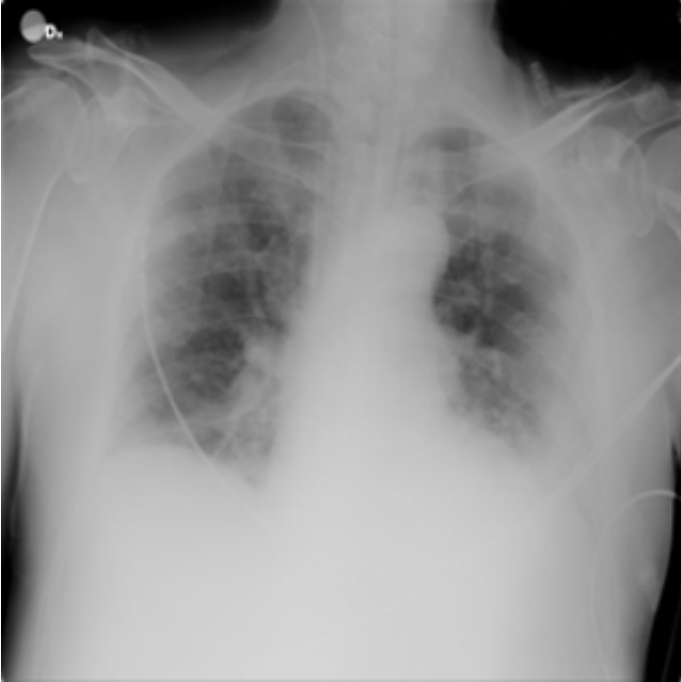

Segmented Output:



Lung Disease Detection Report

Diagnosis: COVID-19

Severity: Mild

Comments:

Ground-glass opacities are faintly visible, typically associated with mild COVID-19. Recommend monitoring and follow-up scan.