

Lung Disease Detection Report

Name: amar Age: 21 Gender: Male

Date: 2025-04-21 15:58:47

X-ray Image:

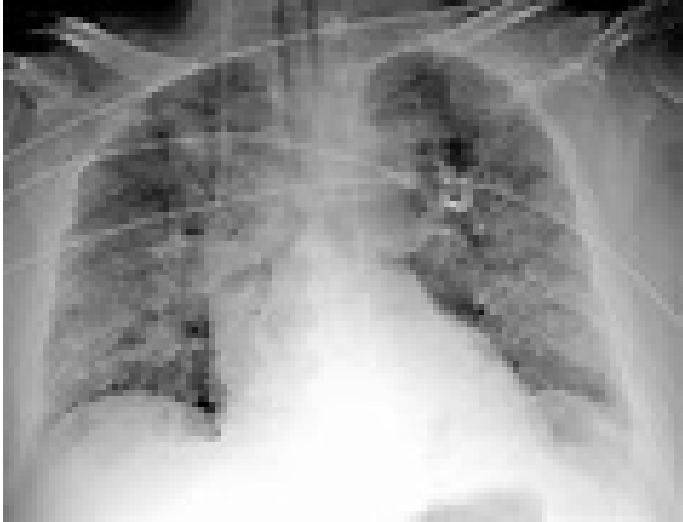

Segmented Output:



Diagnosis: Tuberculosis

Severity: Mild

Comments:

Apical scarring may indicate early-stage tuberculosis. Recommend sputum test and anti-TB

Lung Disease Detection Report

medication.