

R

O



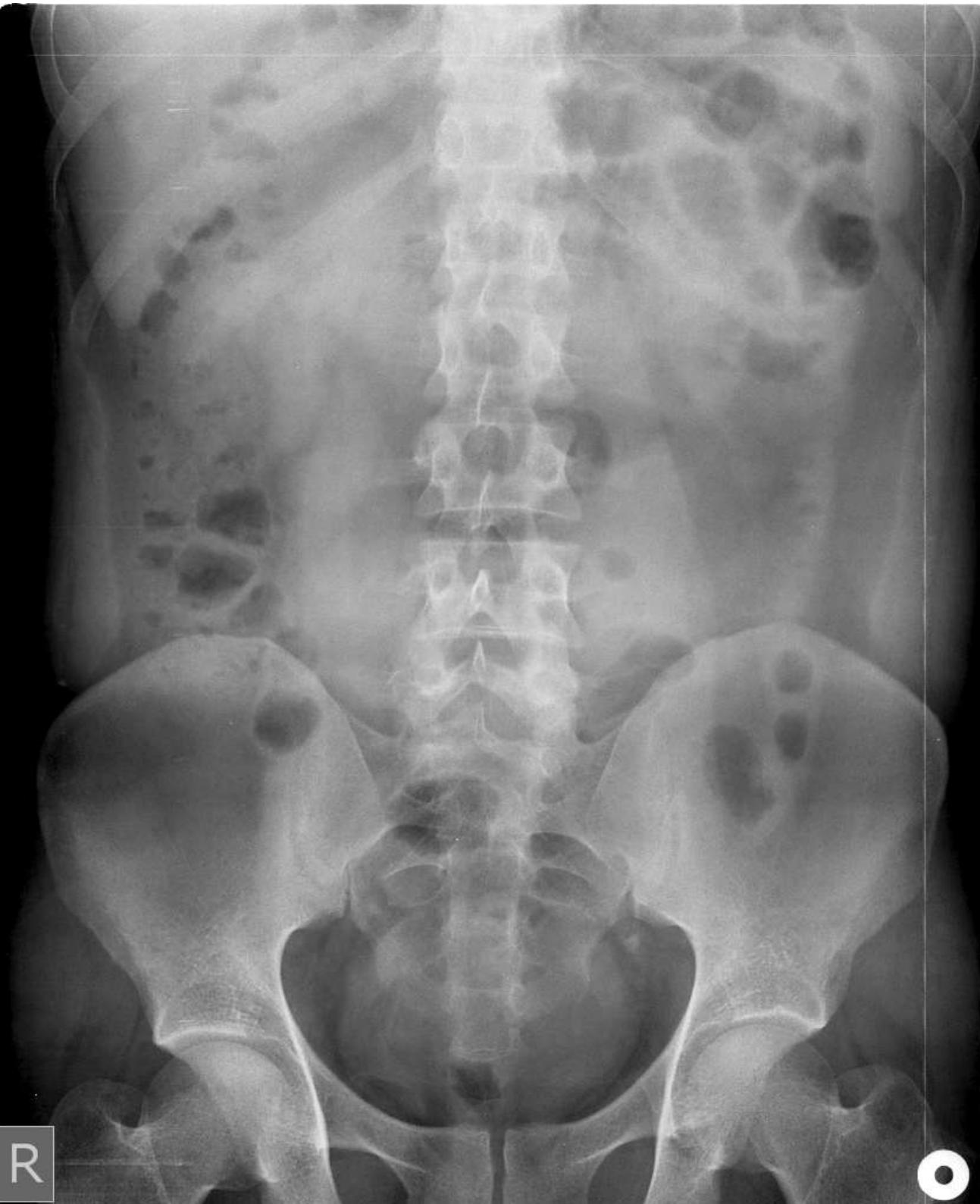

DATE: 28-10-20
NAME: PRATEEK BHARTI

UHID NO: 48344
AGE/SEX: 25YRS/M

X-RAY KUB REGION

Bowel preparation is sub-optimal.

Radio opaque shadow is seen in left hemipelvis s/o of lower ureteric calculus.

Lumbosacral spine shows normal appearance.

Bilateral Psoas shadows are normal.

Please correlate clinically

**DR. DEEPAK BUDDHI
MBBS, MD, MIRJA
CONSULTANT RADIOLOGIST**