

R



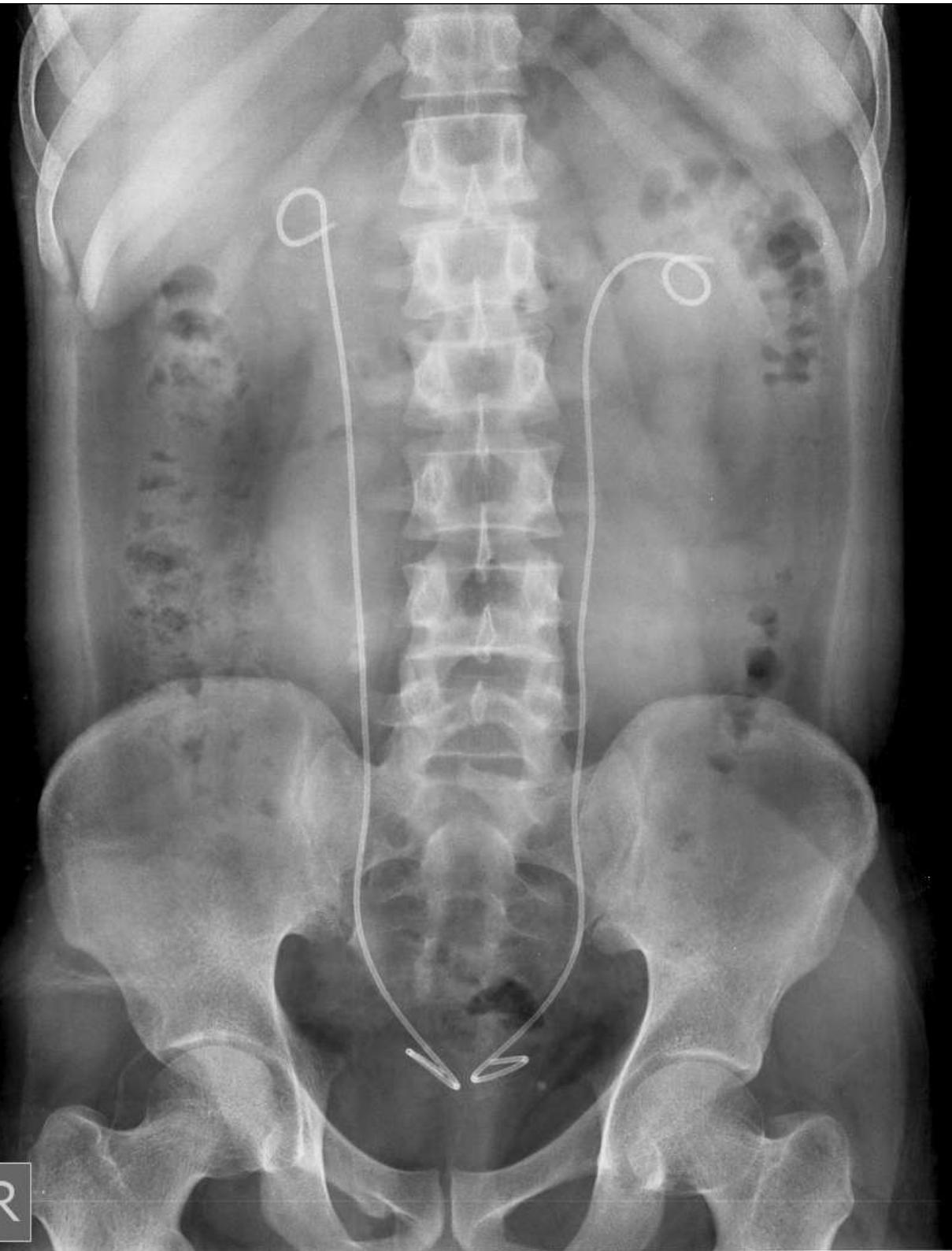

**NAME: PARVEEN KUMAR
UHID: 40446**

**AGE/ SEX: 27YRS/M
DATE: 7-10-2020**

X-RAY KUB REGION

Bowel preparation is sub-optimal.

DJ stent is seen on both sides.

Bilateral renal shadows are appearing normal.

Please correlate clinically & with sonography findings.

**DR. DEEPAK BUDDHI
MBBS, MD, MIRIA
CONSULTANT RADIOLOGIST**